

Case Study: 3M™ Clarity™ Aligners

Non-extraction adult treatment of crowding and deep bite through arch expansion.

Age: 51

Total number of aligners: 33 (dual arch)

Wear interval: Weekly

Treatment time: 17 months

IPR: Total IPR Upper Arch = 0.2 mm

Case courtesy of:

Dr. Shane Langley & Dr. Rick O'Neil South Alabama Orthodontics, Fairhope, AL – USA

Initial

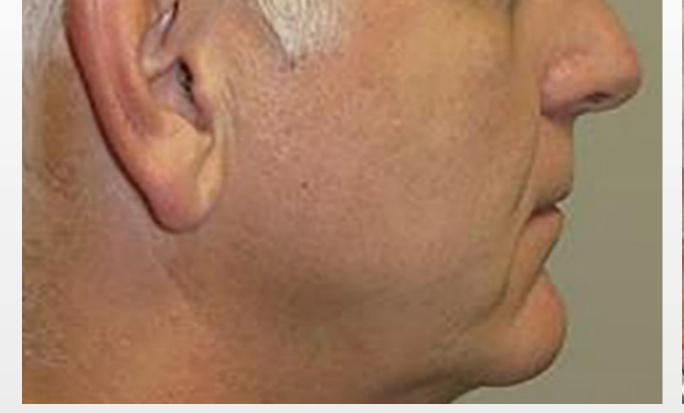

Final

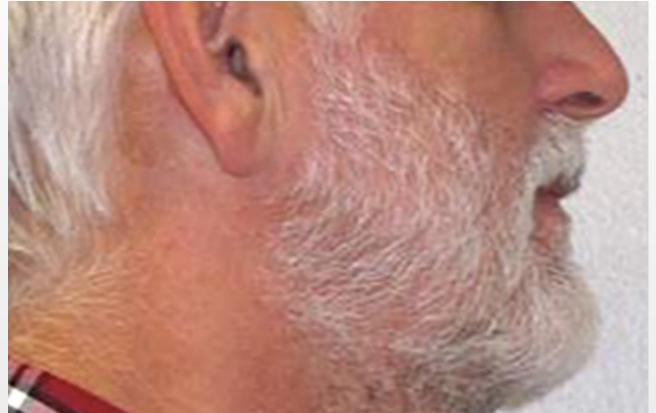

Face at rest

Profile at rest

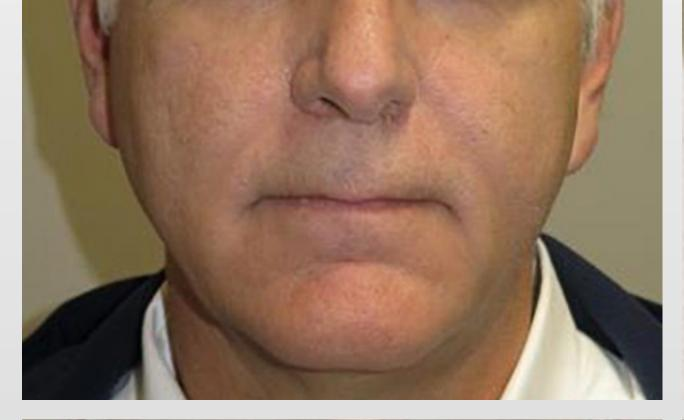

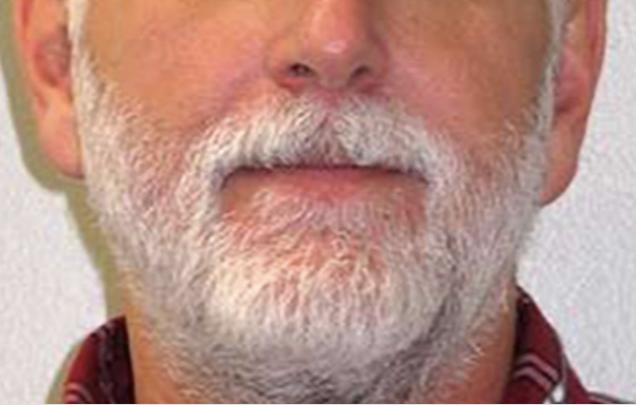

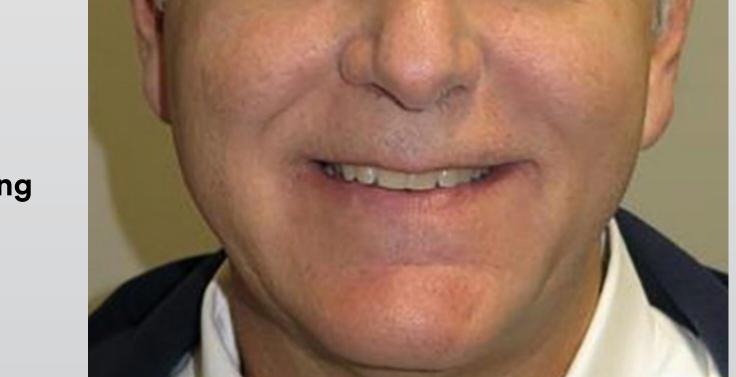

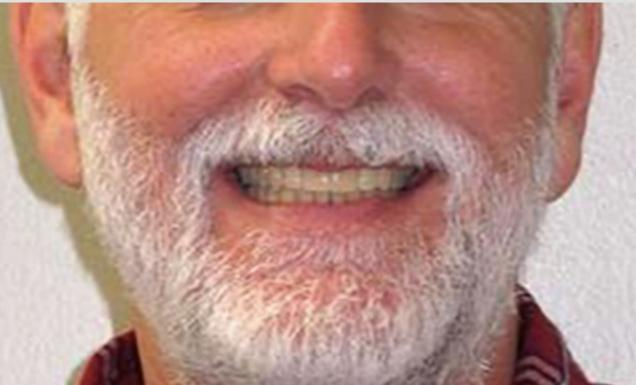

Face smiling

Final Initial

Occlusal – maxillary

Occlusal -

mandibular

CCL07 p2

Initial **Final** Retracted buccal - right Retracted anterior biting Retracted buccal – left

CCL07 p3

Panoramic radiograph

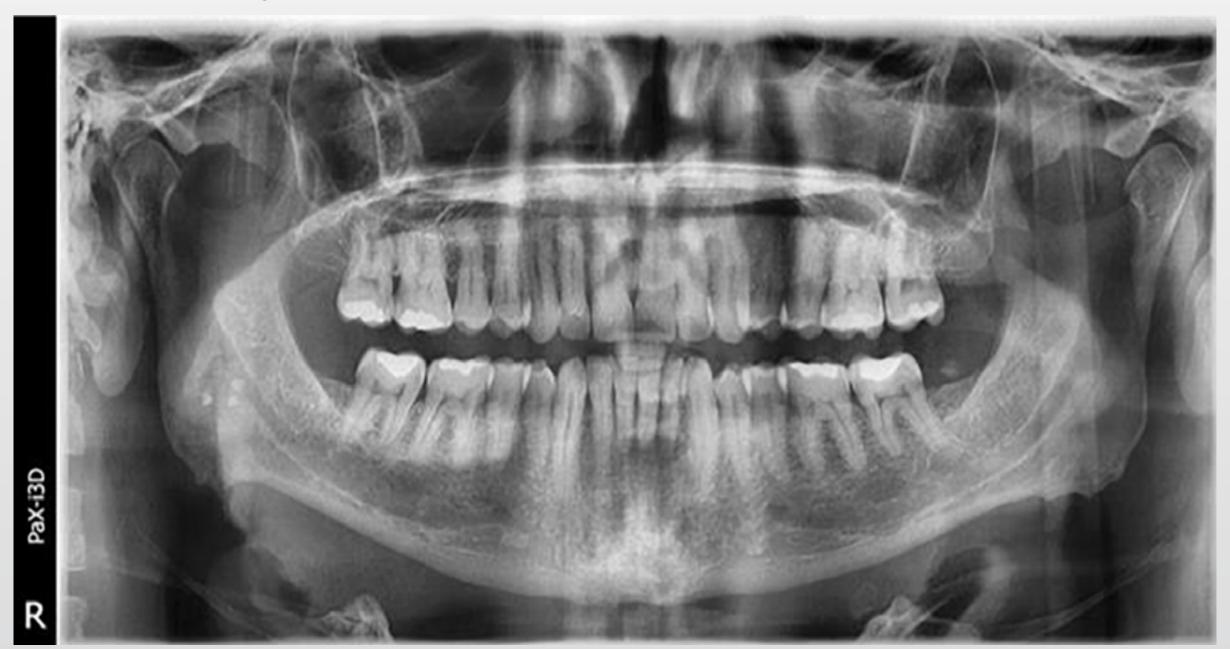

Initial



Learn more at 3M.com/ClarityCasesAU and 3M.com/ClarityCasesNZ