

Case Study: 3M™ Clarity™ Aligners

Deep bite correction with mild to moderate crowding

Age: 27

Chief concern: Space between front teeth

Case diagnostics: Class I occlusion with palatially impinging deep bite. Mild/moderate lower crowding, upper spacing, and upper laterals with tooth size discrepancy

Total number of aligners: 56
(25 initial Tx Design, 16 refinement #1, 15 refinement #2)

Wear interval: Started at two weeks and transitioned to weekly

Treatment time: 16 months of active treatment

Case courtesy of:
Dr. Rick O'Neil & Dr. Shane Langley
South Alabama Orthodontics, Fairhope, AL – USA

Initial

Final

Profile at rest



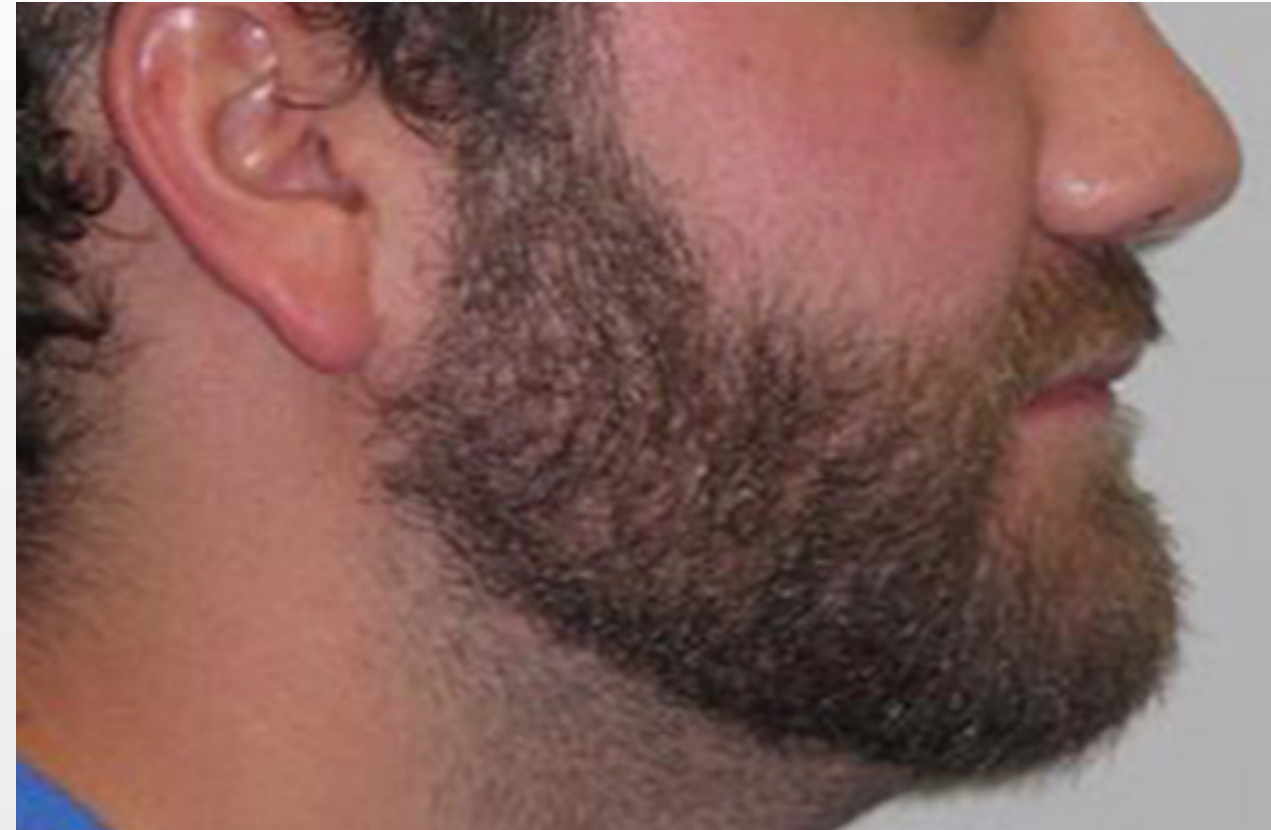

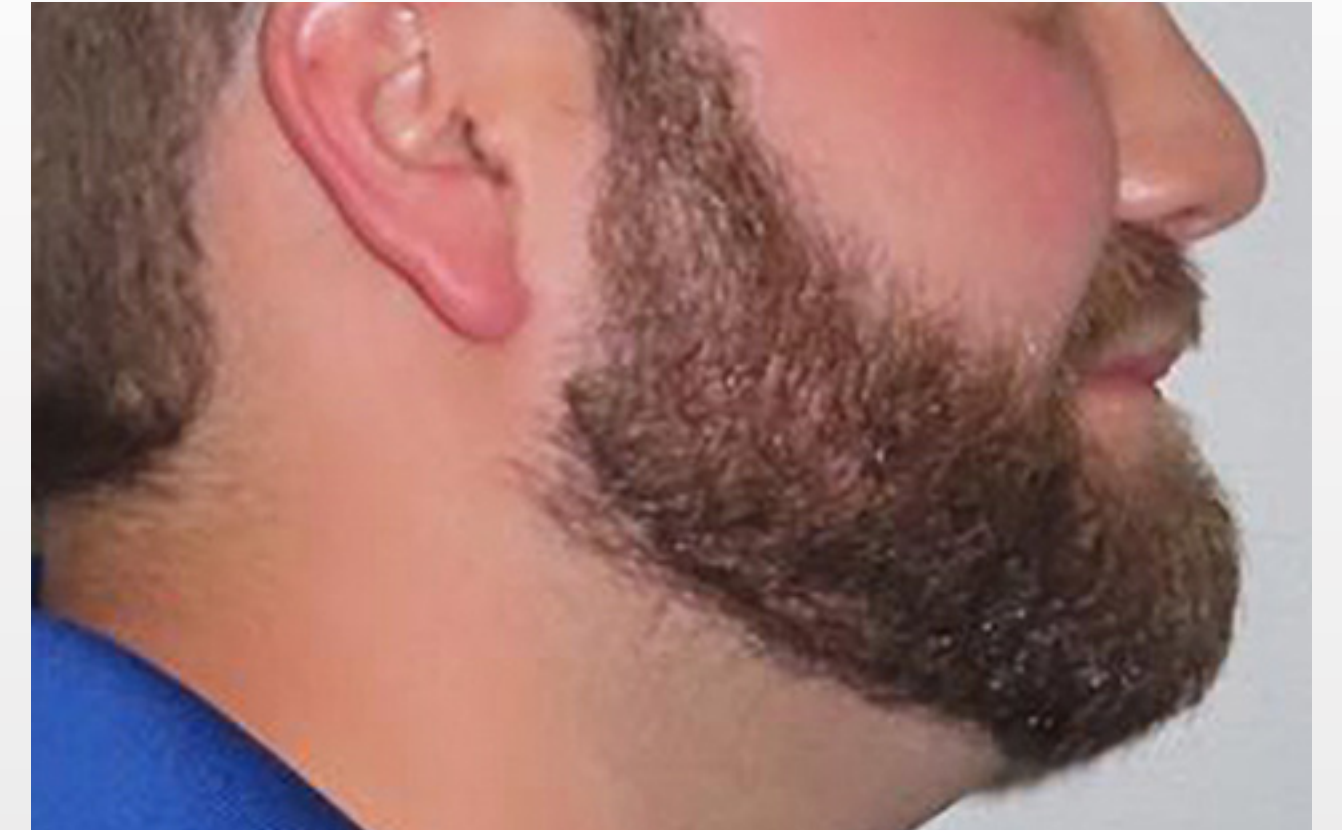

Face at rest



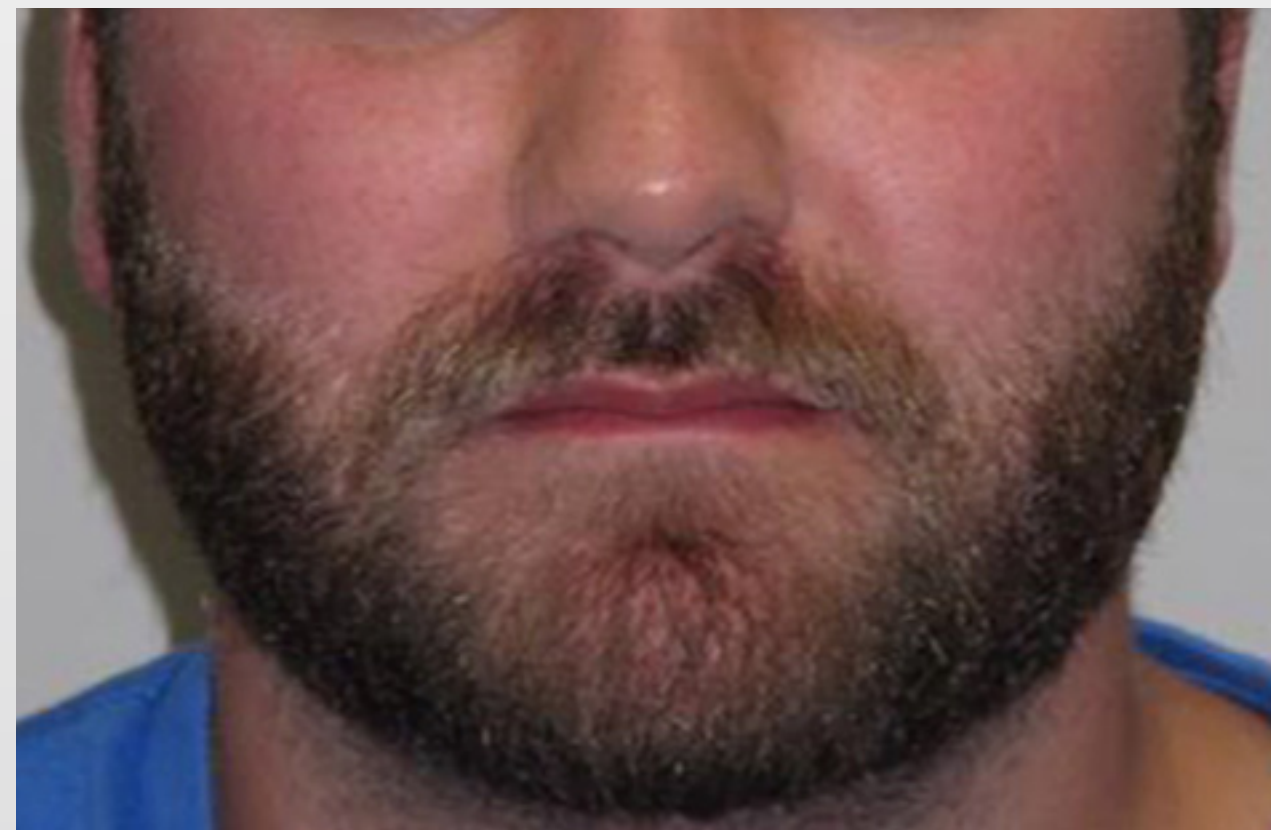

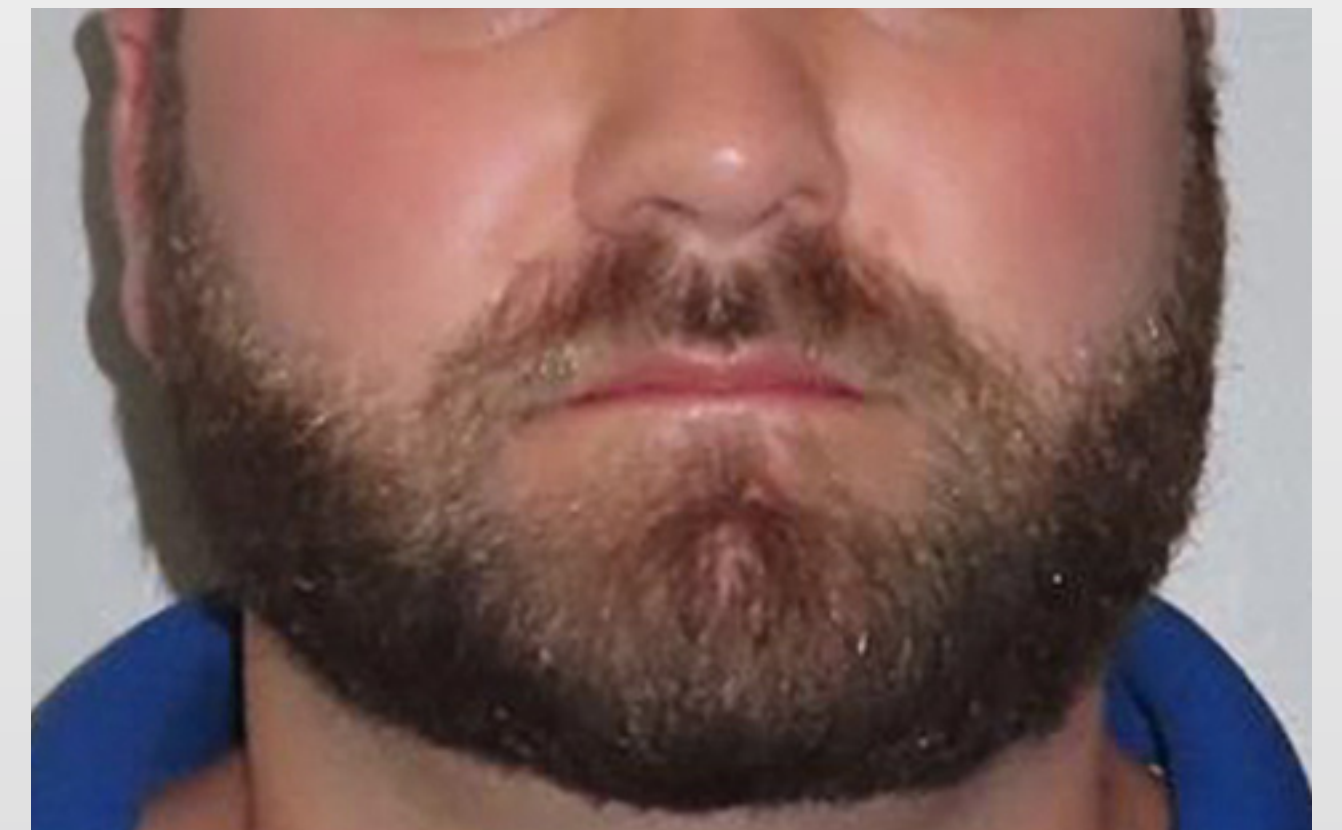

Face smiling



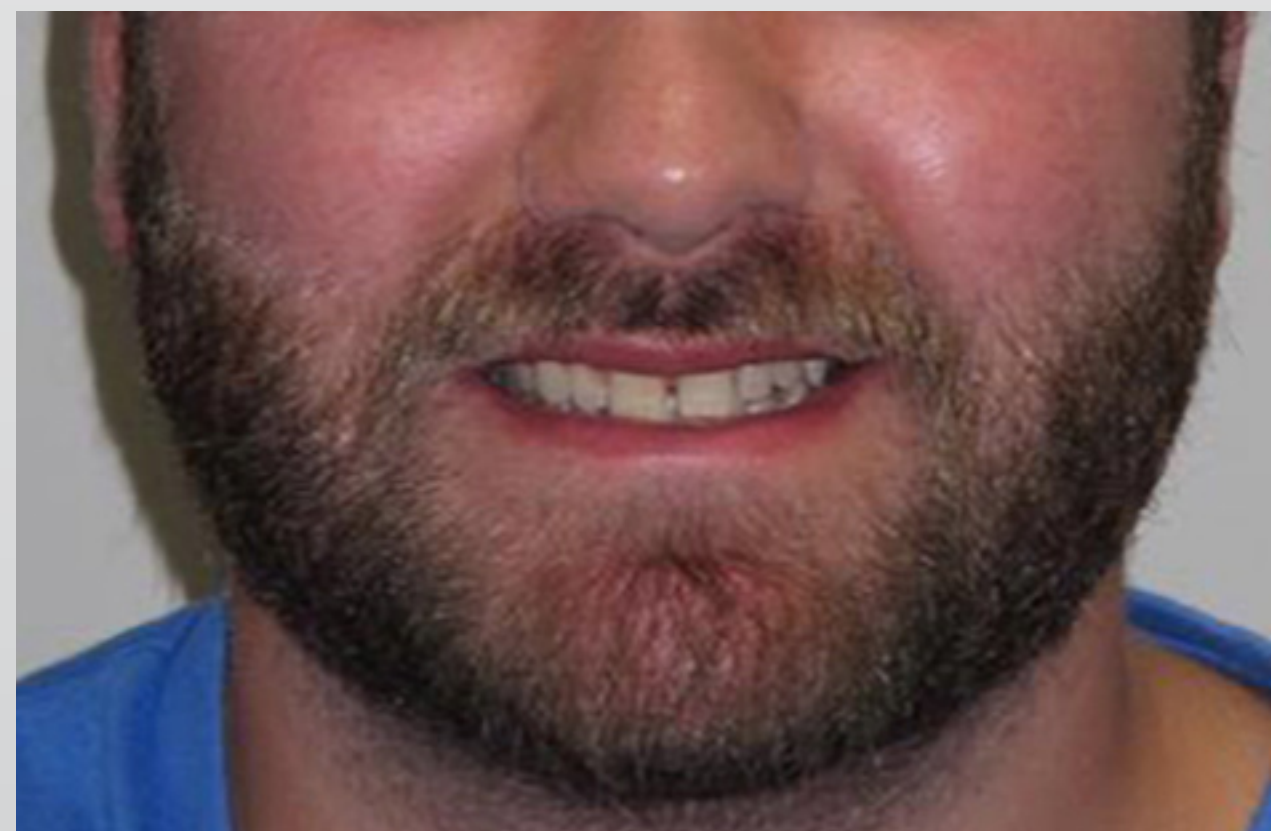

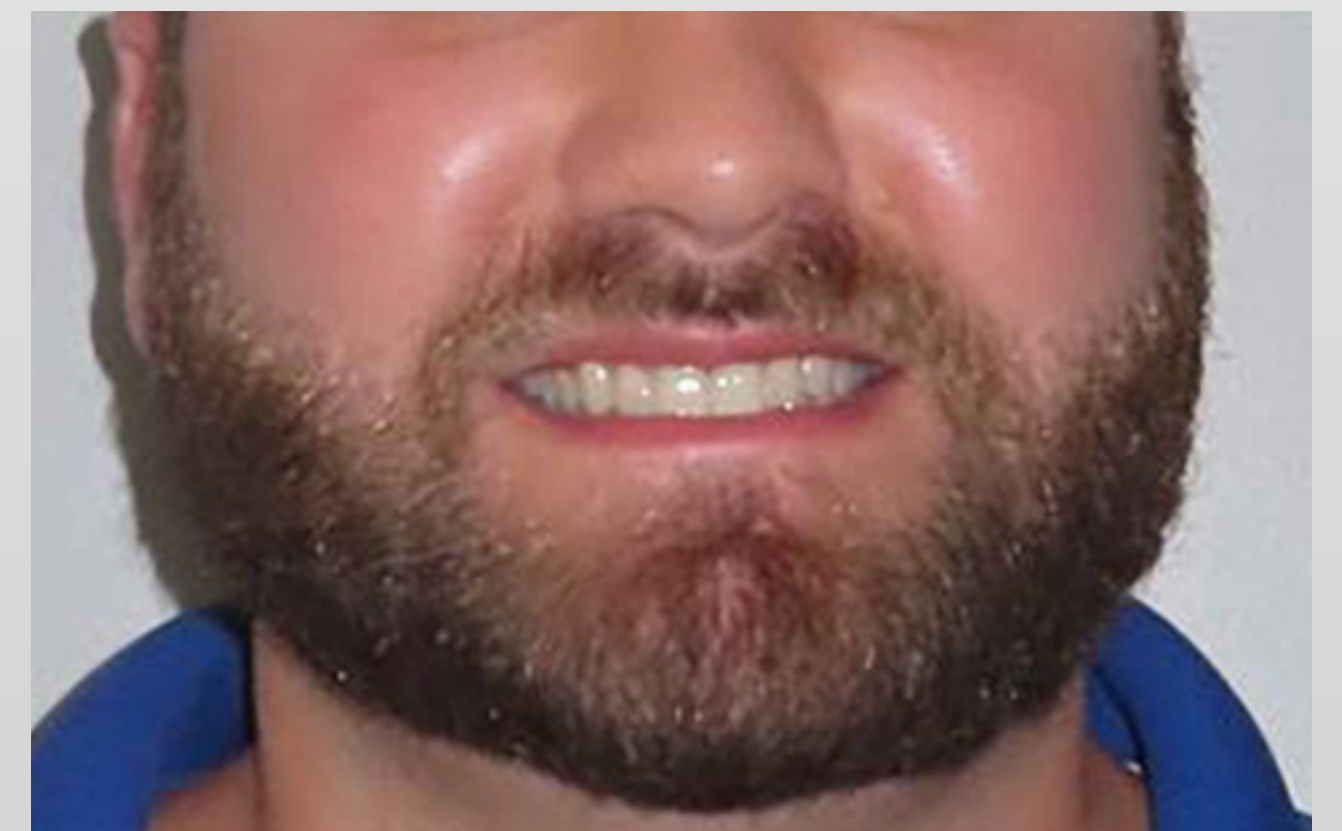

Initial

Final

**Occlusal –
maxillary**



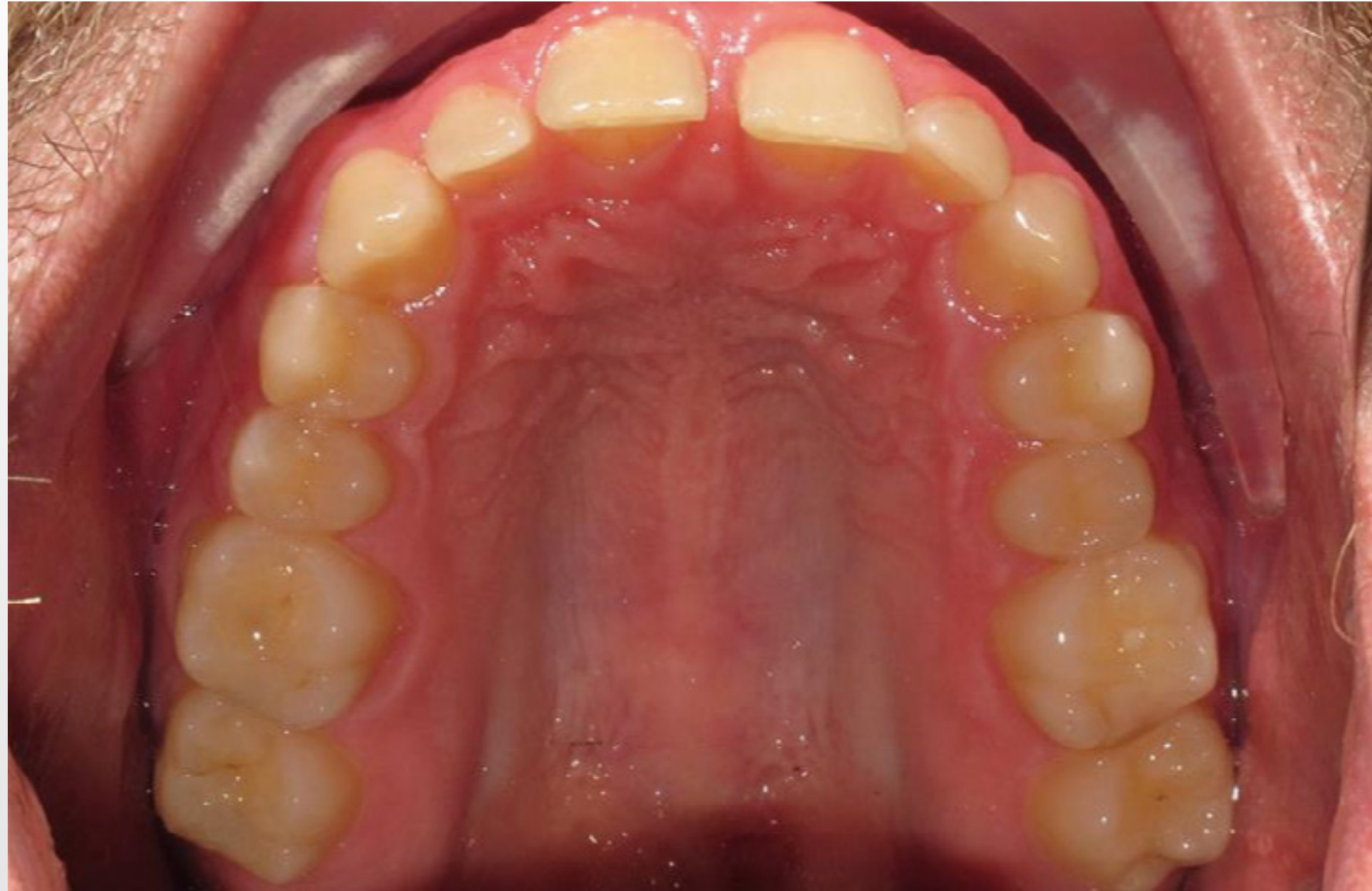

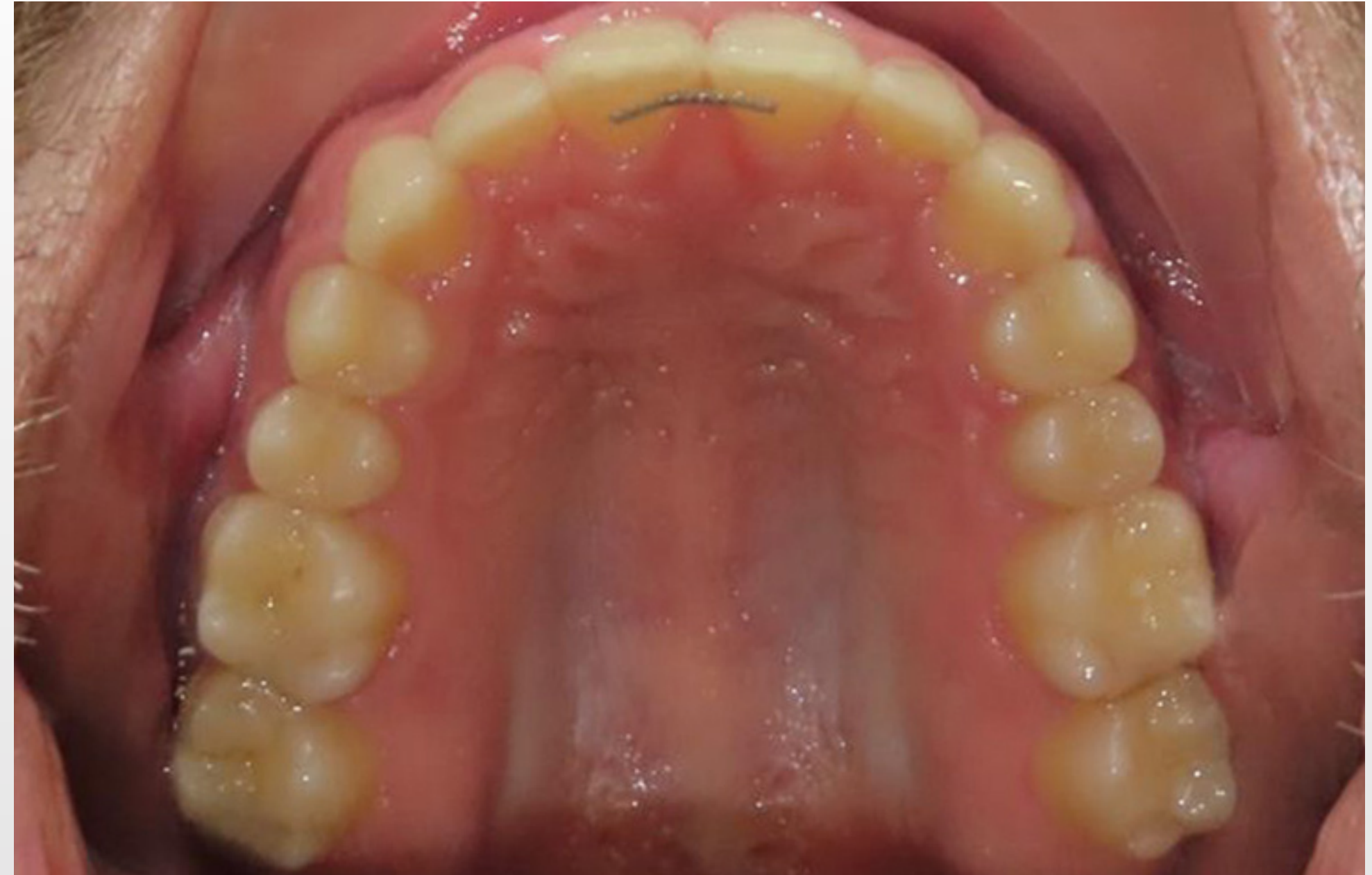

**Occlusal –
mandibular**



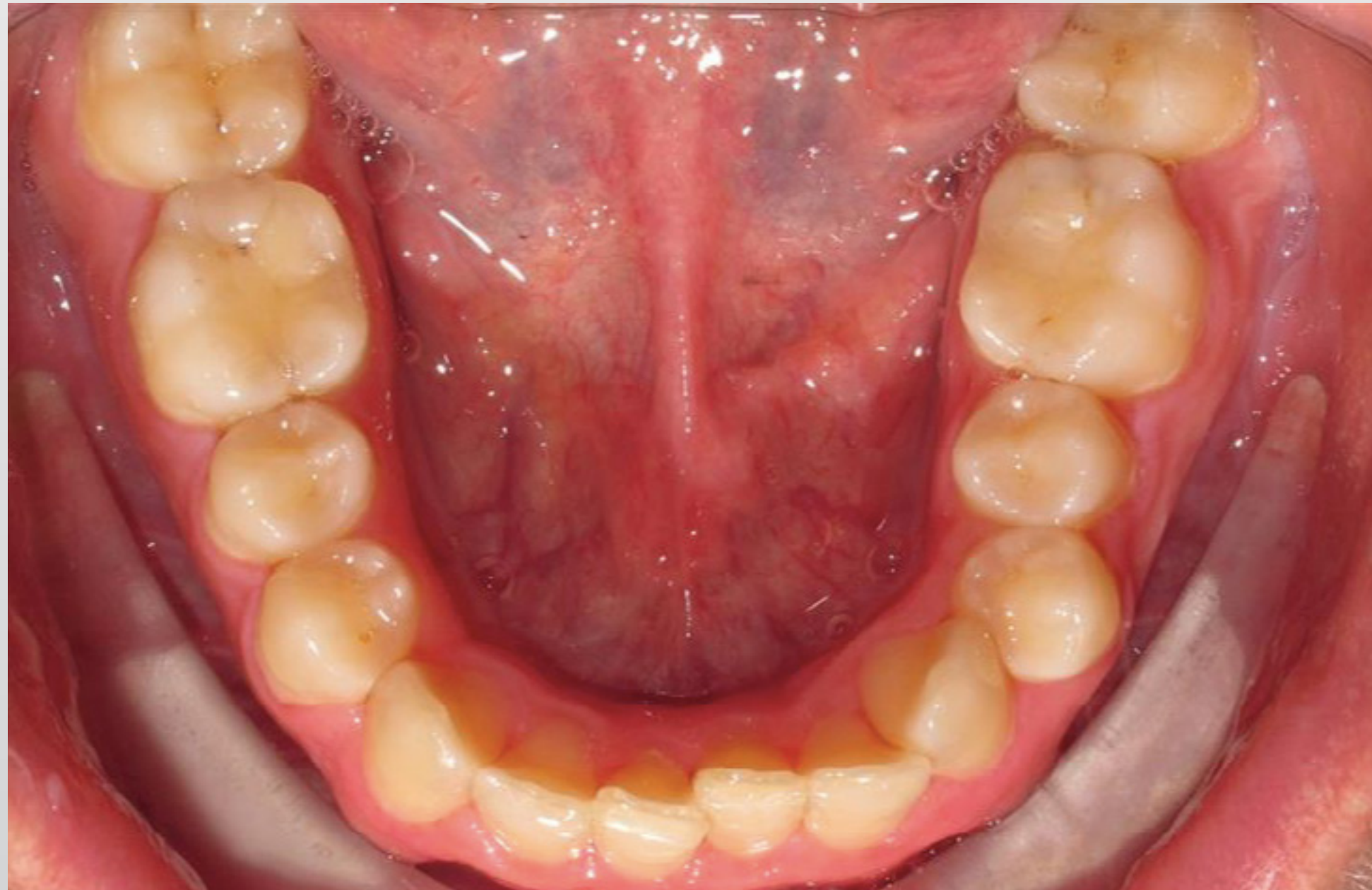

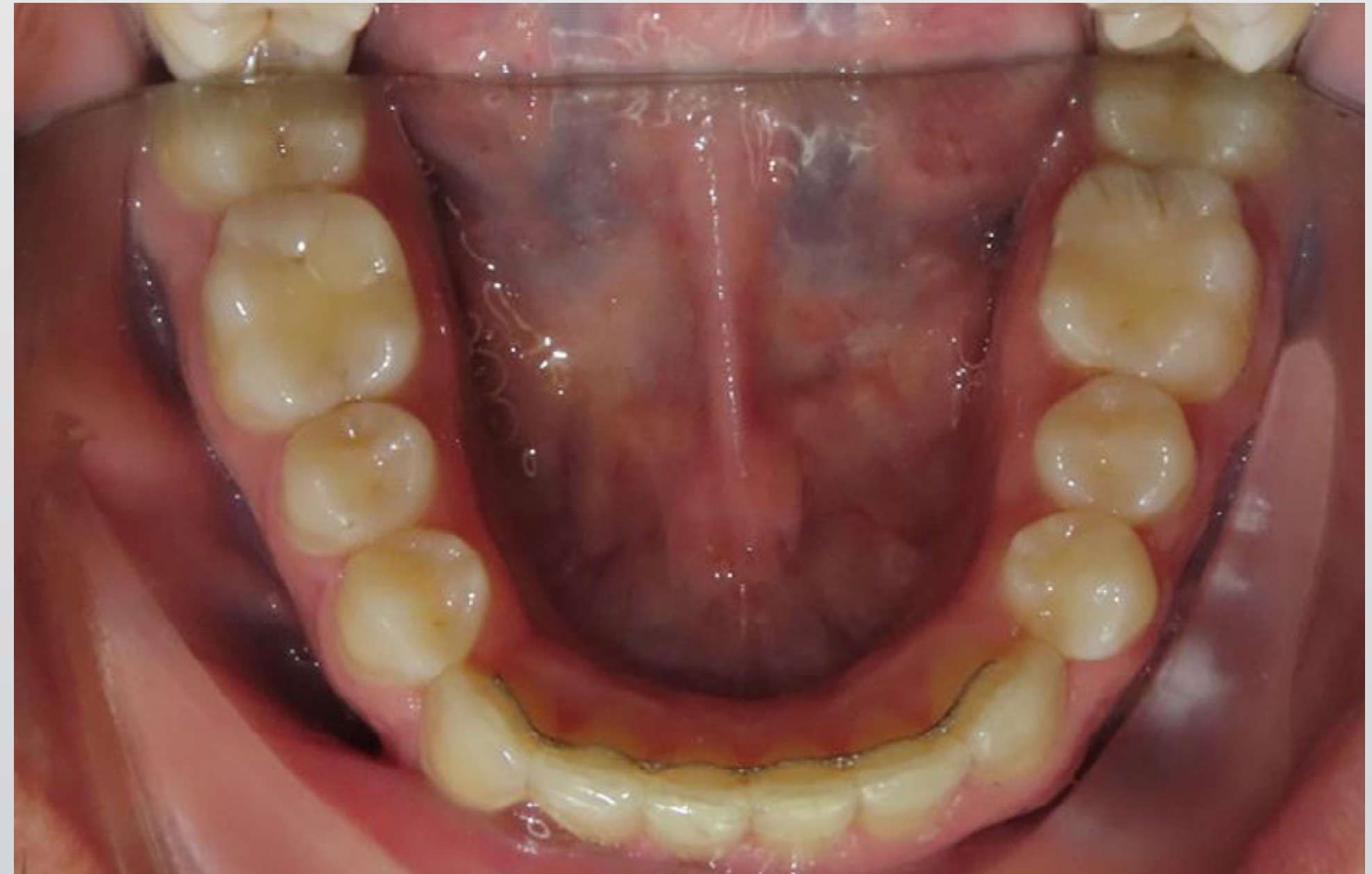

Initial

Final

**Retracted
buccal – right**



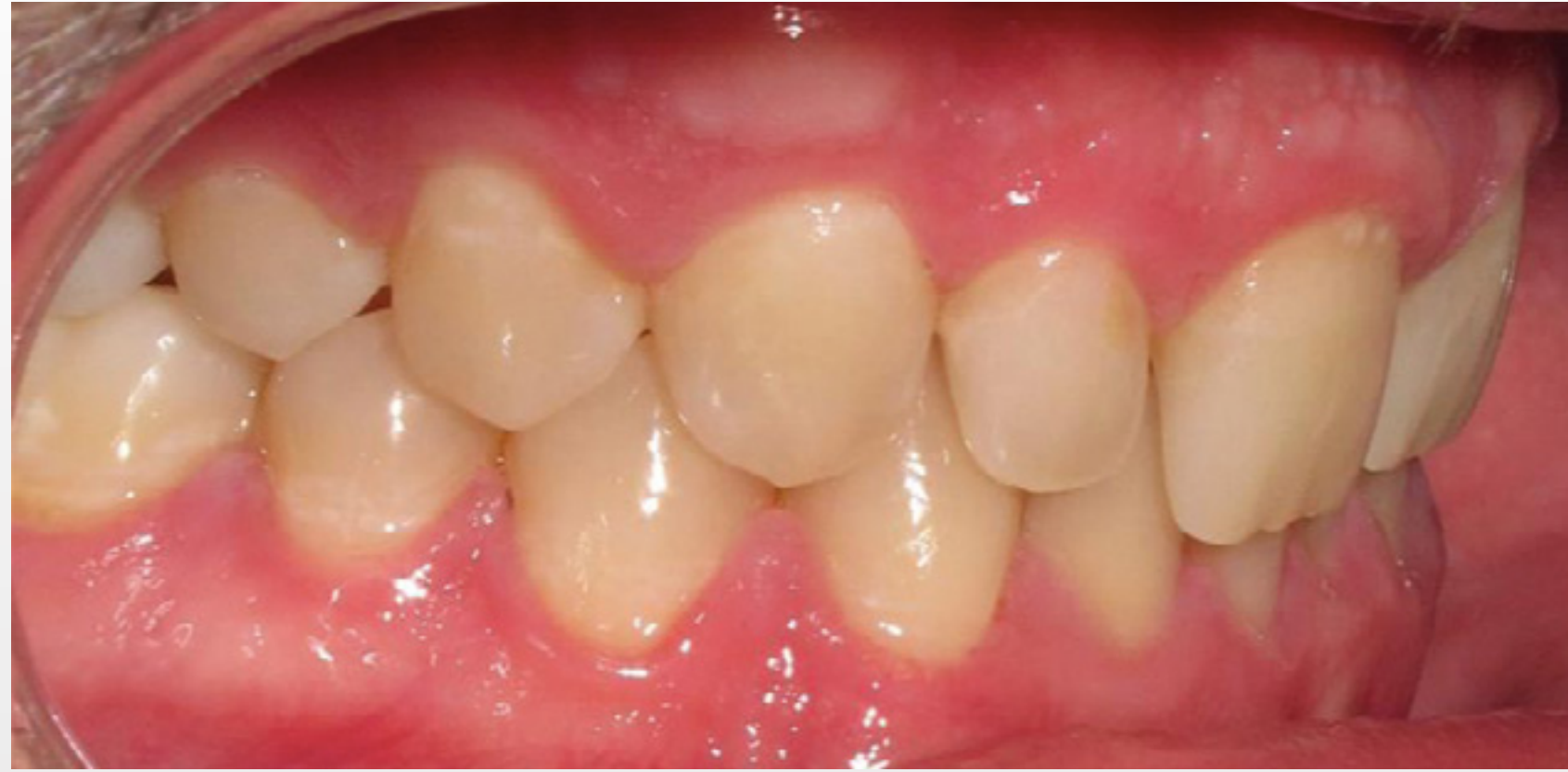

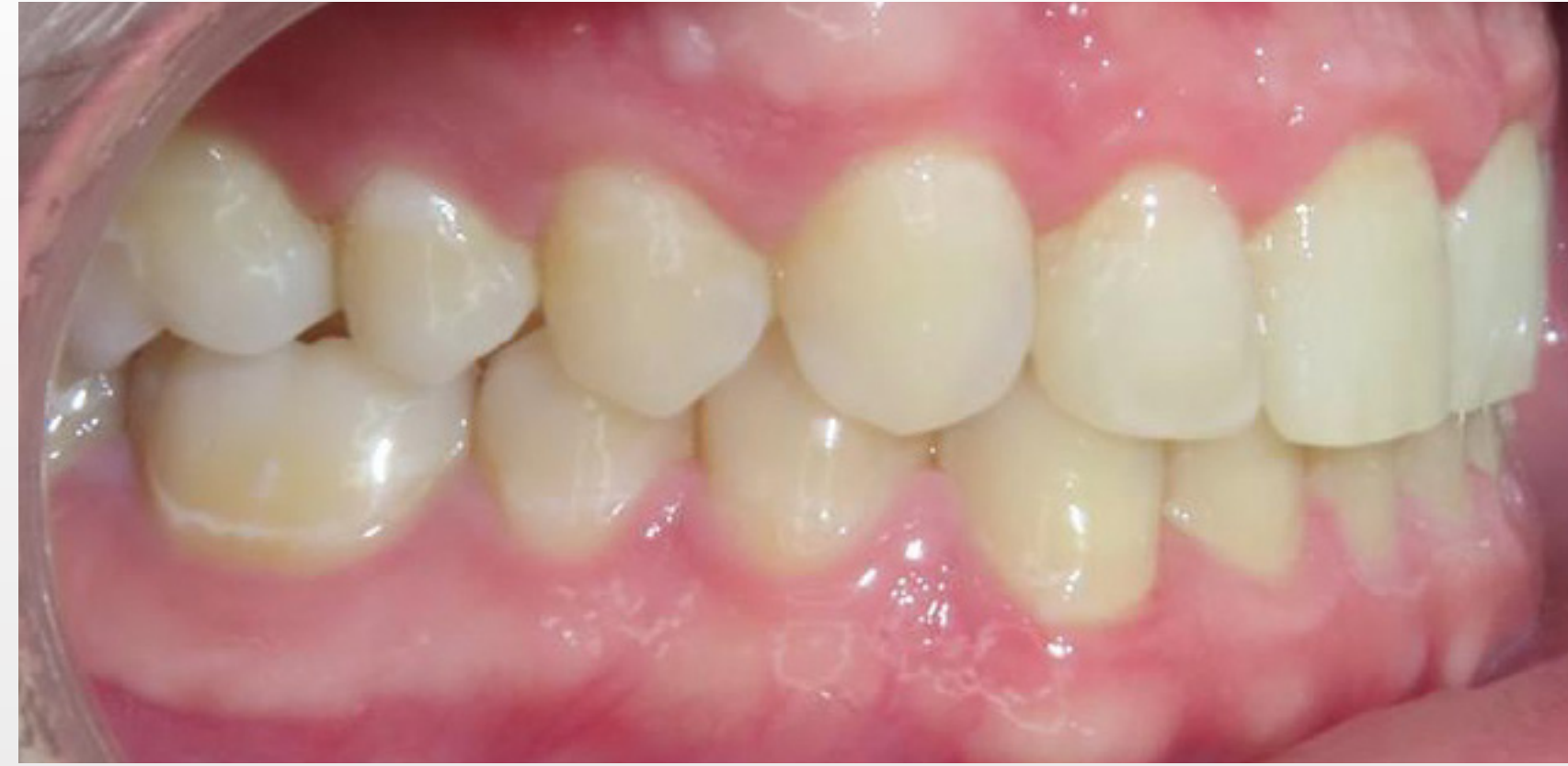

**Retracted
anterior biting**



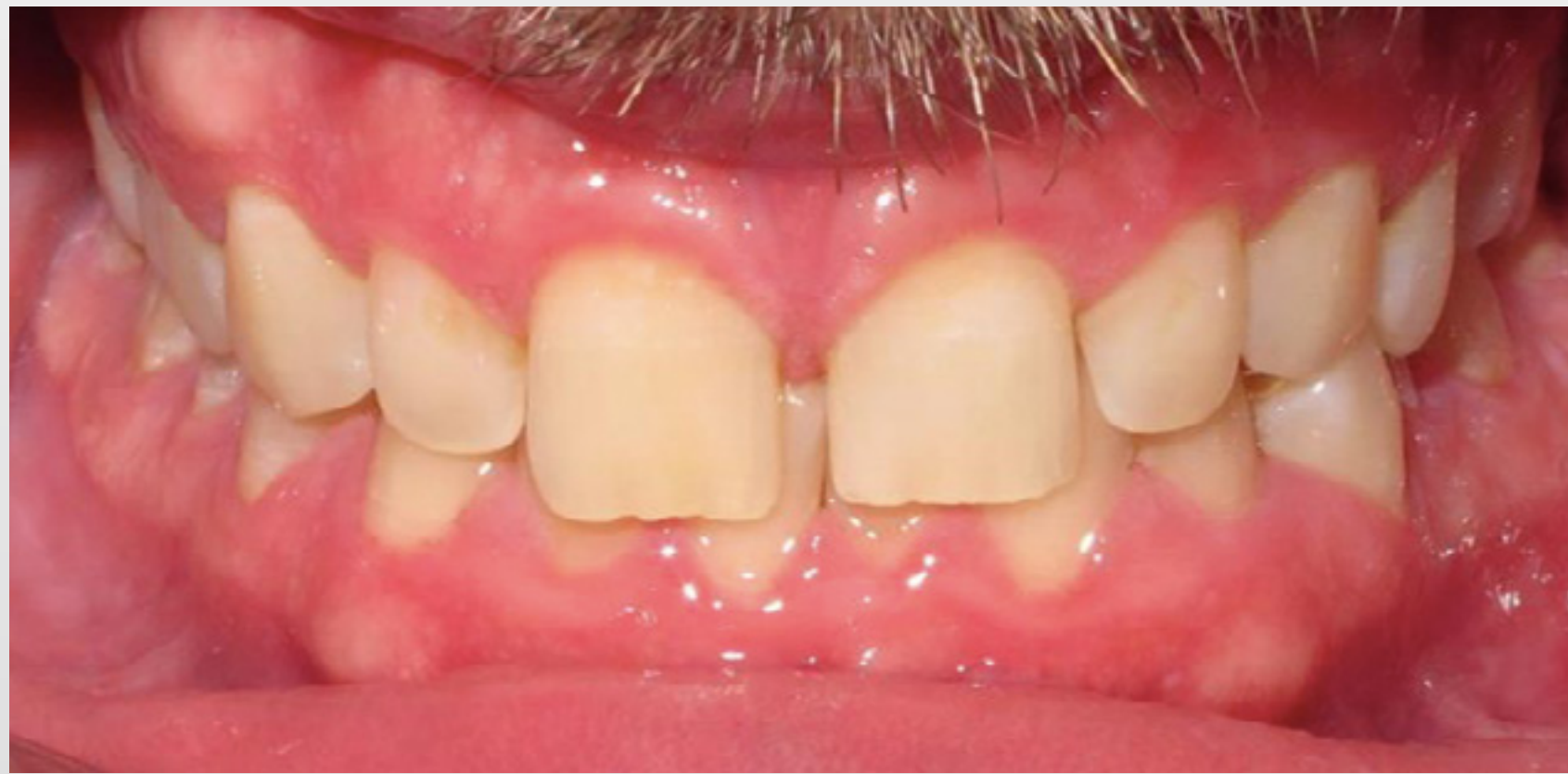

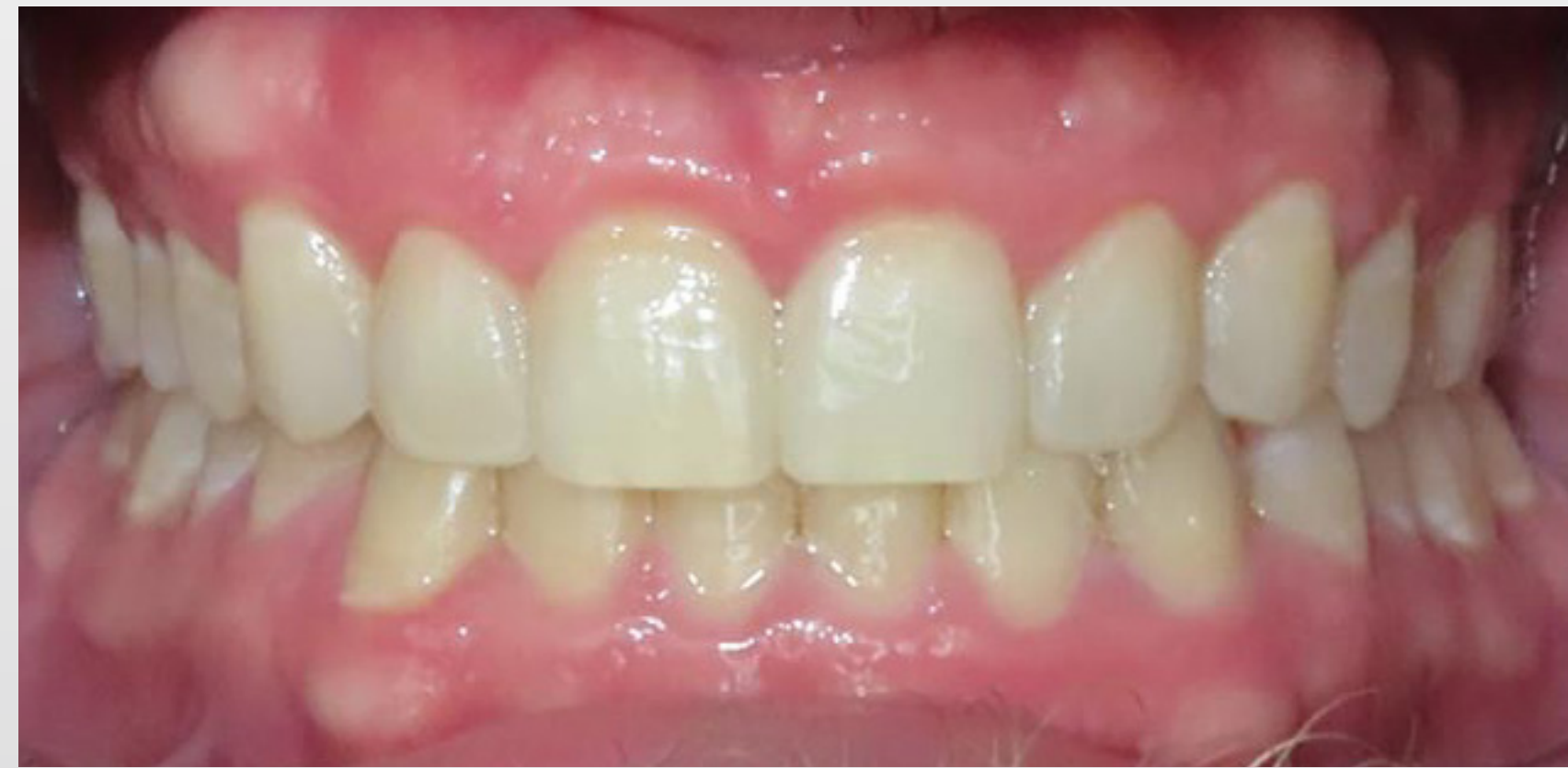

**Retracted
buccal – left**



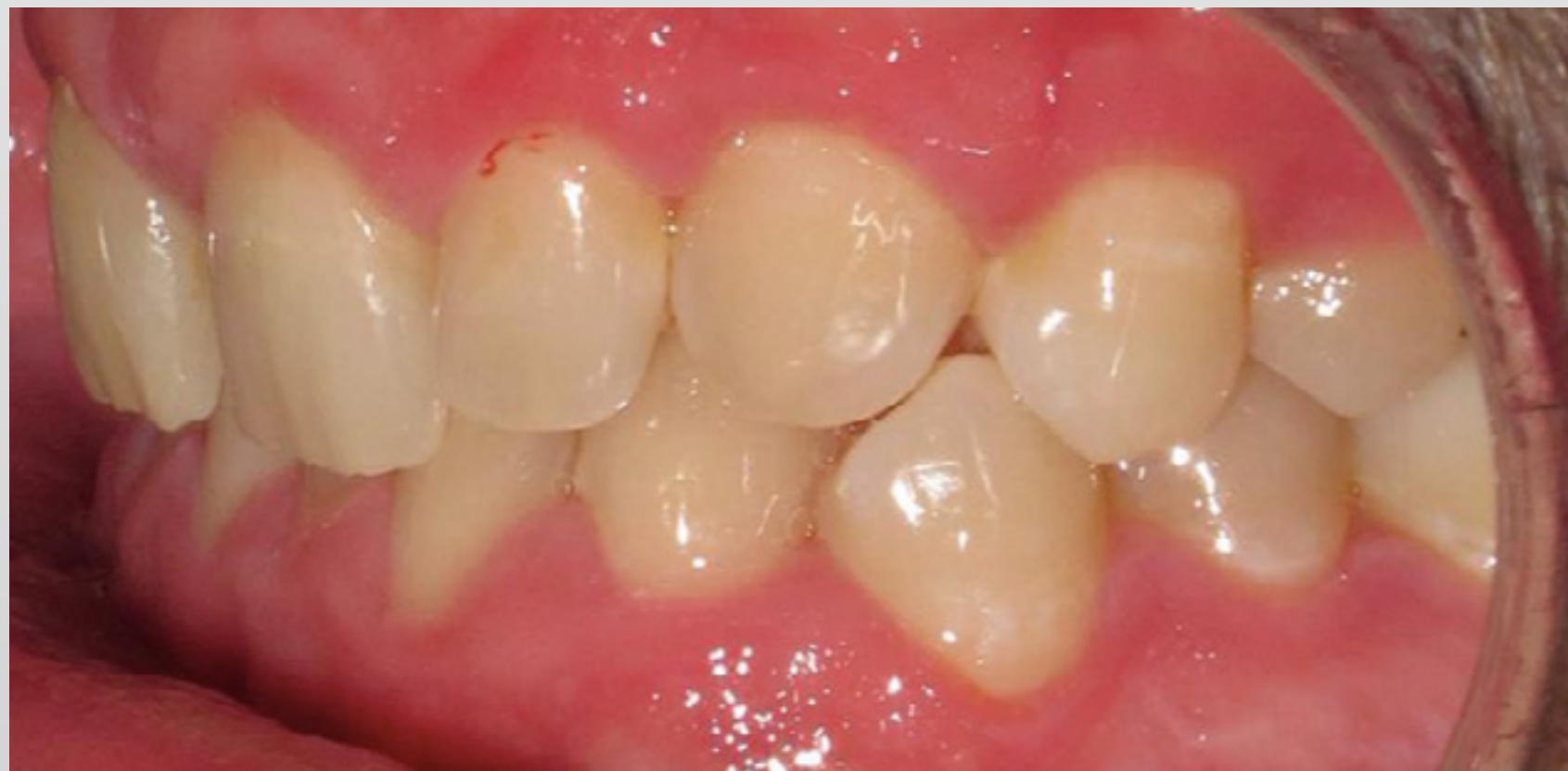

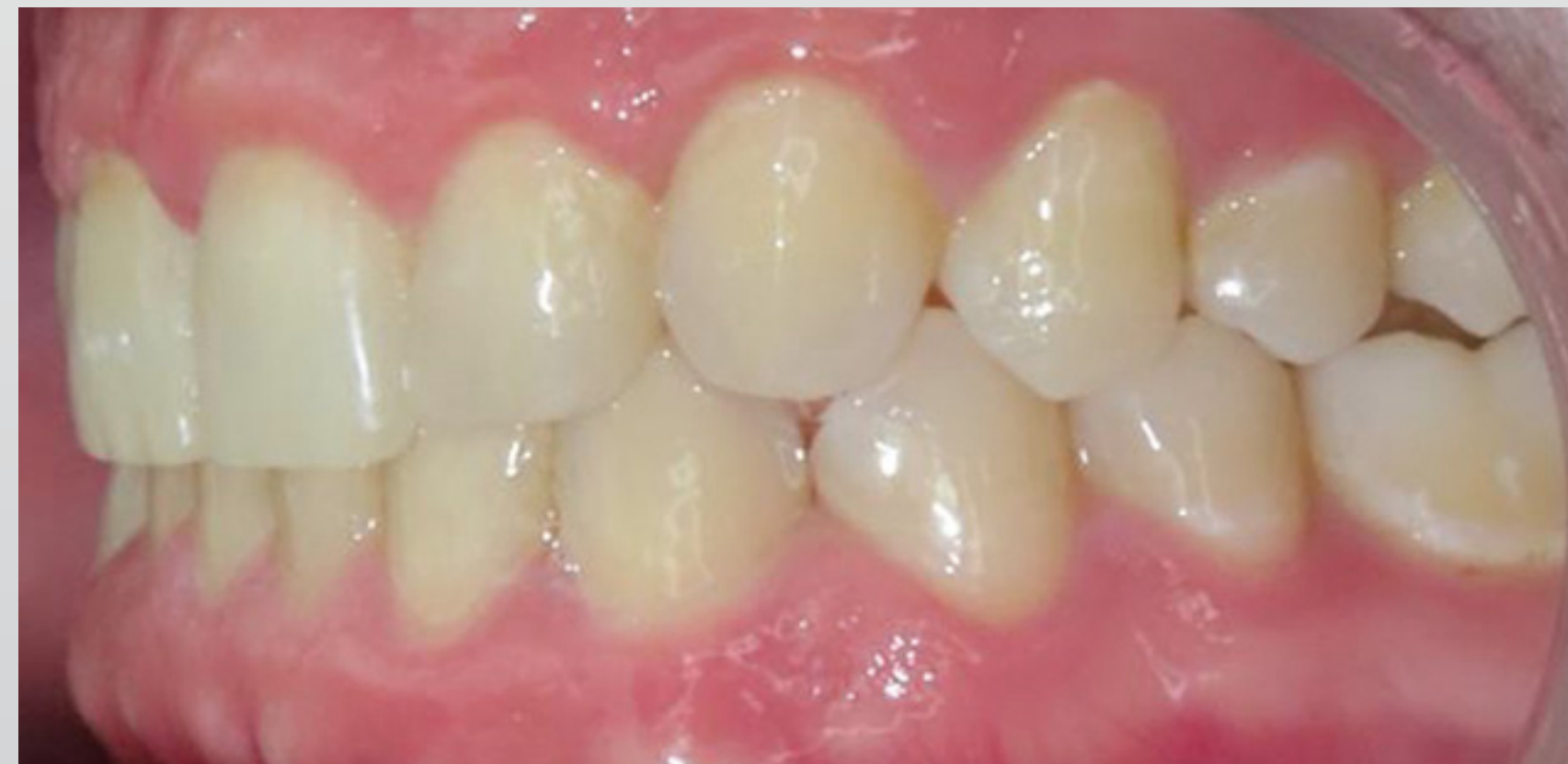

Panoramic radiograph

Open

Initial



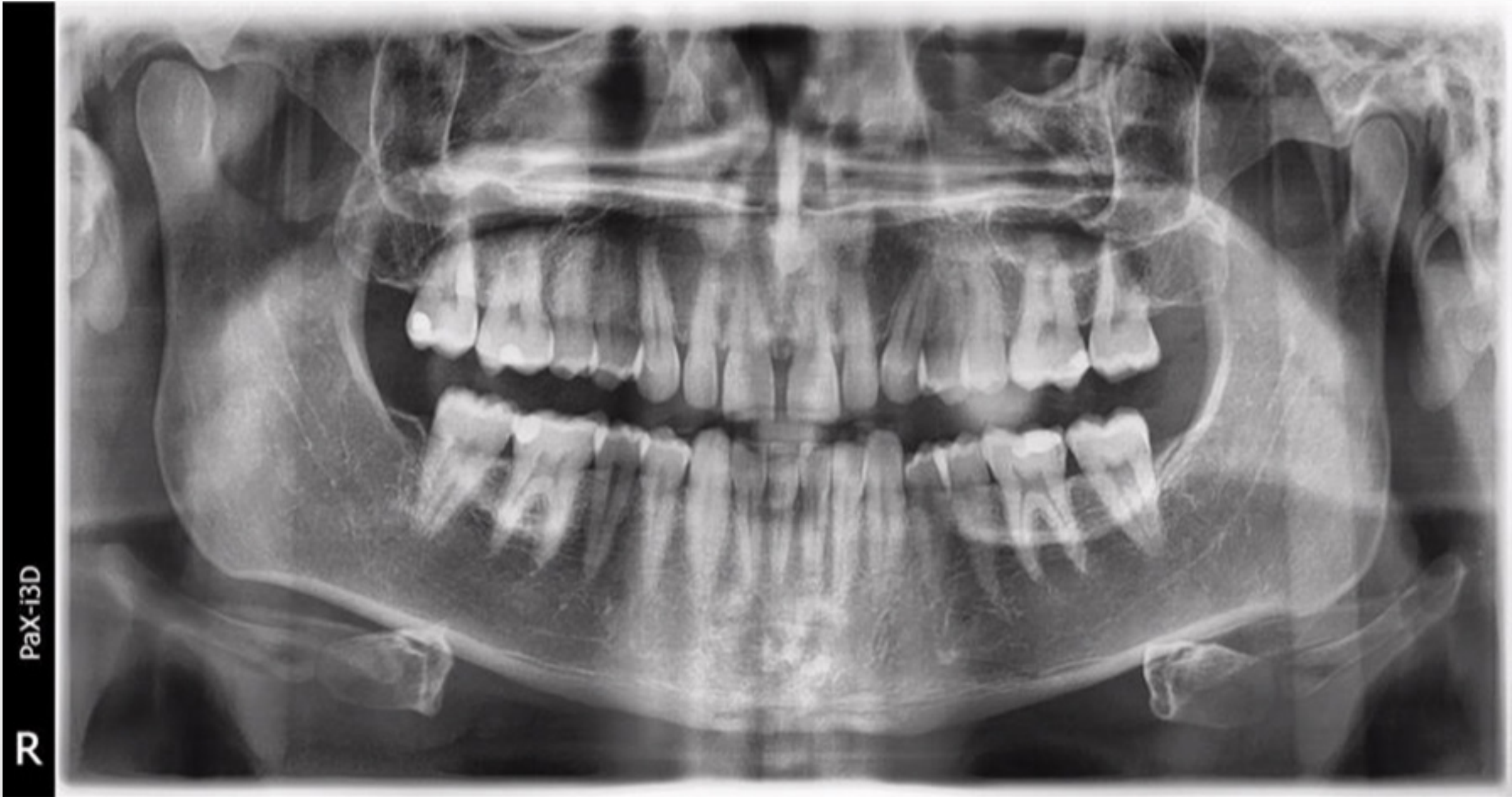

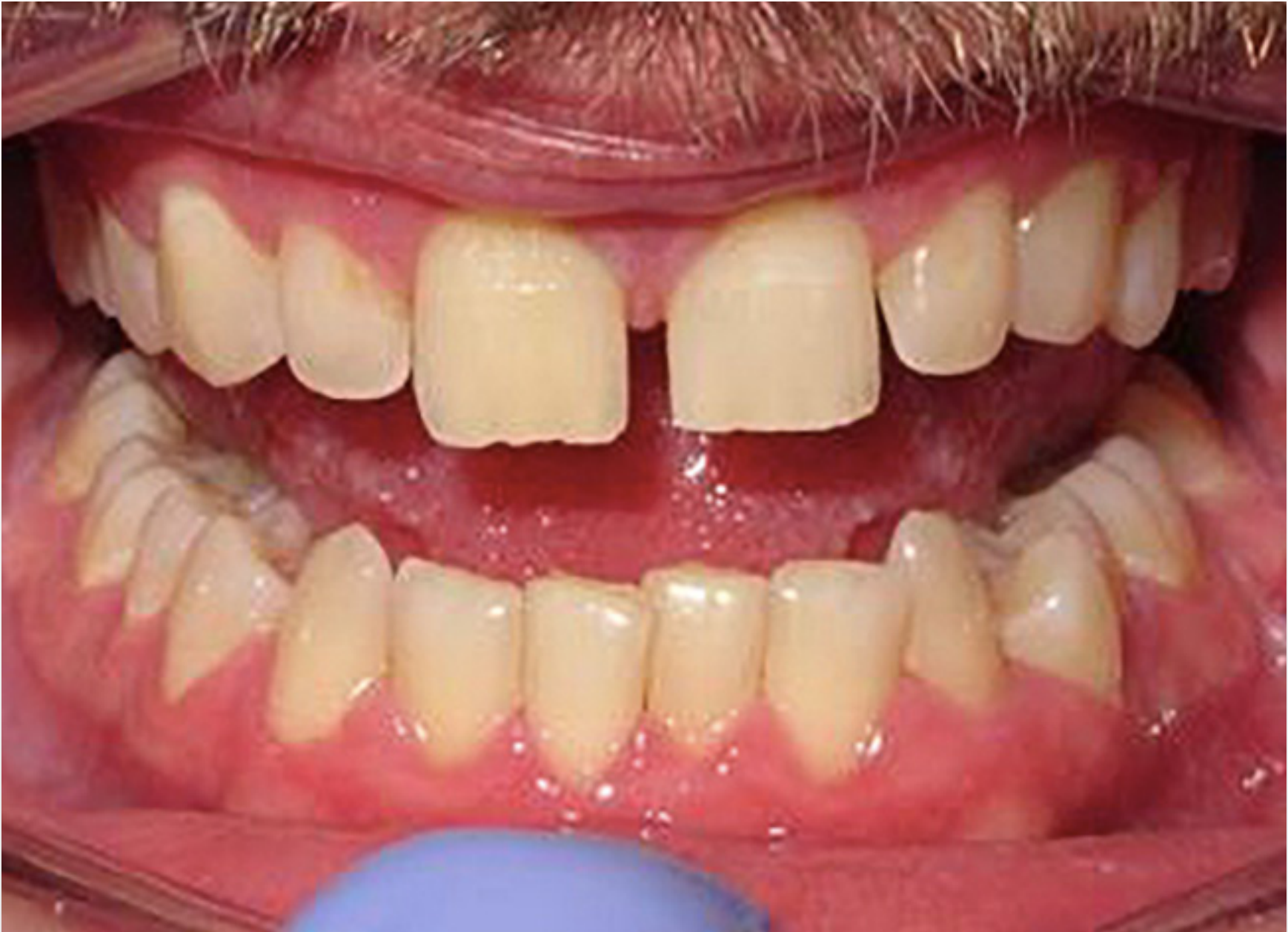

Final



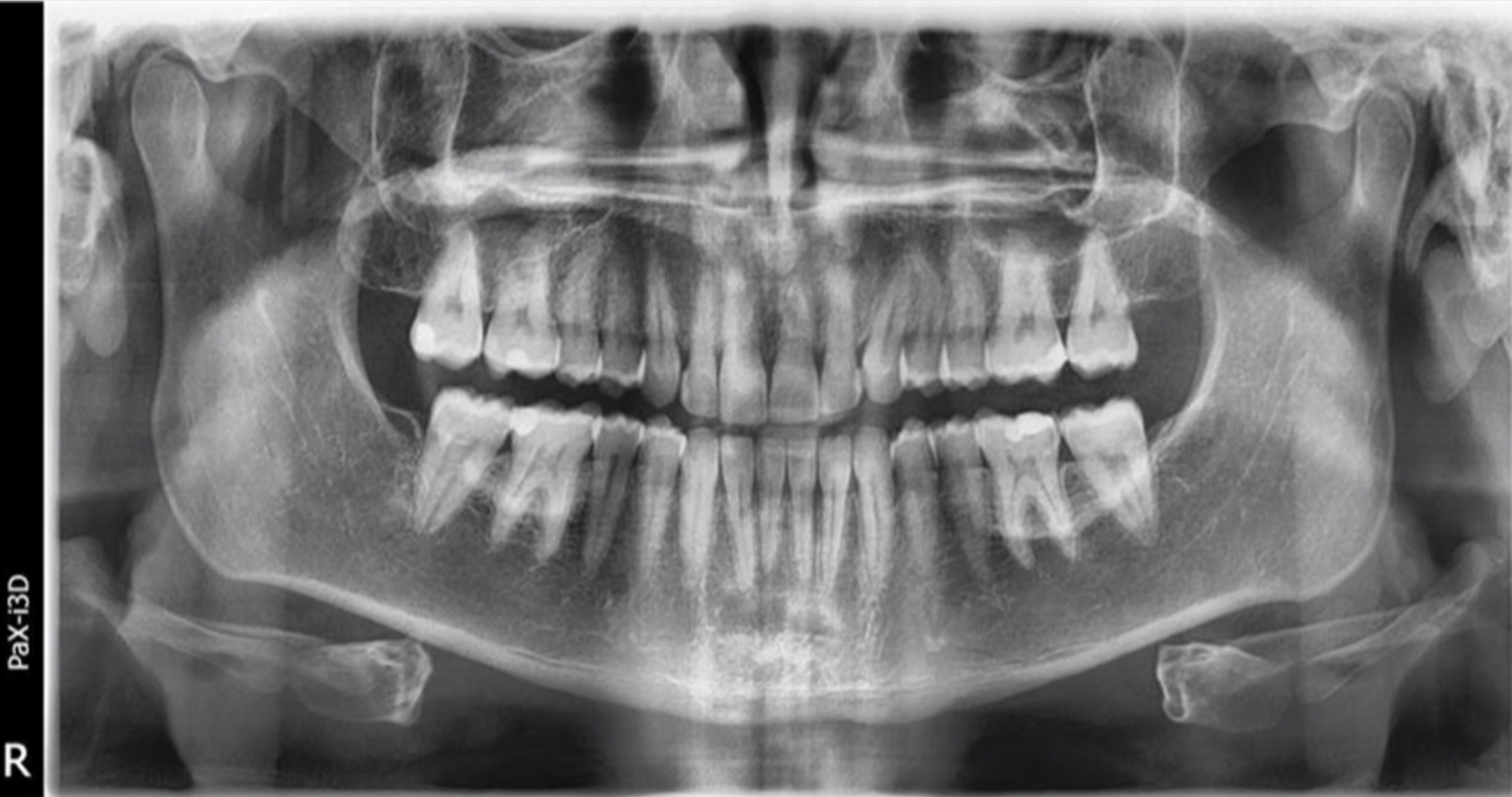

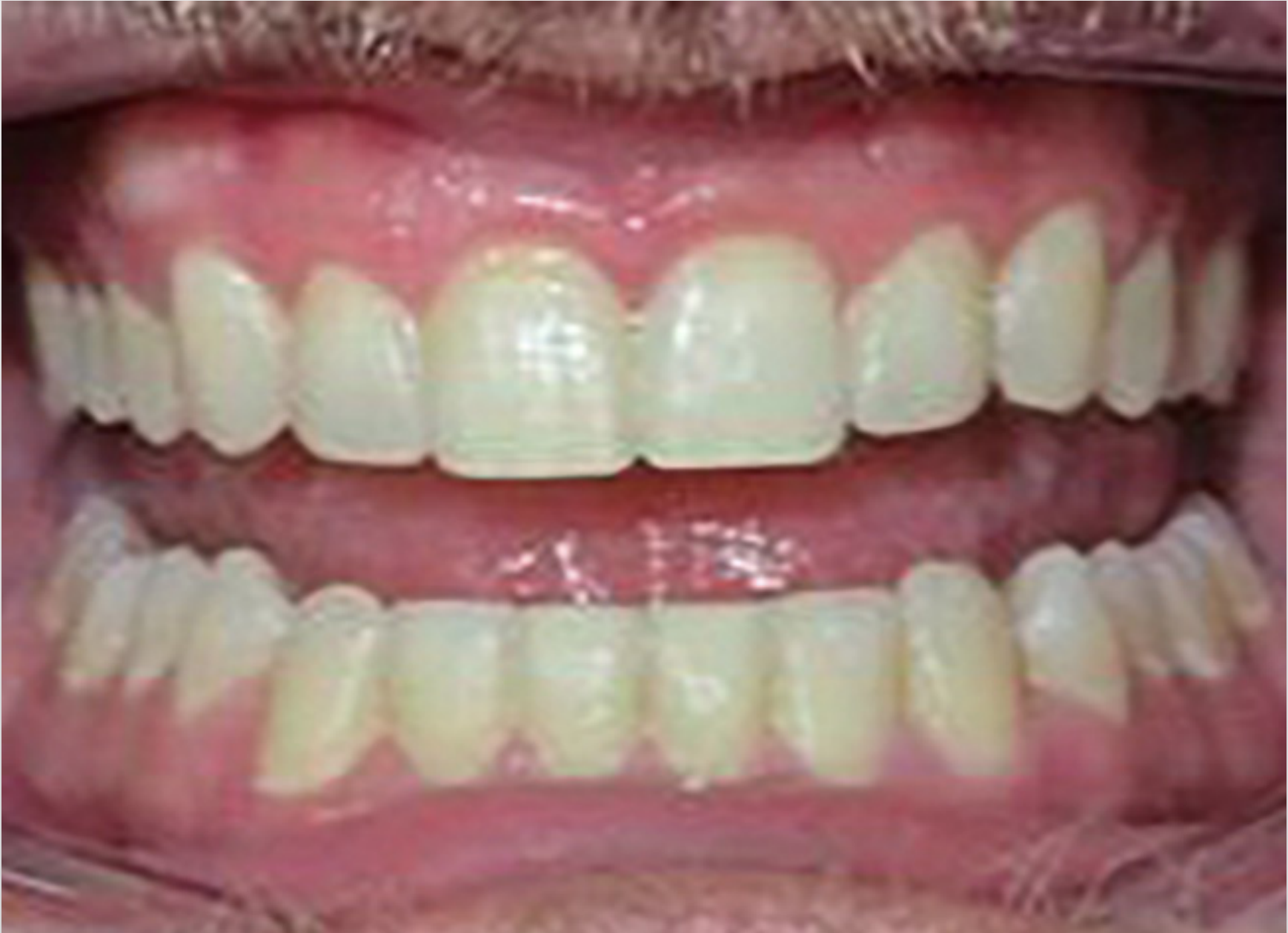

Tx Design Video

- Treatment Plan
- Attachment Strategy
- Key Movements
- Summary of Final Results

Best Fit Overlay

Learn more at **3M.com/ClarityCasesAU**
and **3M.com/ClarityCasesNZ**