

Case Study: 3M™ Clarity™ Aligners

Correction of crowding and space opening for posterior implant

Age: 37

Chief concern: Crowding and space on the lower left 5

Case diagnostics: Moderate overbite, mild maxillary crowding and moderate mandibular crowding, missing lower left 5, Class III occlusion on right with canine relationship and class II on left with canine relationship

Total number of aligners: 59
(33 initial Tx Design, 26 refinement)

Wear interval: Weekly

Treatment time: 14 months

Case courtesy of:
Dr. Lisa Davison
Powell, OH – USA

Initial

Final

Profile at rest



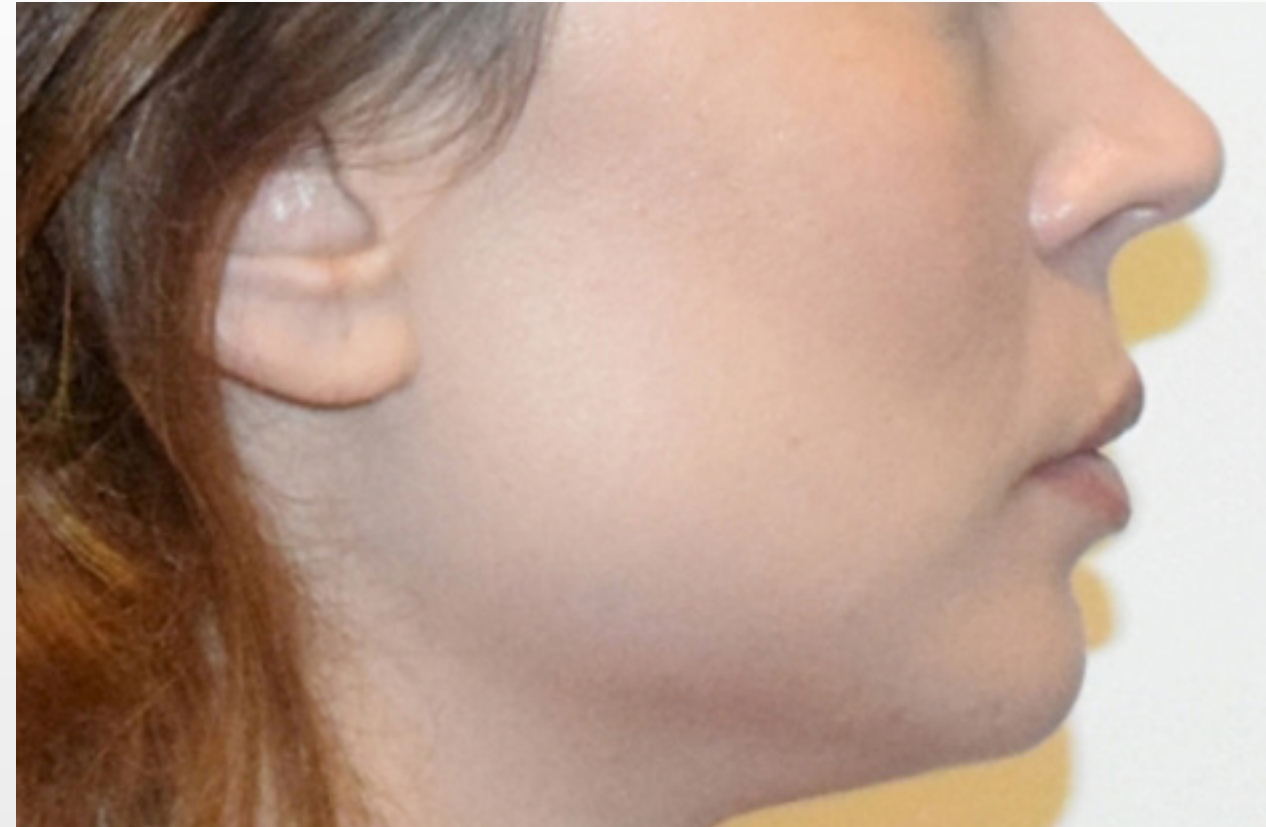

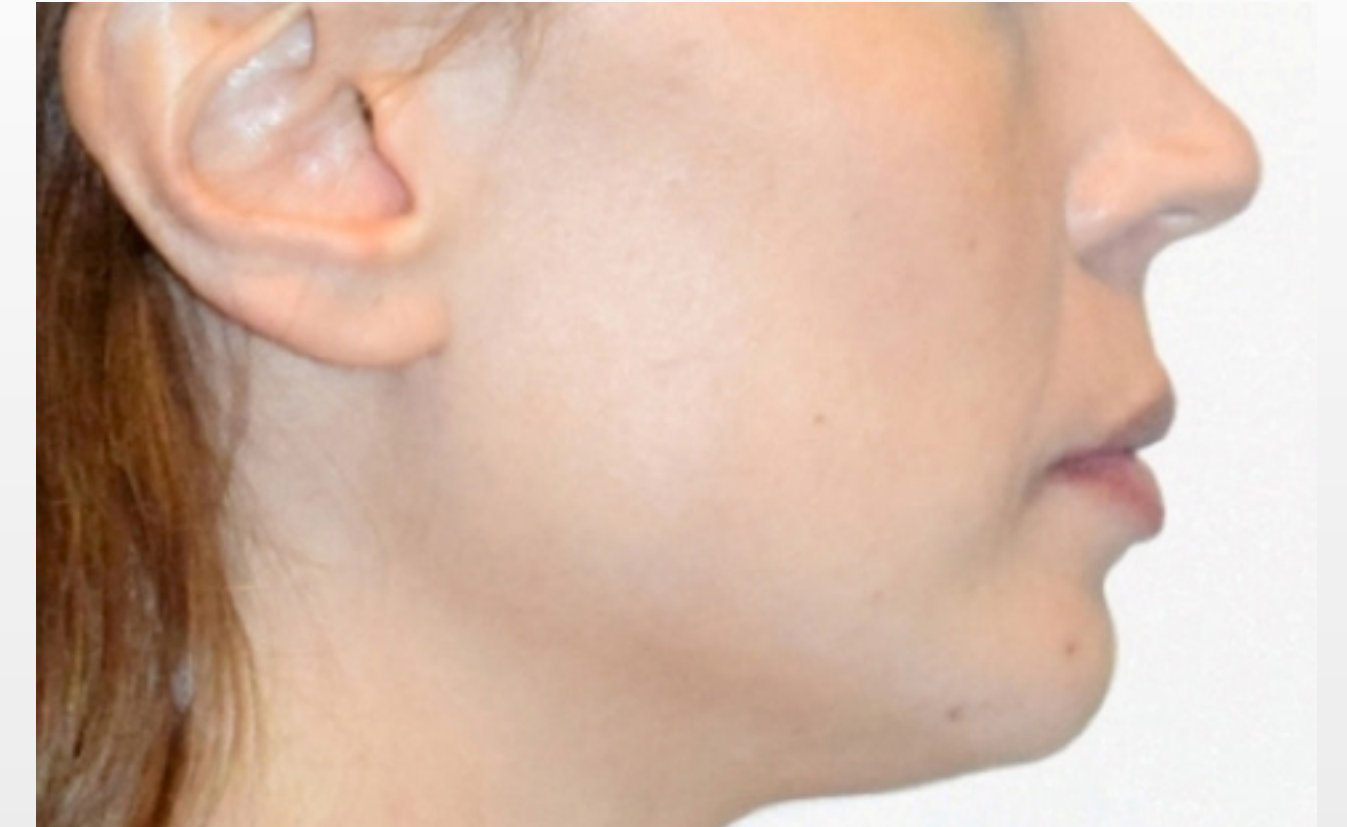

Face at rest



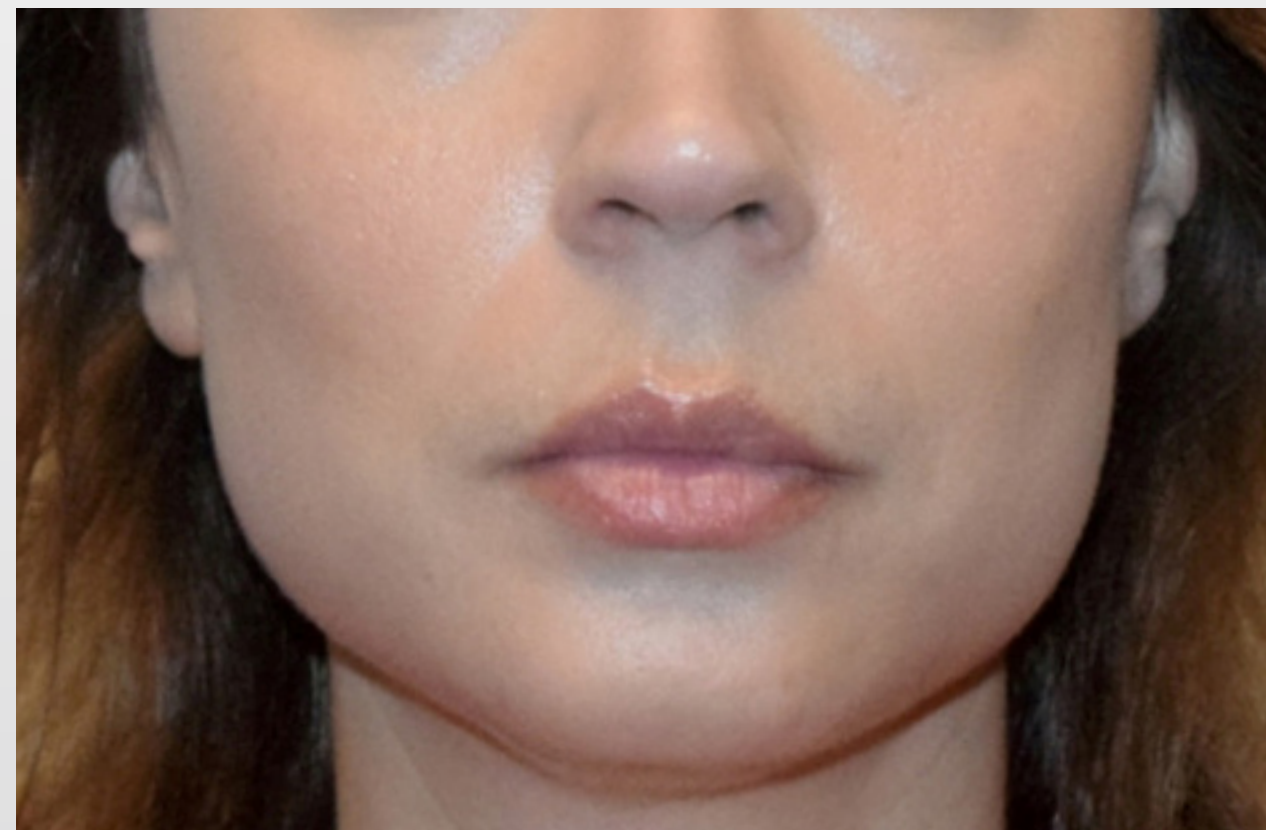

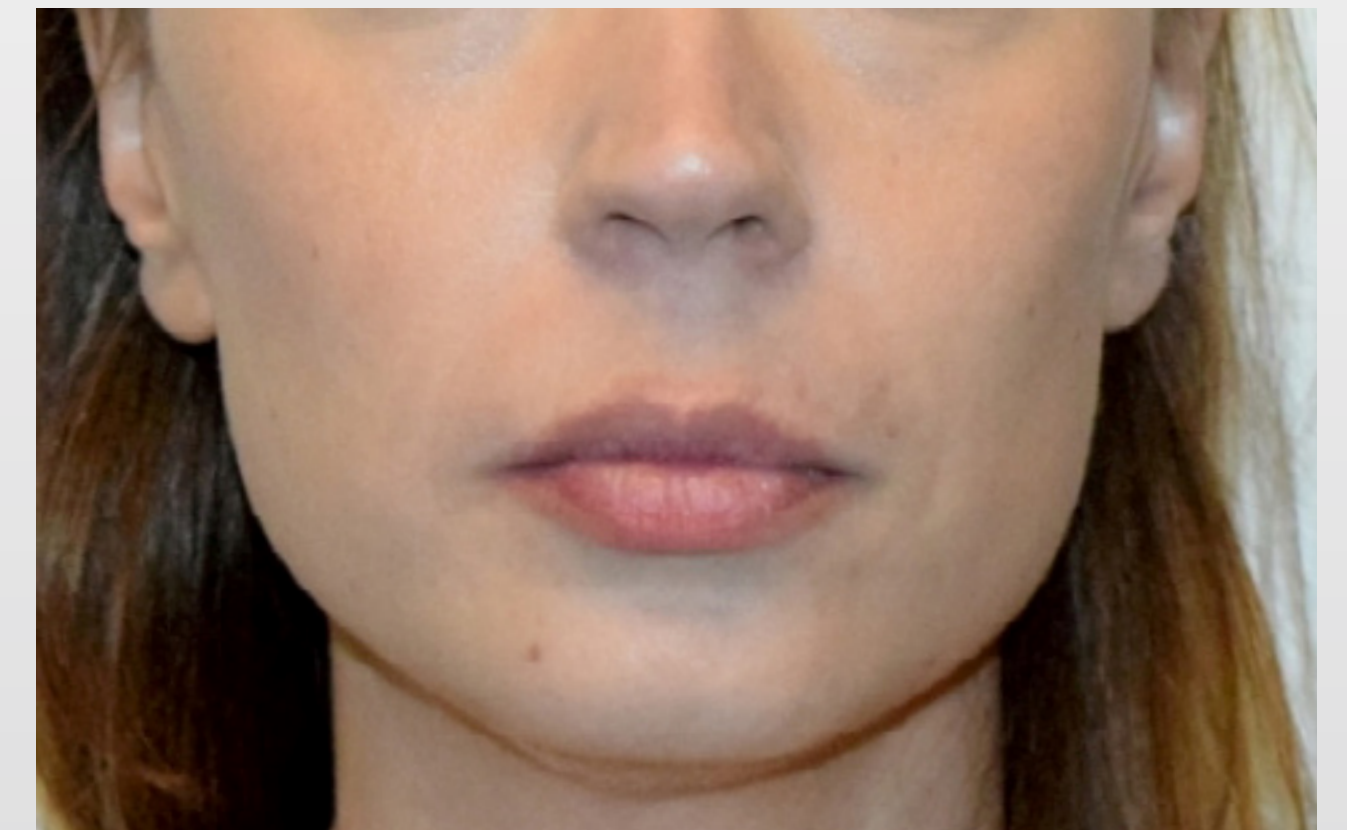

Face smiling



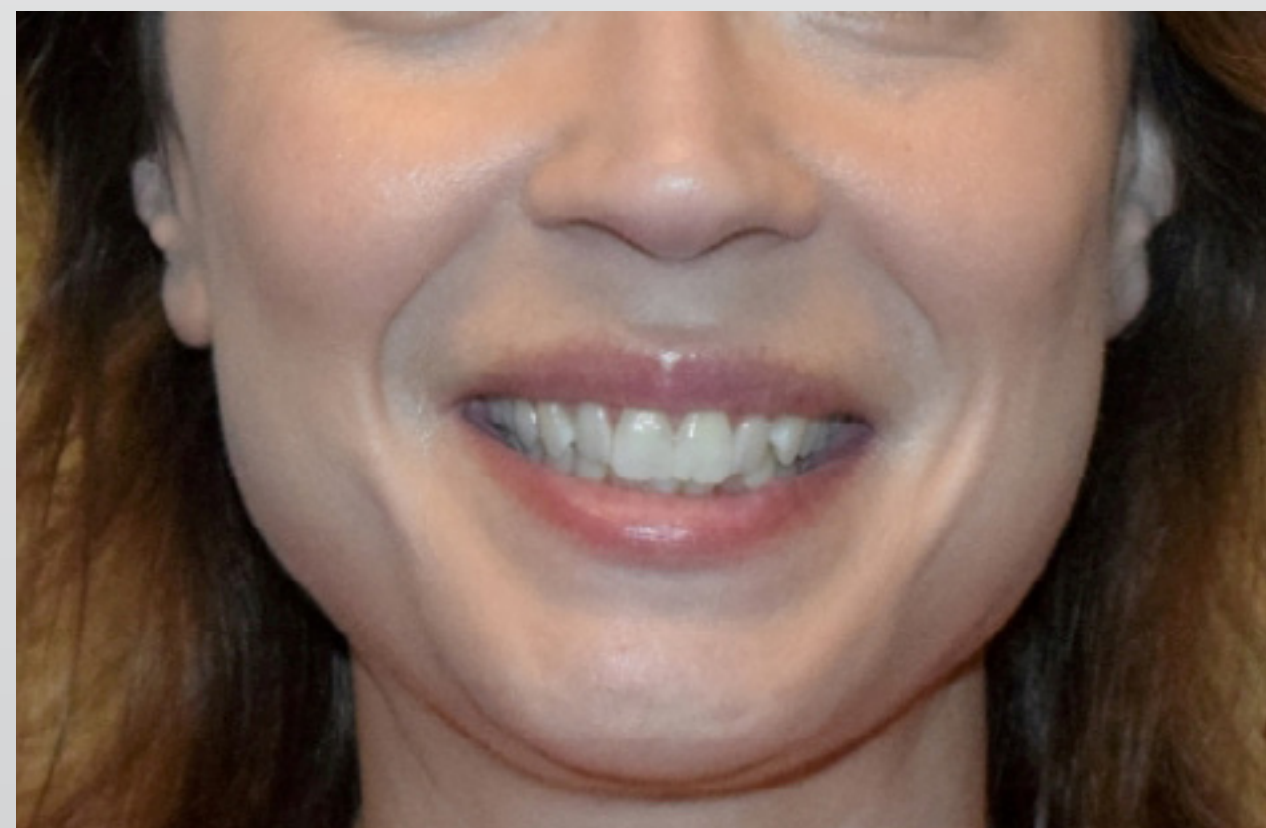

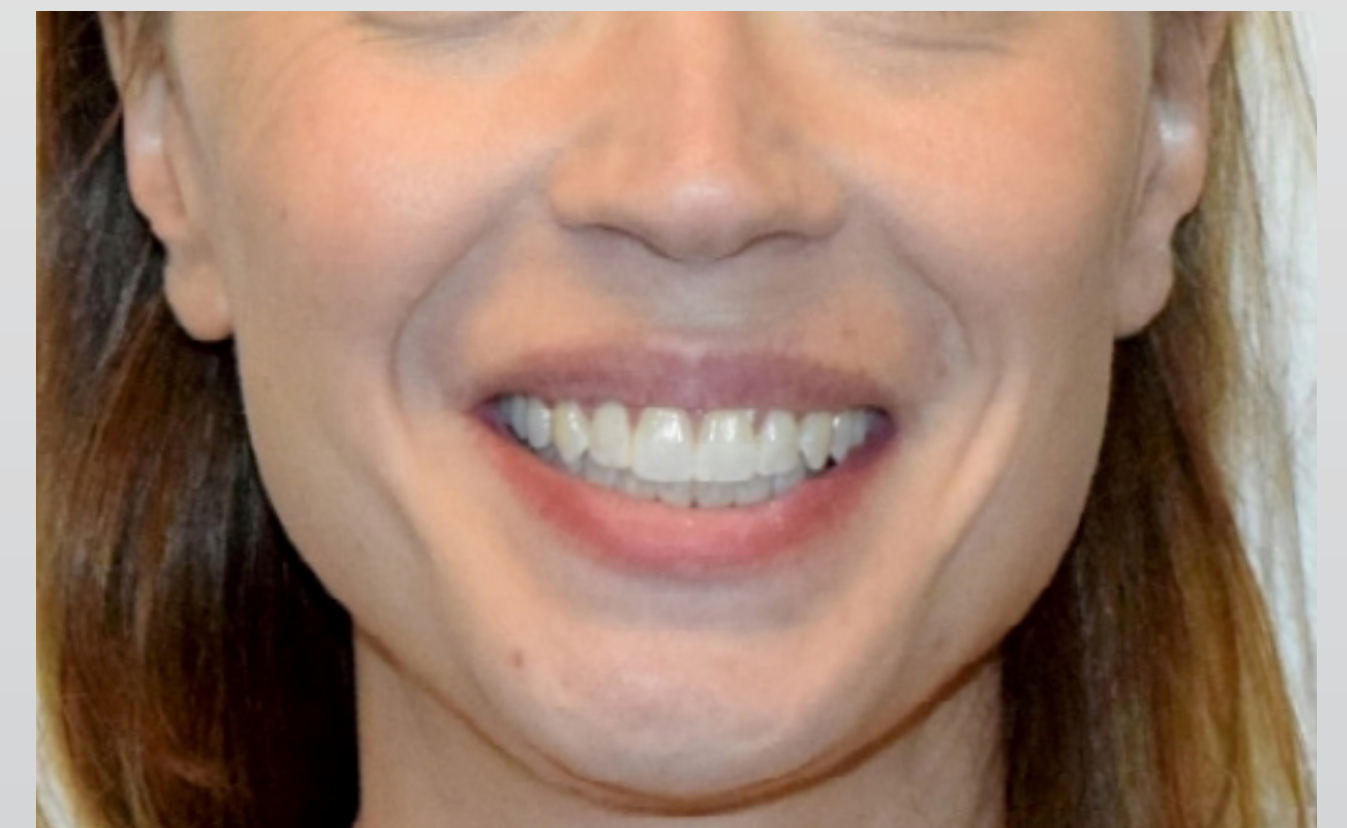

Initial

Final

**Occlusal –
maxillary**



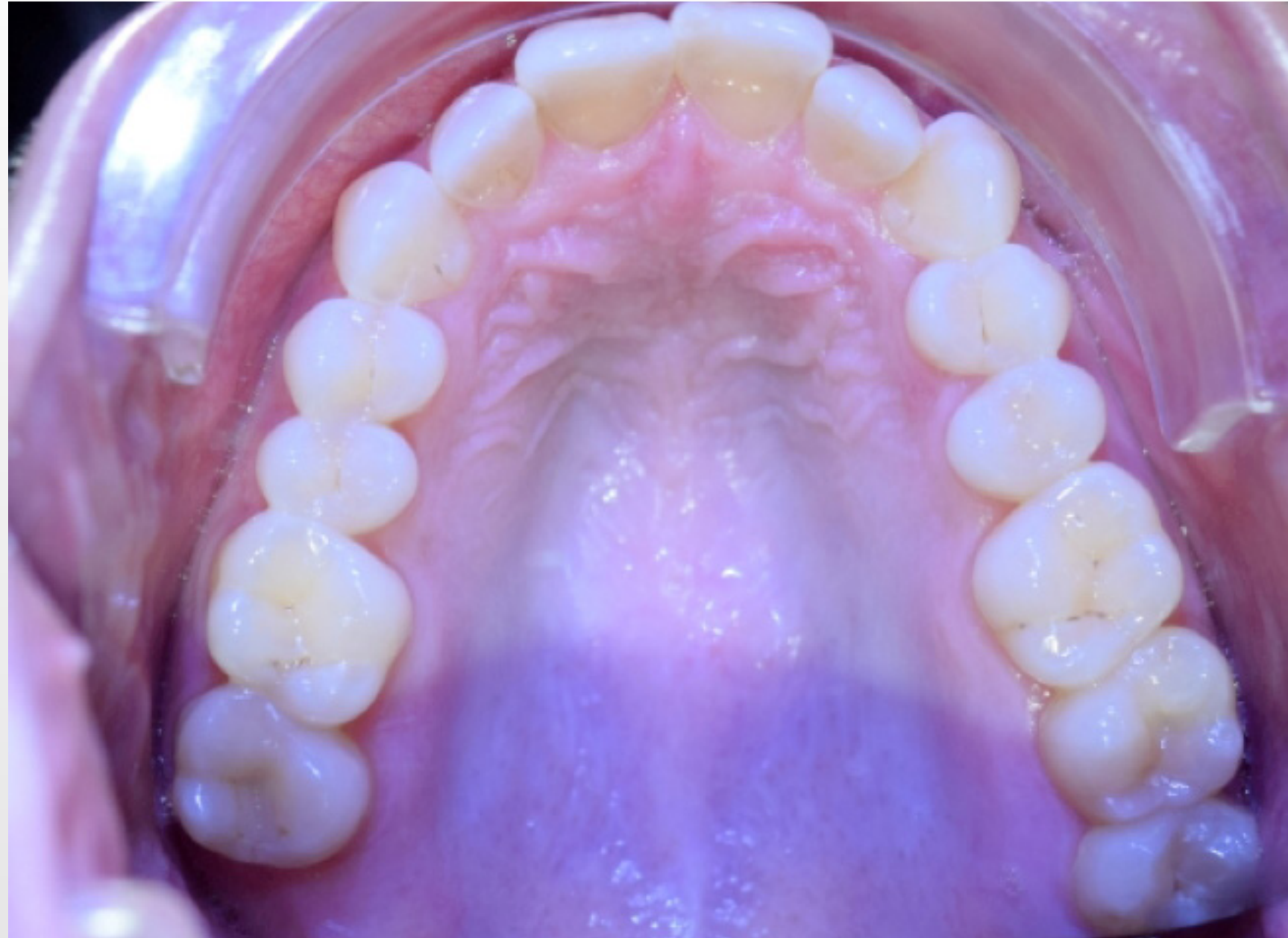

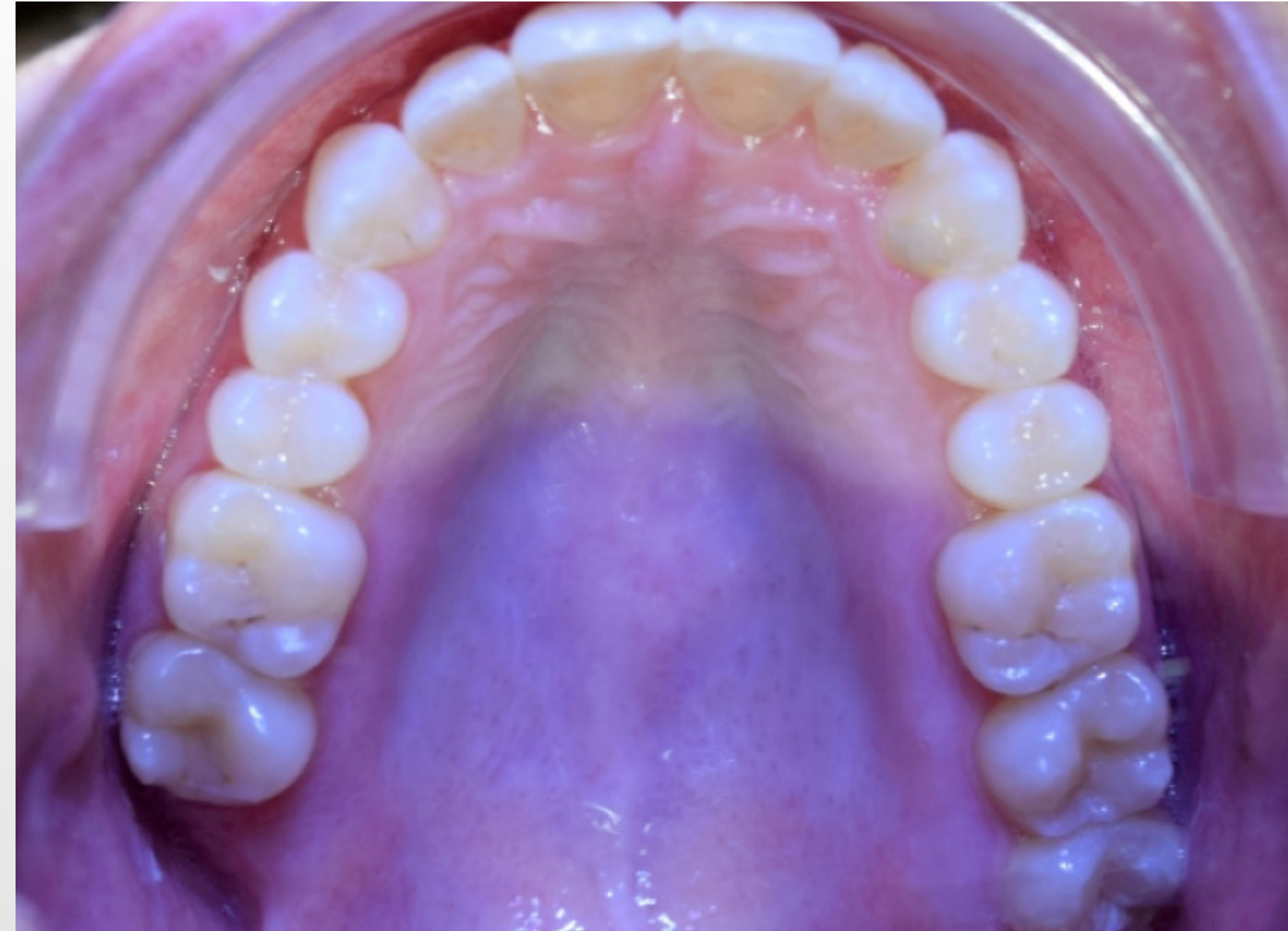

**Occlusal –
mandibular**



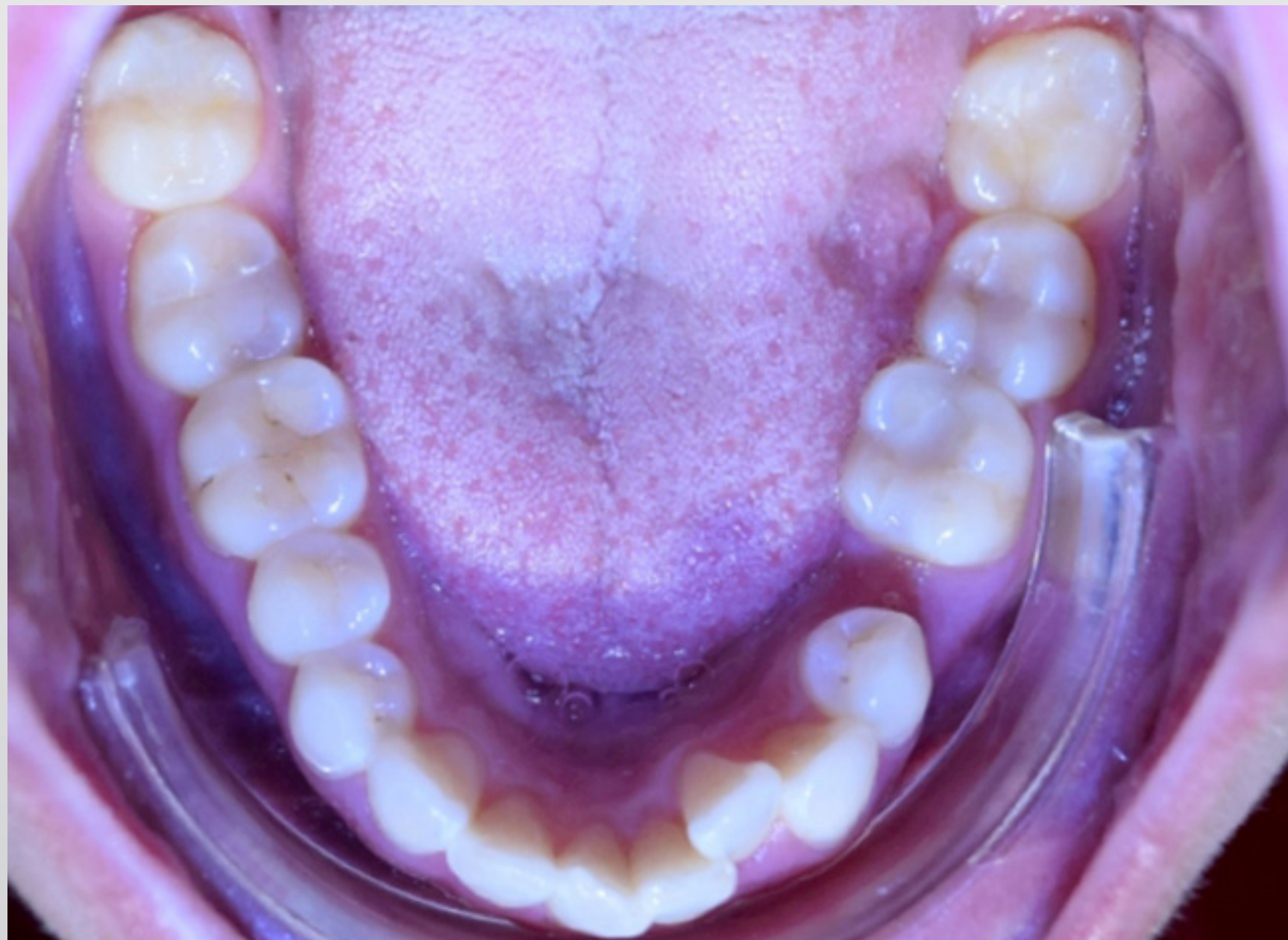

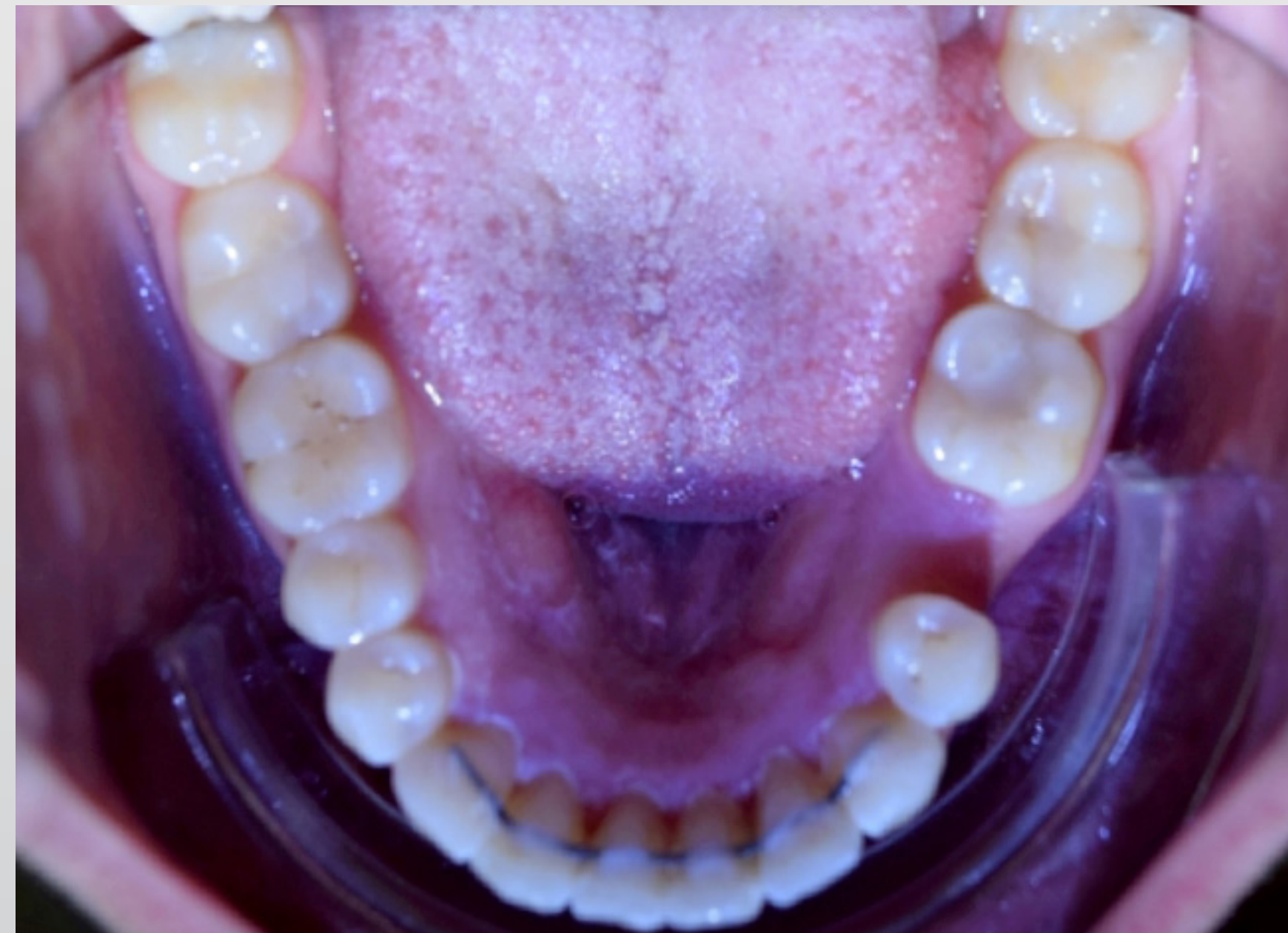

Initial

Final

**Retracted
buccal – right**



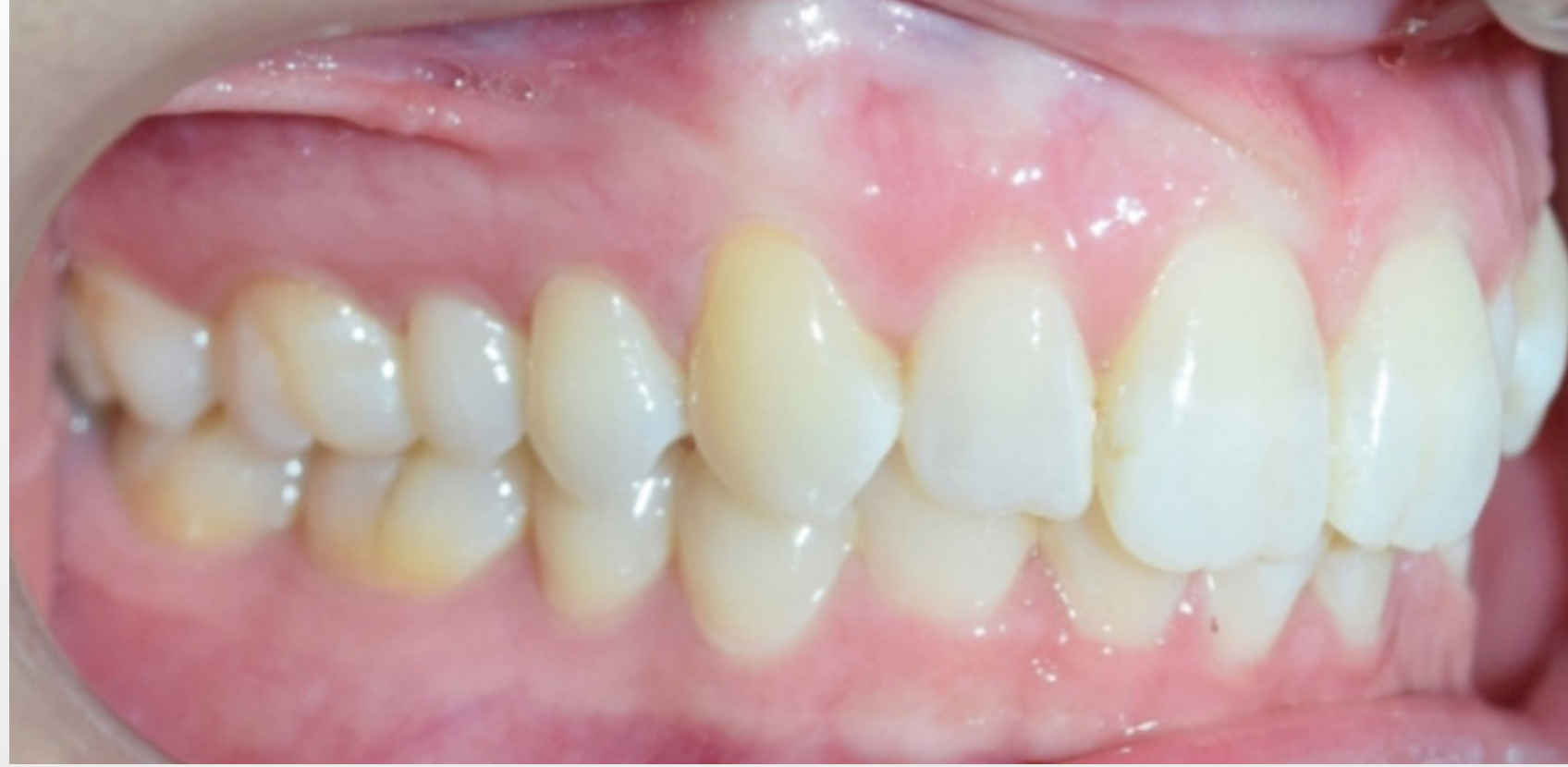

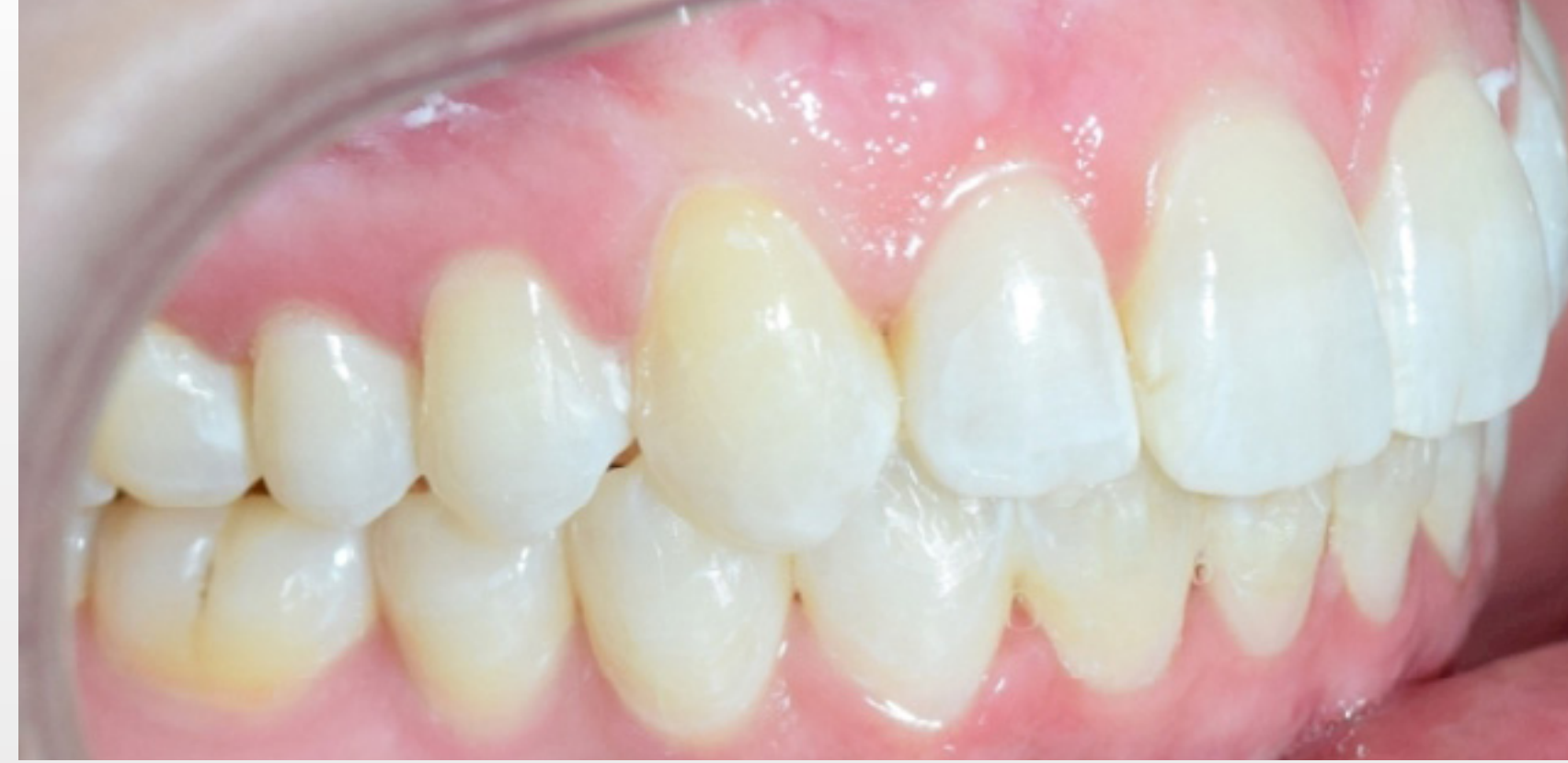

**Retracted
anterior biting**



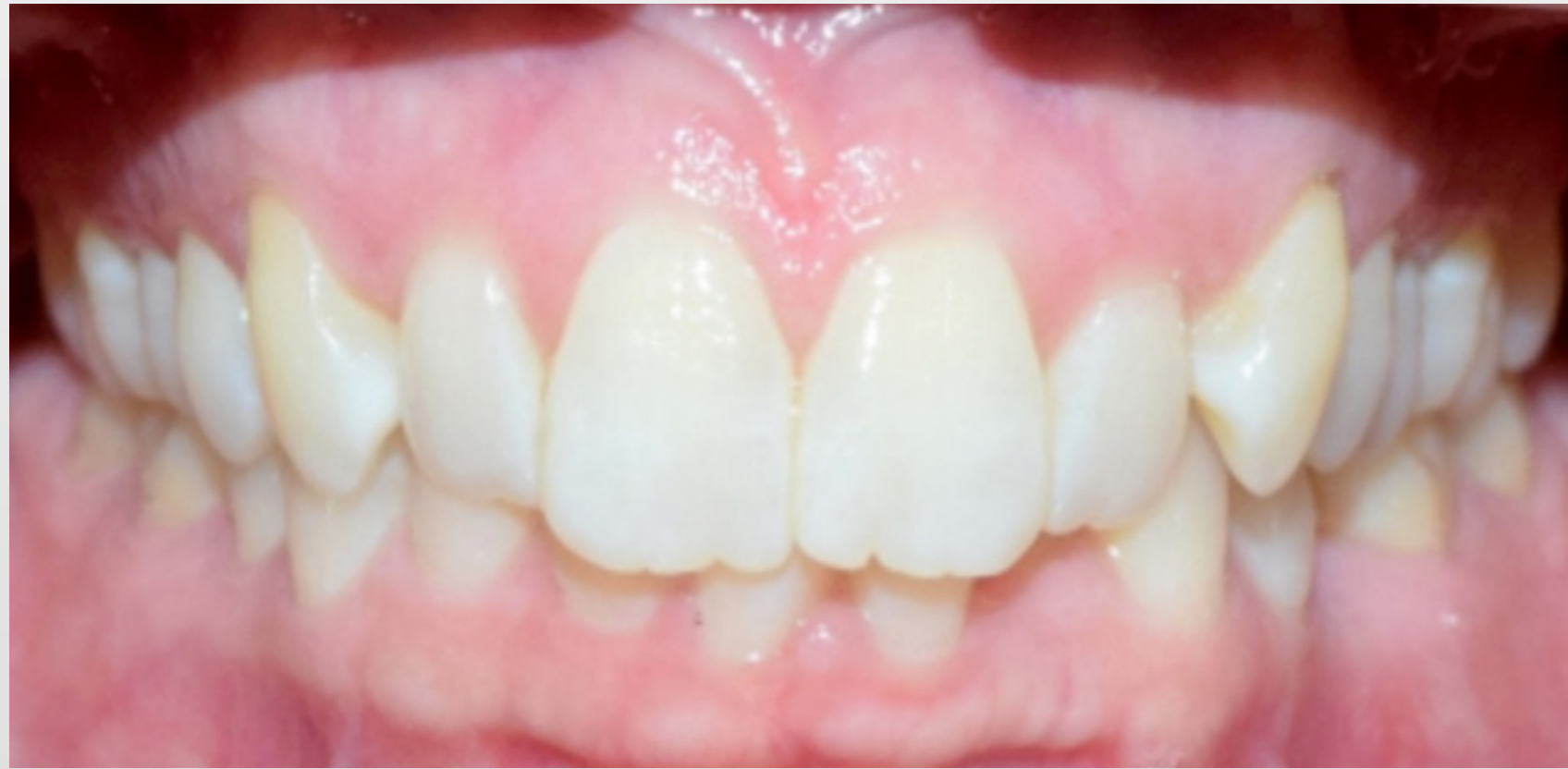

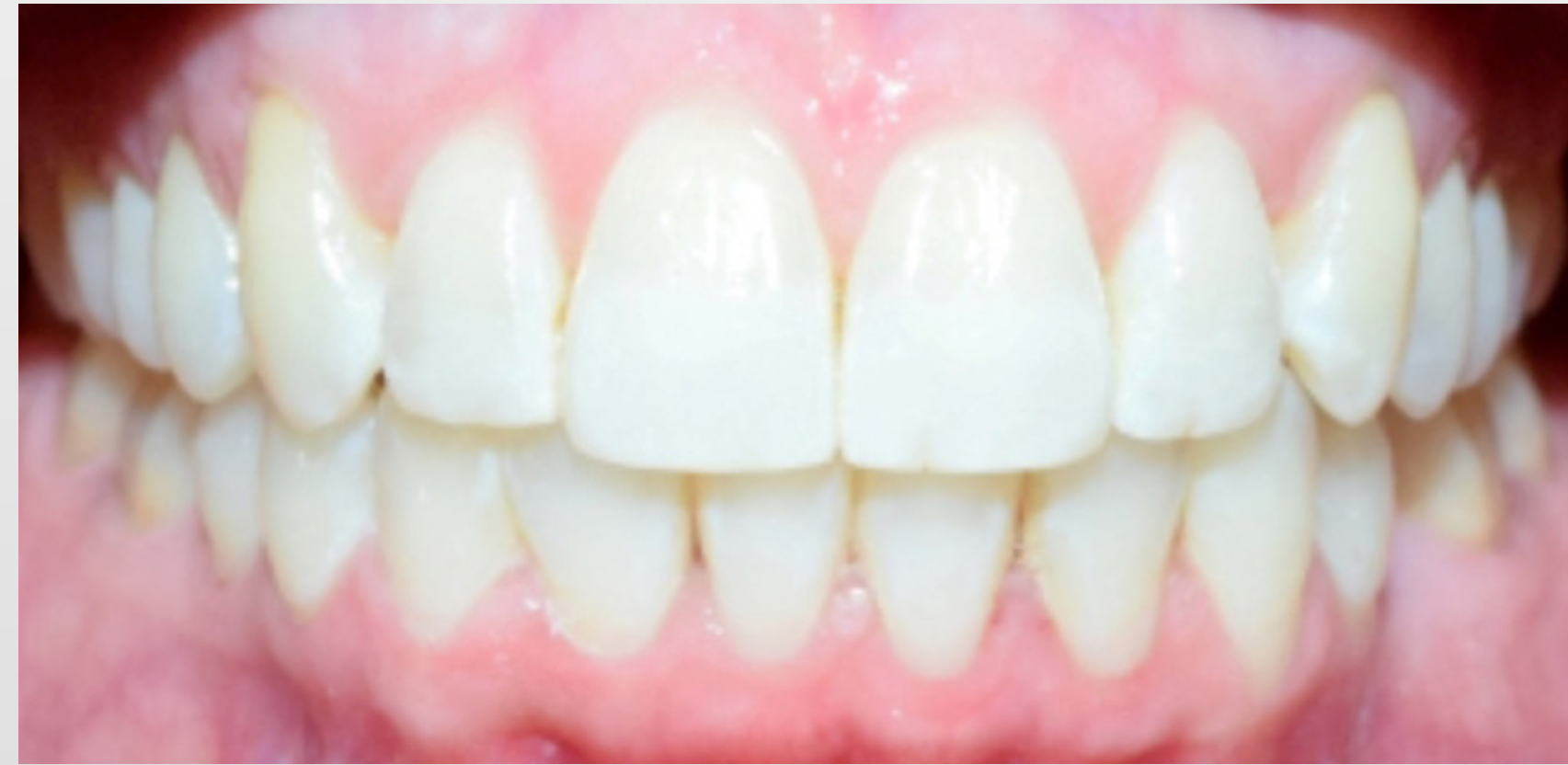

**Retracted
buccal – left**



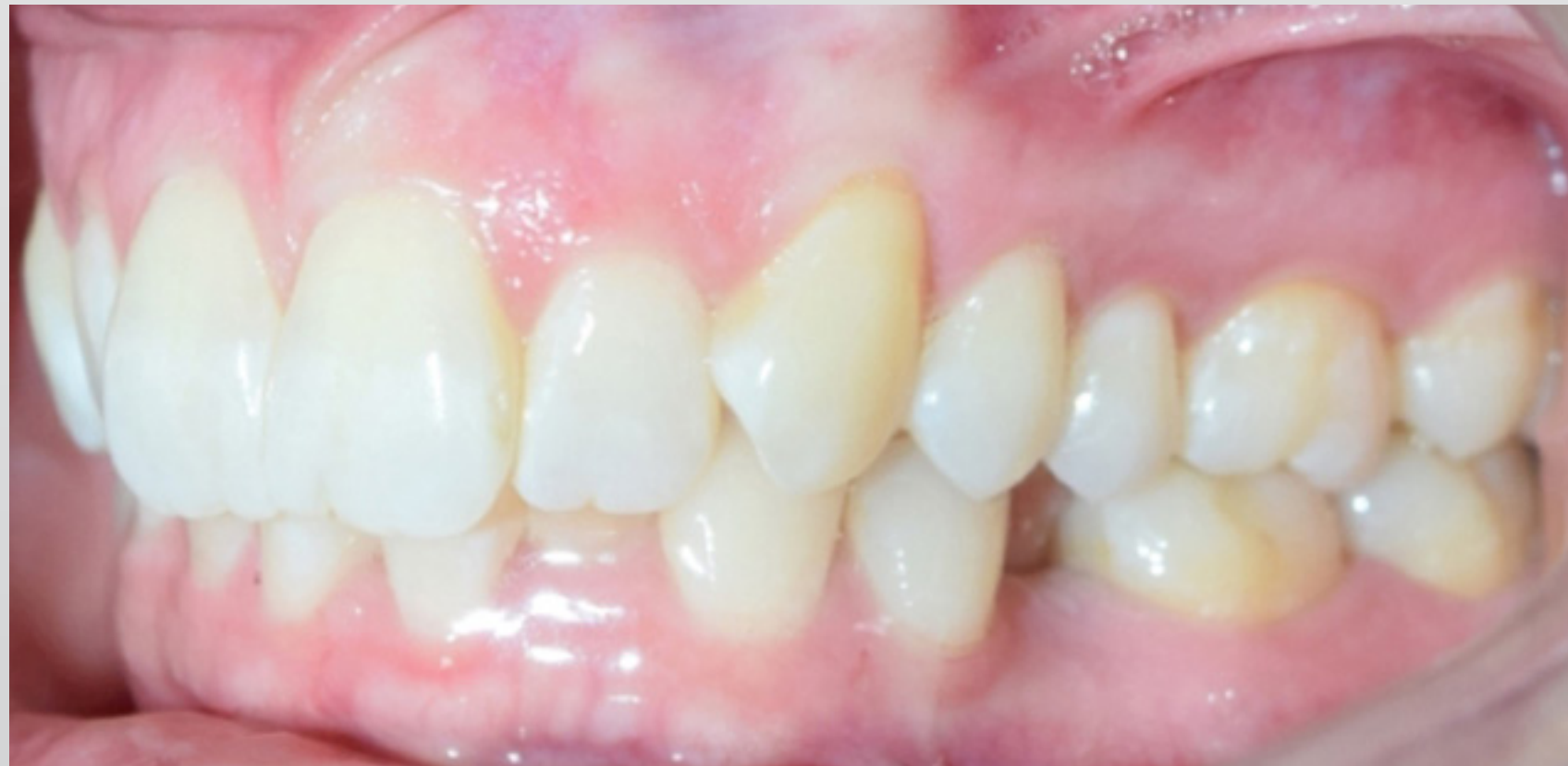

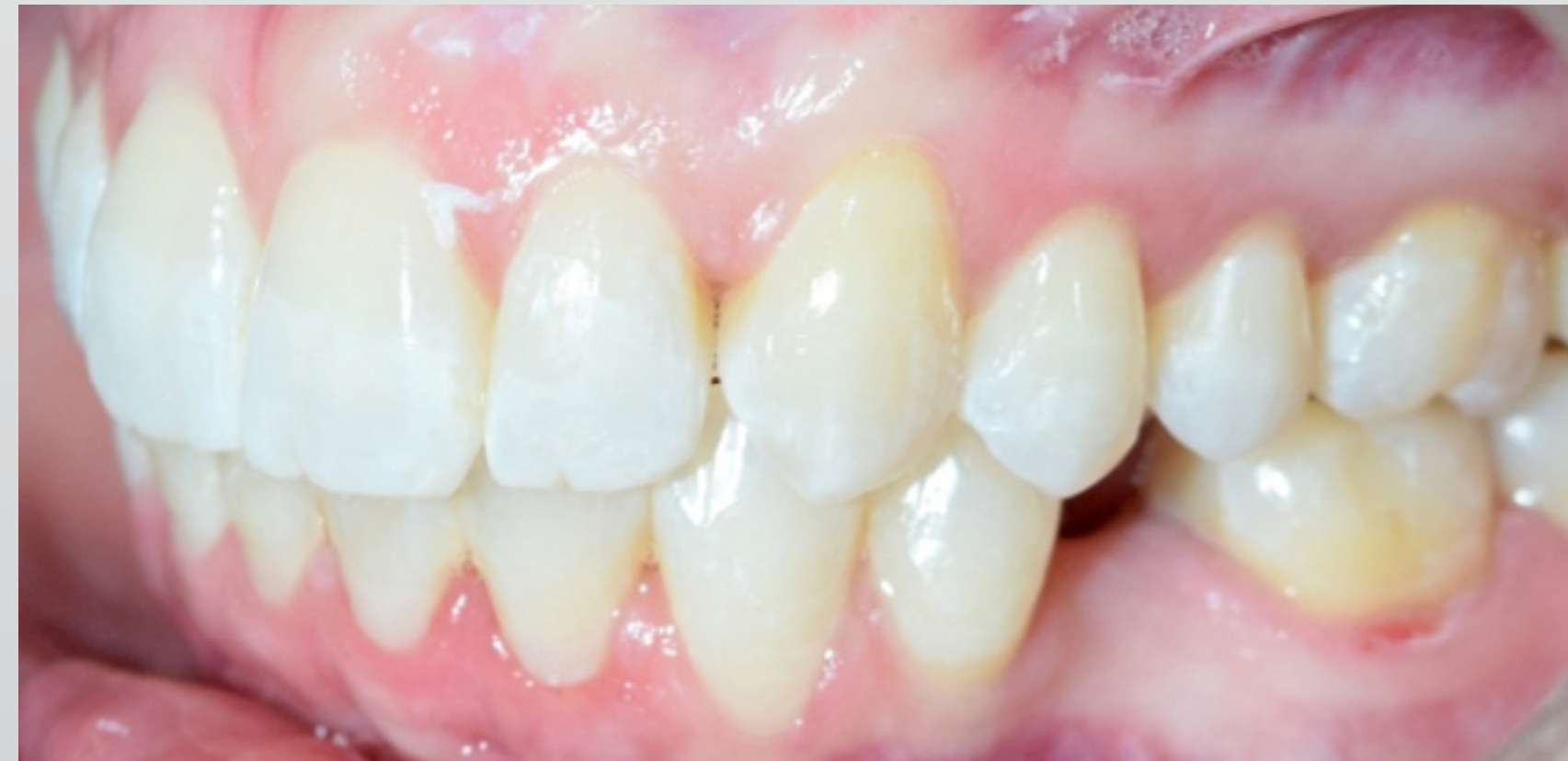

Panoramic radiograph

Initial



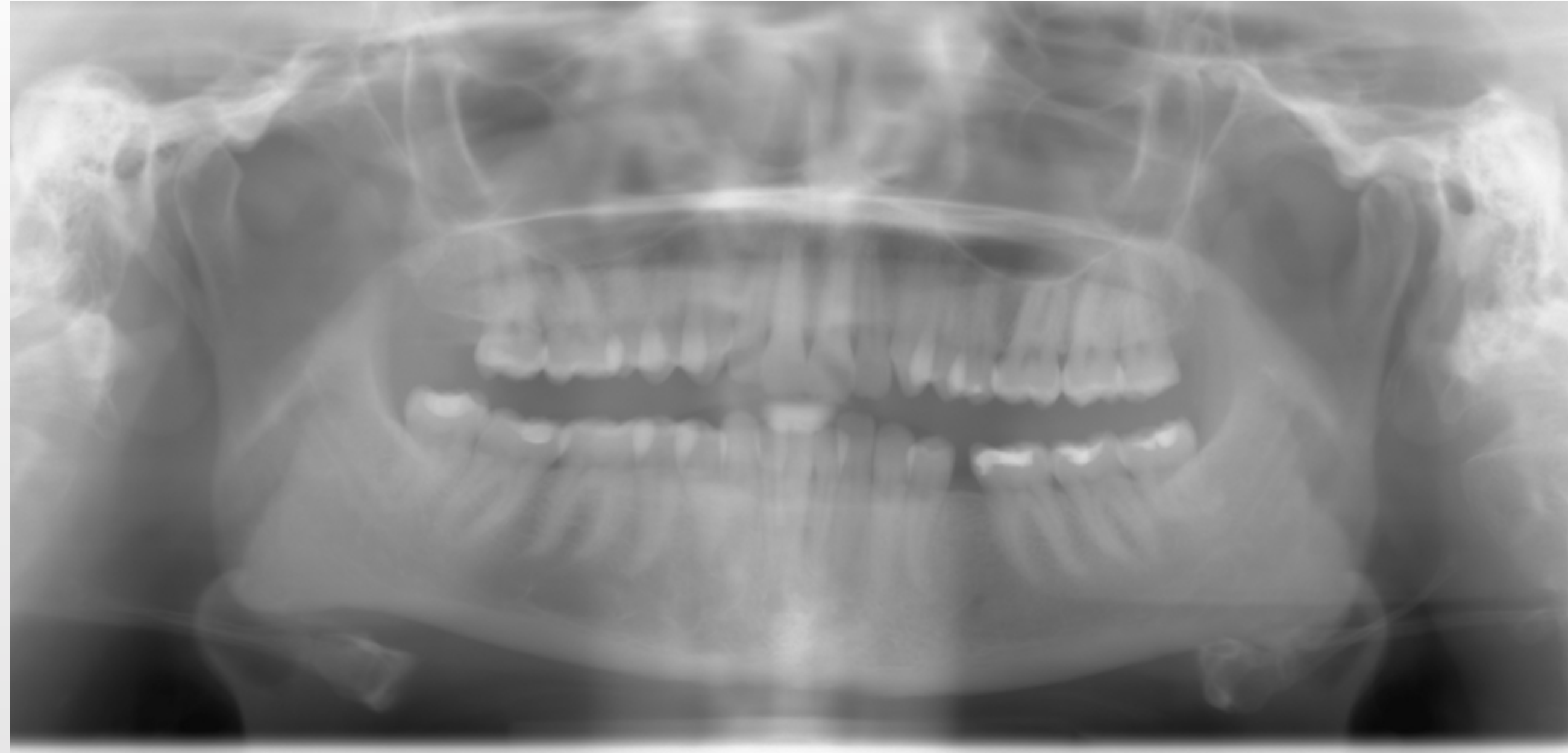

Final



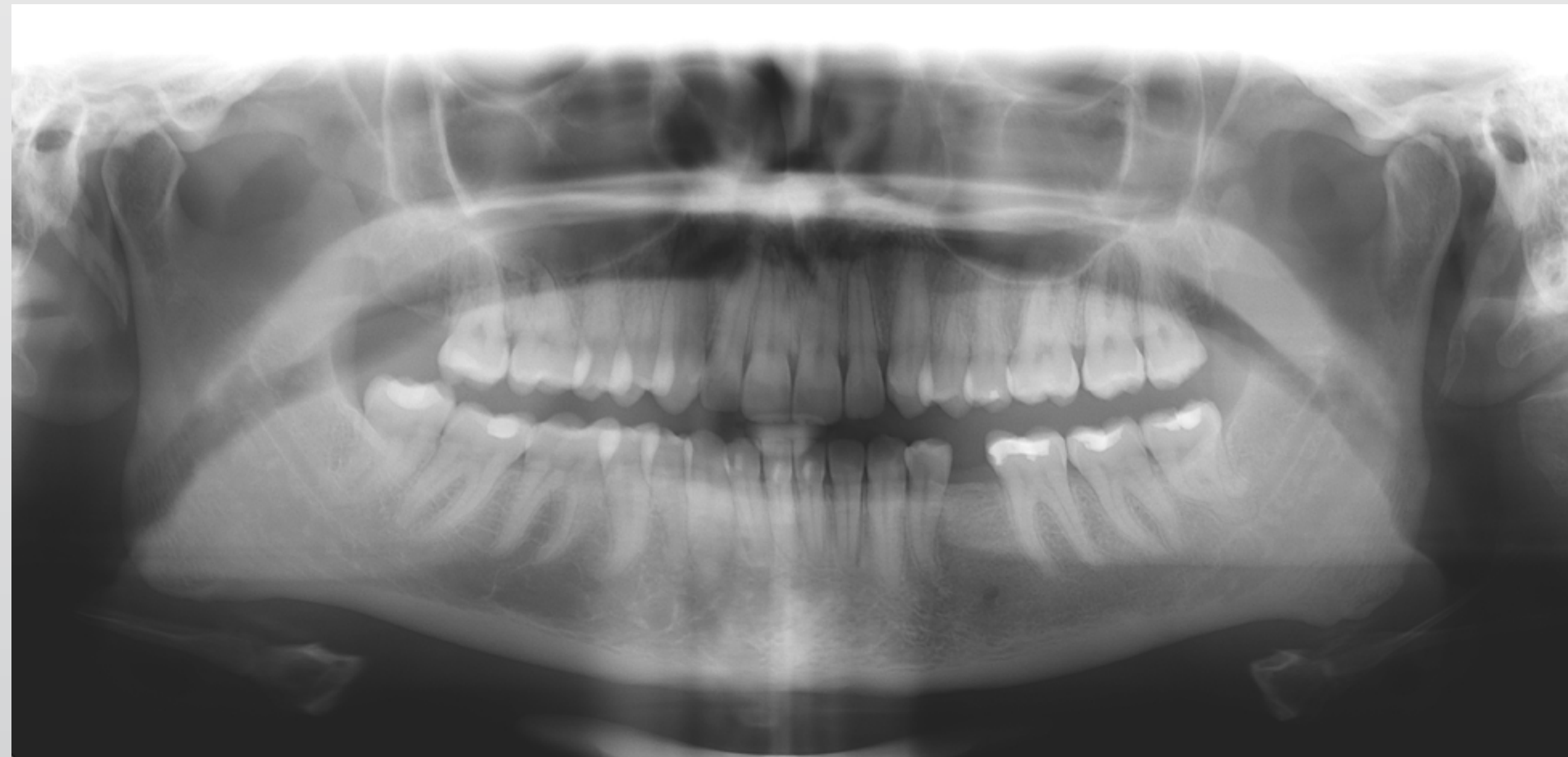

Tx Design Video

- Treatment Plan
- Attachment Strategy
- Key Movements
- Summary of Final Results

Best Fit Overlay

Learn more at **3M.com/ClarityCasesAU**
and **3M.com/ClarityCasesNZ**