

**Case Study:** 3M™ Clarity™ Aligners

## Aligner correction of crowding and an anterior cant.

**Age:** 18

**Total number of aligners:** 14 (dual arch)

**Wear interval:** Weekly

**Treatment time:** 3 months

**IPR:** Total IPR Lower Arch = 2.6 mm

**Case courtesy of:**  
Dr. Jeremy Smith  
Rogers, AR – USA

**Initial**

**Final**

**Profile at rest**



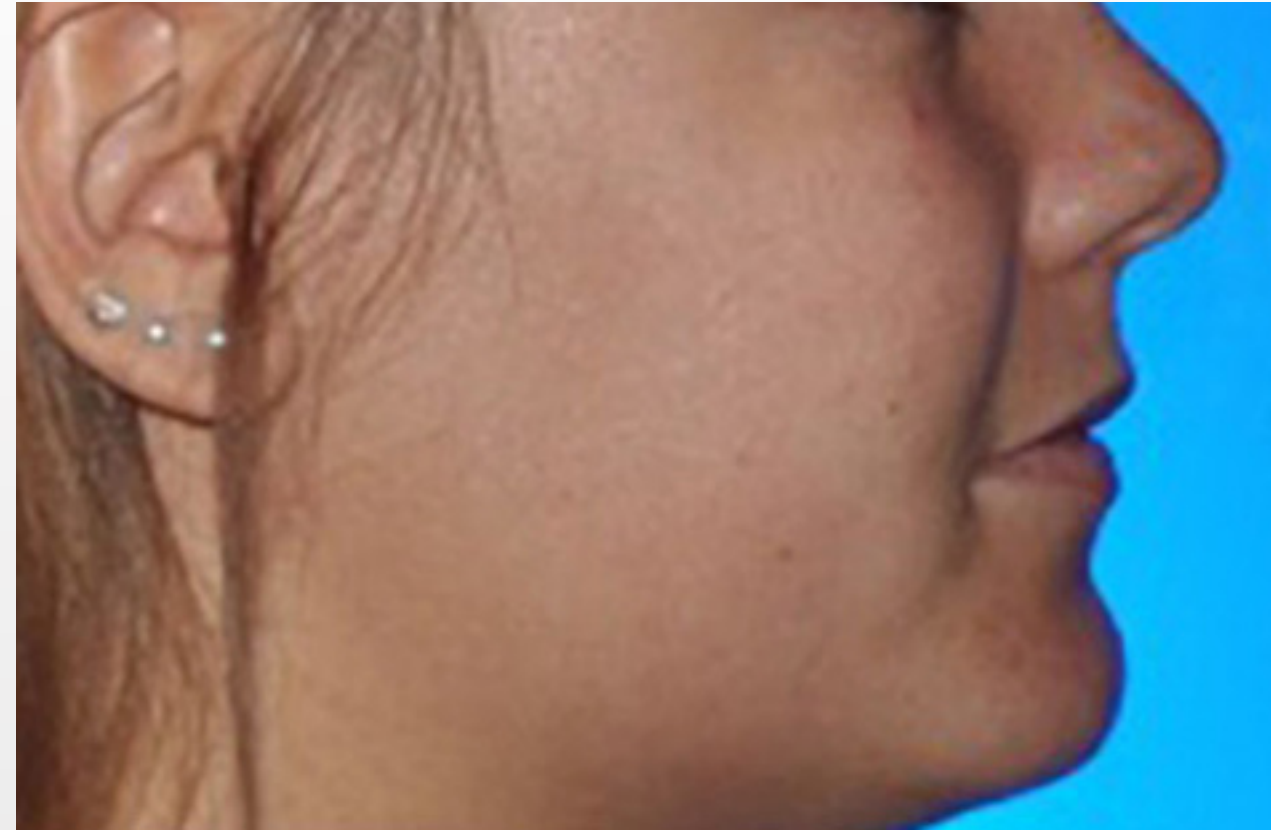

**Face at rest**



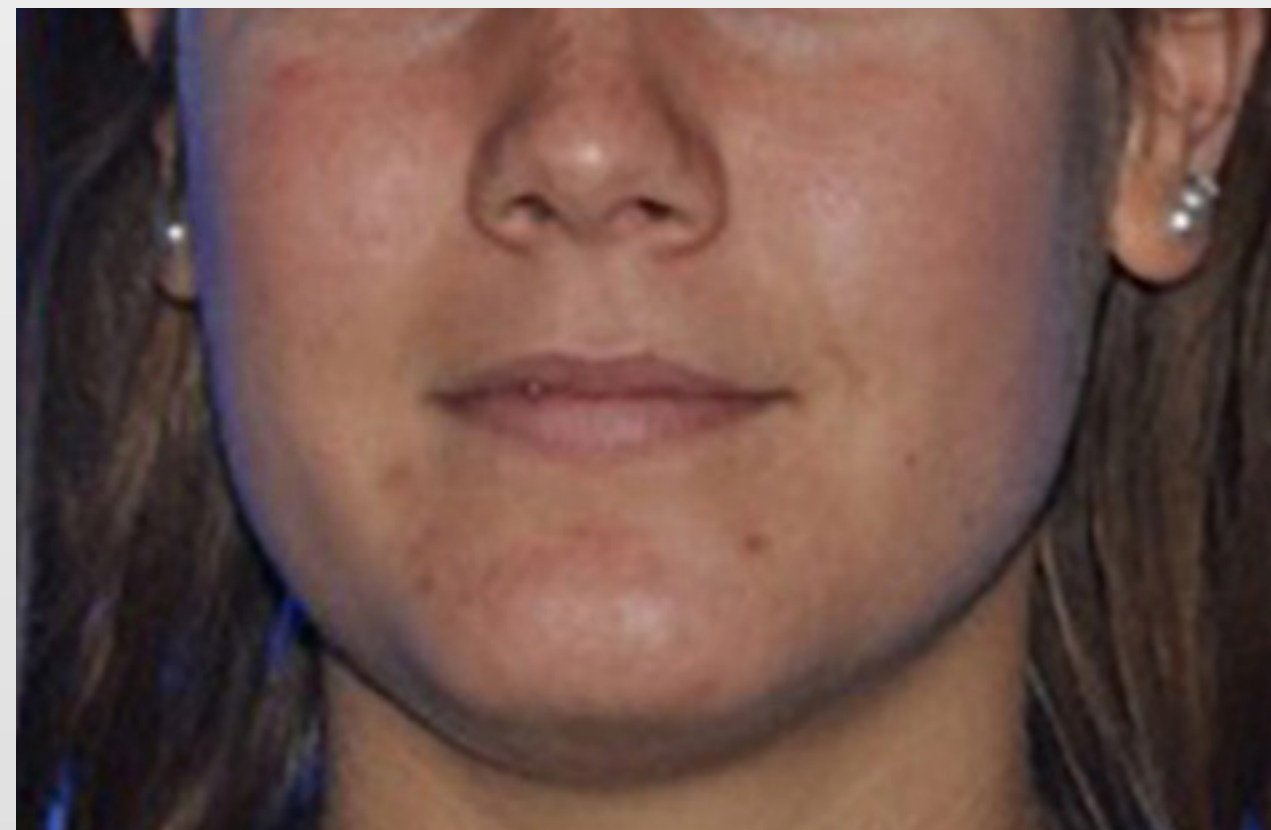

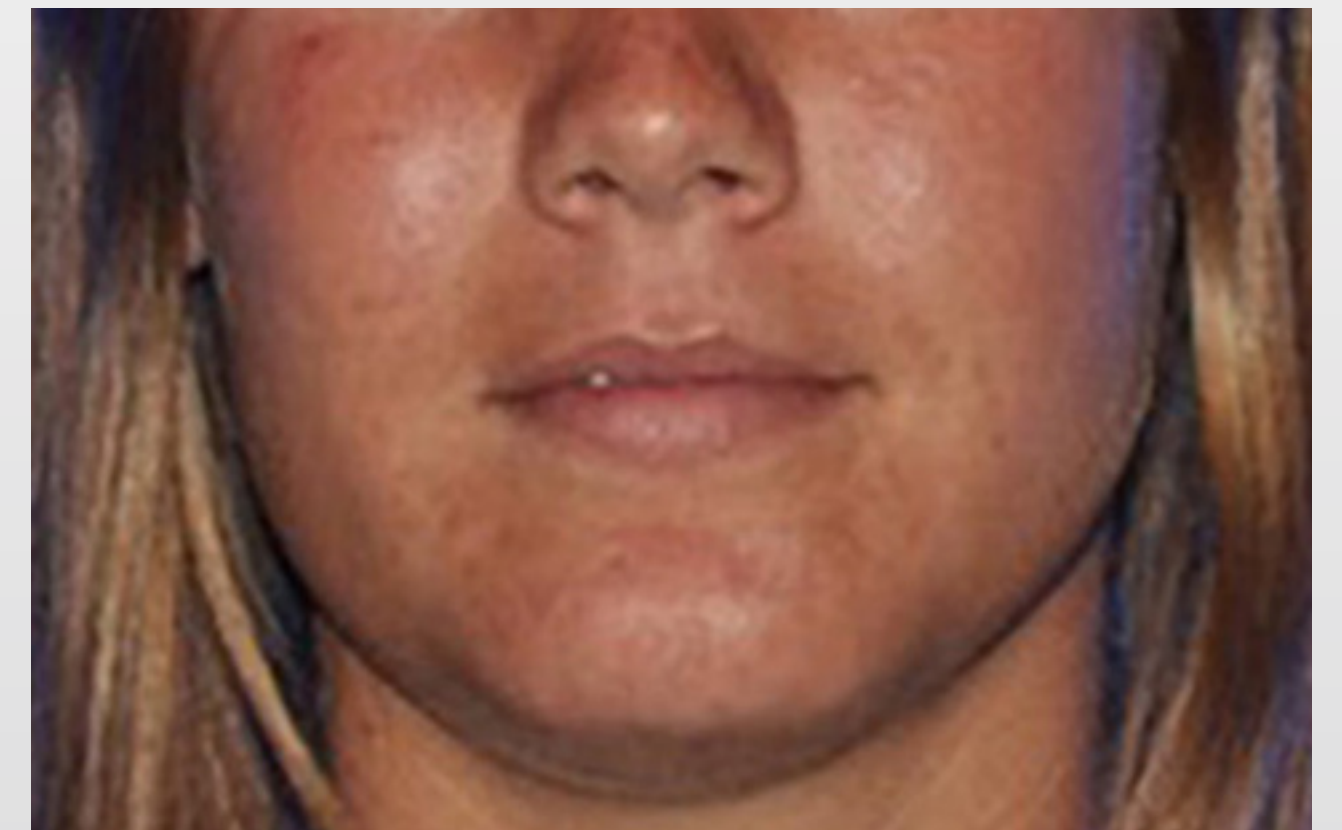

**Face smiling**





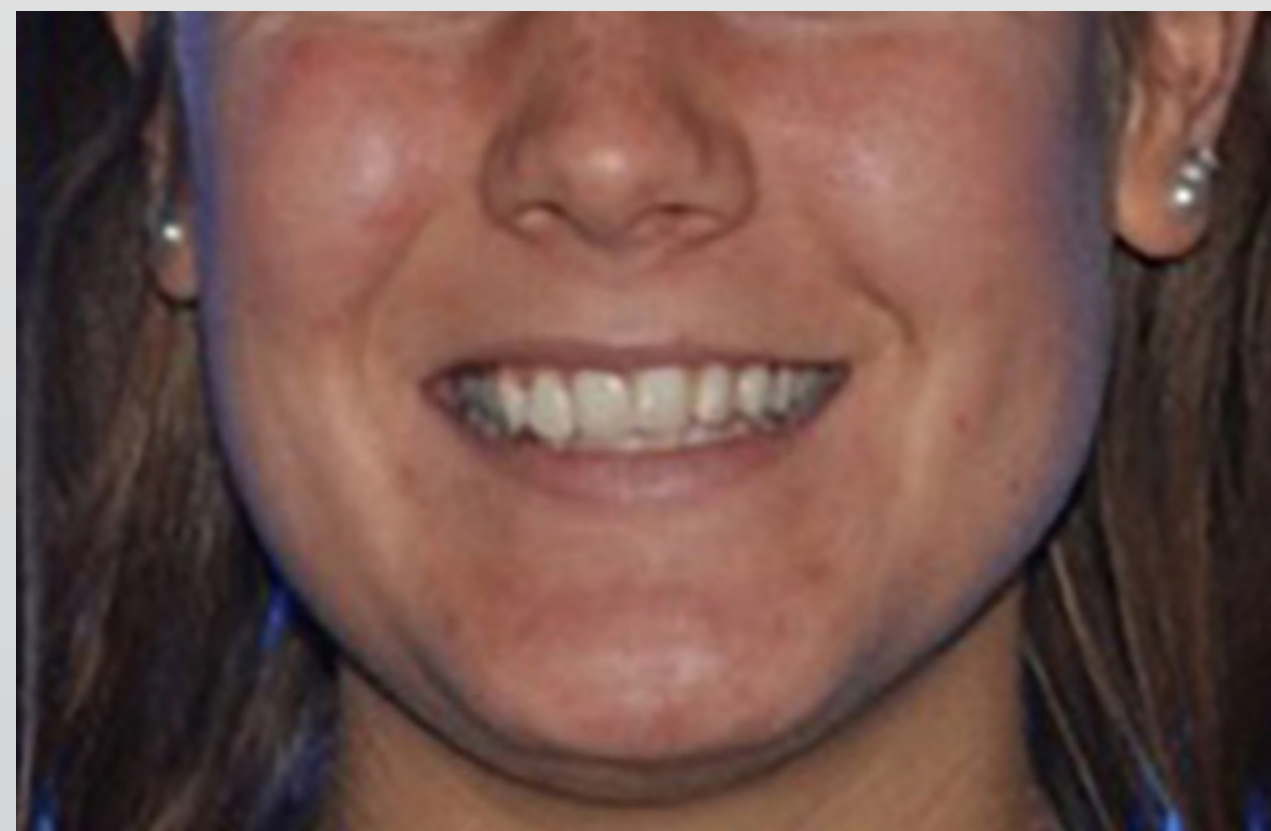

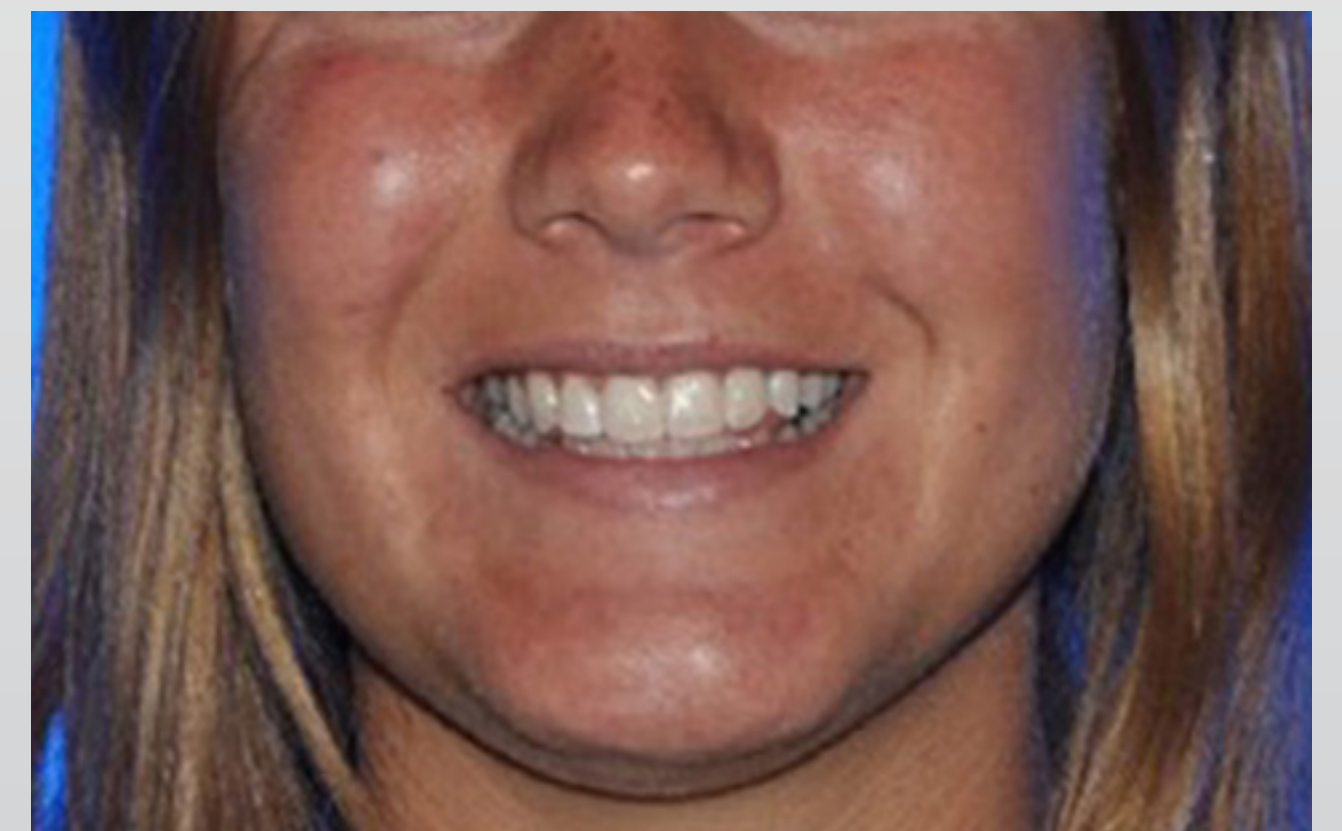

**Initial**

**Final**

**Occlusal –  
maxillary**



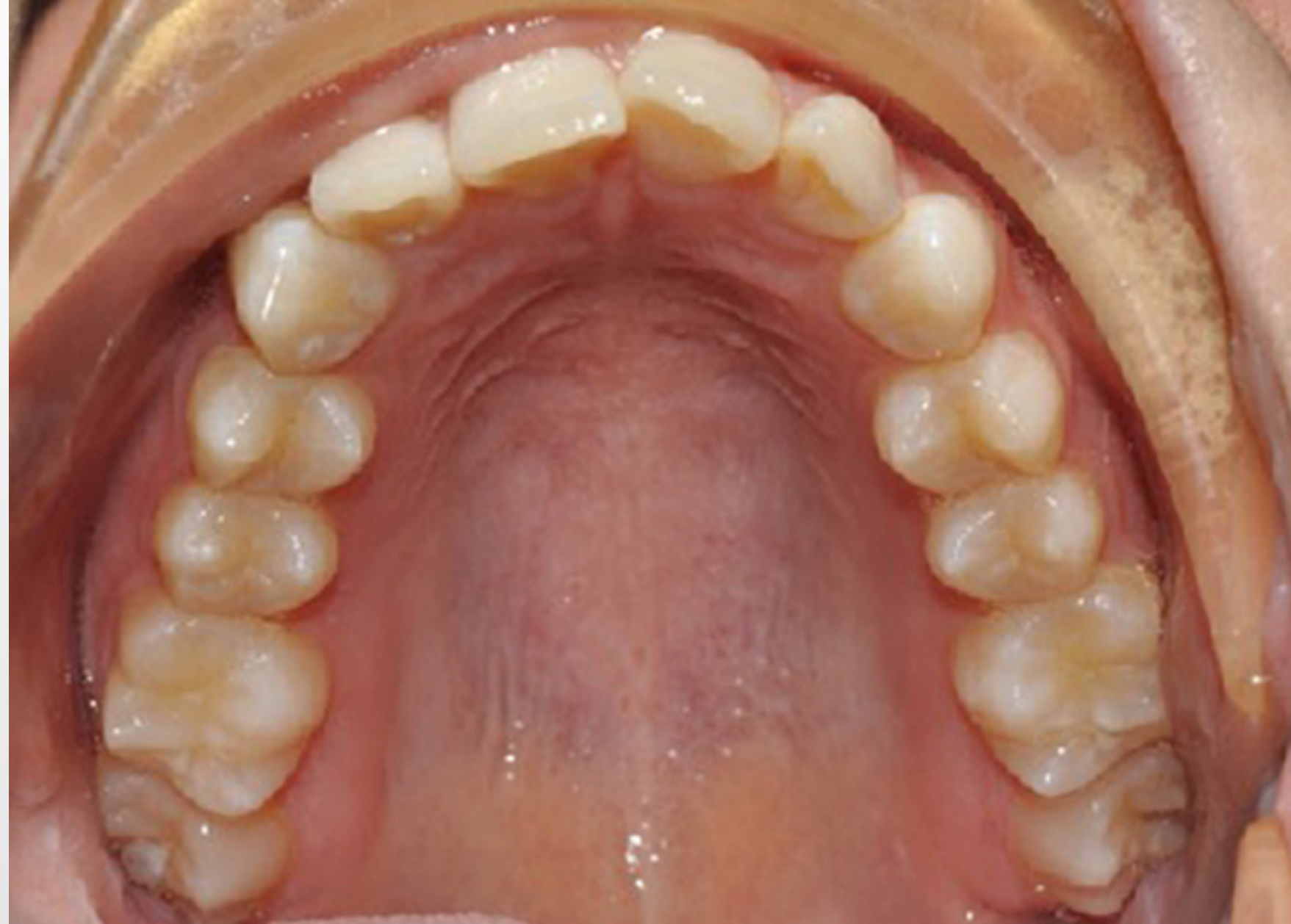

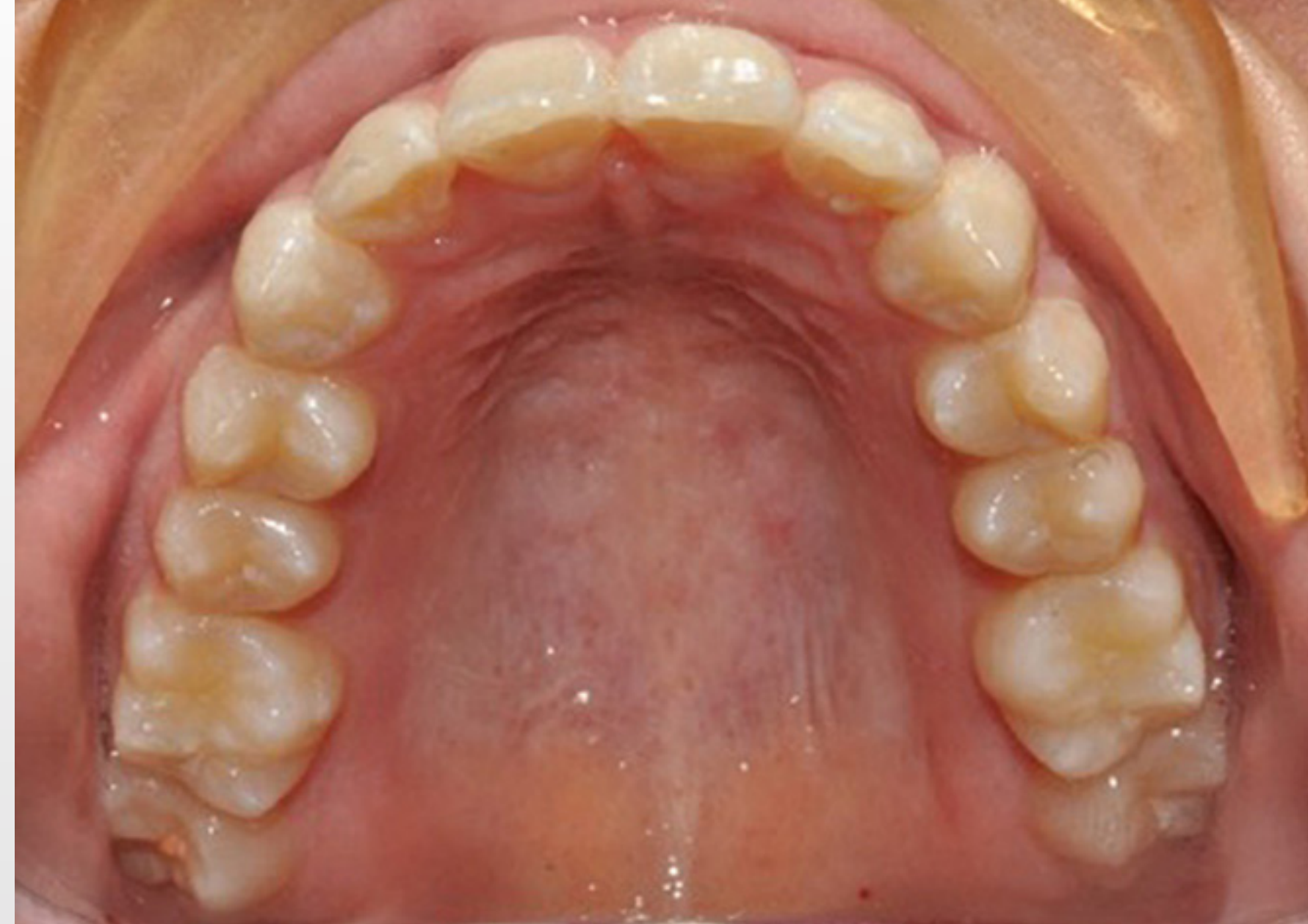

**Occlusal –  
mandibular**





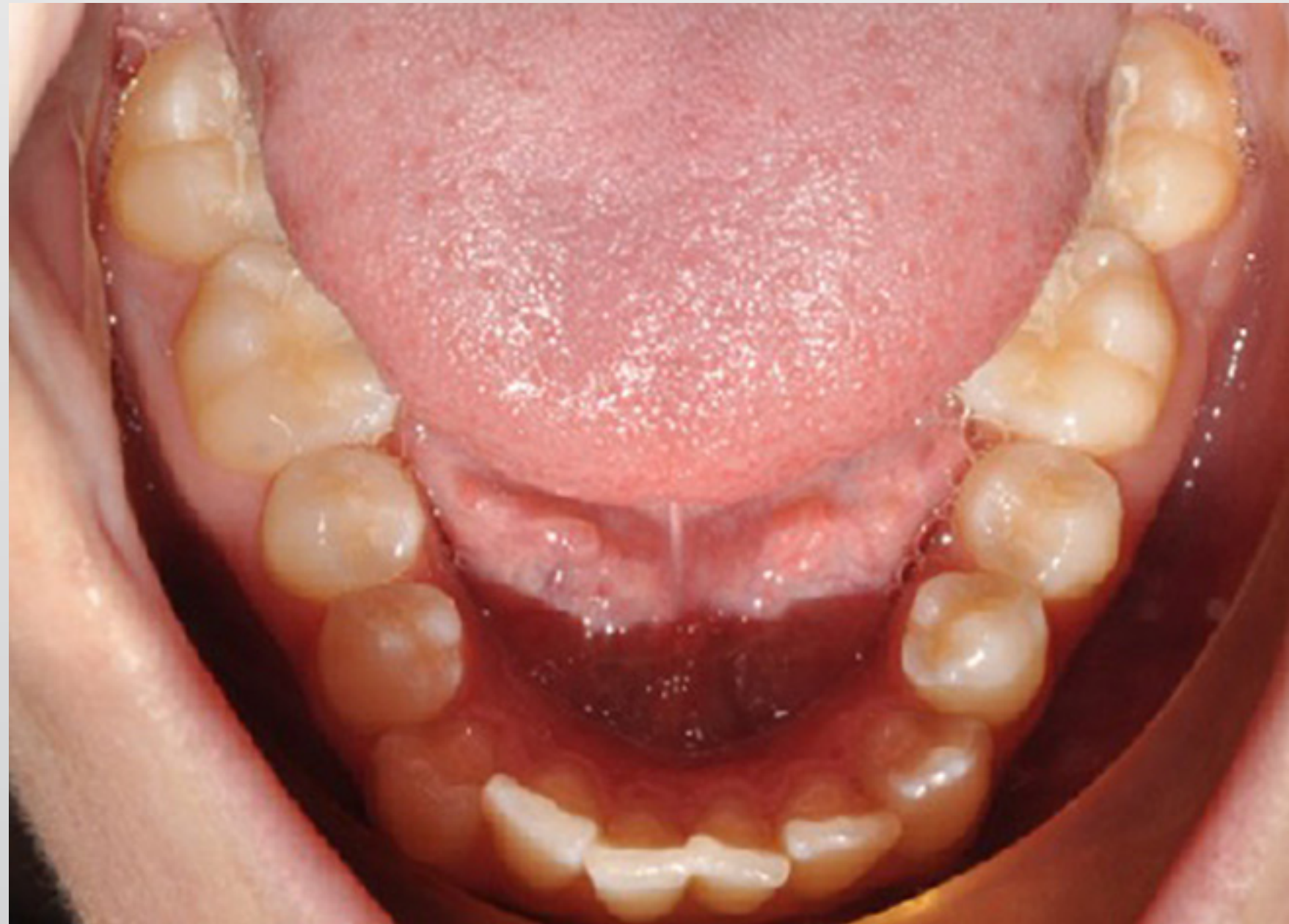

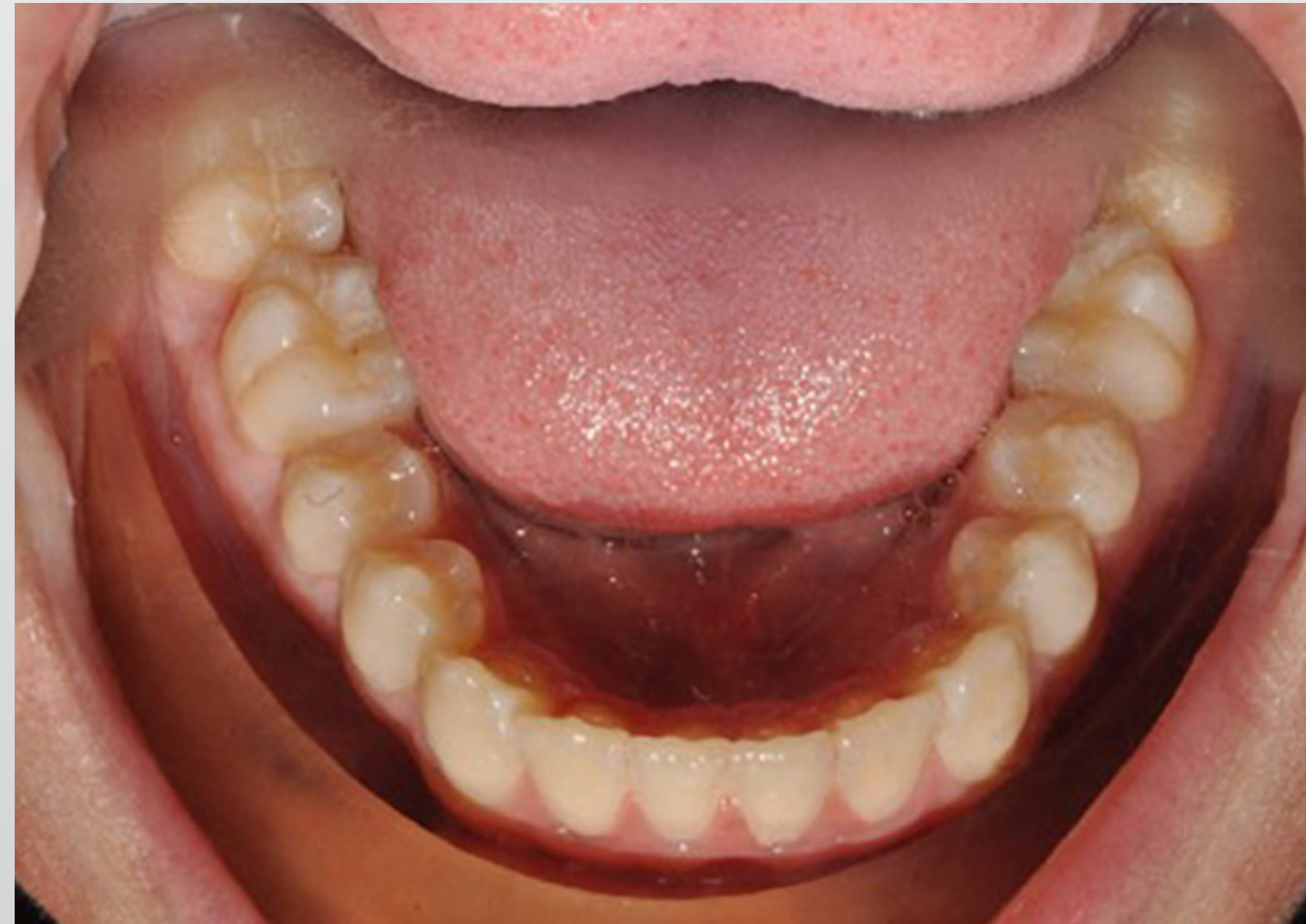

**Initial**

**Final**

**Retracted  
buccal – right**



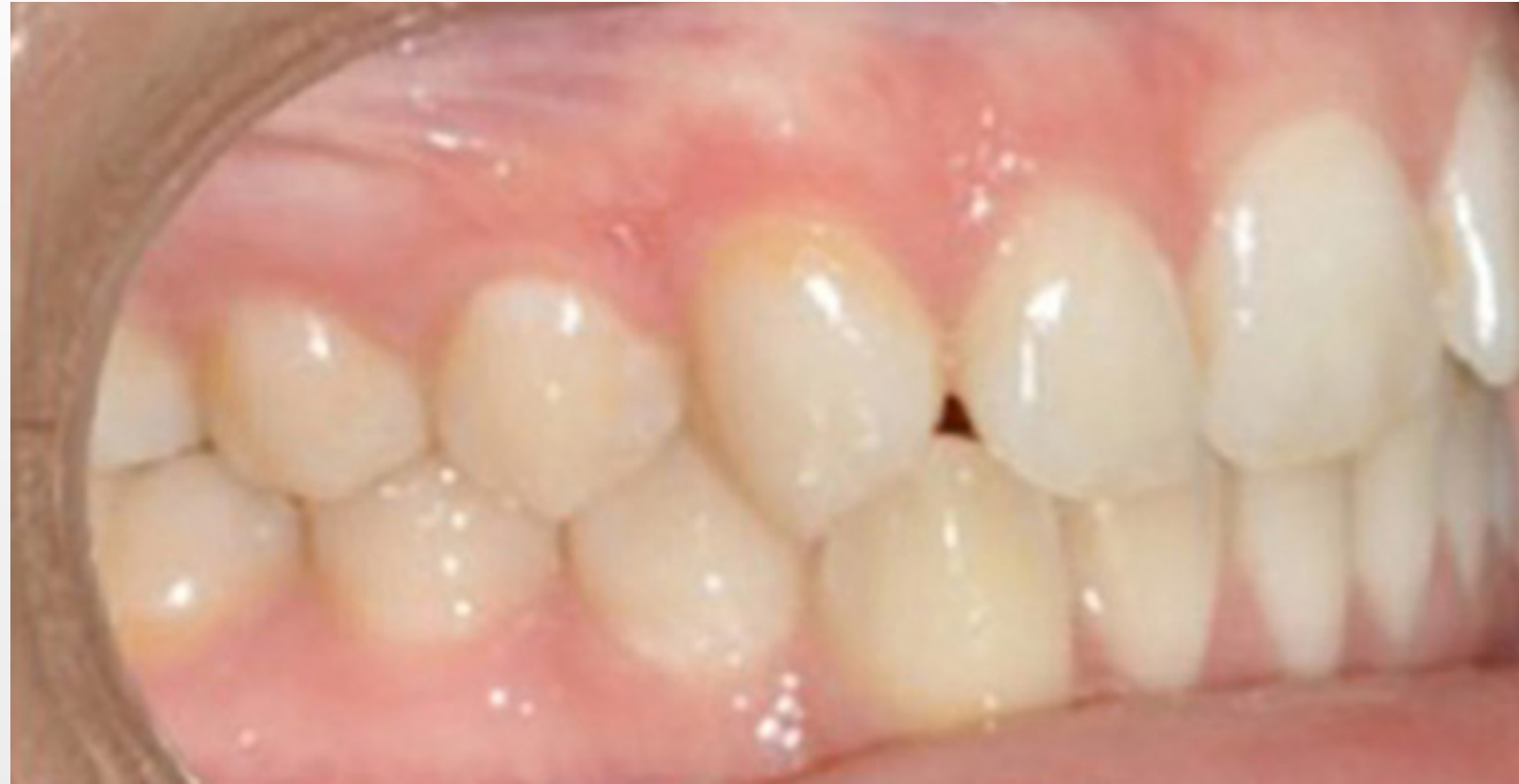

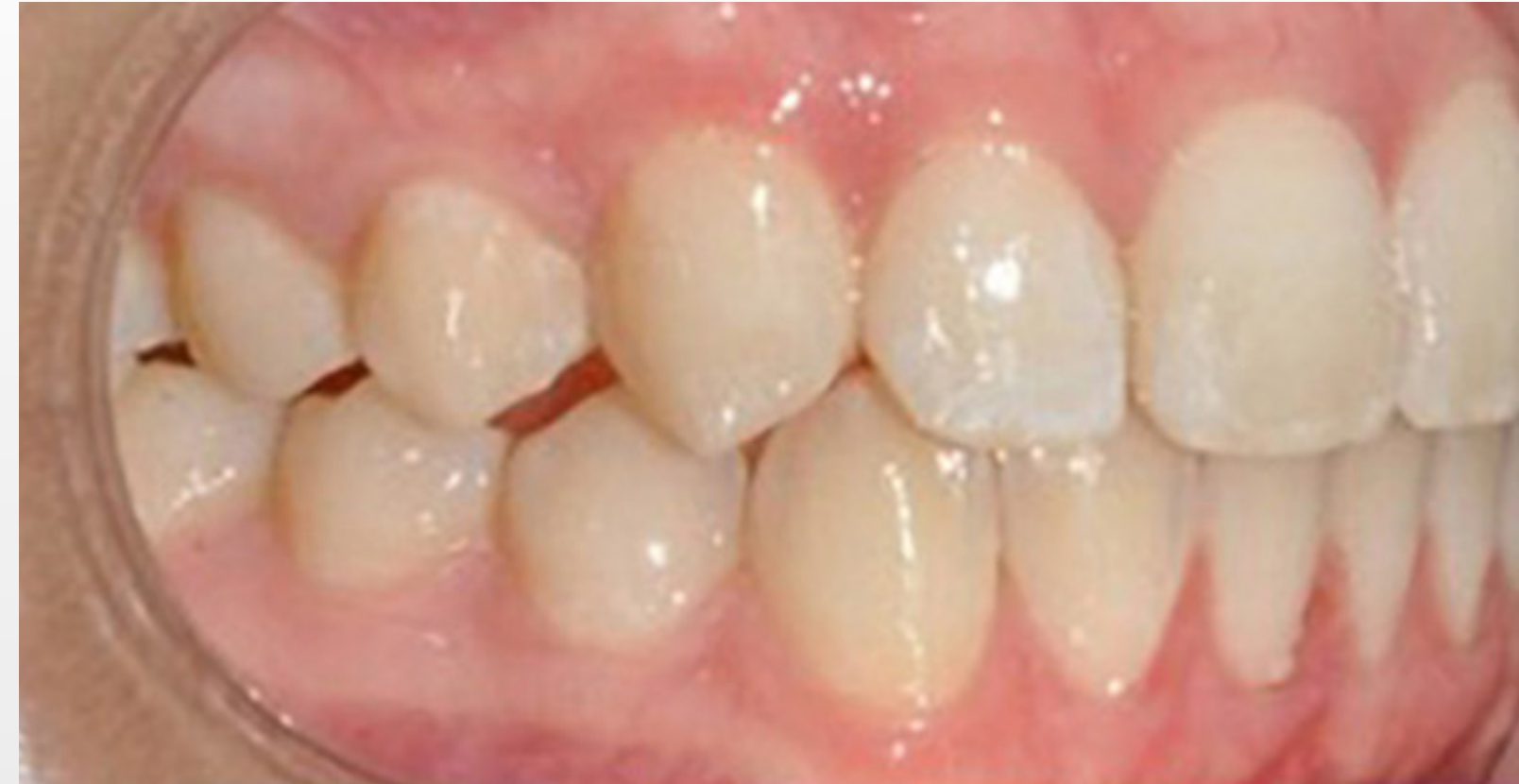

**Retracted  
anterior biting**



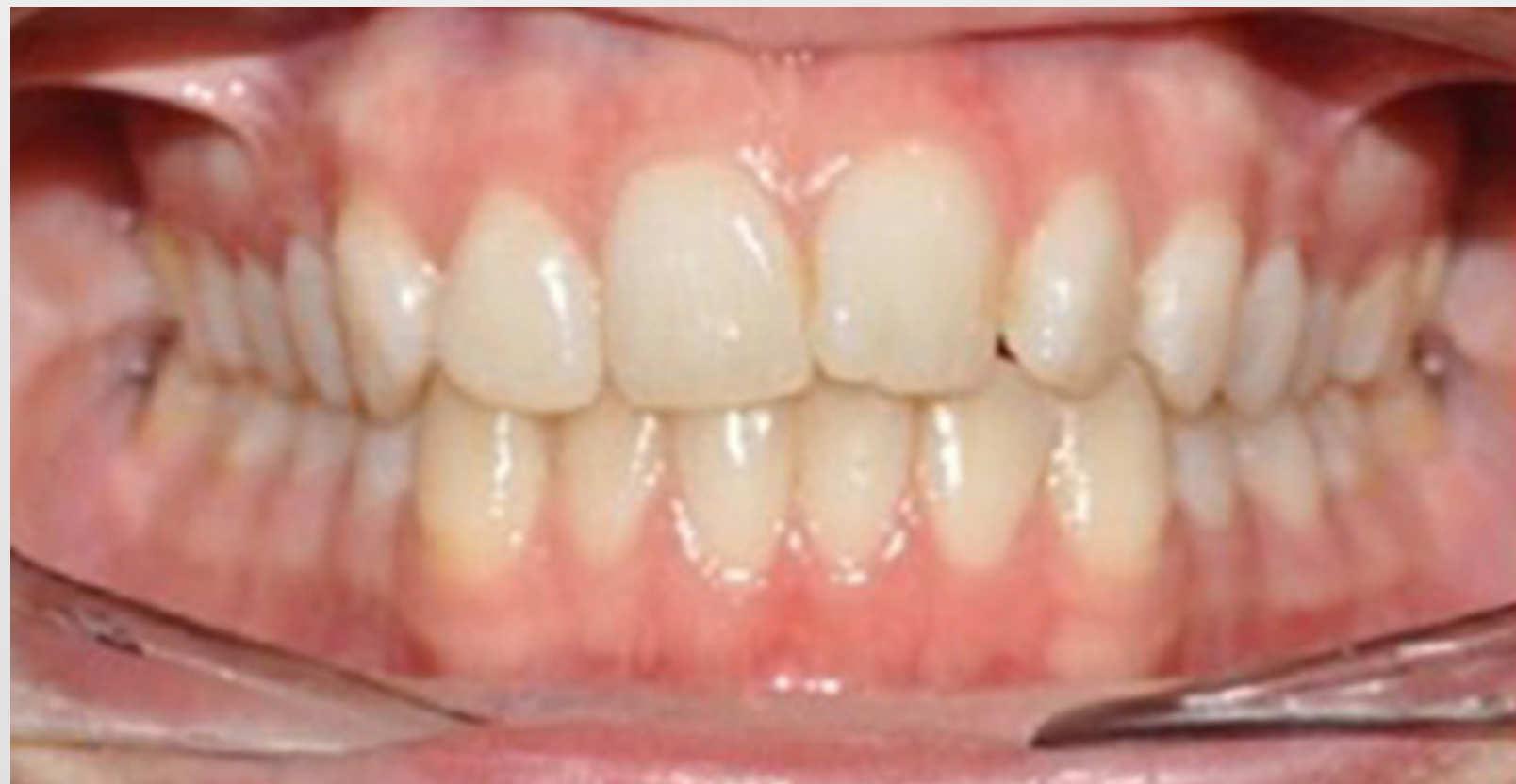

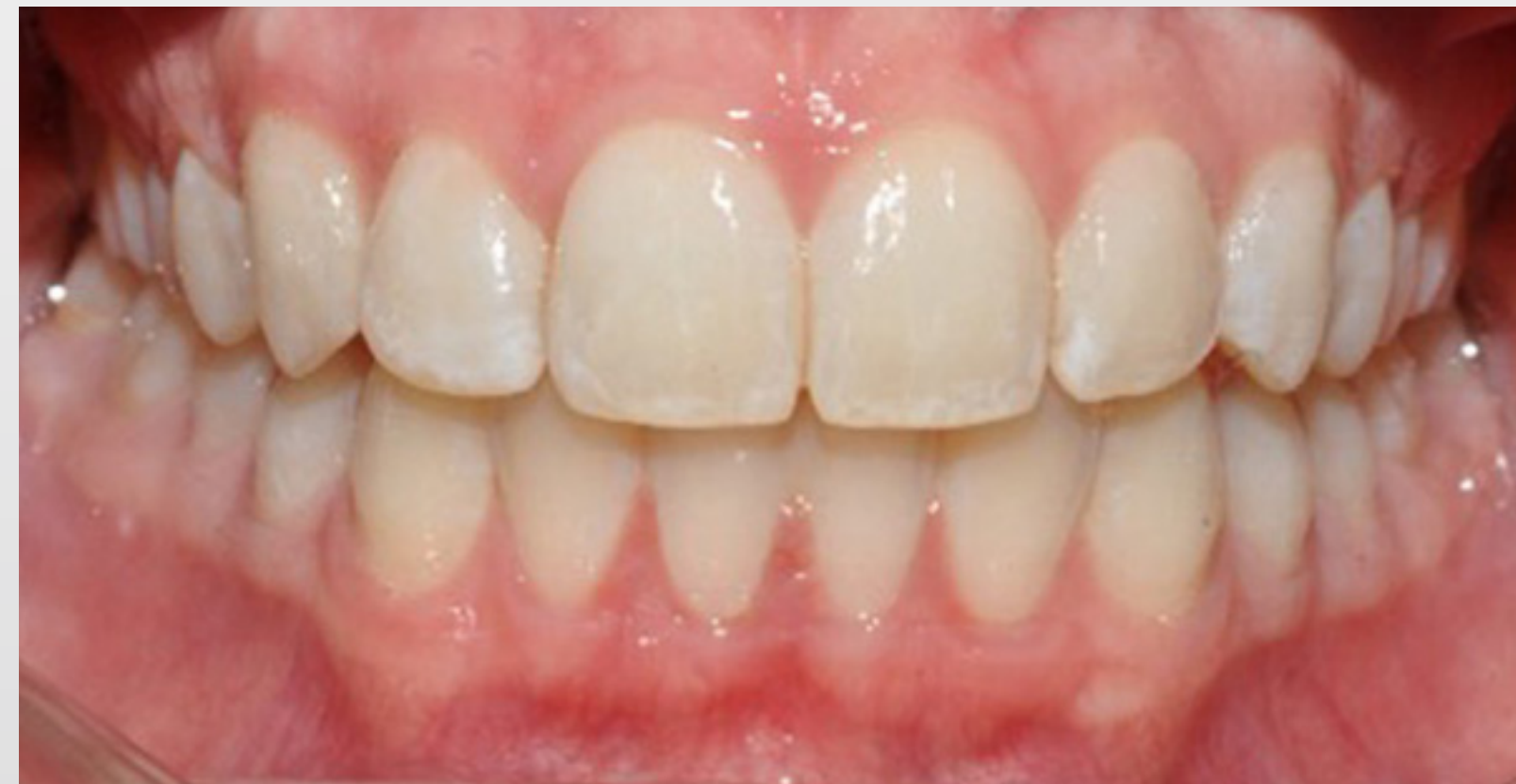

**Retracted  
buccal – left**





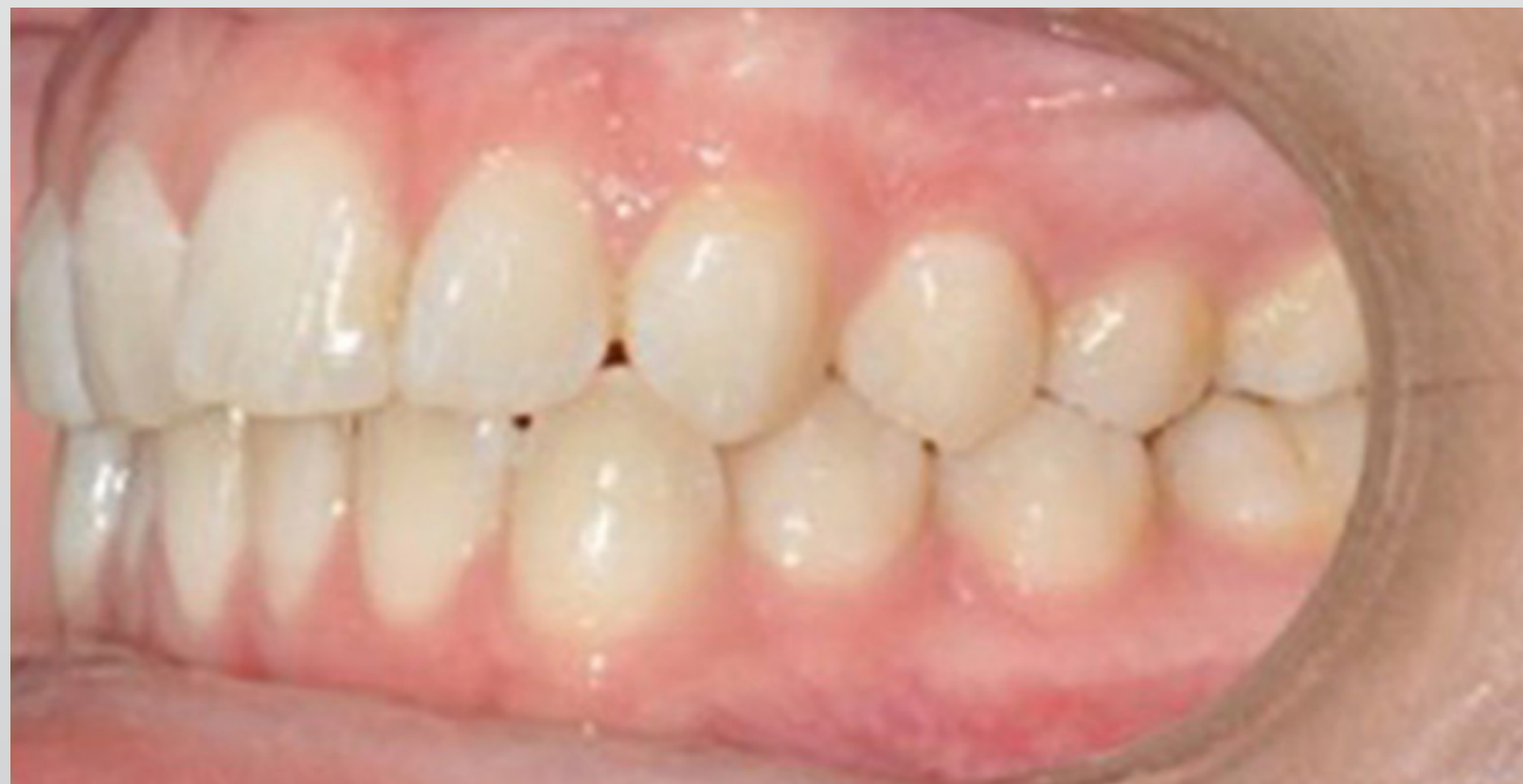

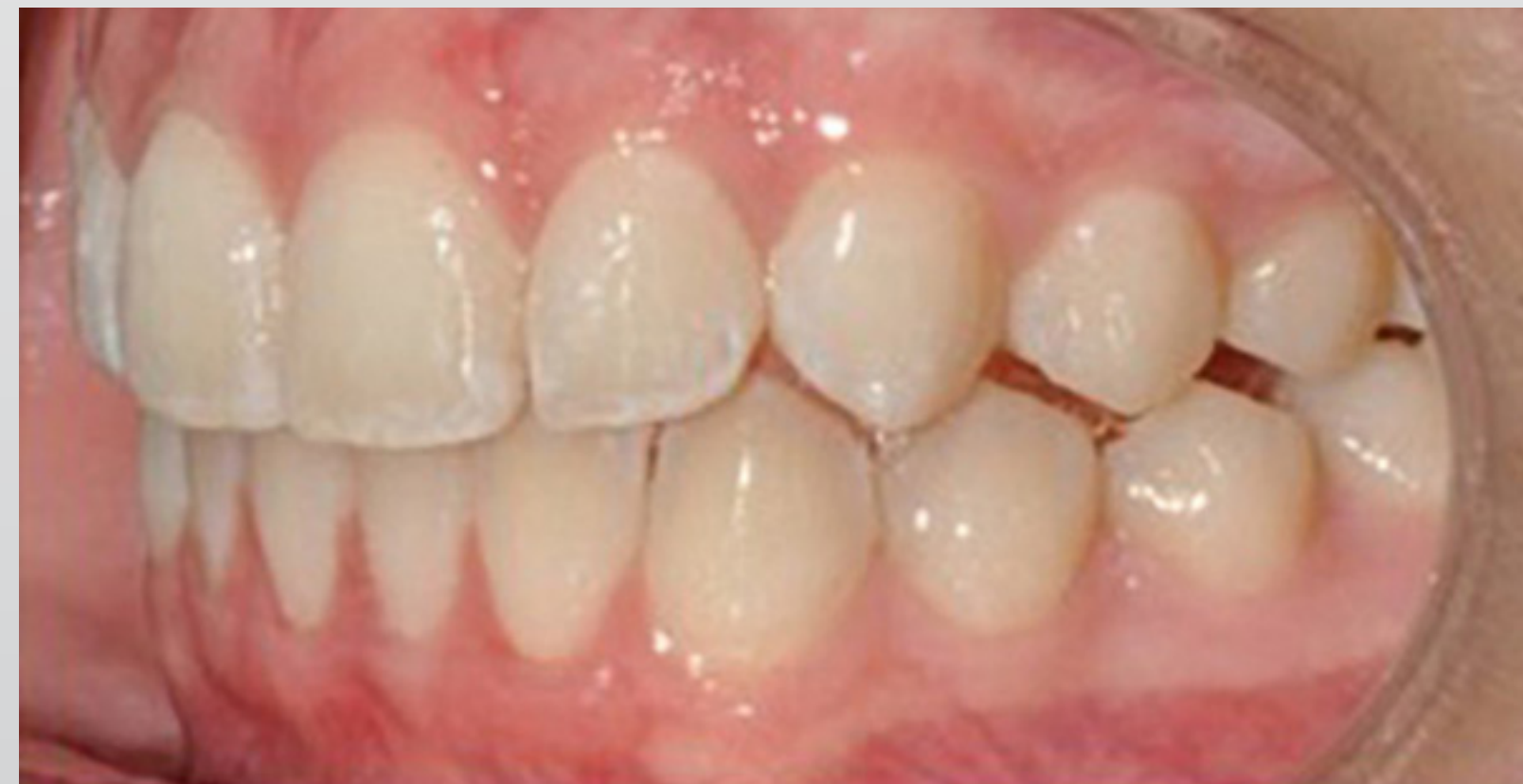

## Panoramic radiograph

**Initial**



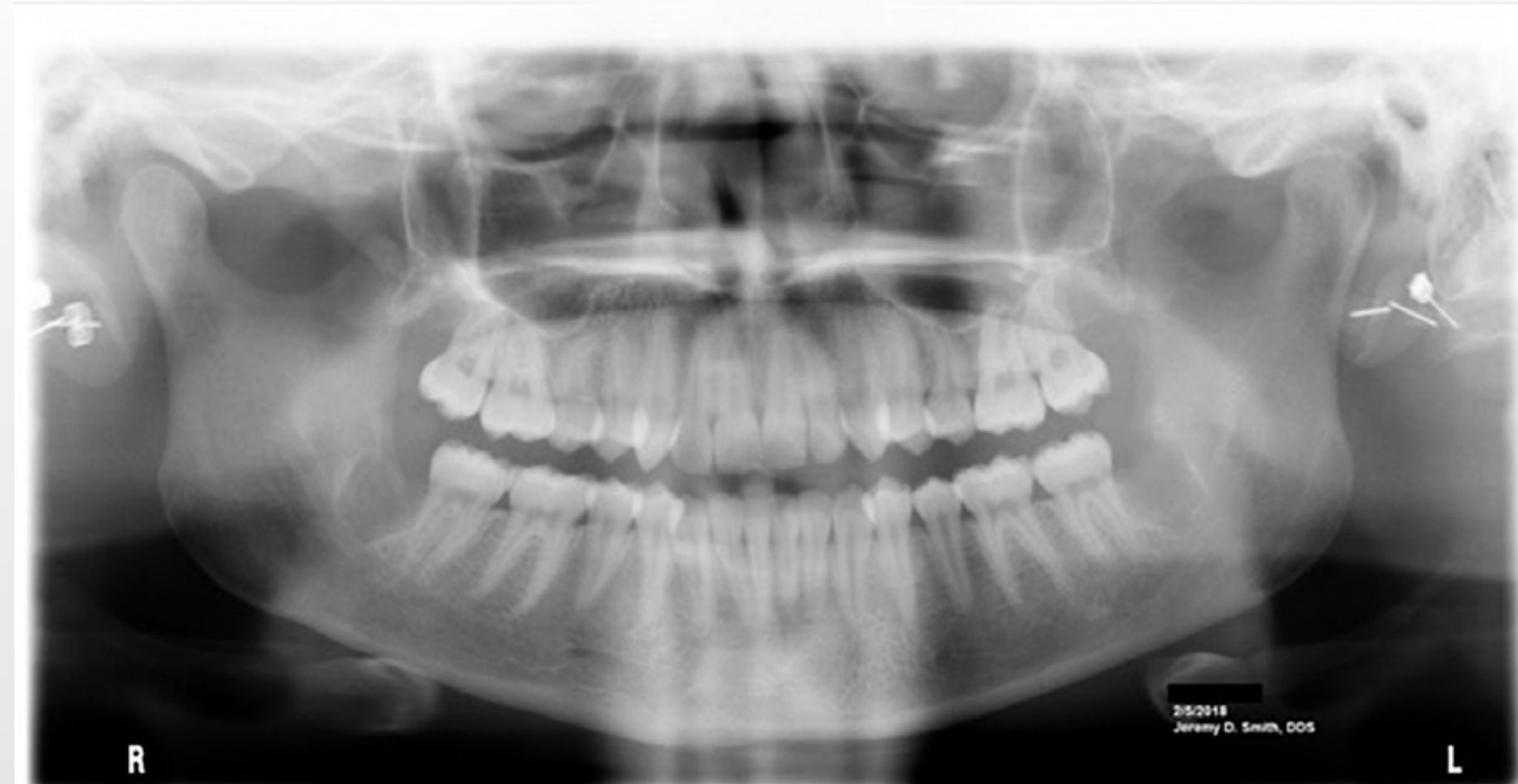

**Final**



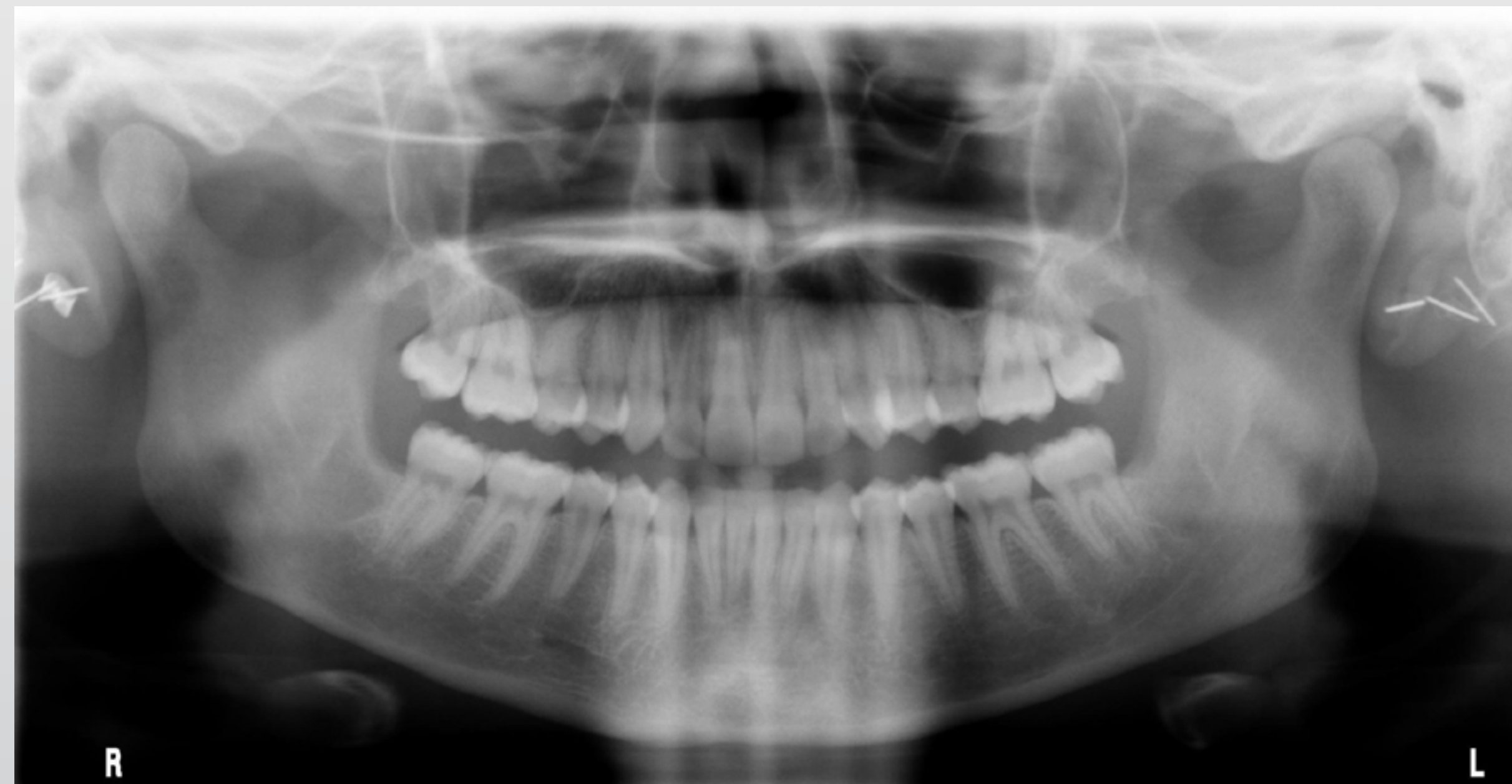

Learn more at **3M.com/ClarityCasesAU**  
and **3M.com/ClarityCasesNZ**