

Case Study: 3M™ Clarity™ Aligners

Correction of Moderate Crowding.

Age: 56

Chief concern: Anterior crowding on both arches

Case diagnostics: Class I, well-balanced facial profile, moderate crowding, normal overbite and overjet, thin periodontal biotype with mild recession on lower anteriors

Total number of aligners: 53 planned

Clarity™ Flex: Stages 1-24

Clarity™ Force: Stages 43-53

Wear interval: 1 week

Treatment time: Treatment is estimated at 16 months and currently in month 7

Case courtesy of:

Dr. Christian Groth
Birmingham, MI – USA

Initial

Progress - 7 months

Profile at rest



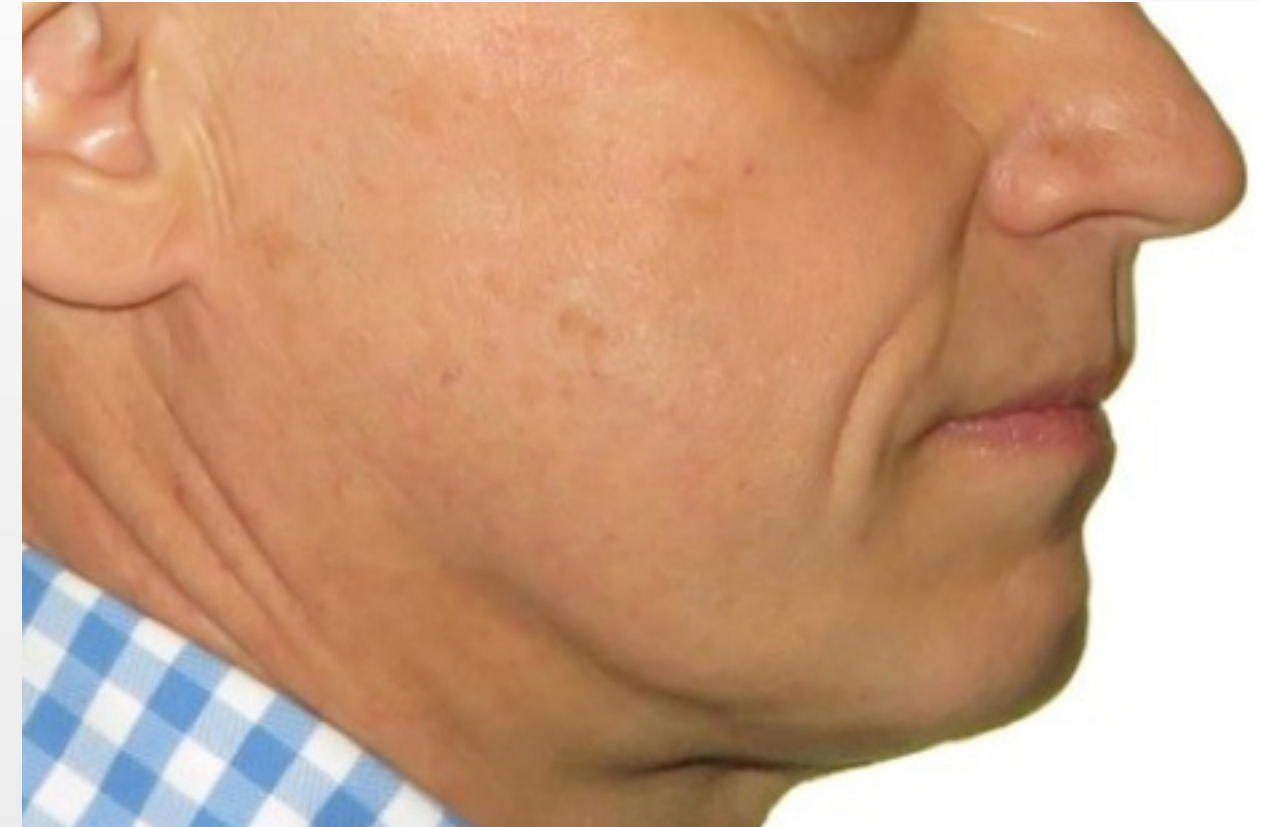

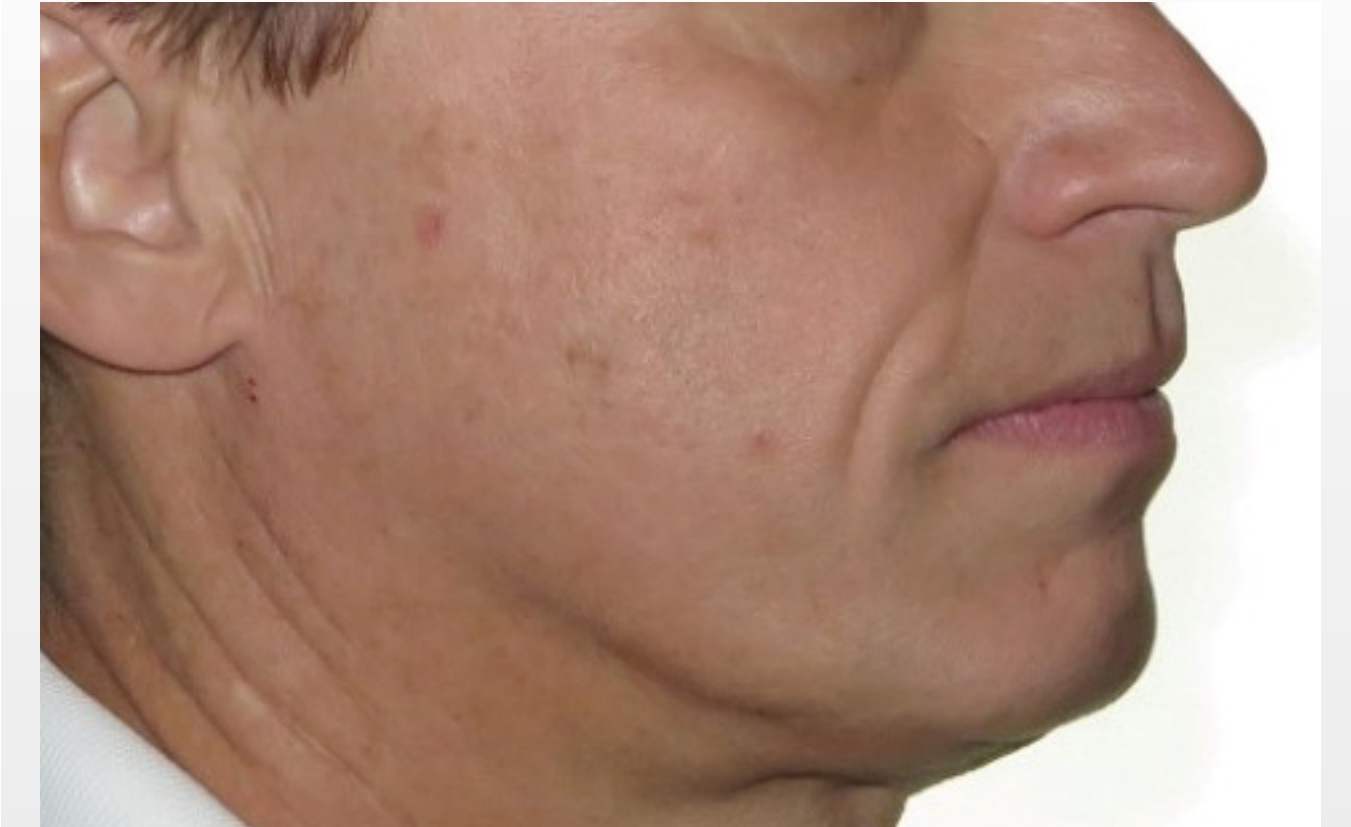

Face at rest



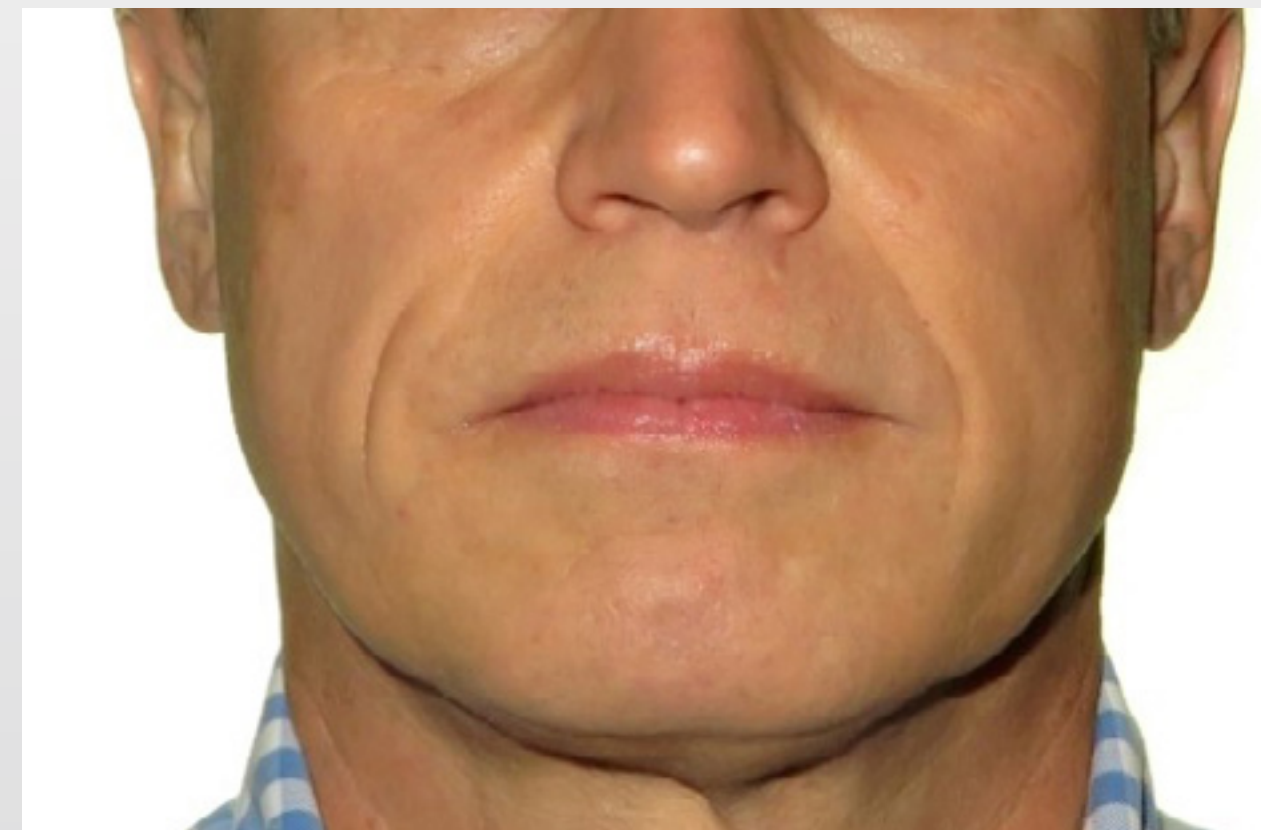

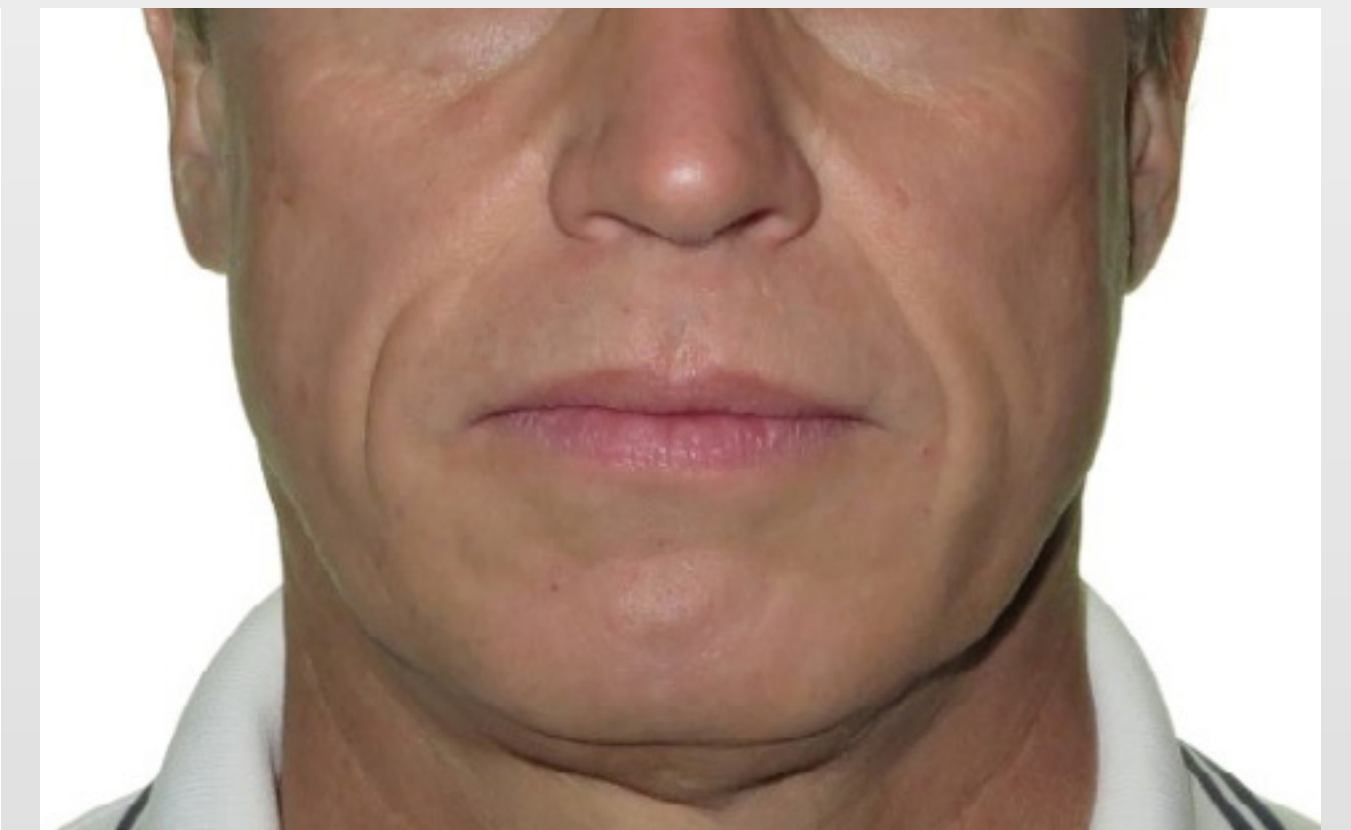

Face smiling



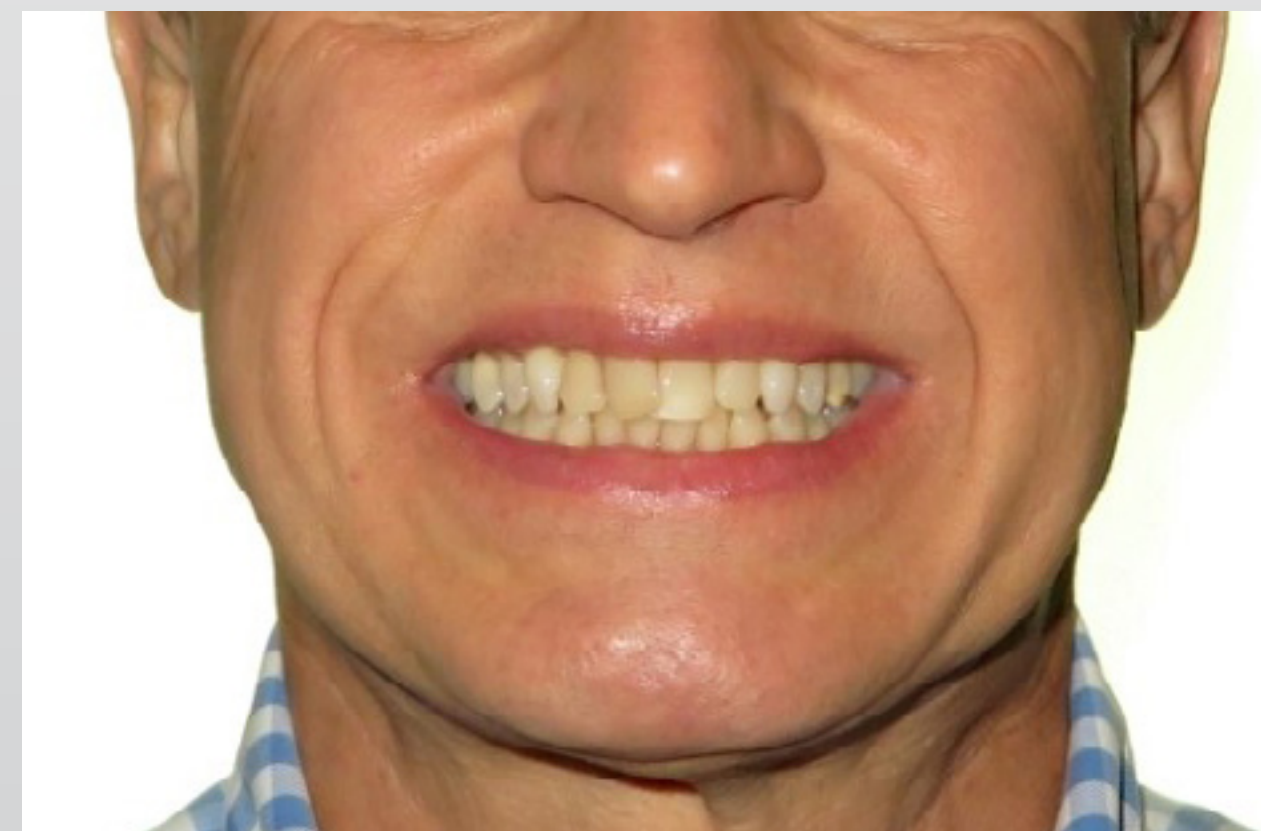

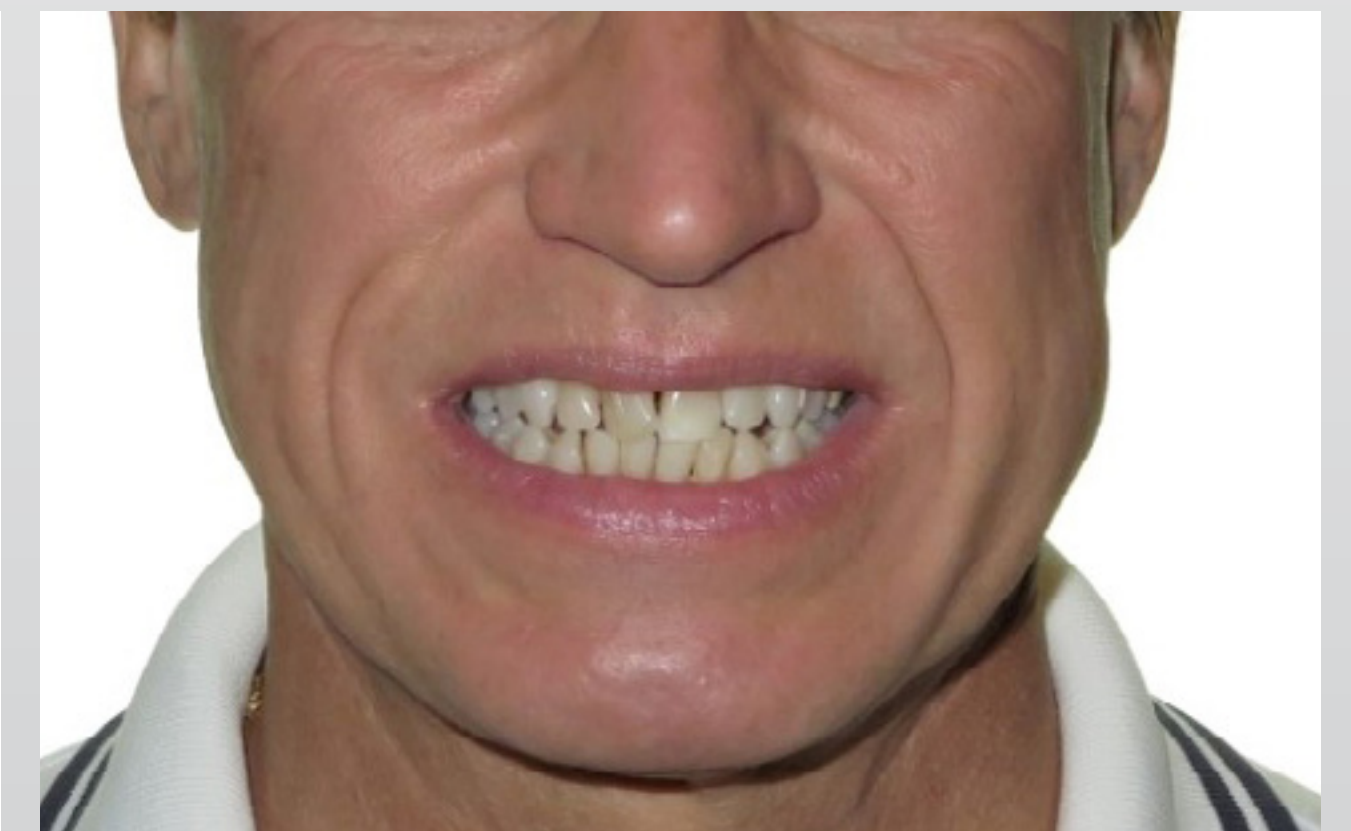

Initial

Progress - 7 months

Progress w/Aligners - 7 months

**Occlusal –
maxillary**



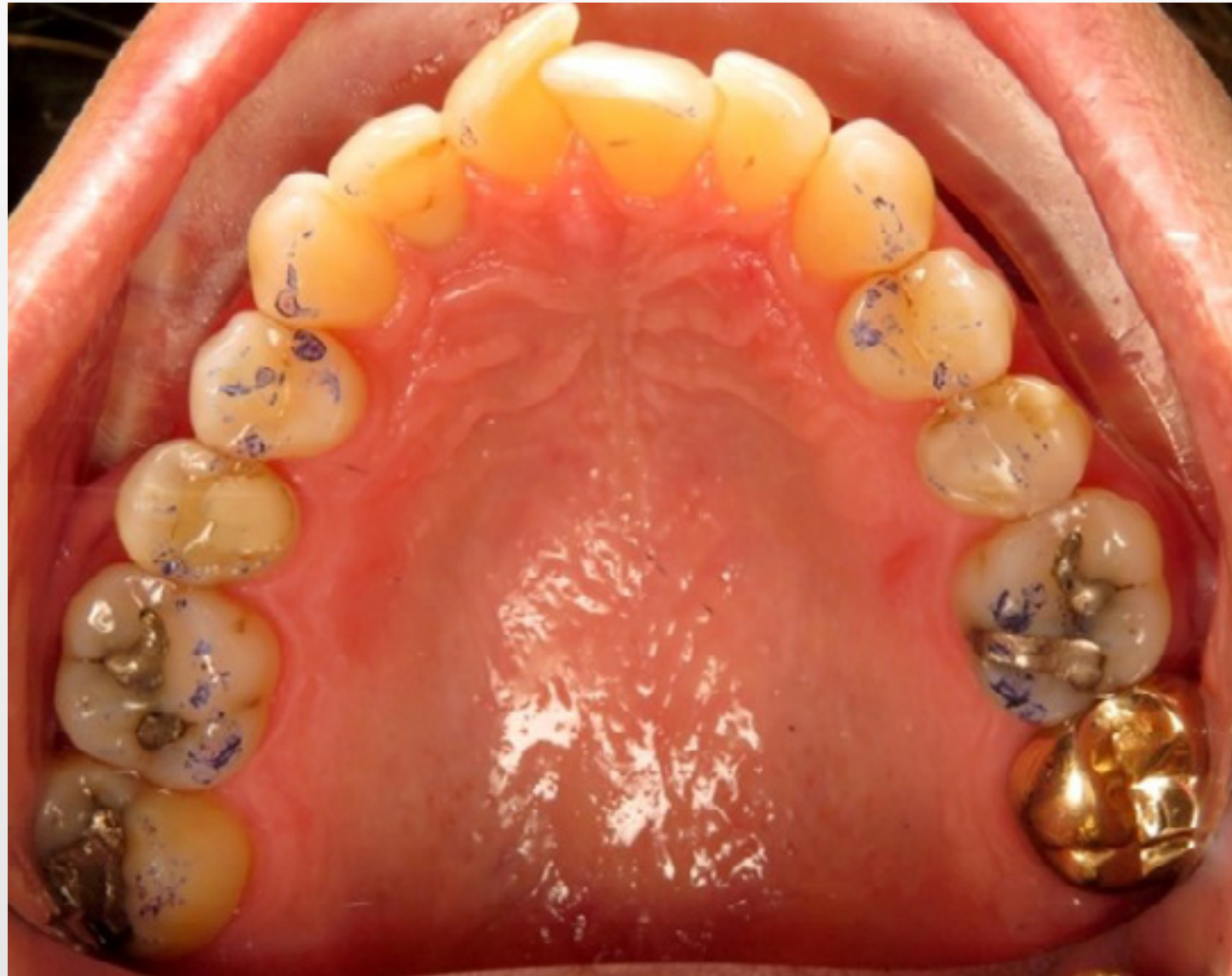

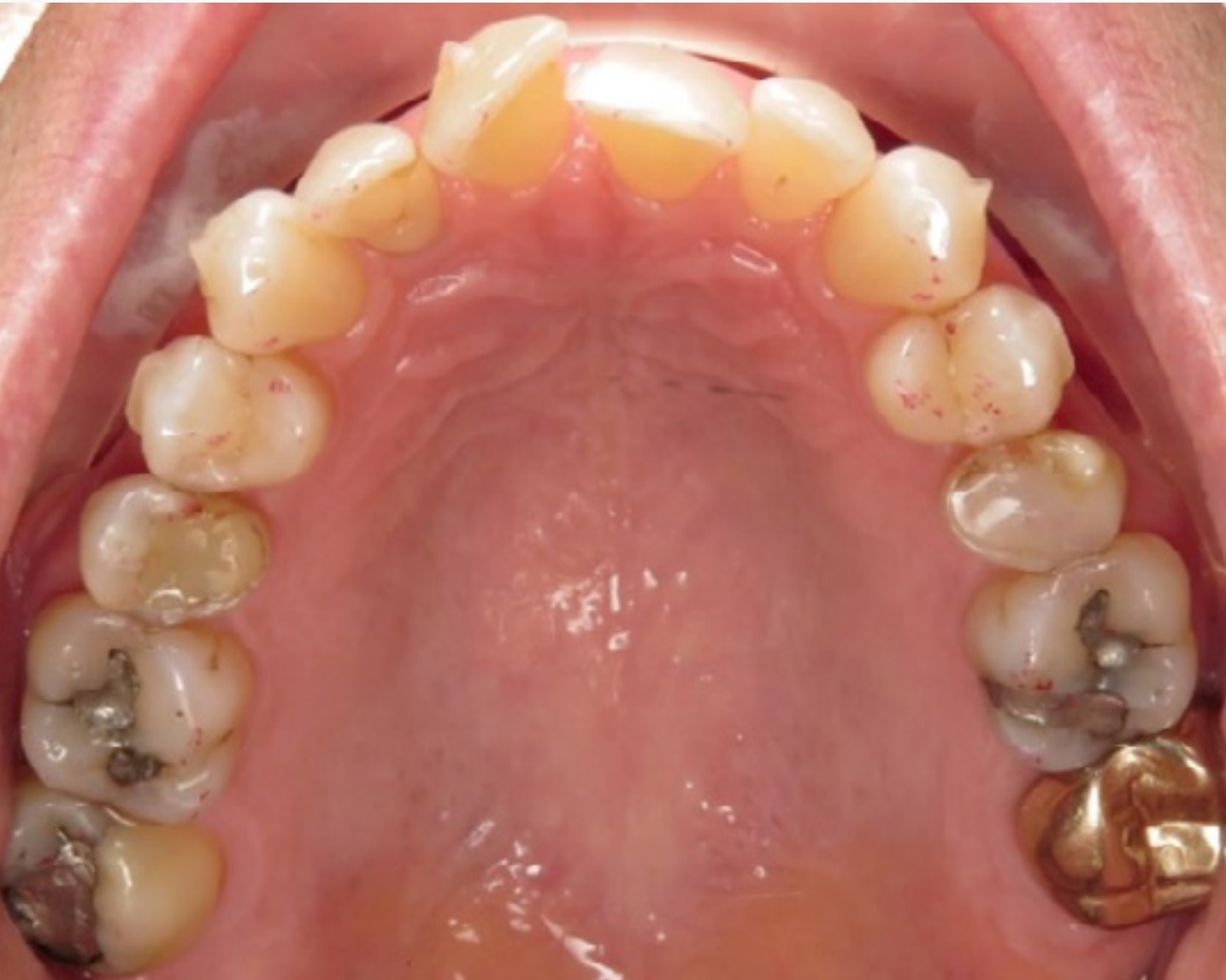

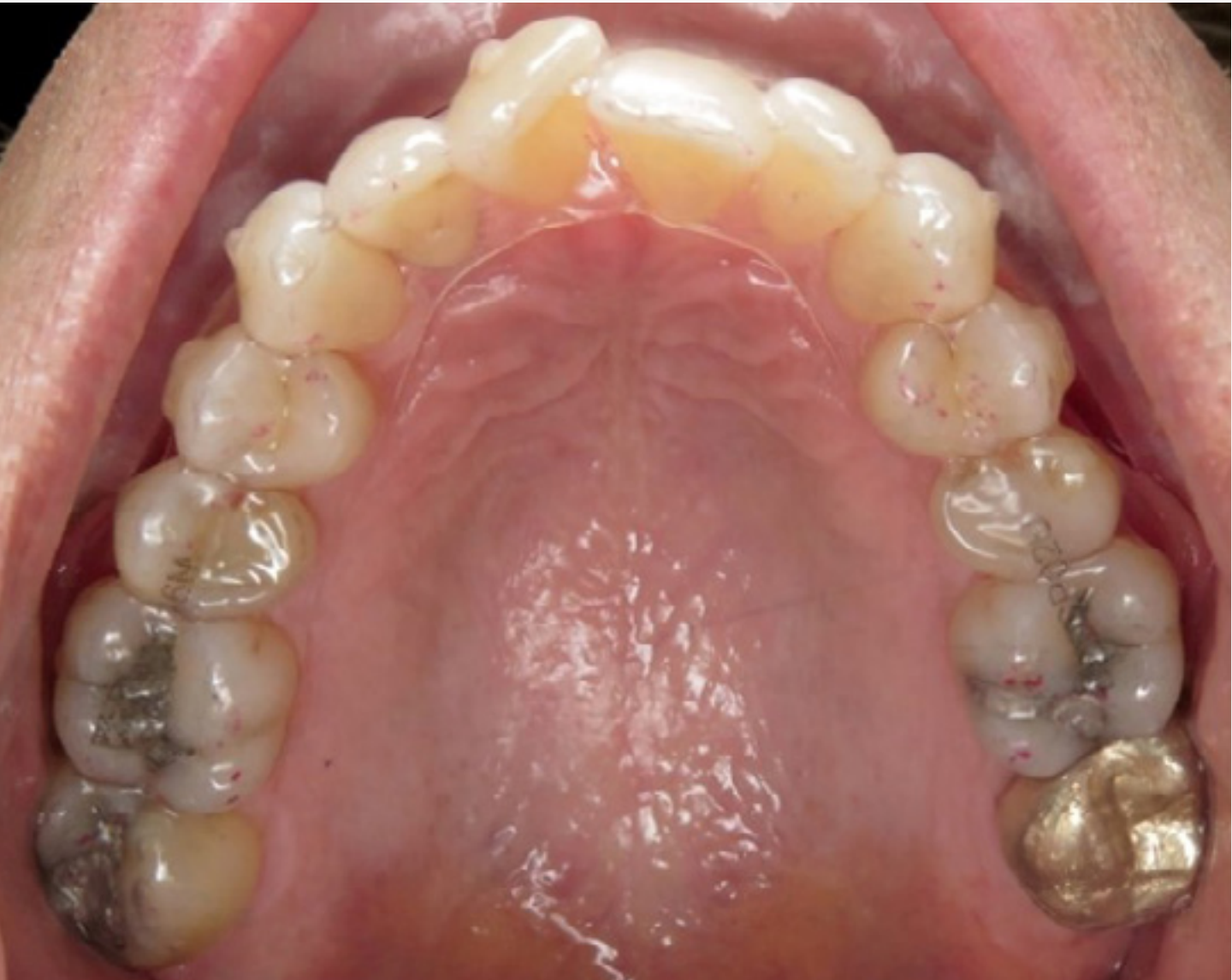

**Occlusal –
mandibular**



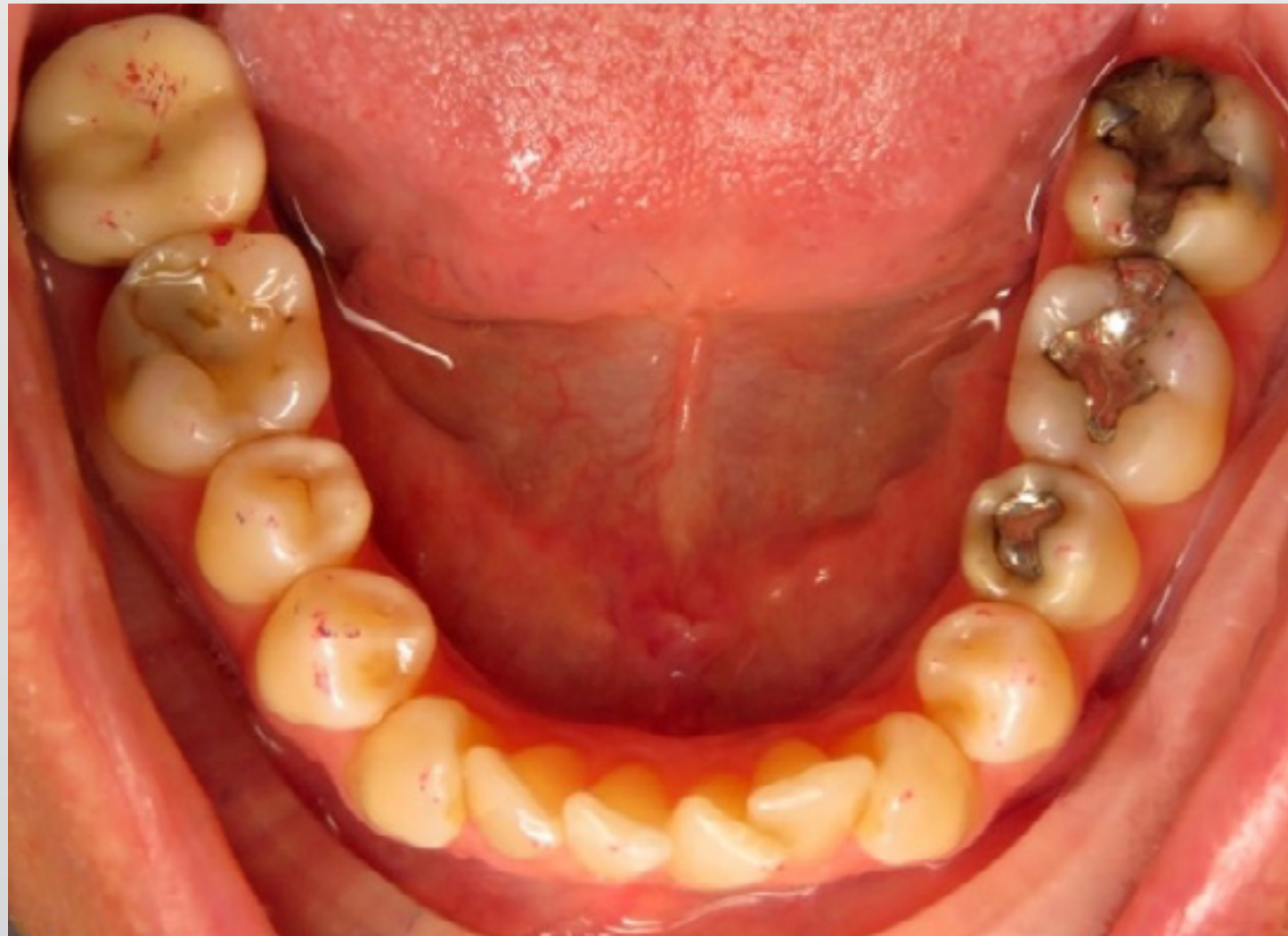

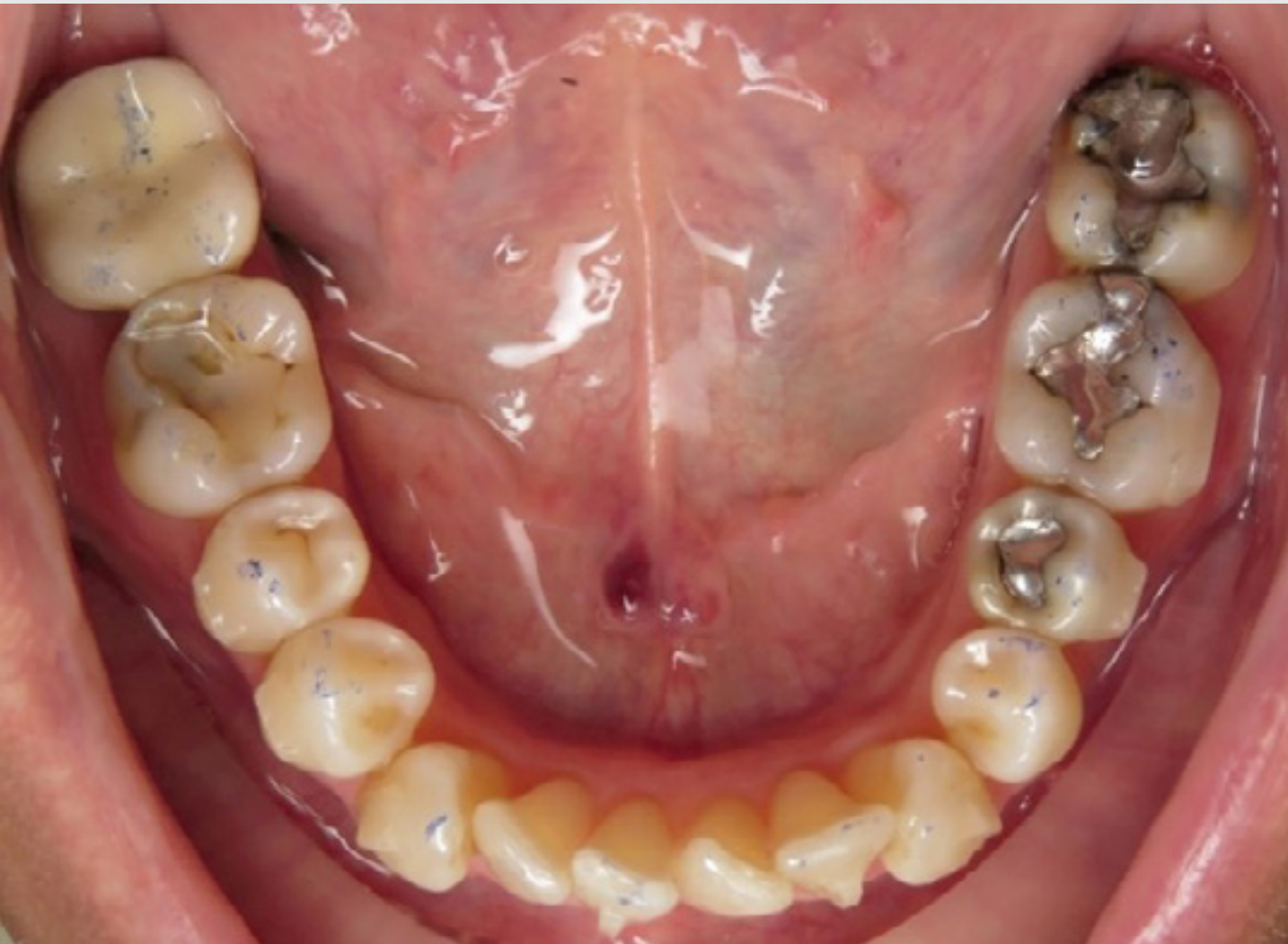

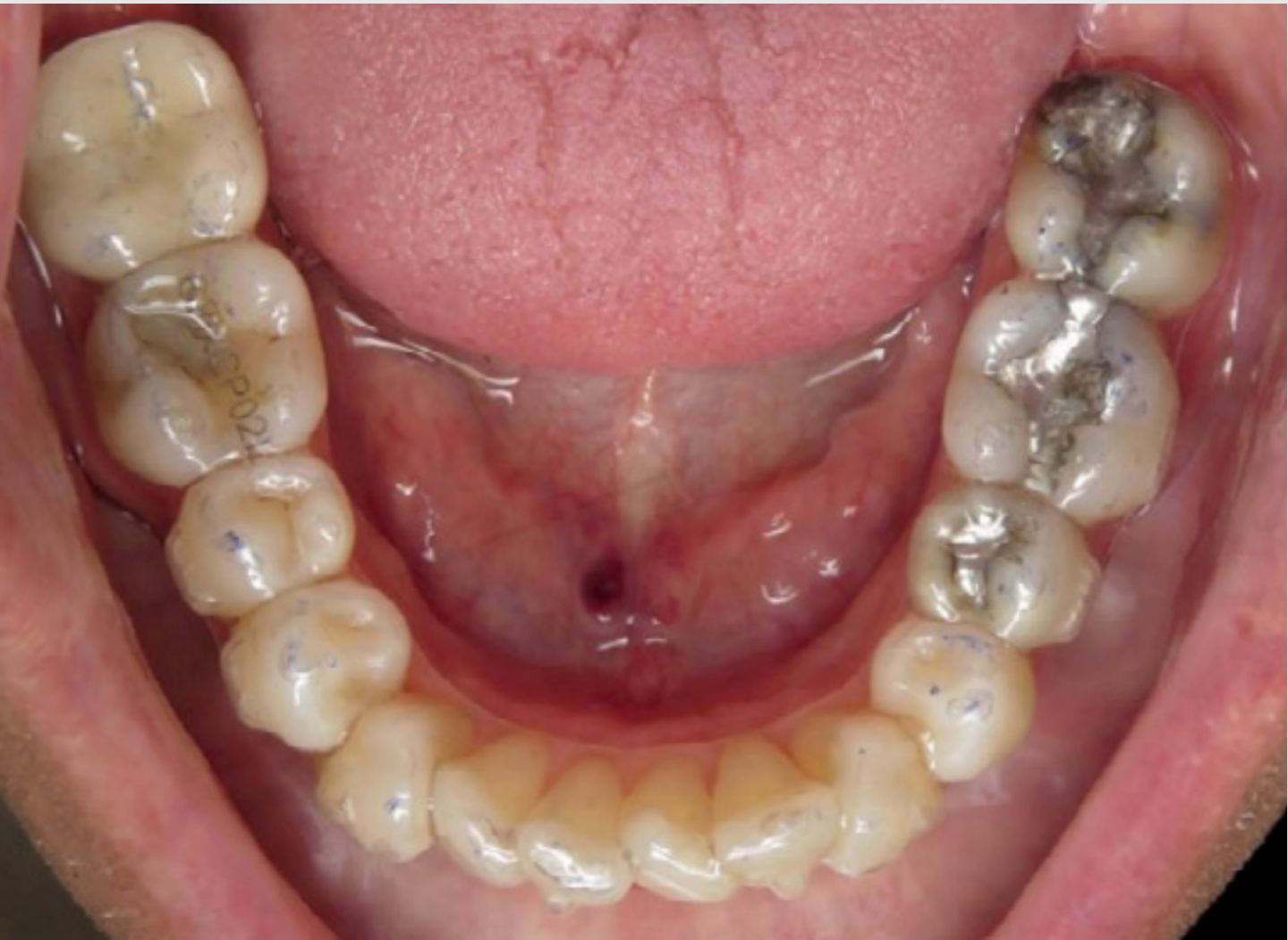

Initial

Progress - 7 months

Progress w/Aligners - 7 months

**Retracted
buccal – right**



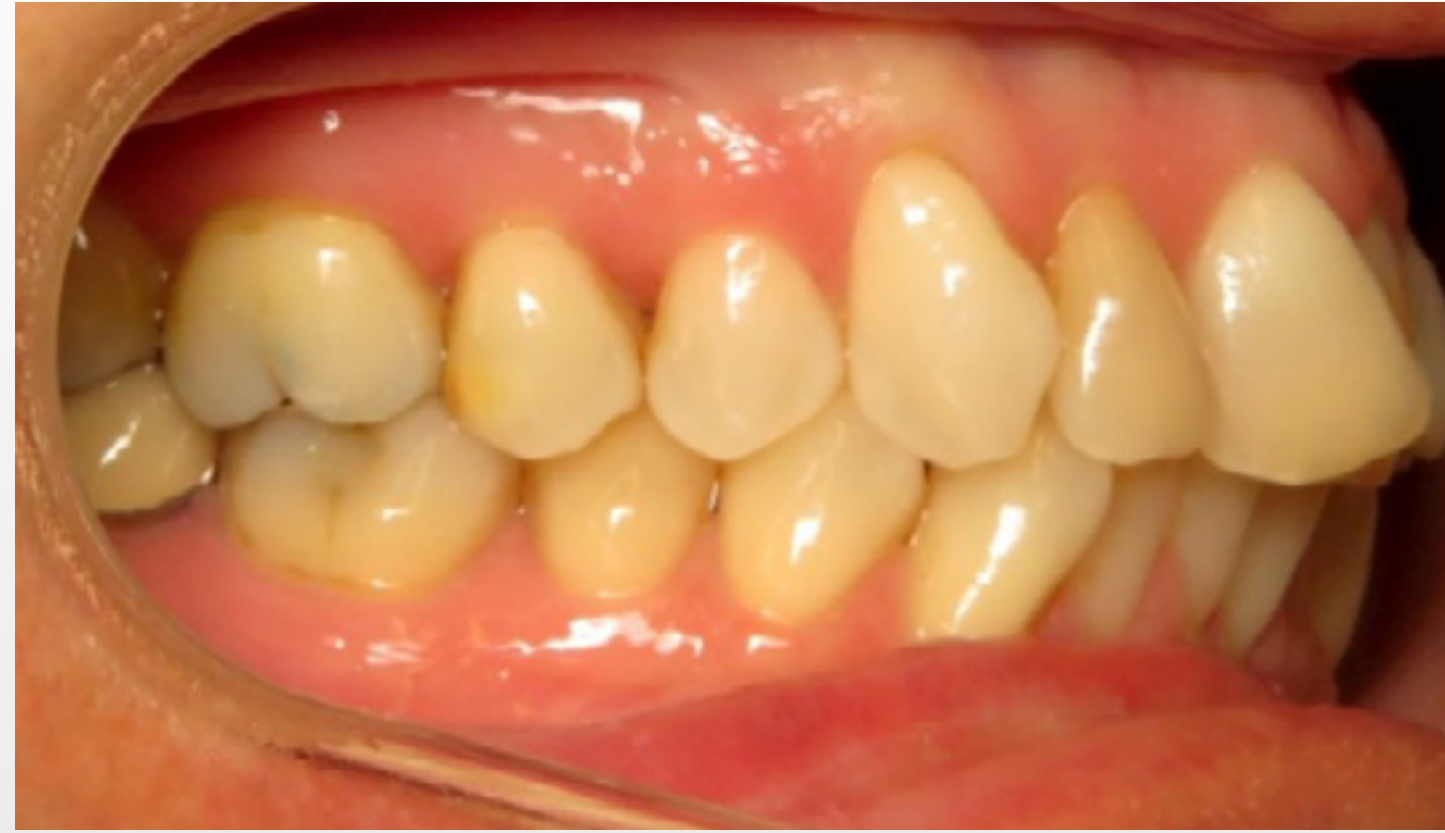

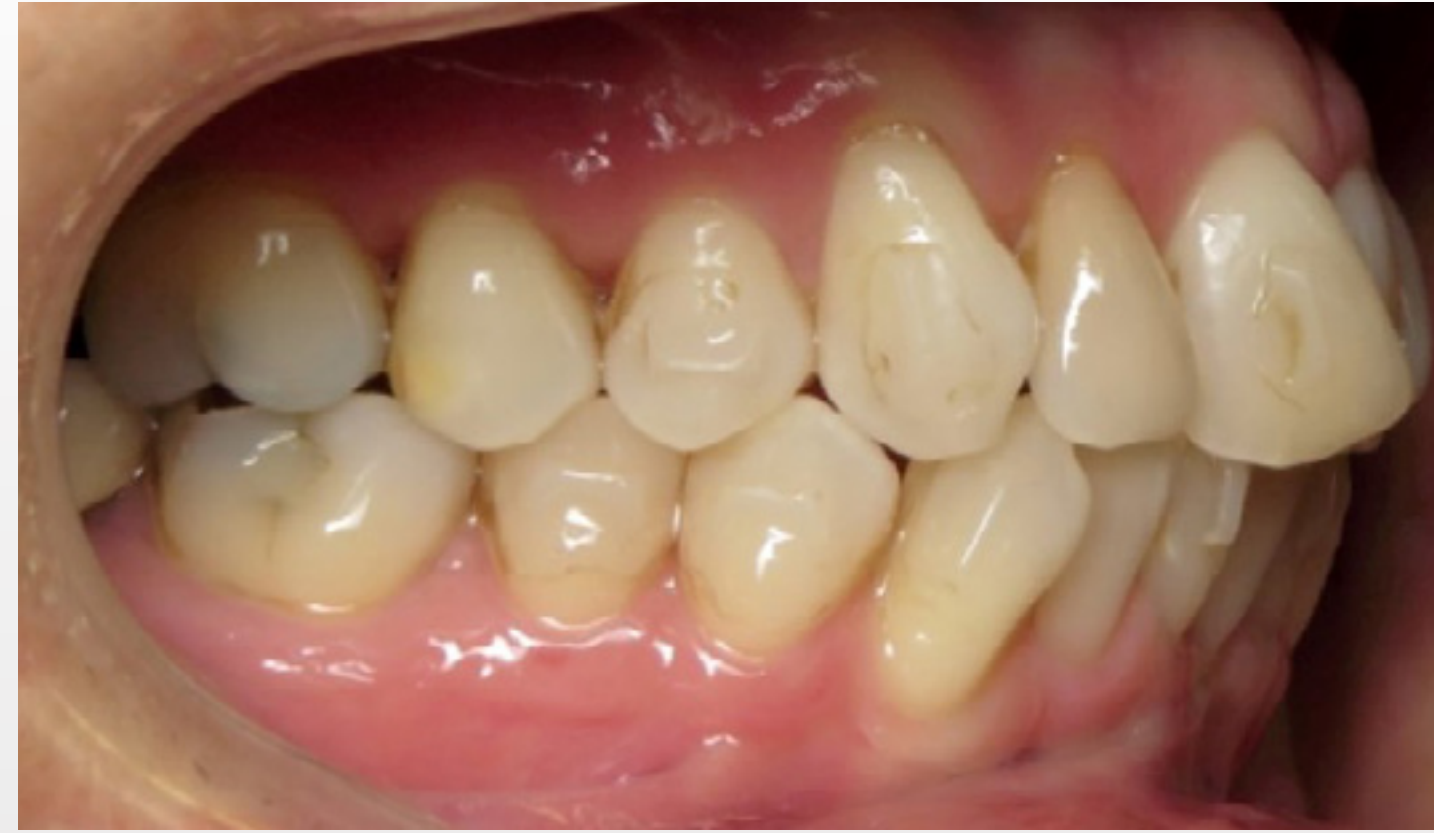

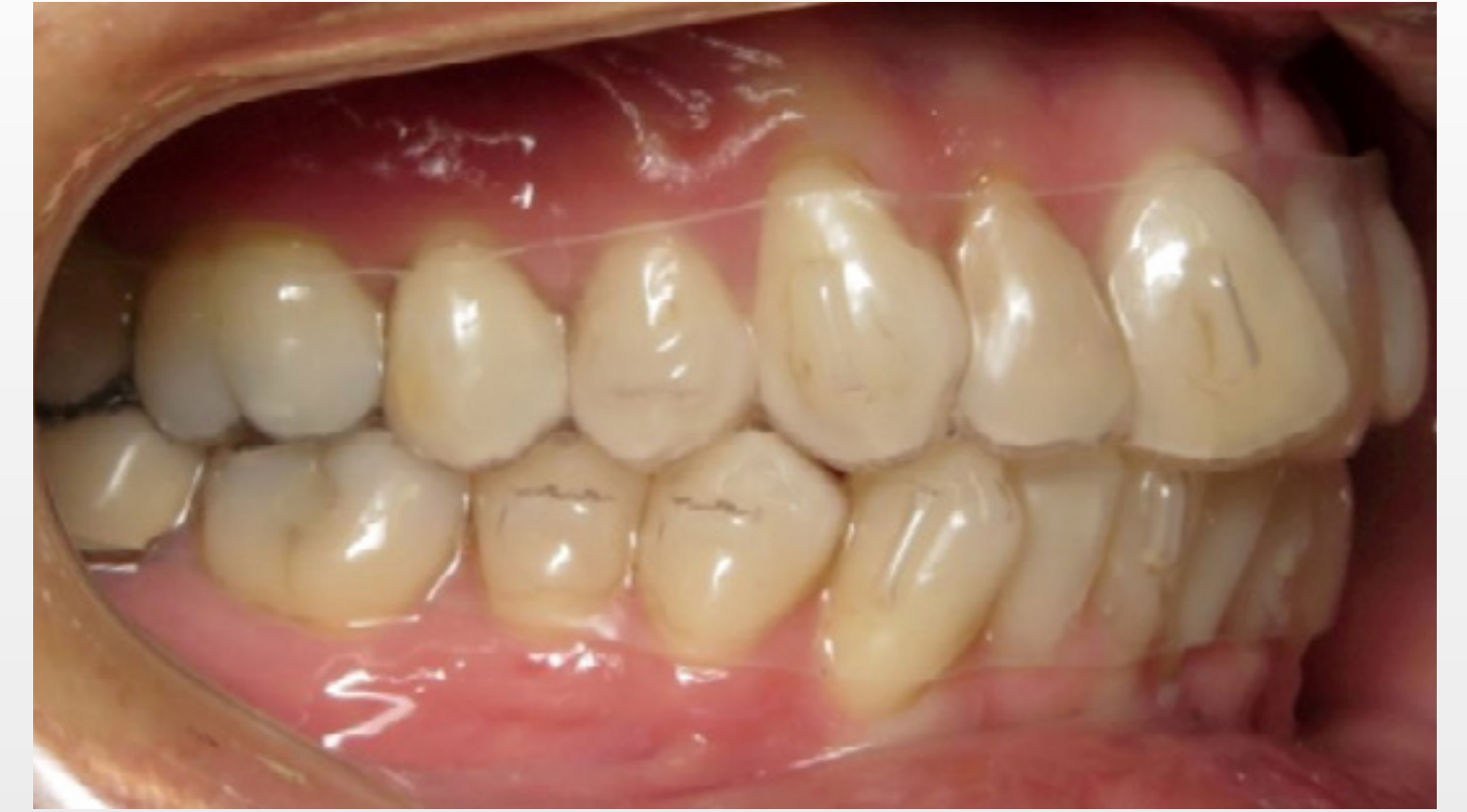

**Retracted
anterior
biting**



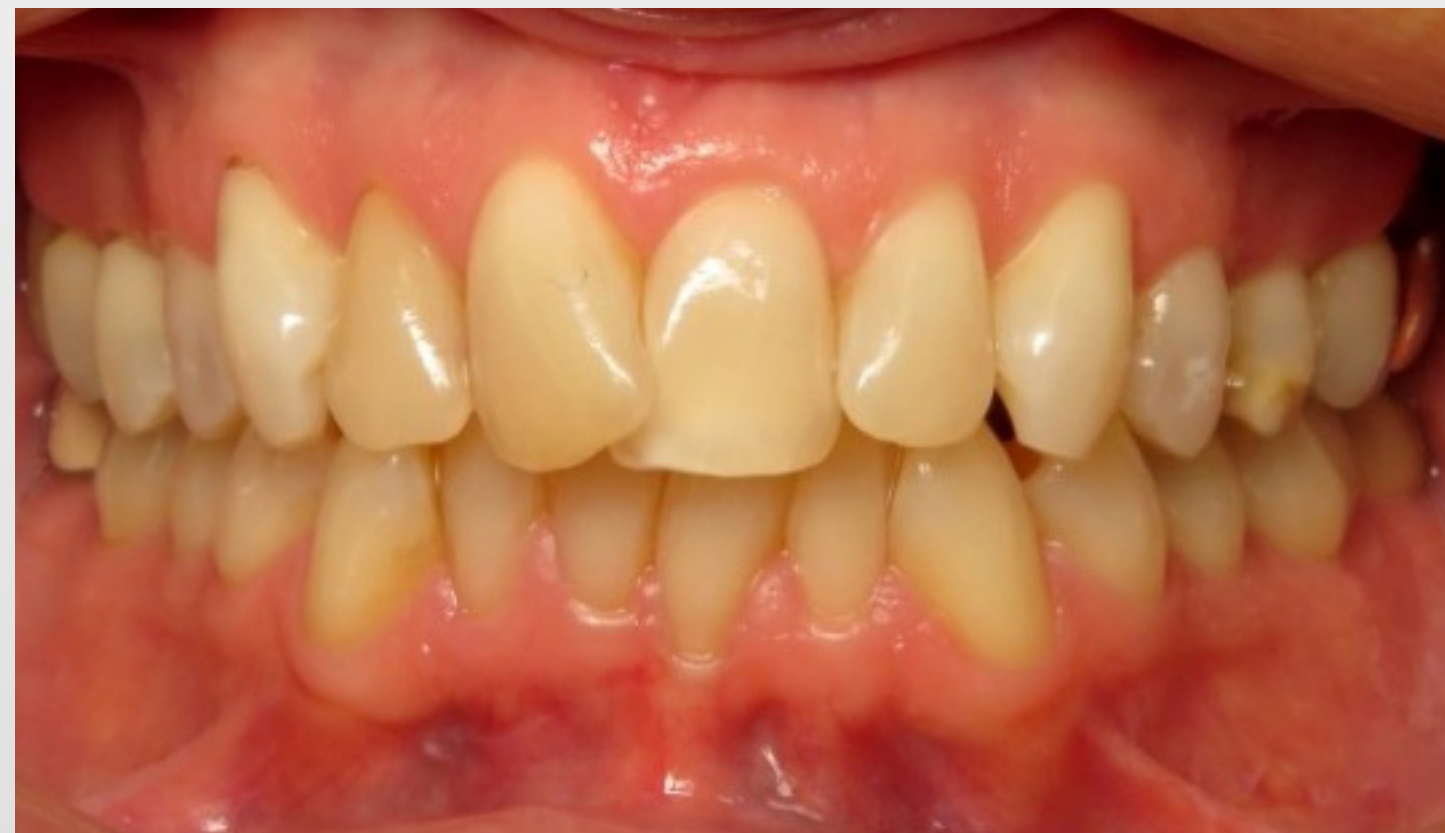

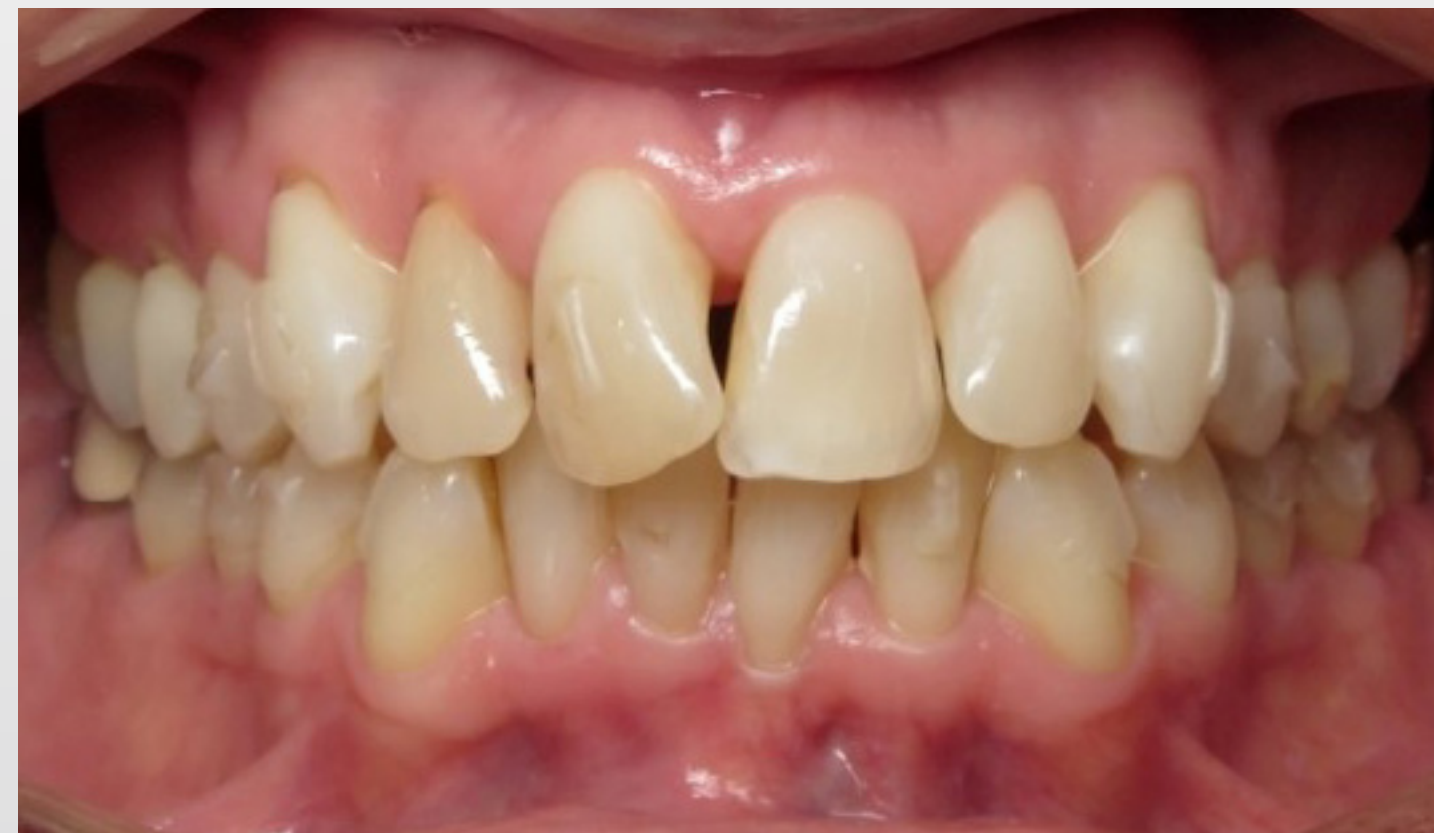

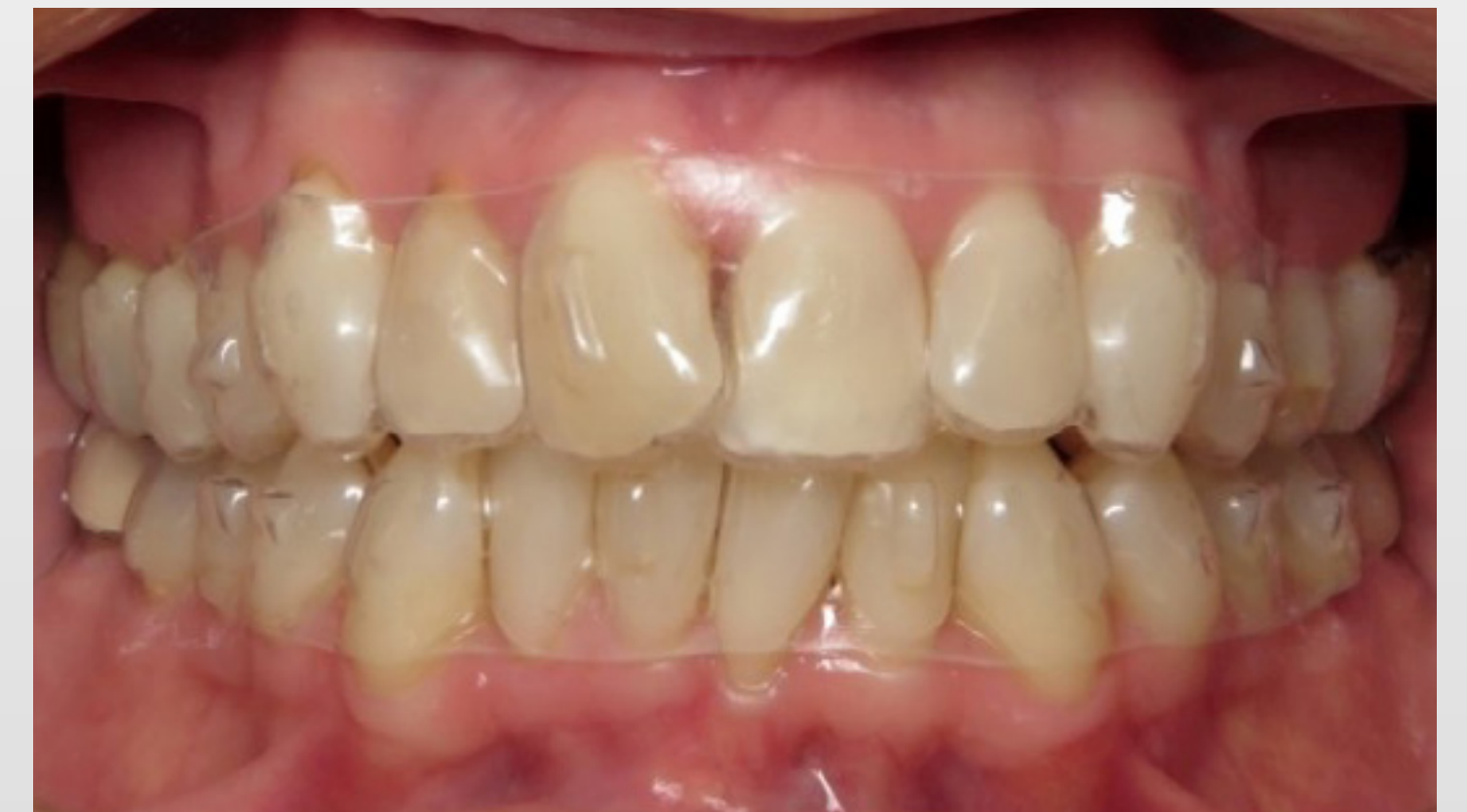

**Retracted
buccal – left**



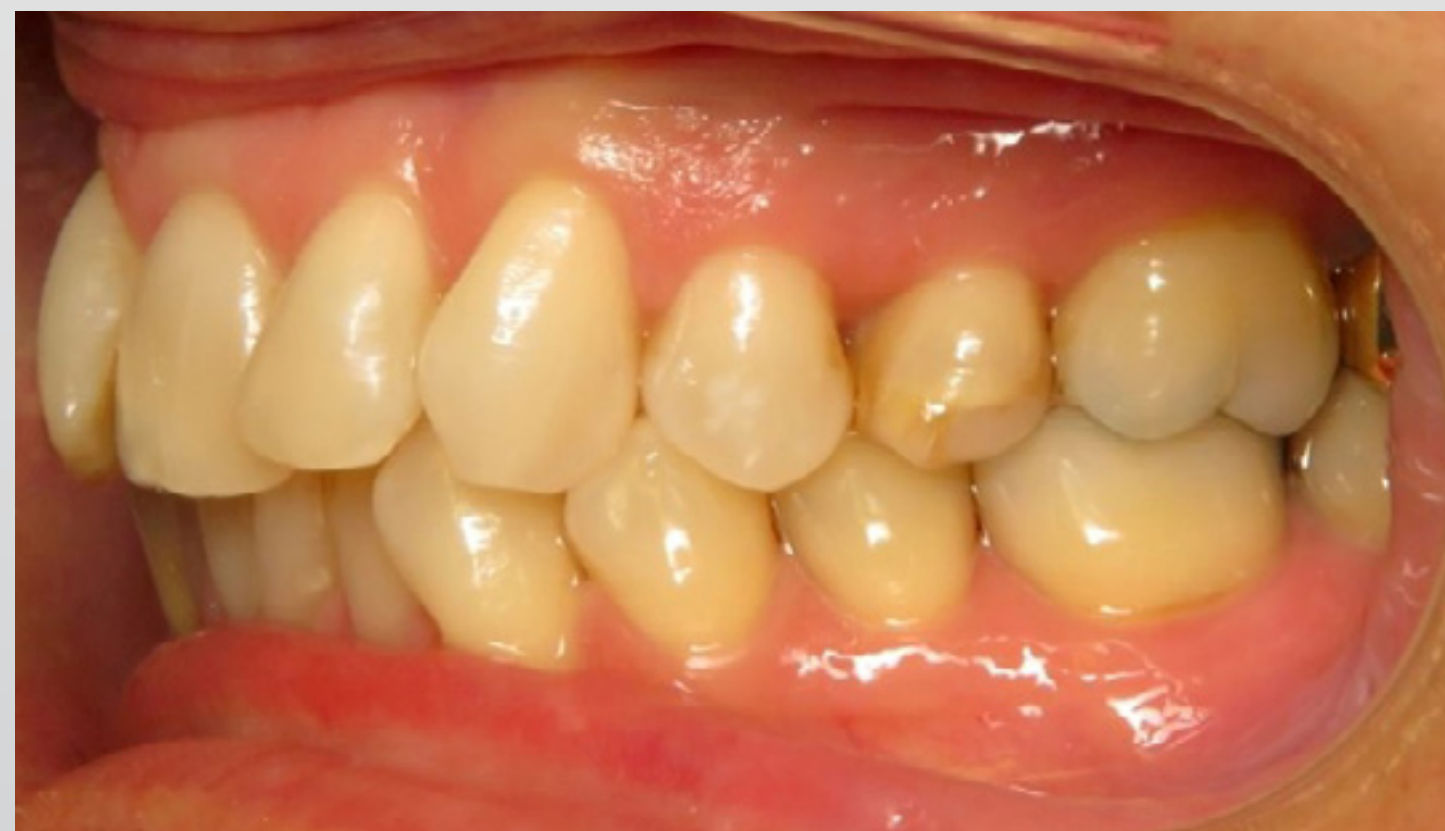

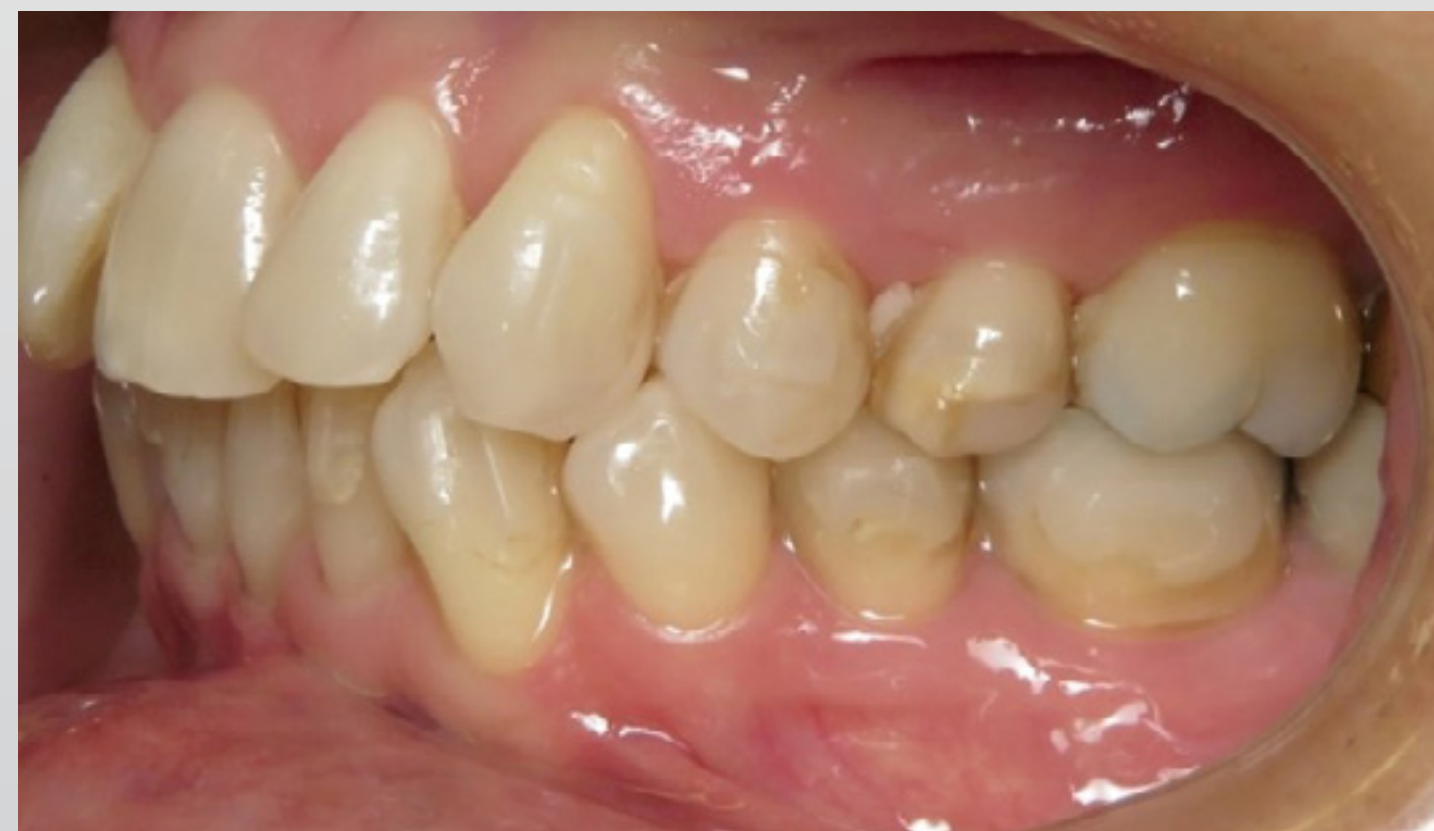

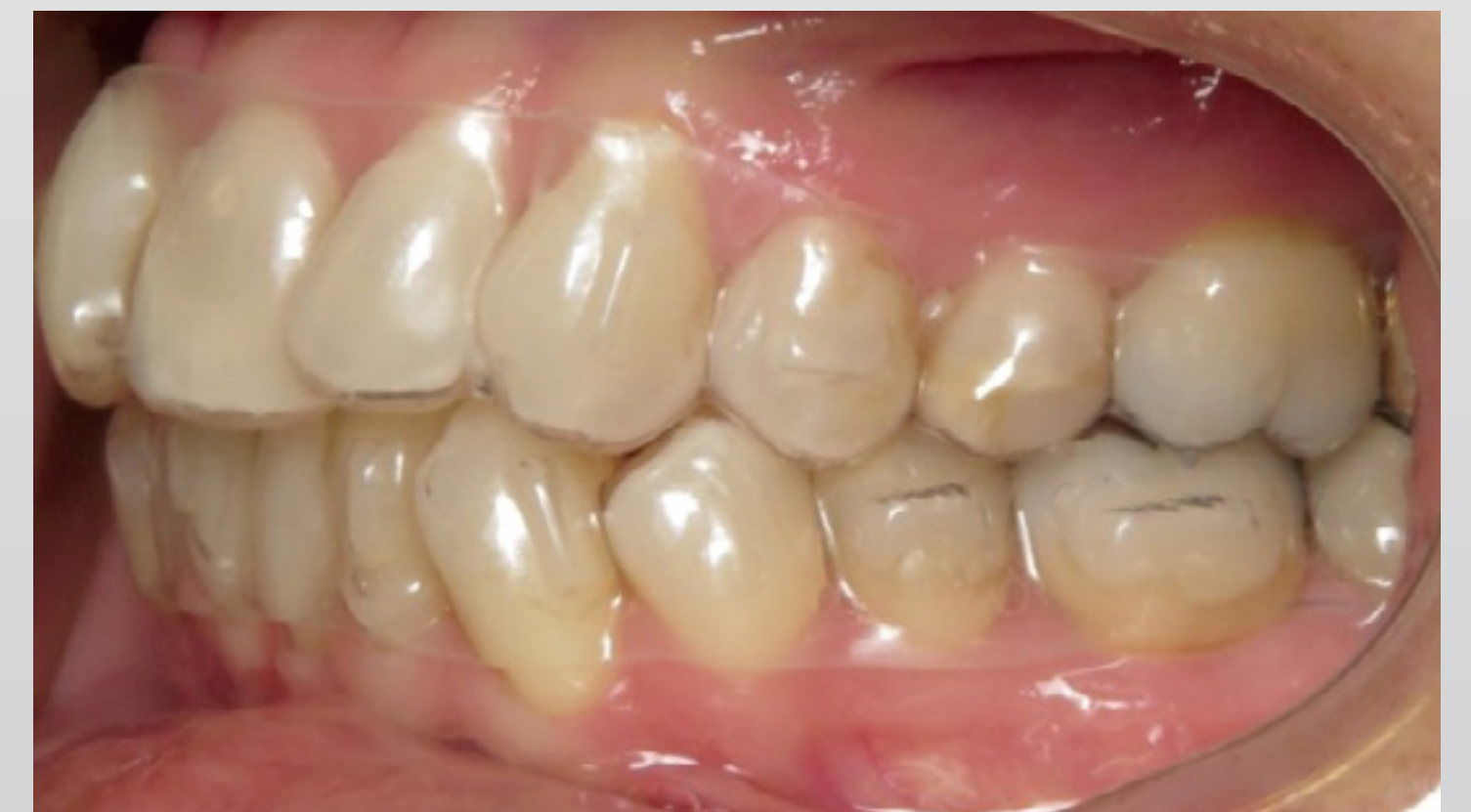

Initial



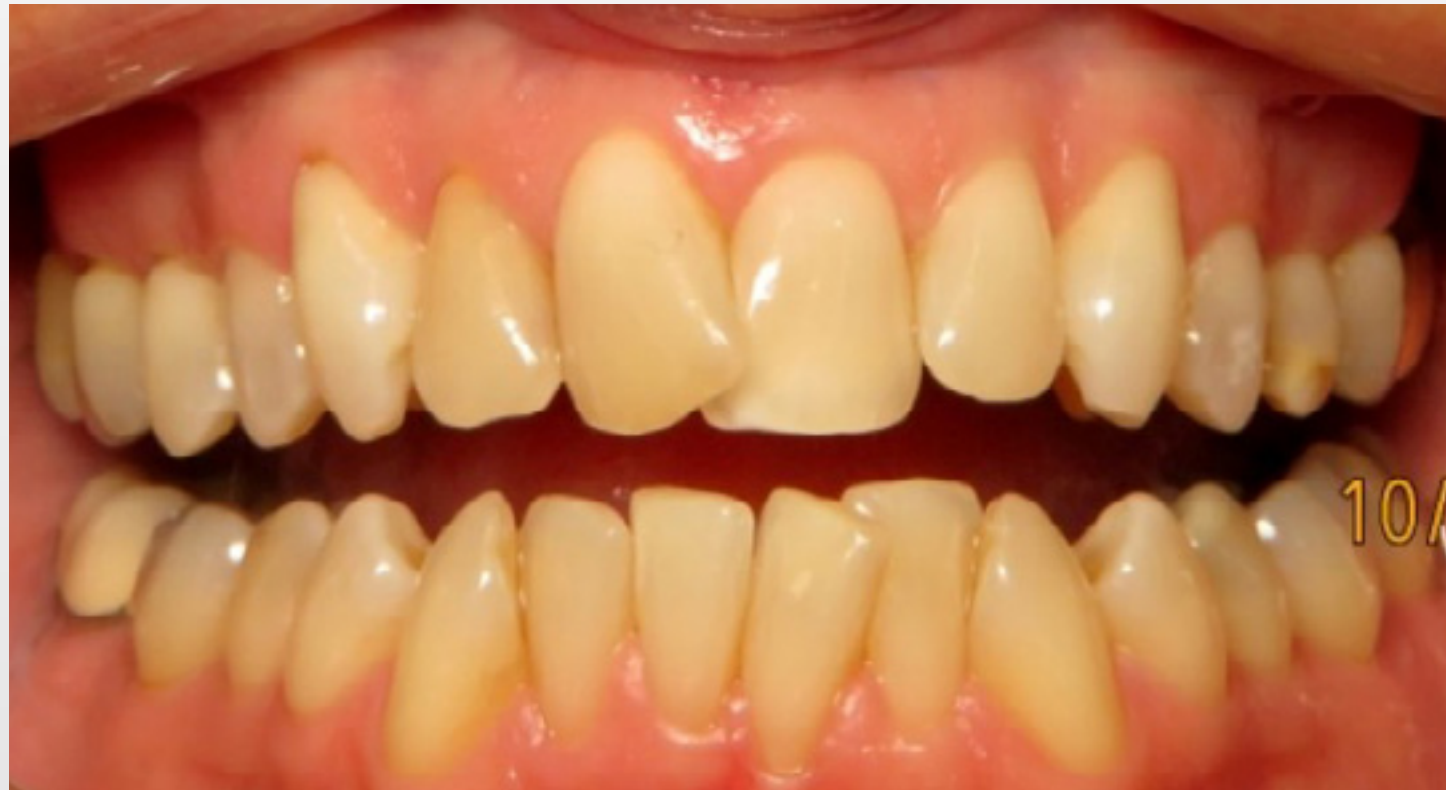

**Anterior
open**

Progress - 7 months



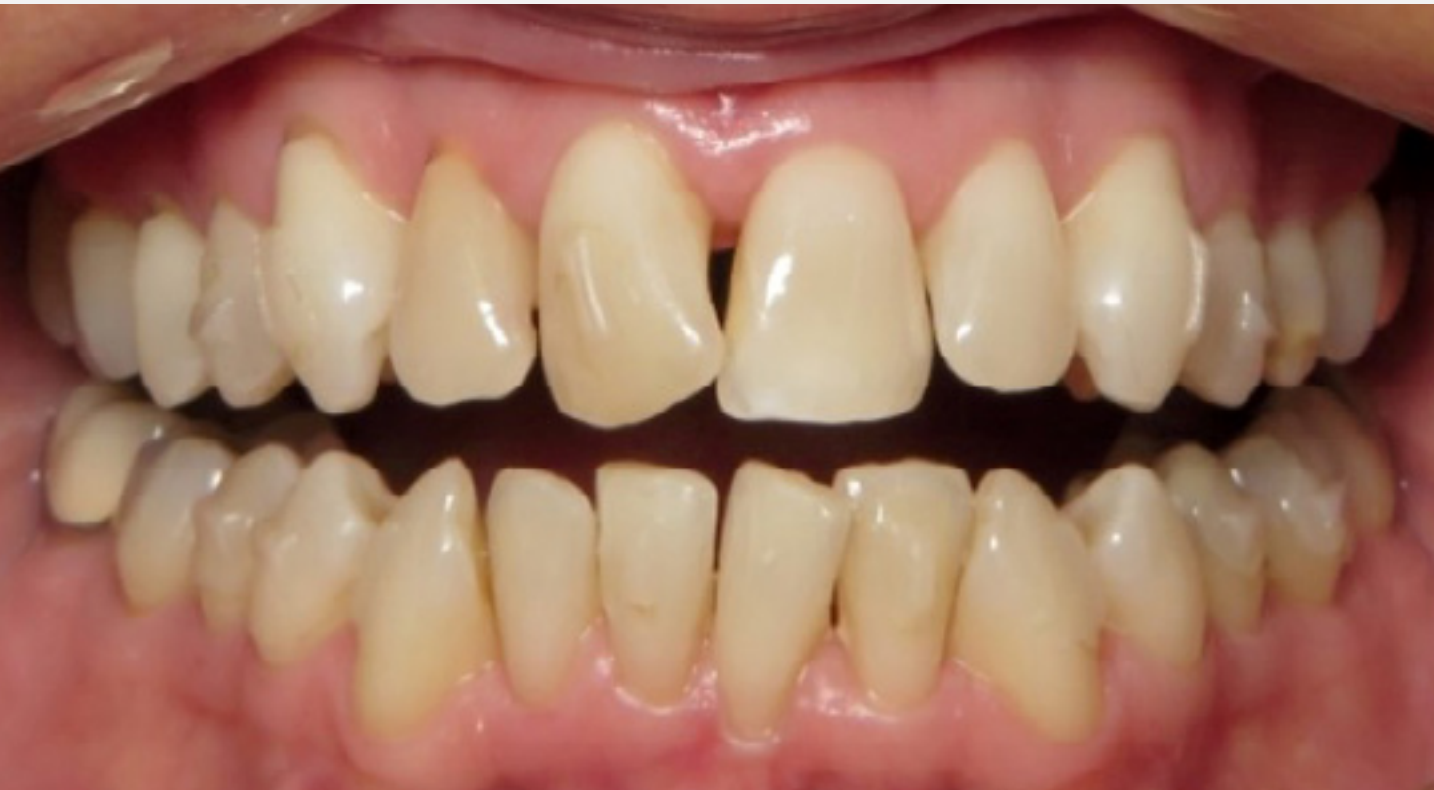

Progress w/Aligners - 7 months



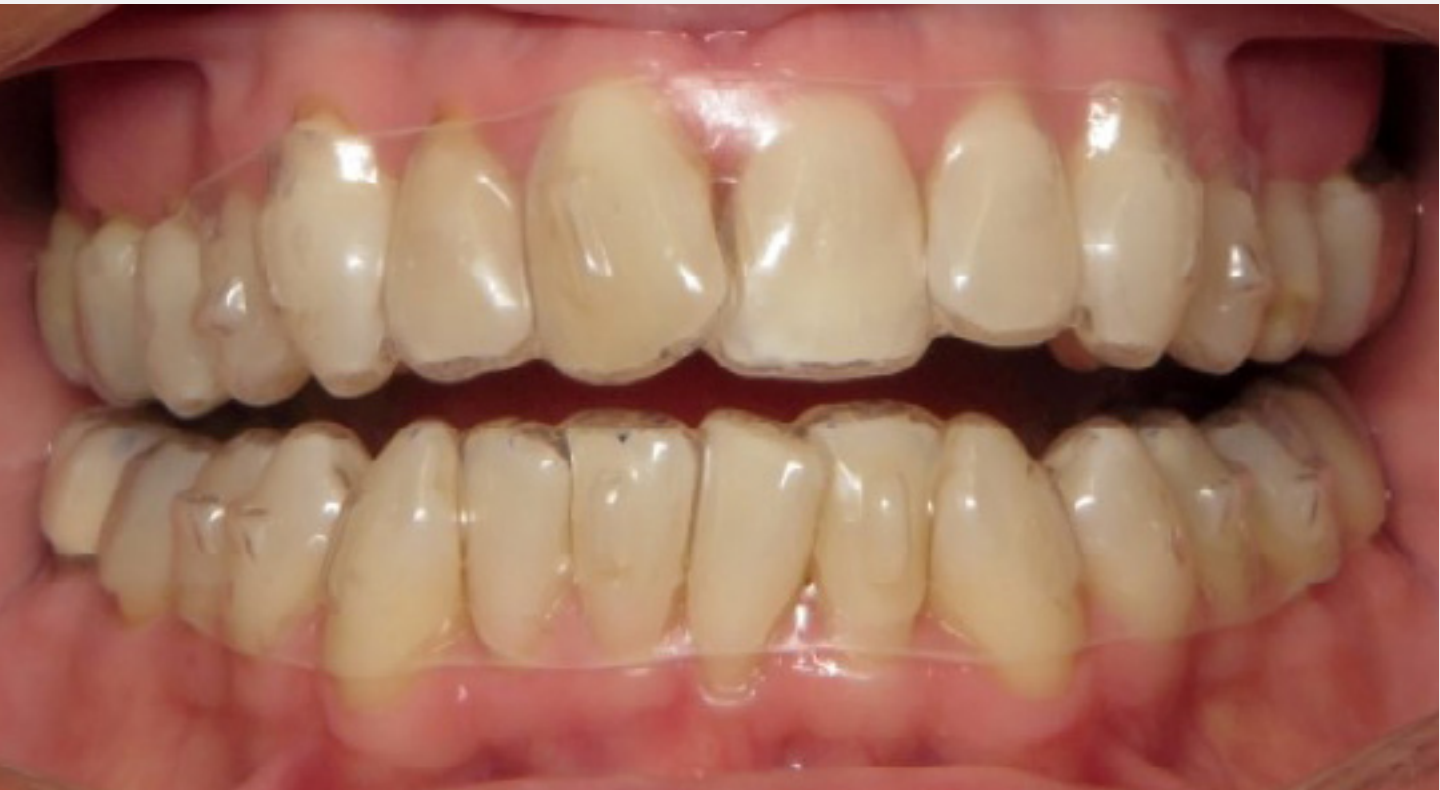

**Retracted
overjet**



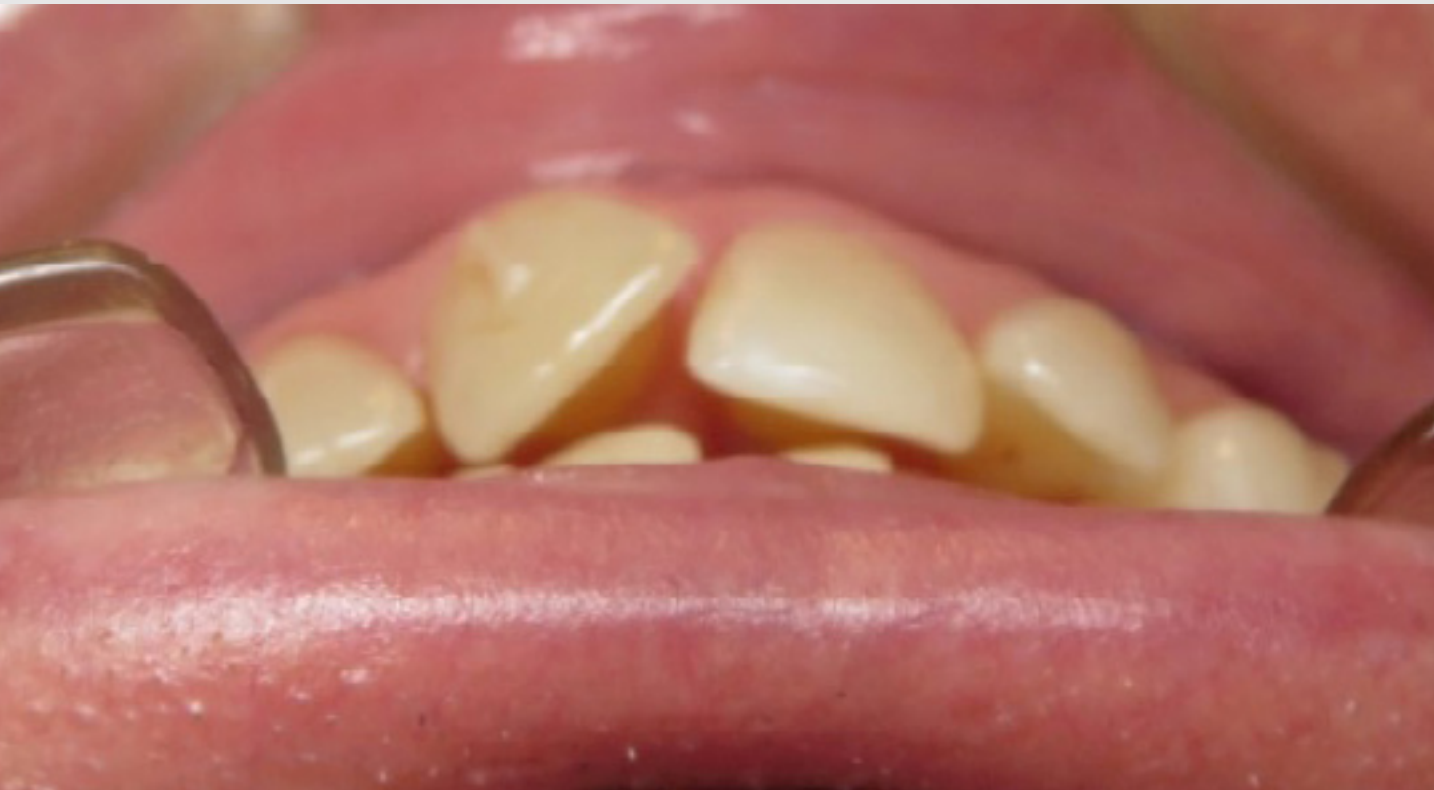

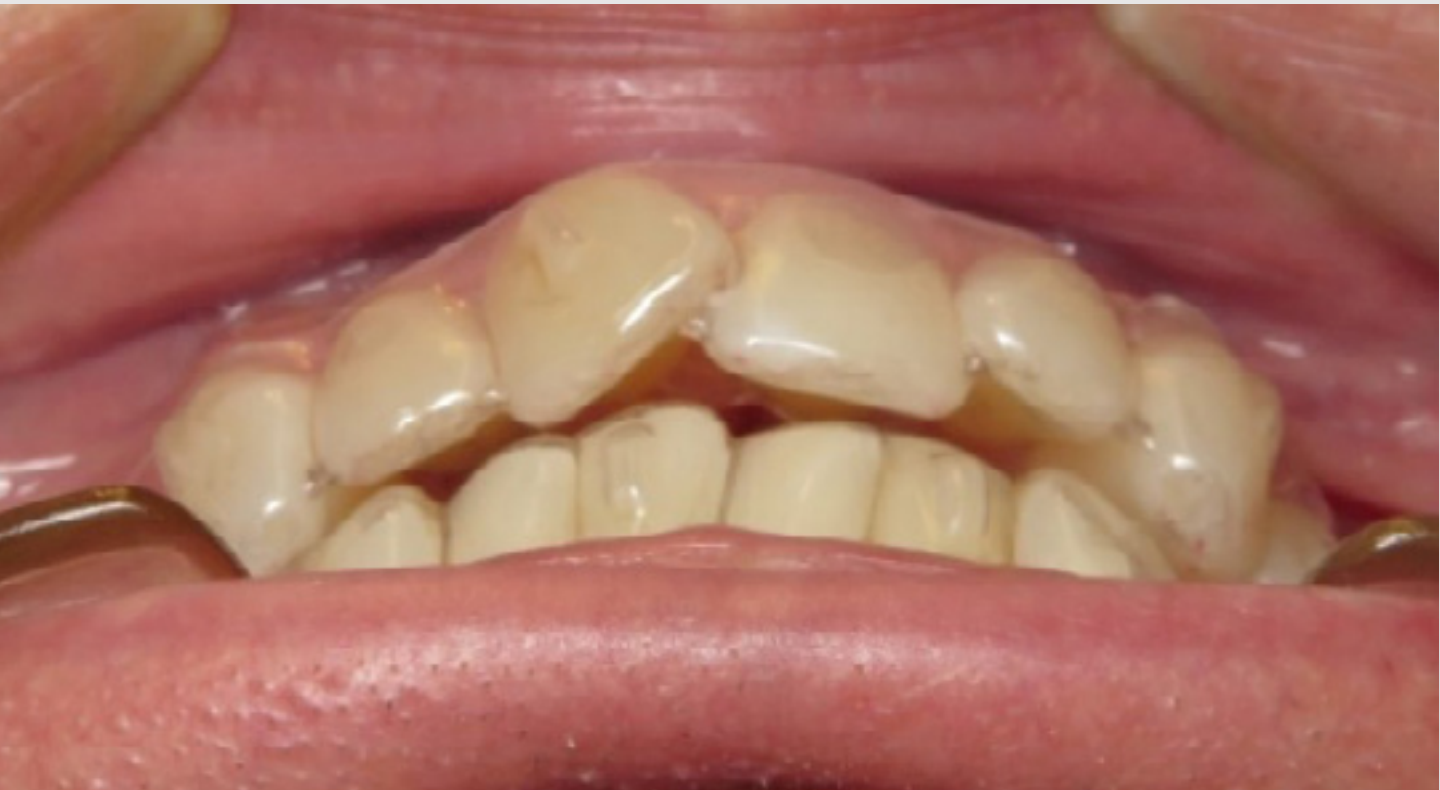

Panoramic radiograph

Initial



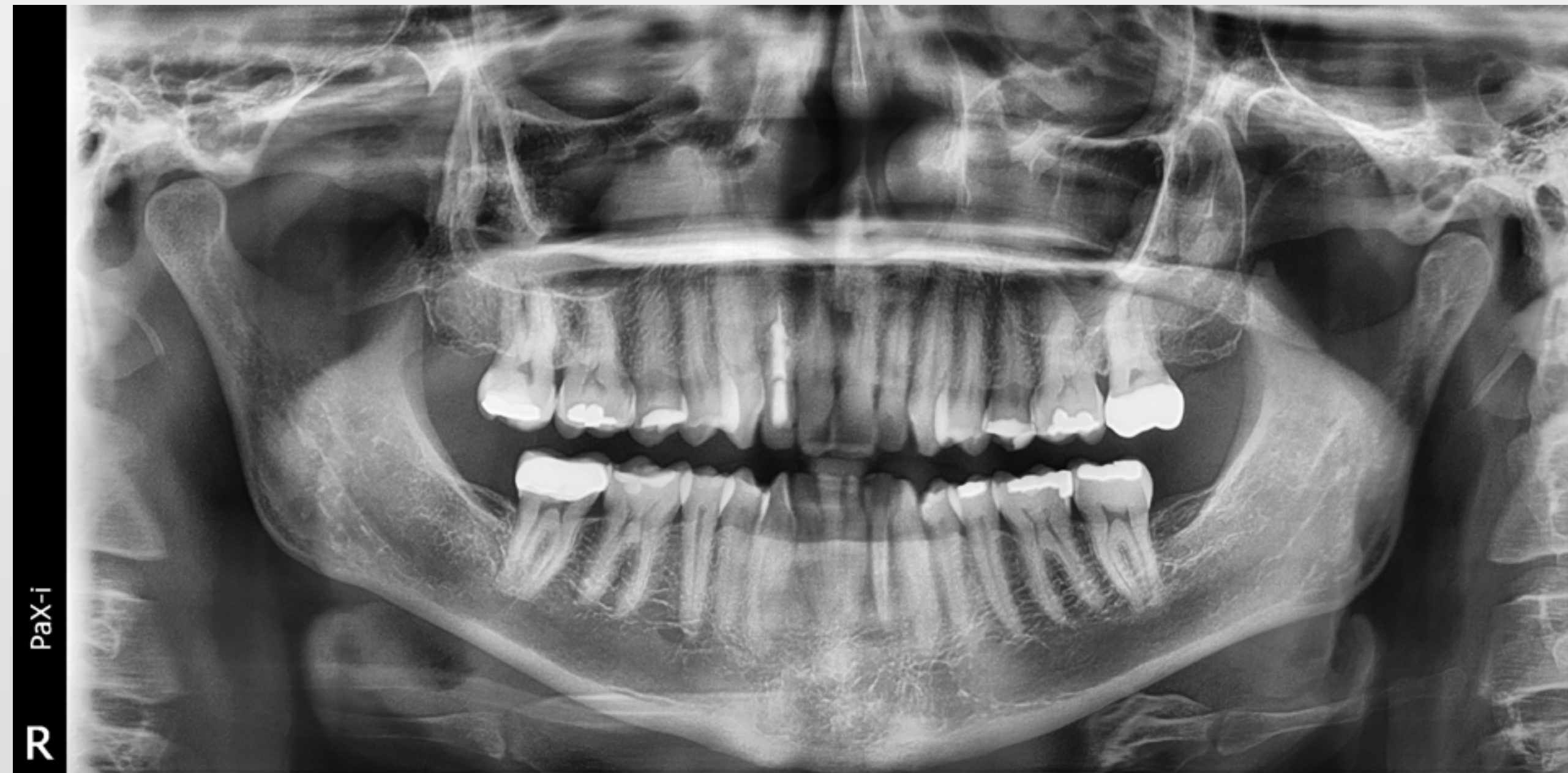

Tx Design Video

- Treatment Plan
- Attachment Strategy
- Key Movements
- Summary of Final Results

Best Fit Overlay

Learn more at **3M.com/ClarityCasesAU**
and **3M.com/ClarityCasesNZ**