

Case Study: 3M™ Clarity™ Aligners

Correction of an open bite.

Age: 38

Original malocclusion: Class I with a tendency of Class III

Total number of aligners: 33 (dual arch)

Wear interval: Two weeks

Treatment time: 12 months

IPR: Total IPR Lower Arch = 1 mm

By Stage
Entire Case

Total IPR Upper Arch = 0mm
Total IPR Lower Arch = 1mm

	R8	R7	R6	R5	R4	R3	R2	R1	L1	L2	L3	L4	L5	L6	L7	L8
Upper Arch																
Lower Arch							.1	.2	.4	.2	.1					

Case courtesy of:
Dr. Adam Schulhof
Oradell, NJ – USA

Initial

Final

Profile at rest

Face at rest

Face smiling



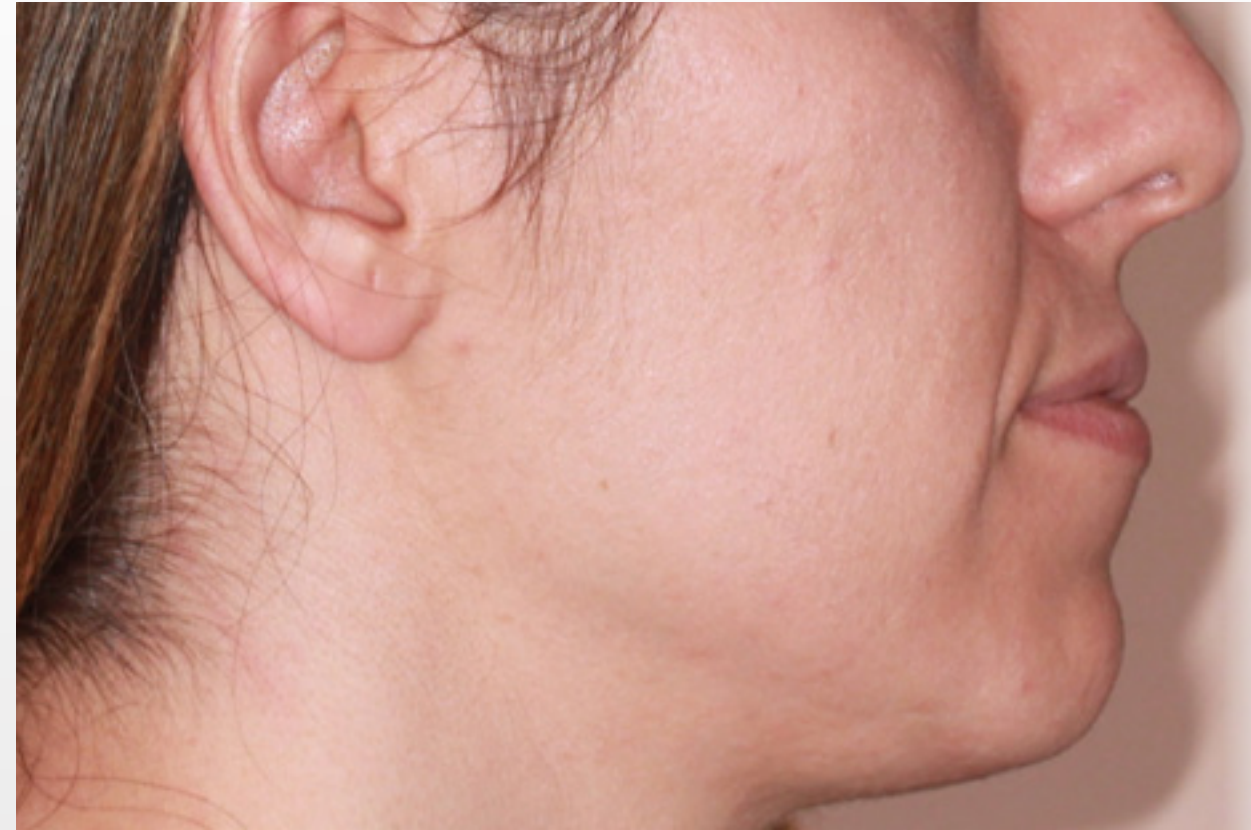

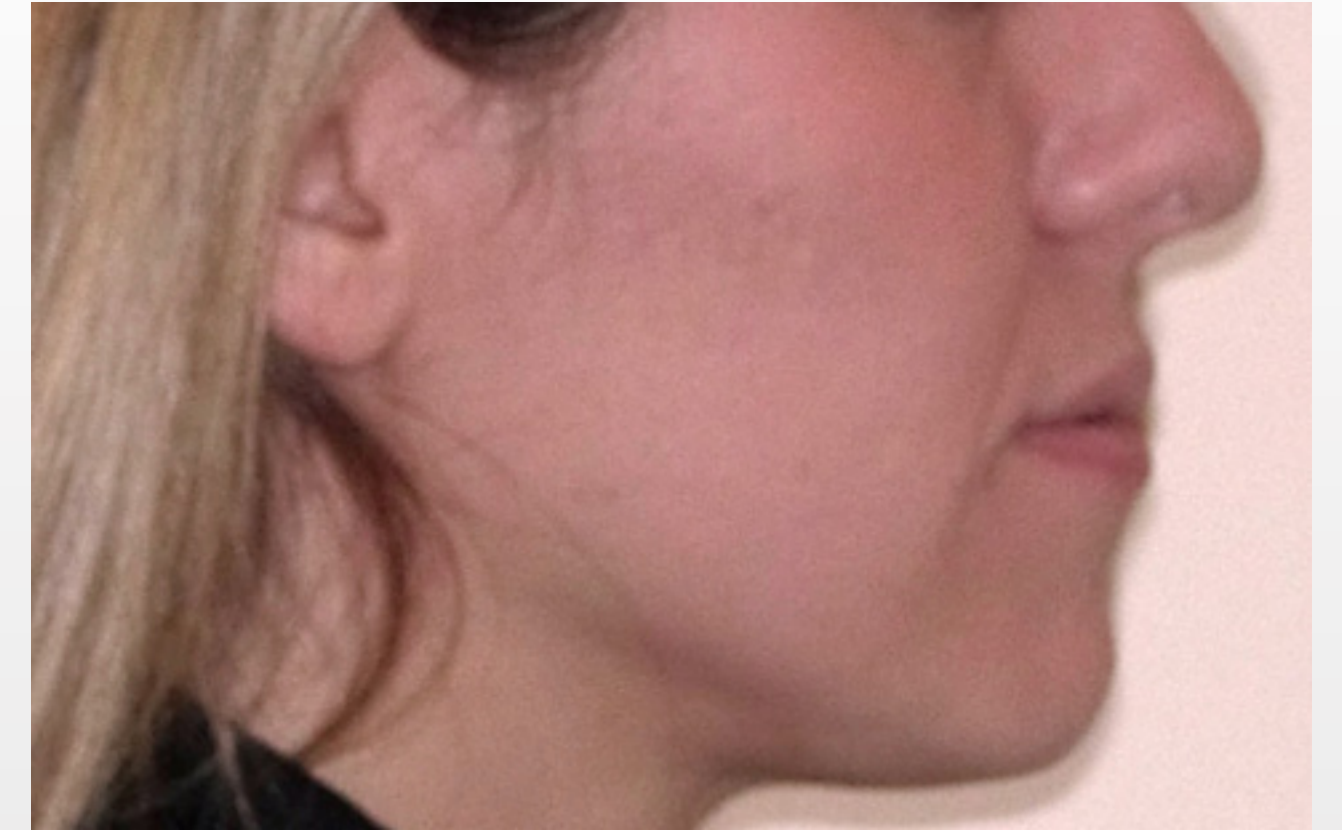

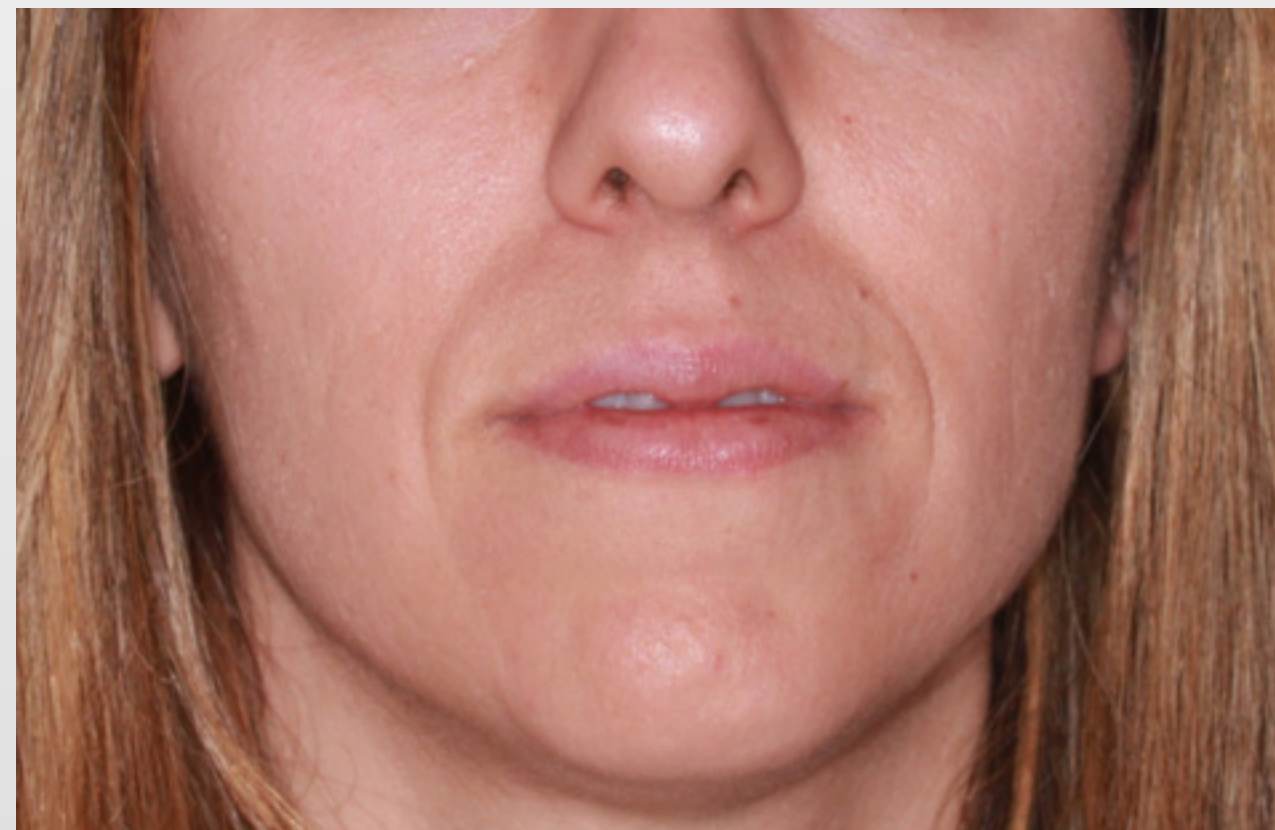

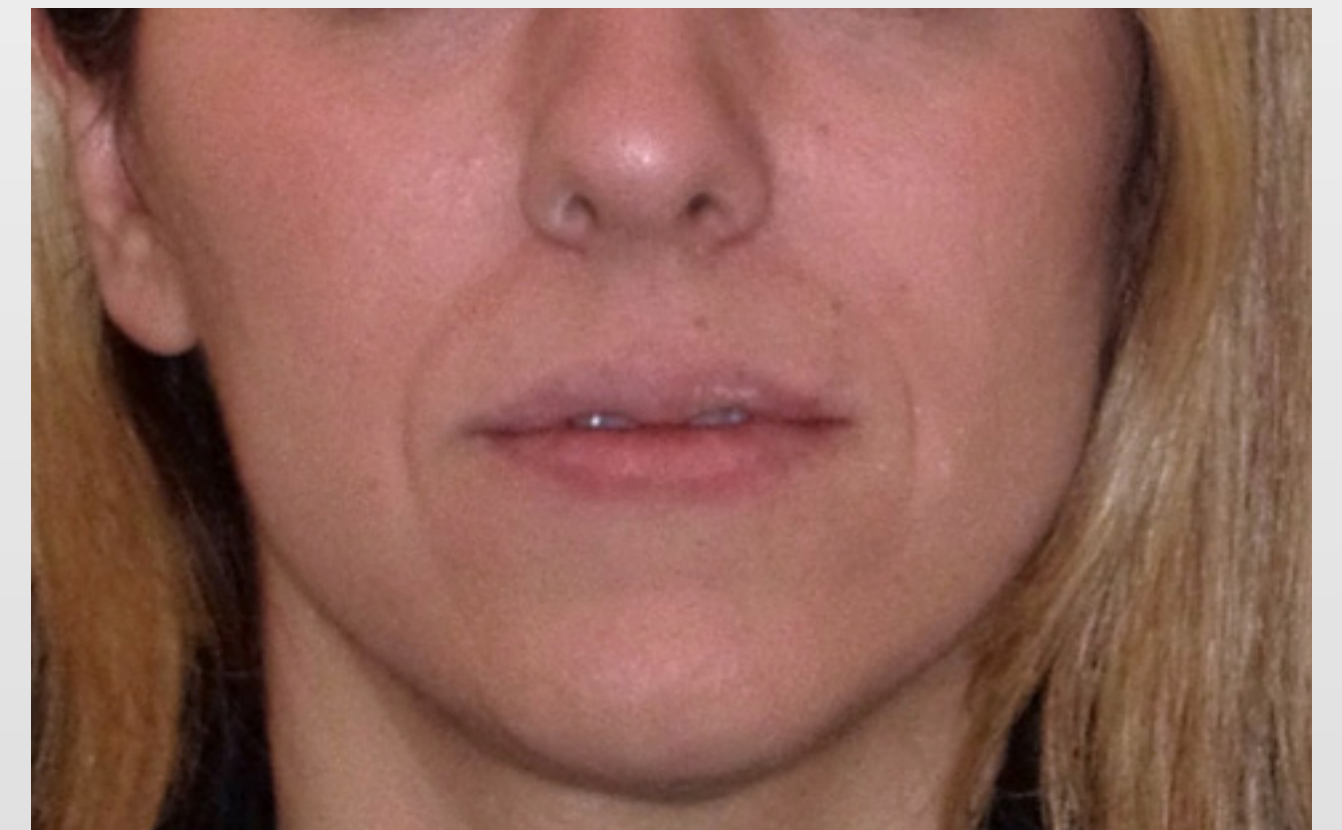

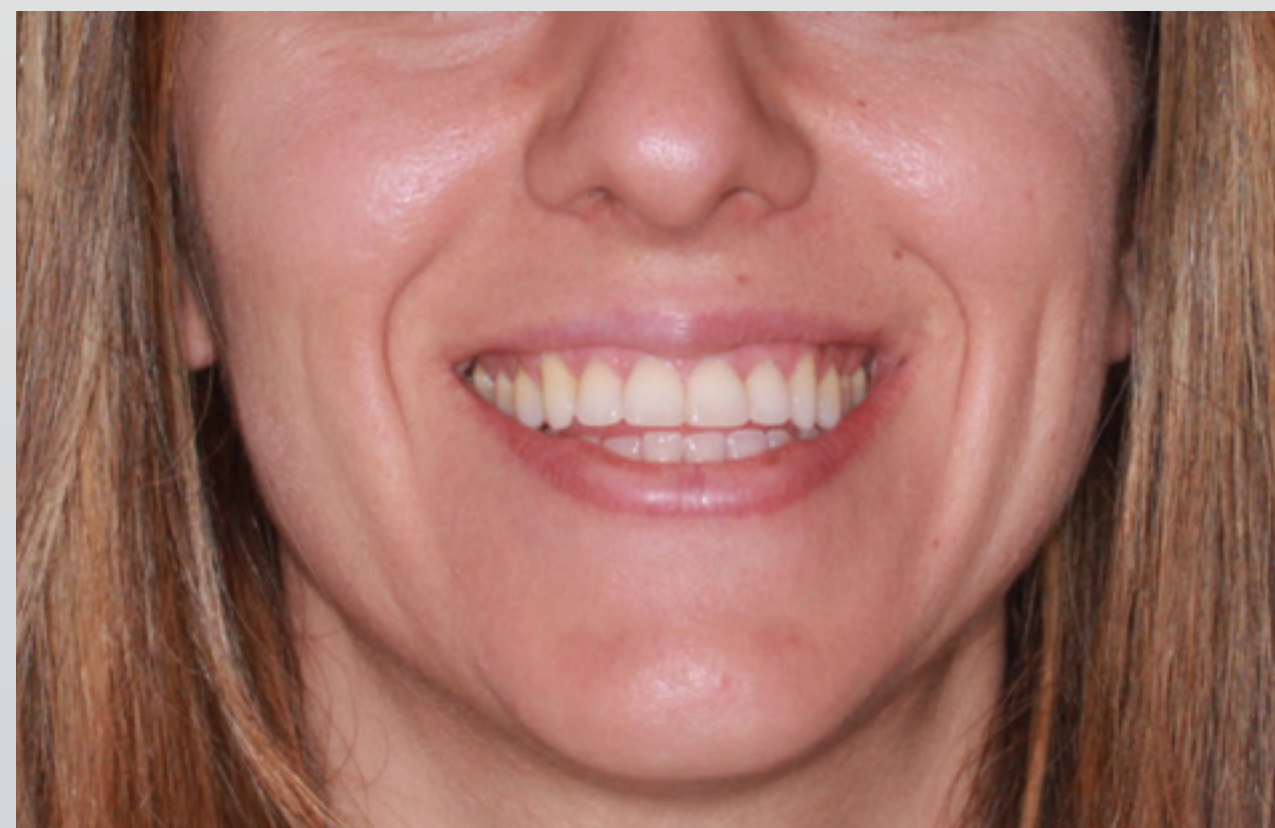

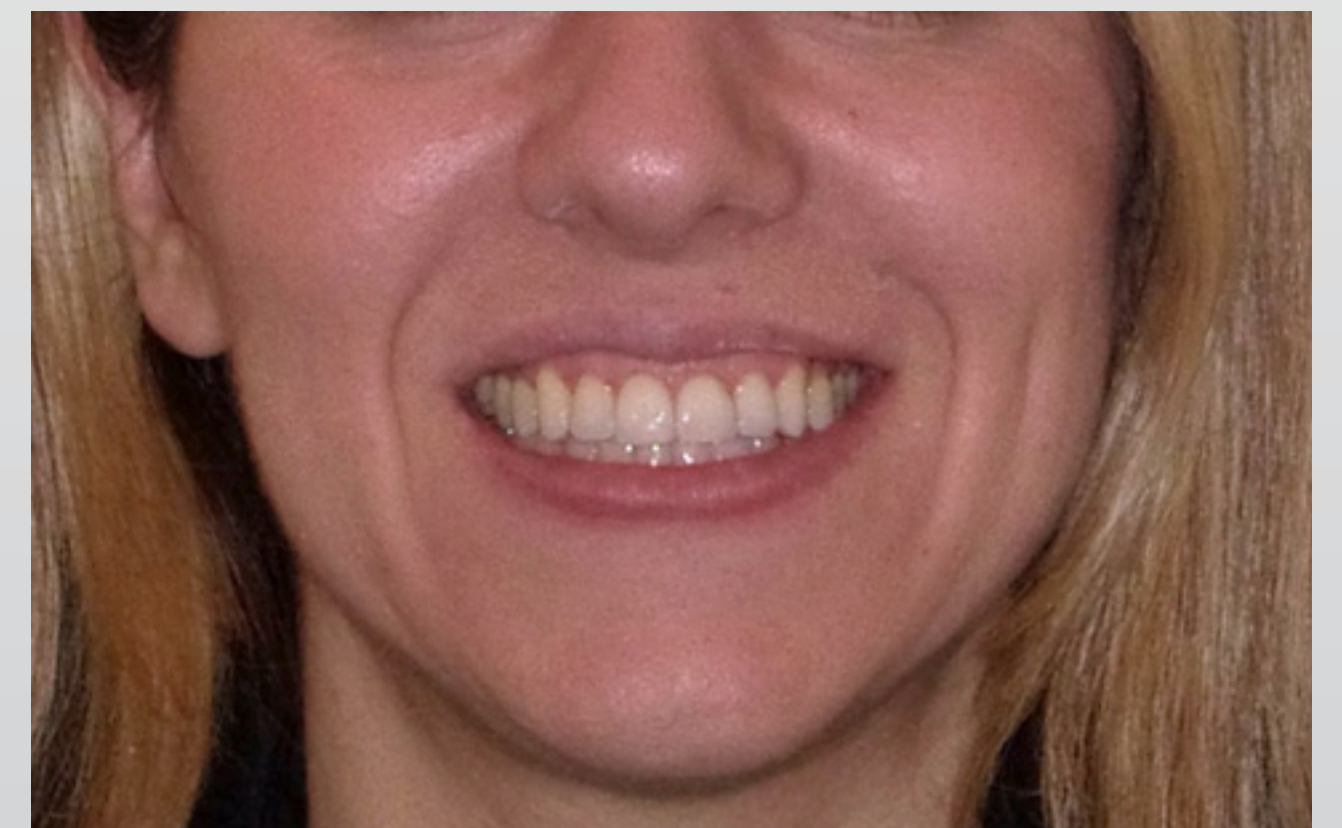

Initial

Final

**Occlusal –
maxillary**



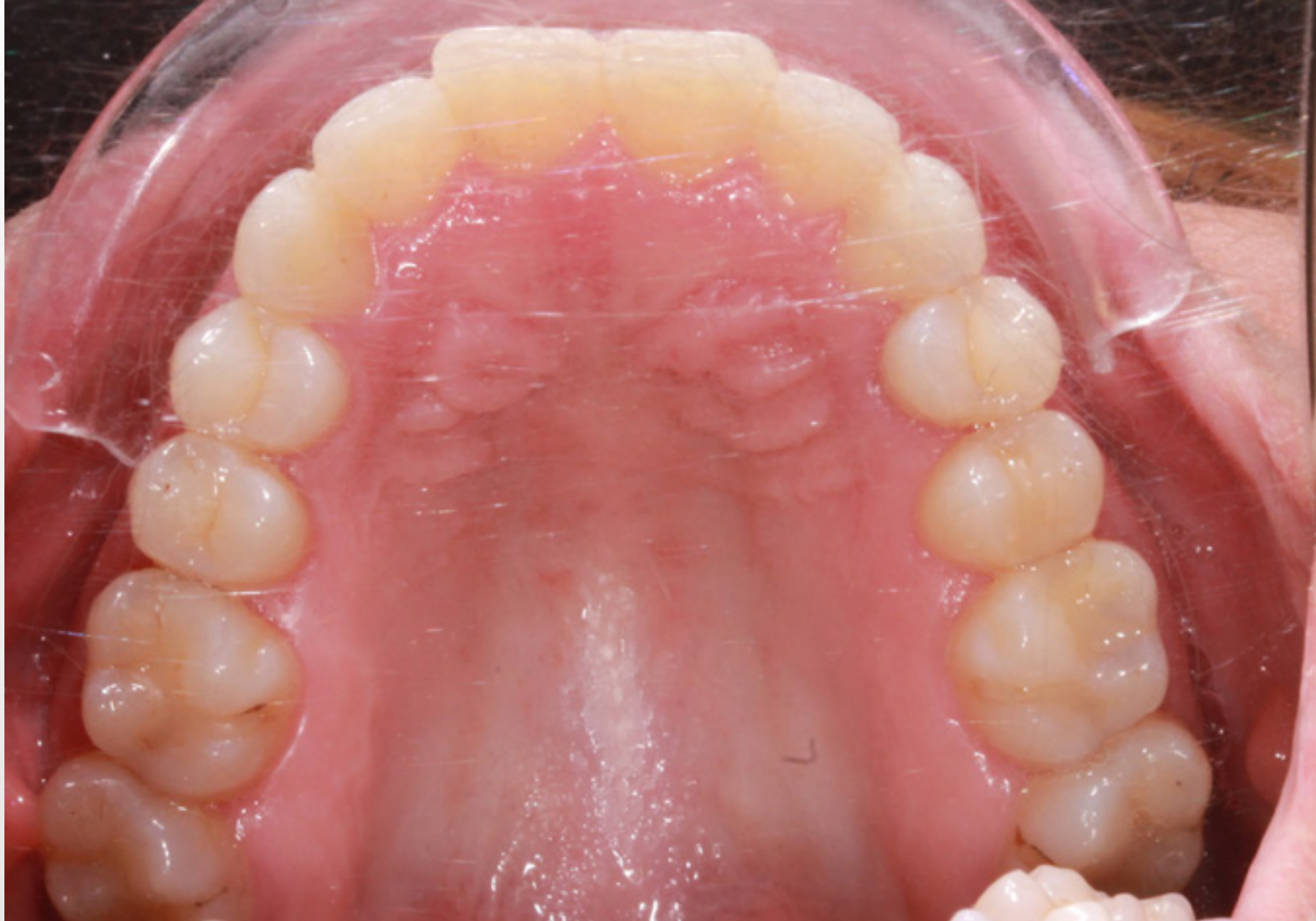

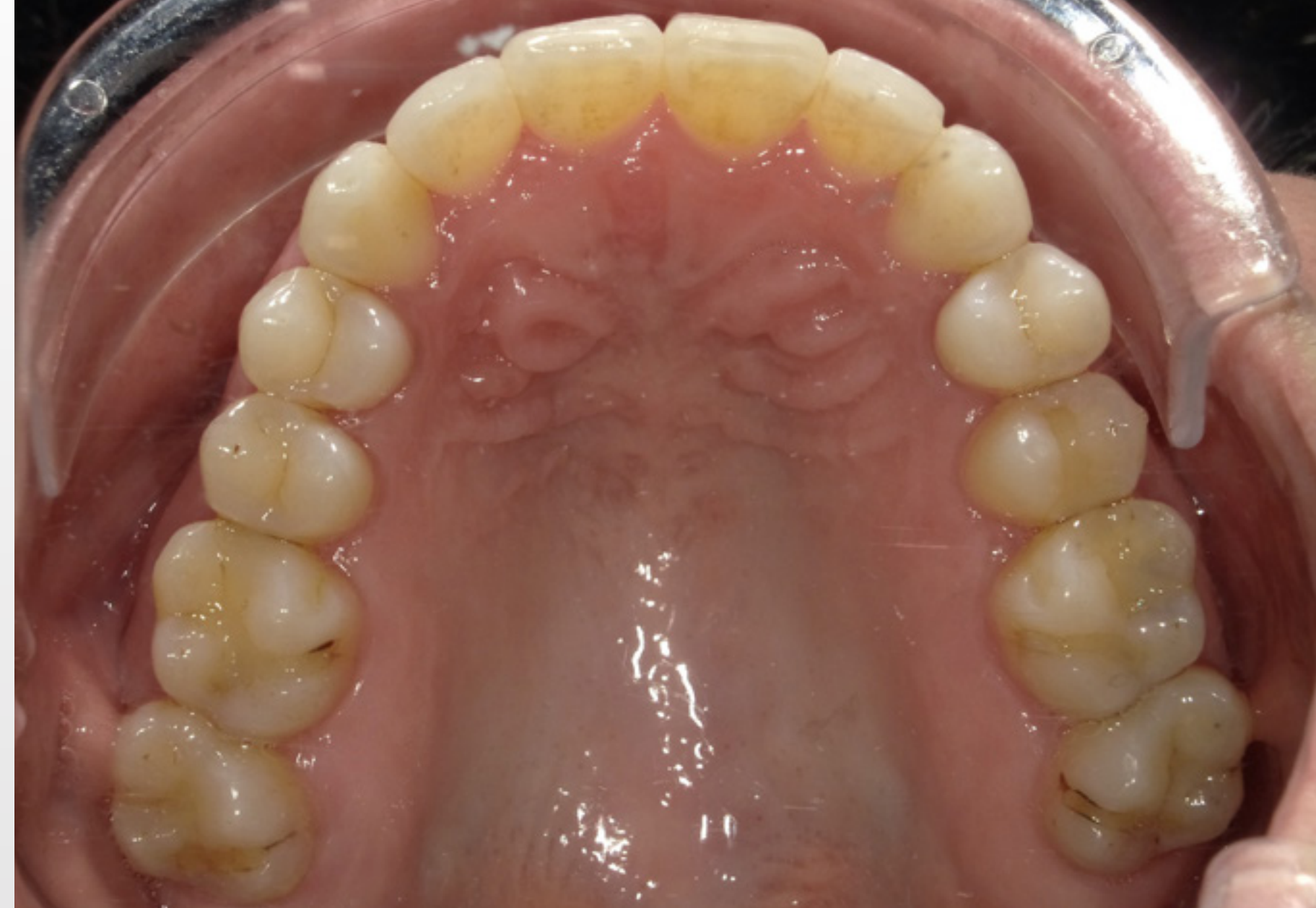

**Occlusal –
mandibular**



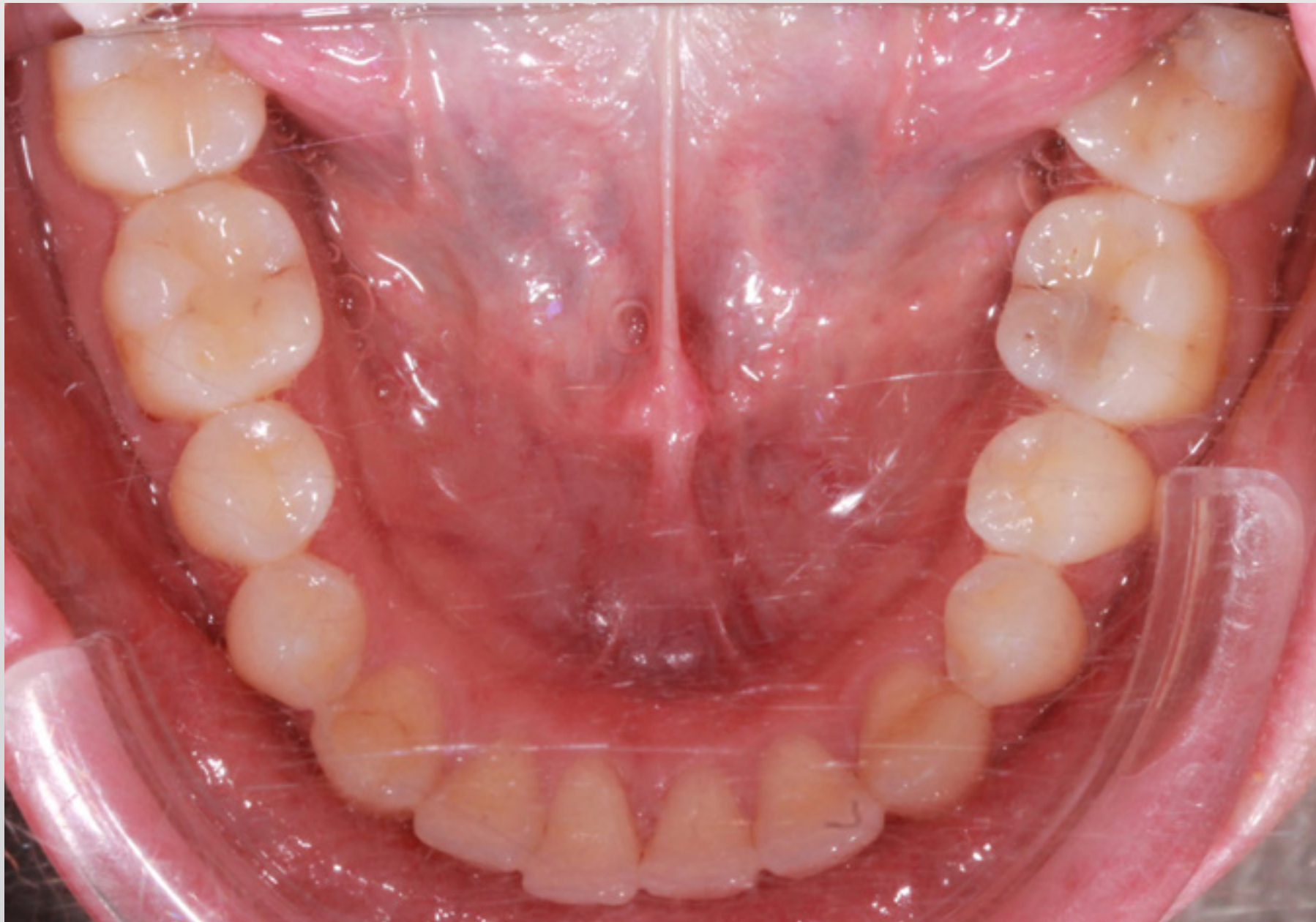

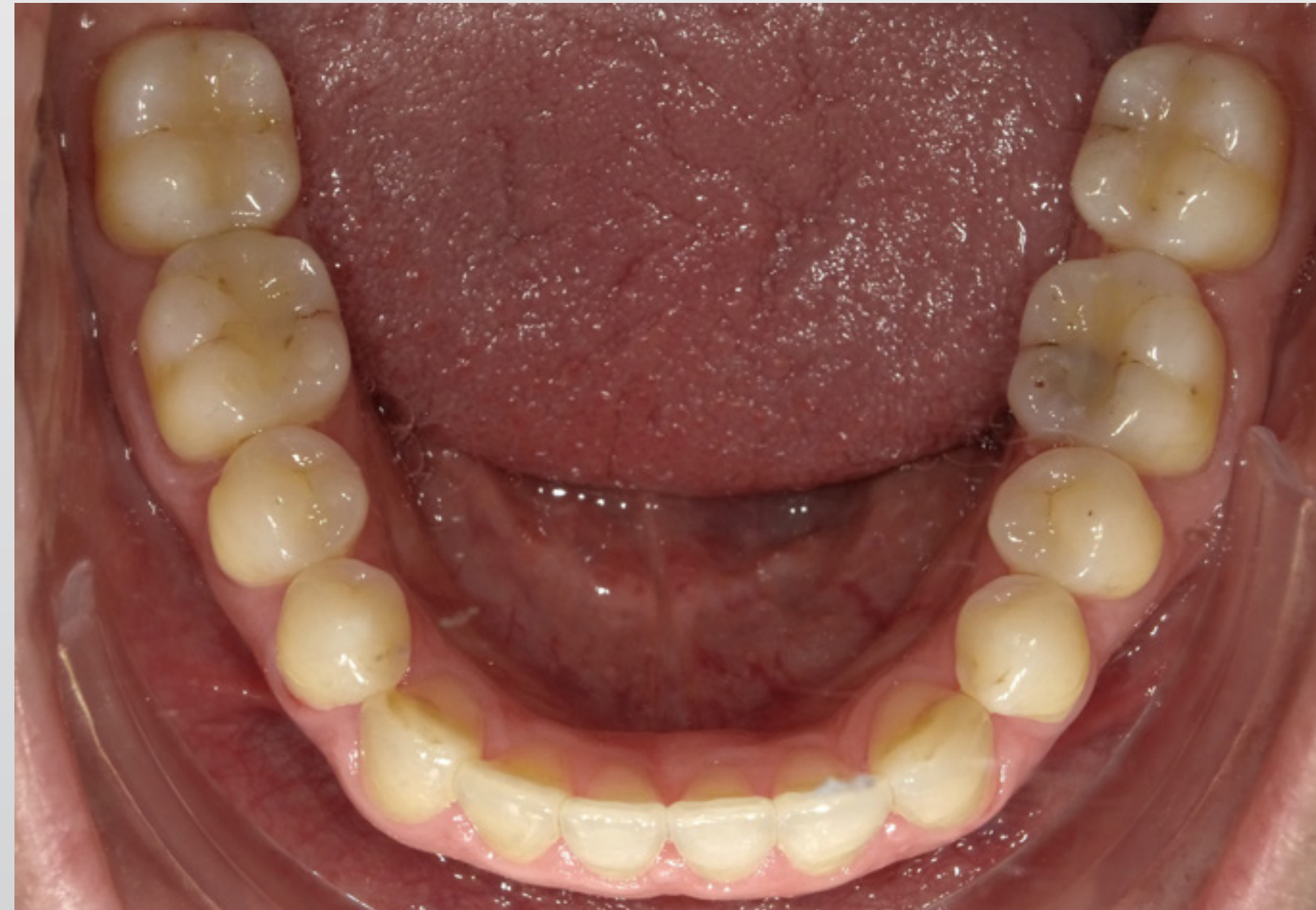

Initial

Final

**Retracted
buccal – right**



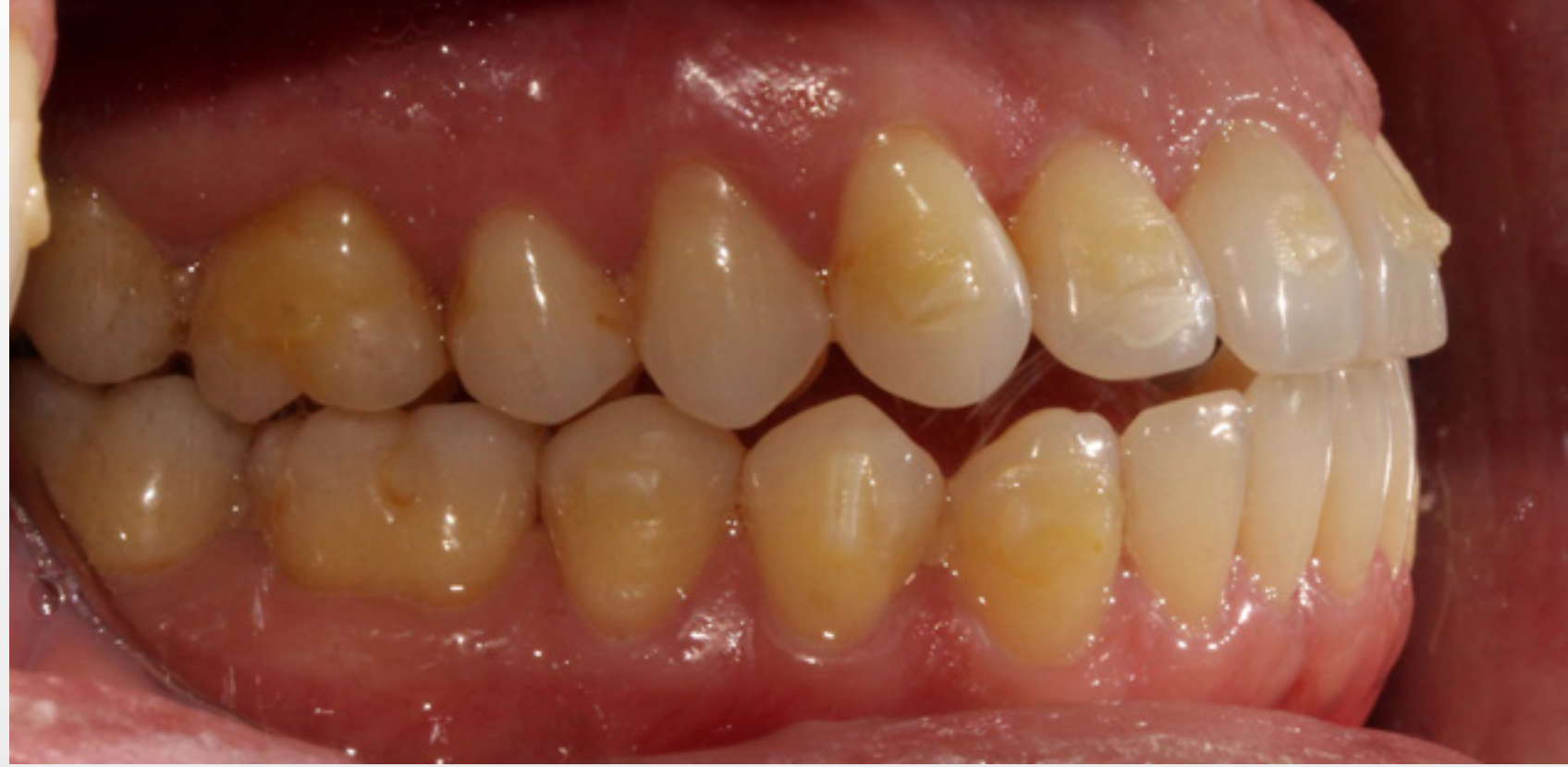

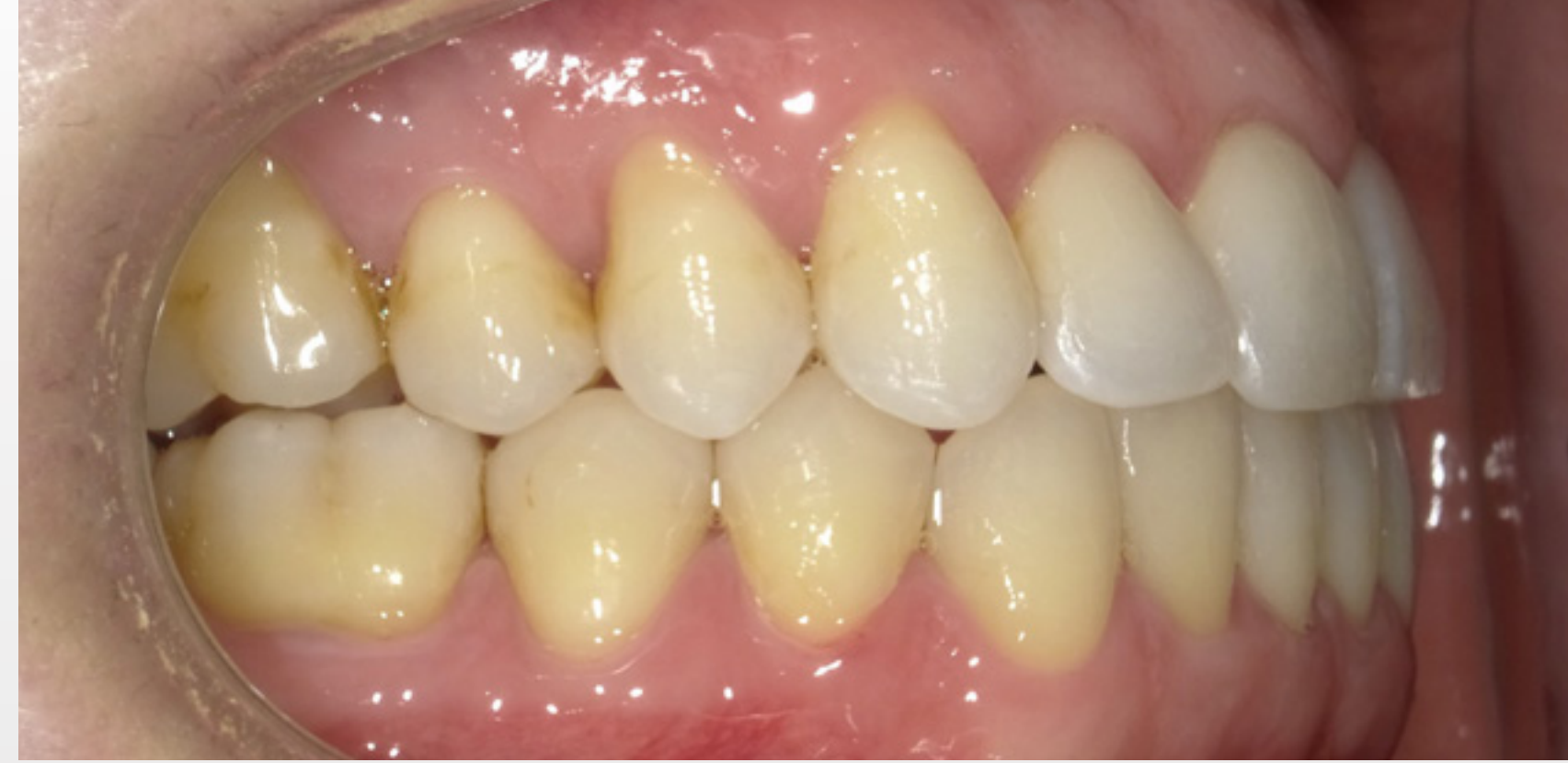

**Retracted
anterior biting**



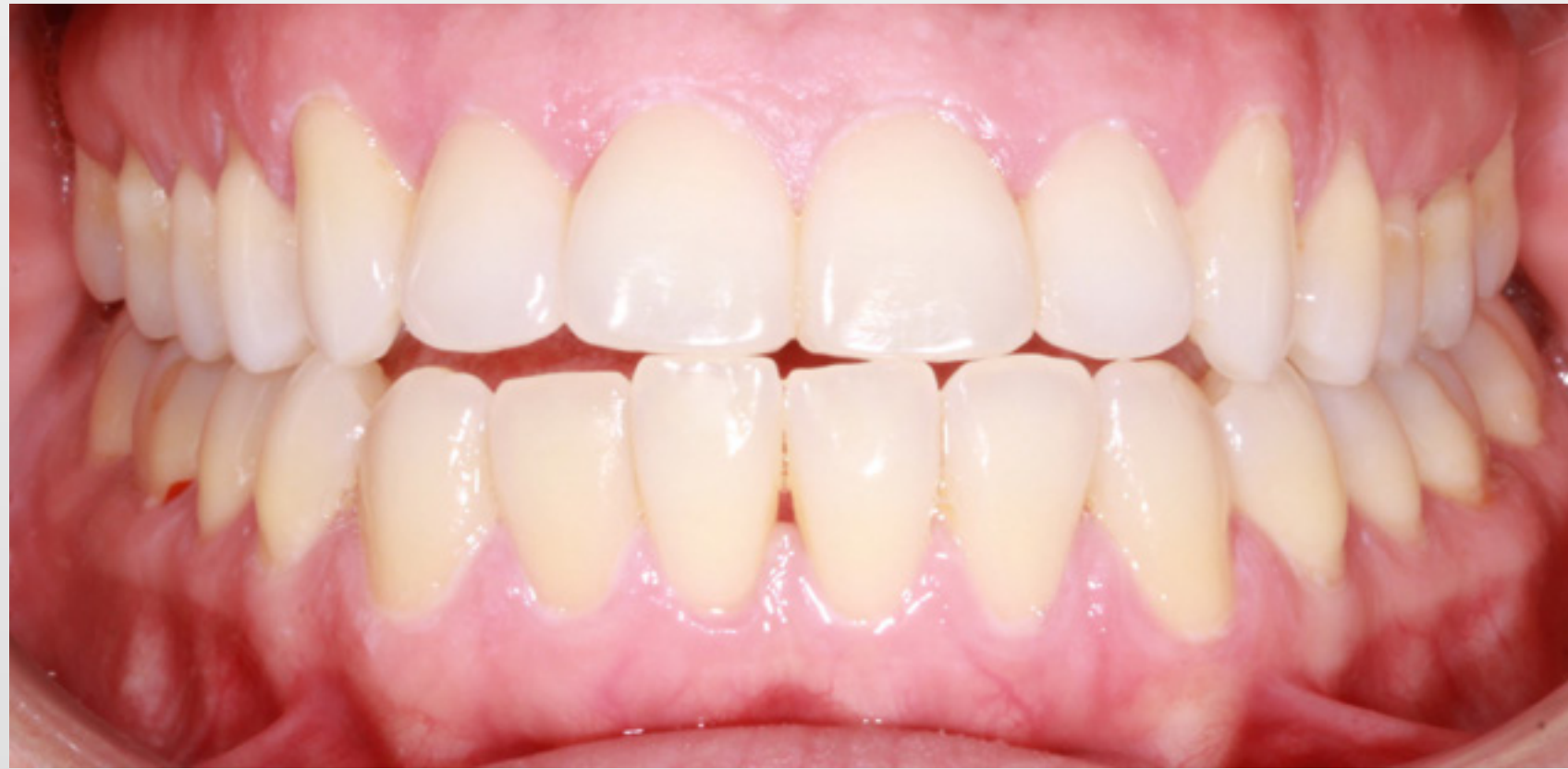

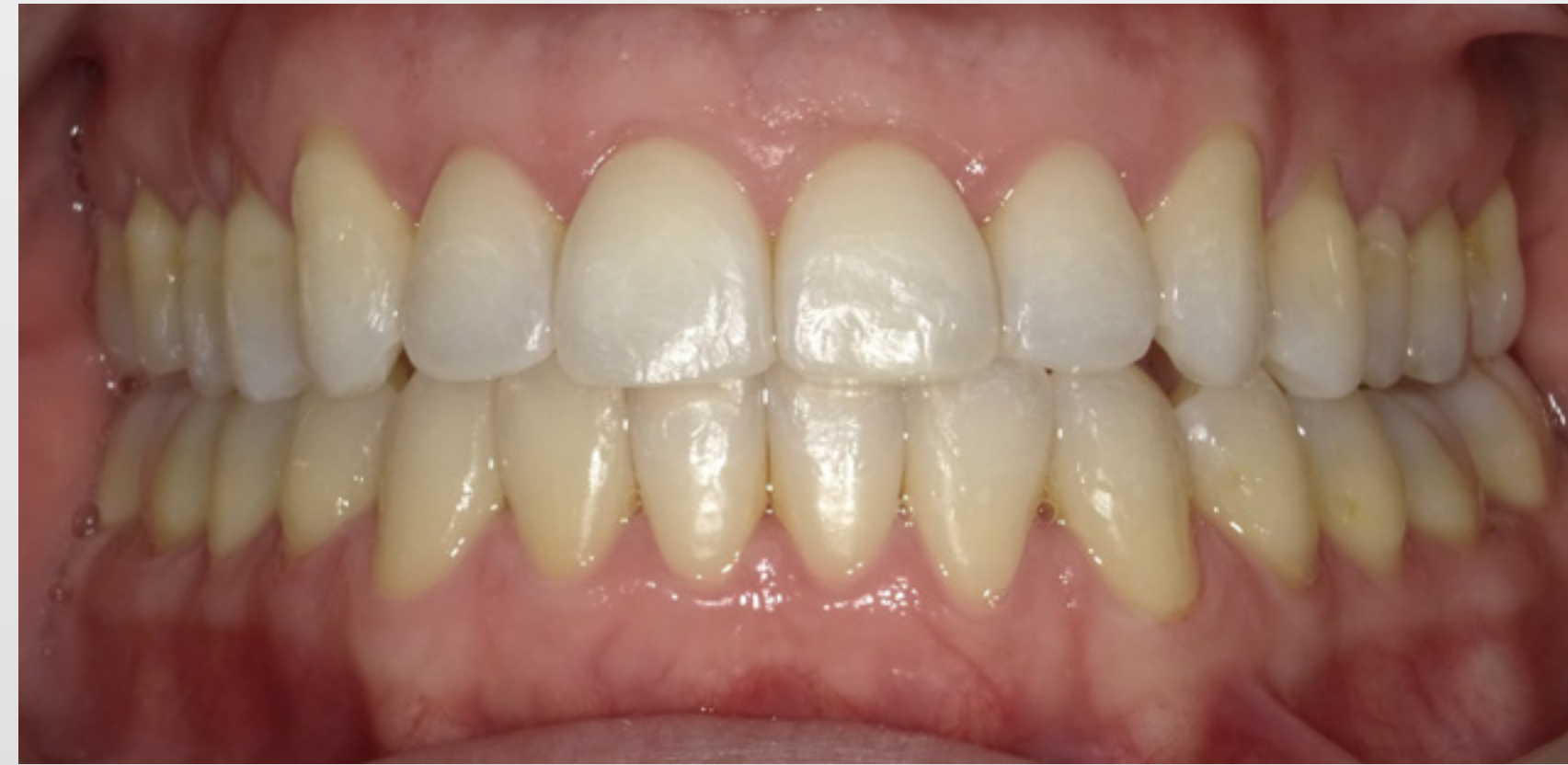

**Retracted
buccal – left**



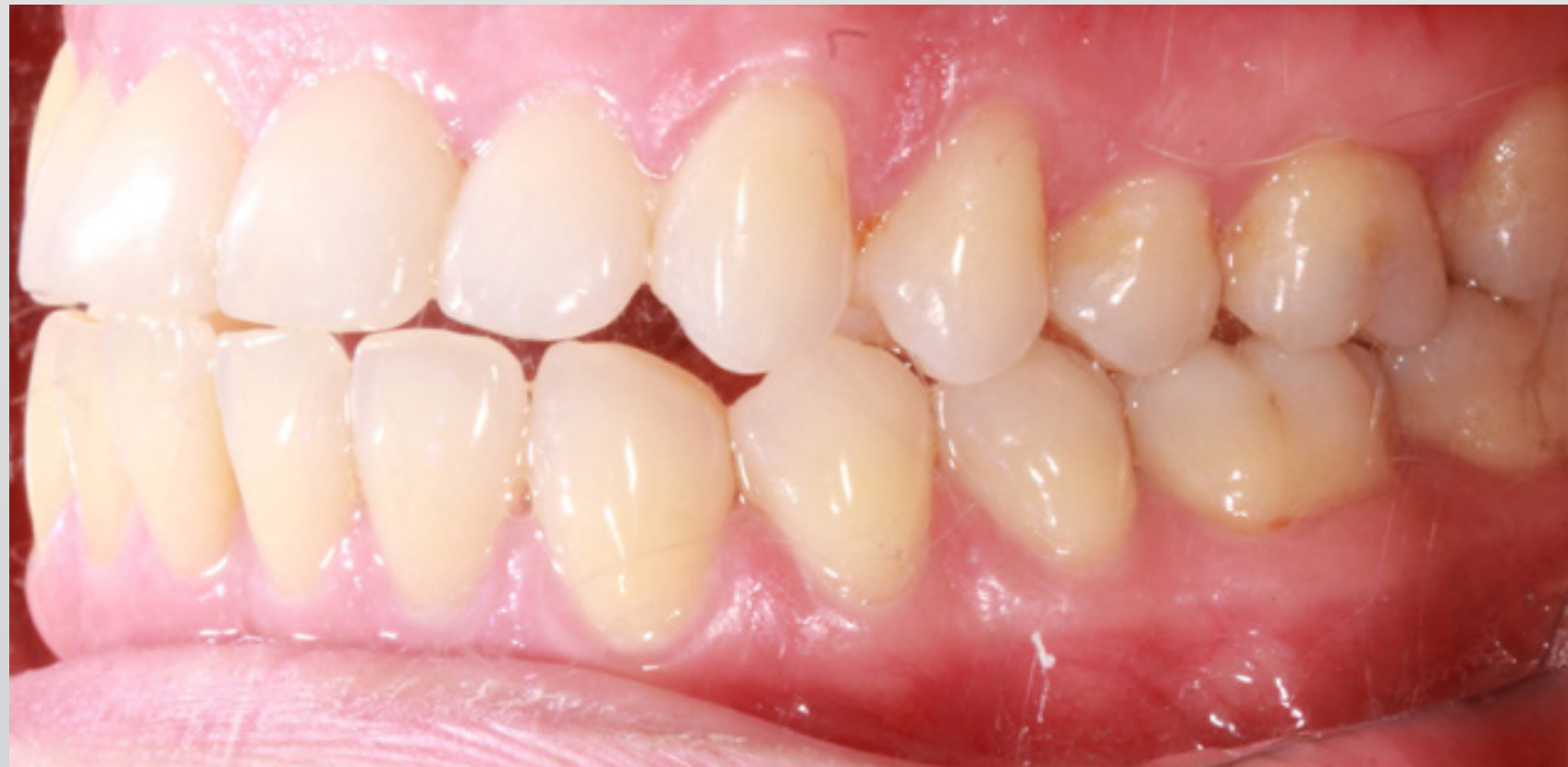

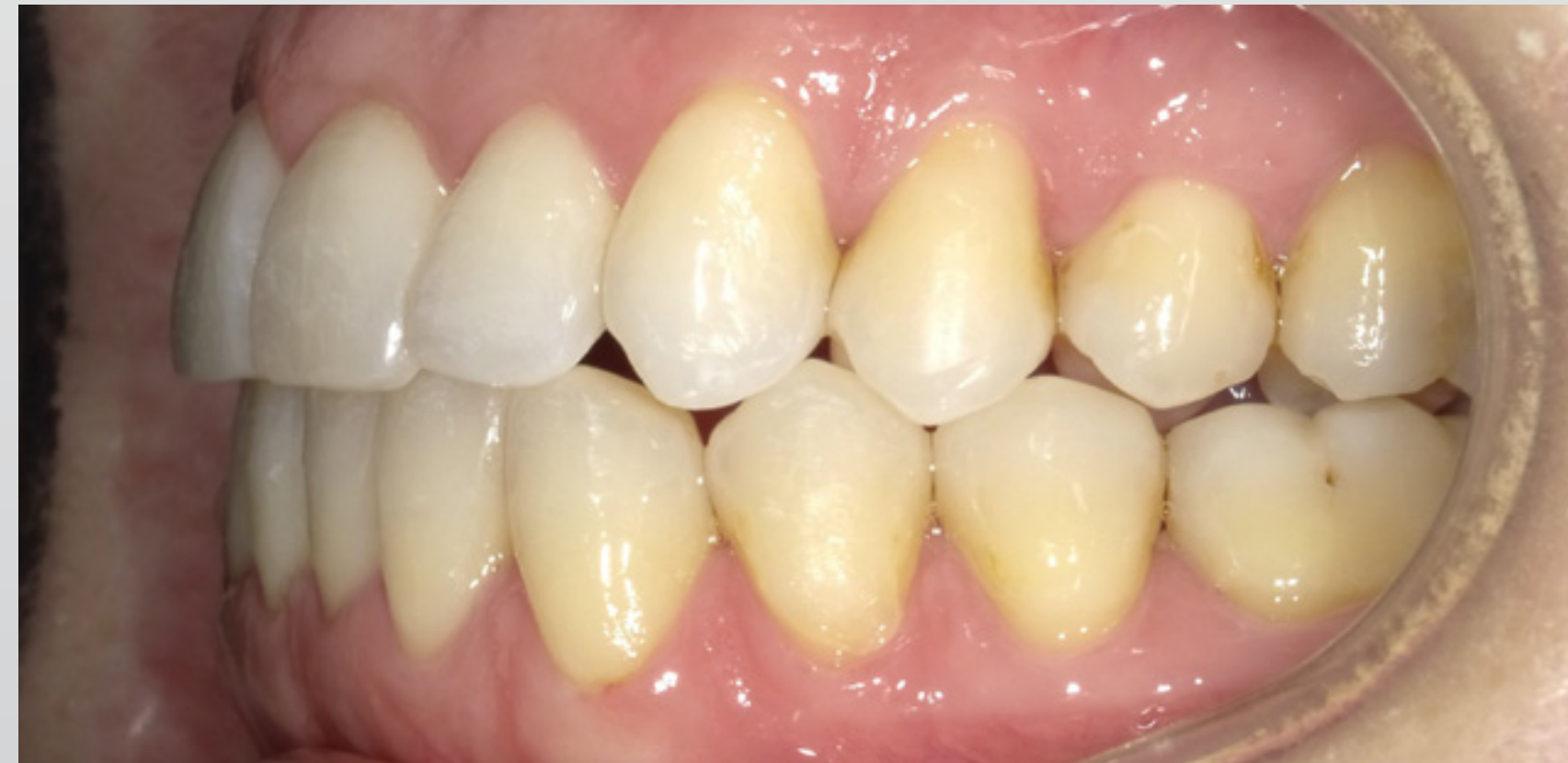

Tx design

Anterior open

Initial



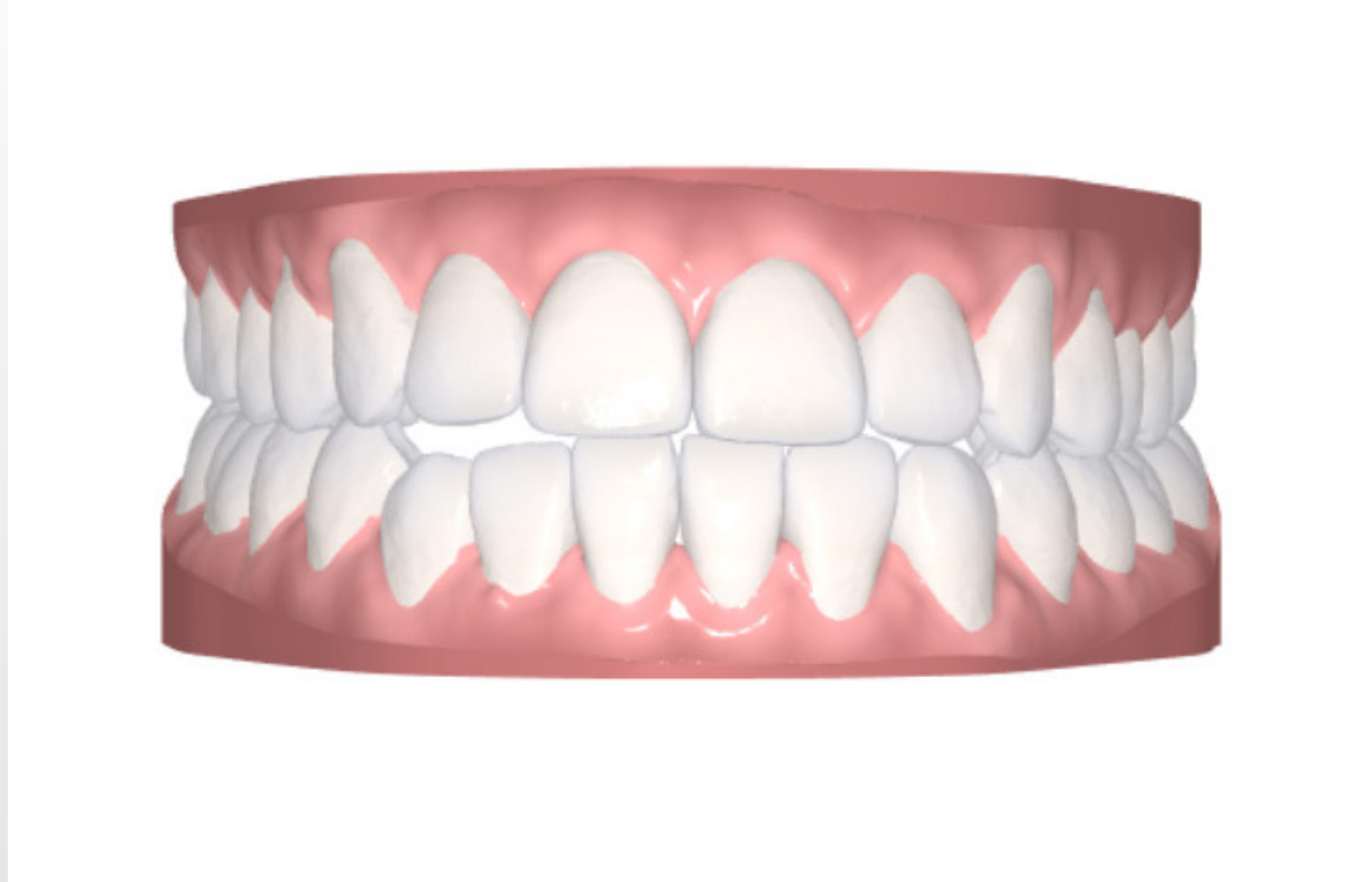

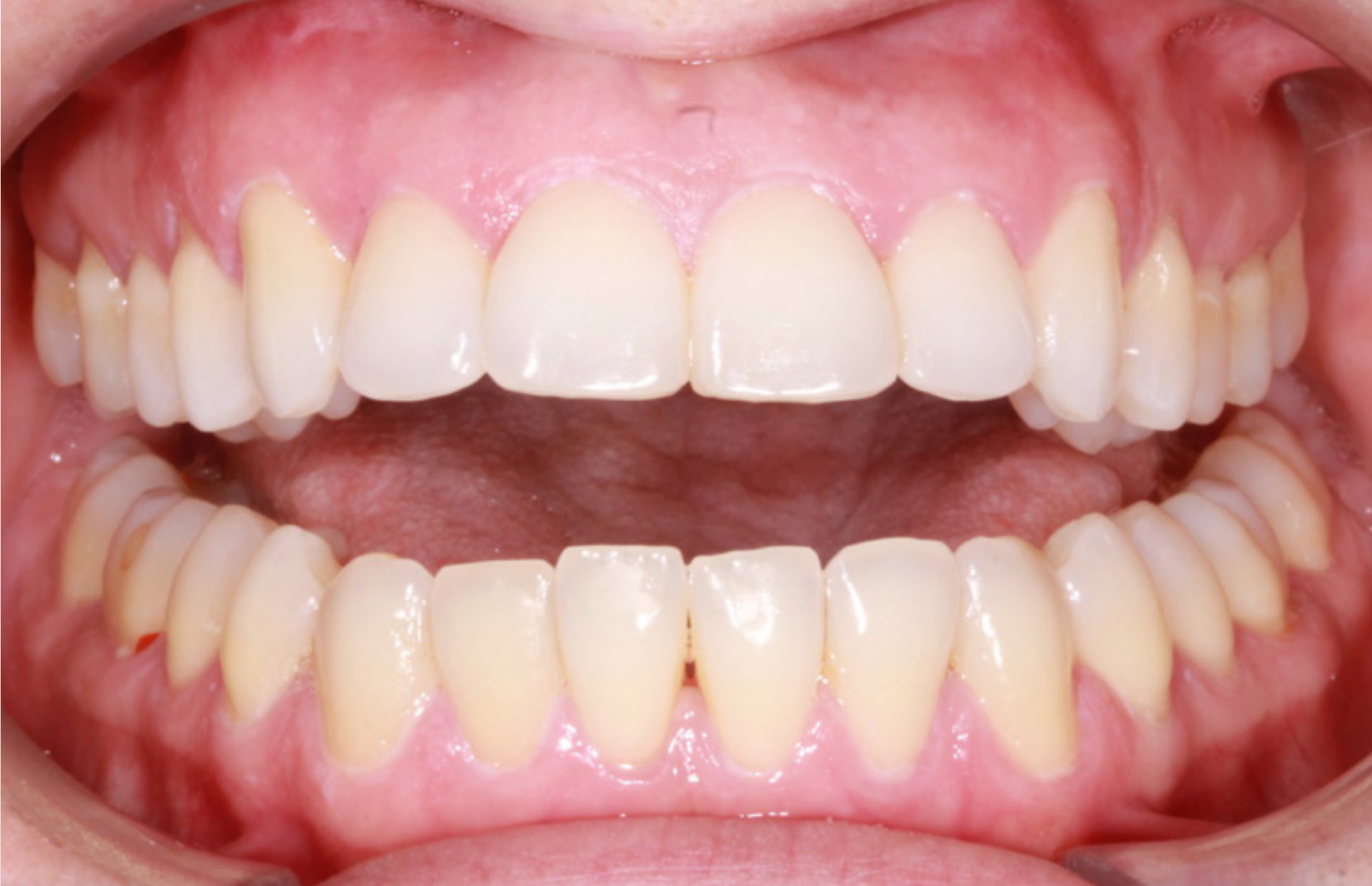

Final



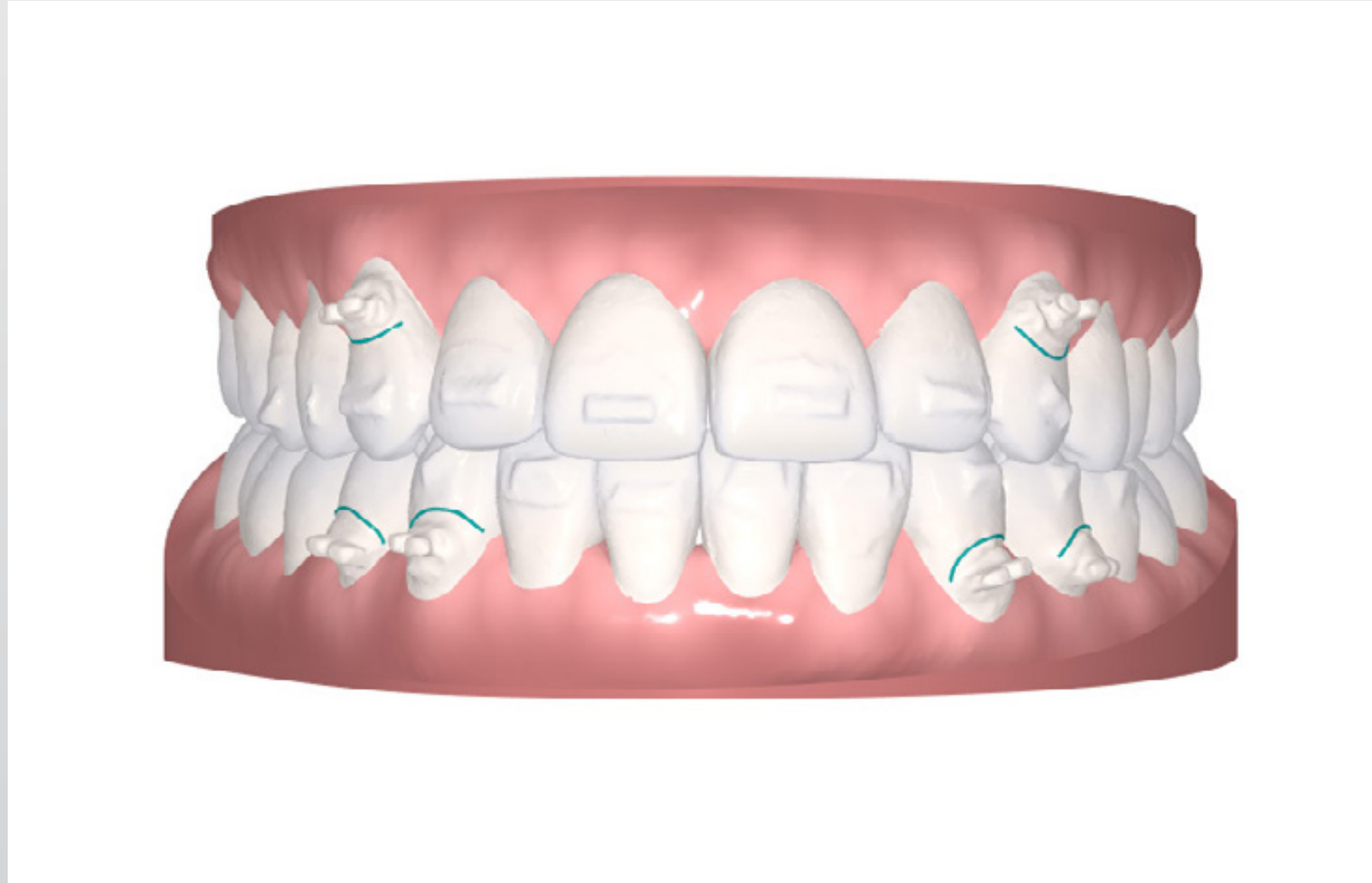

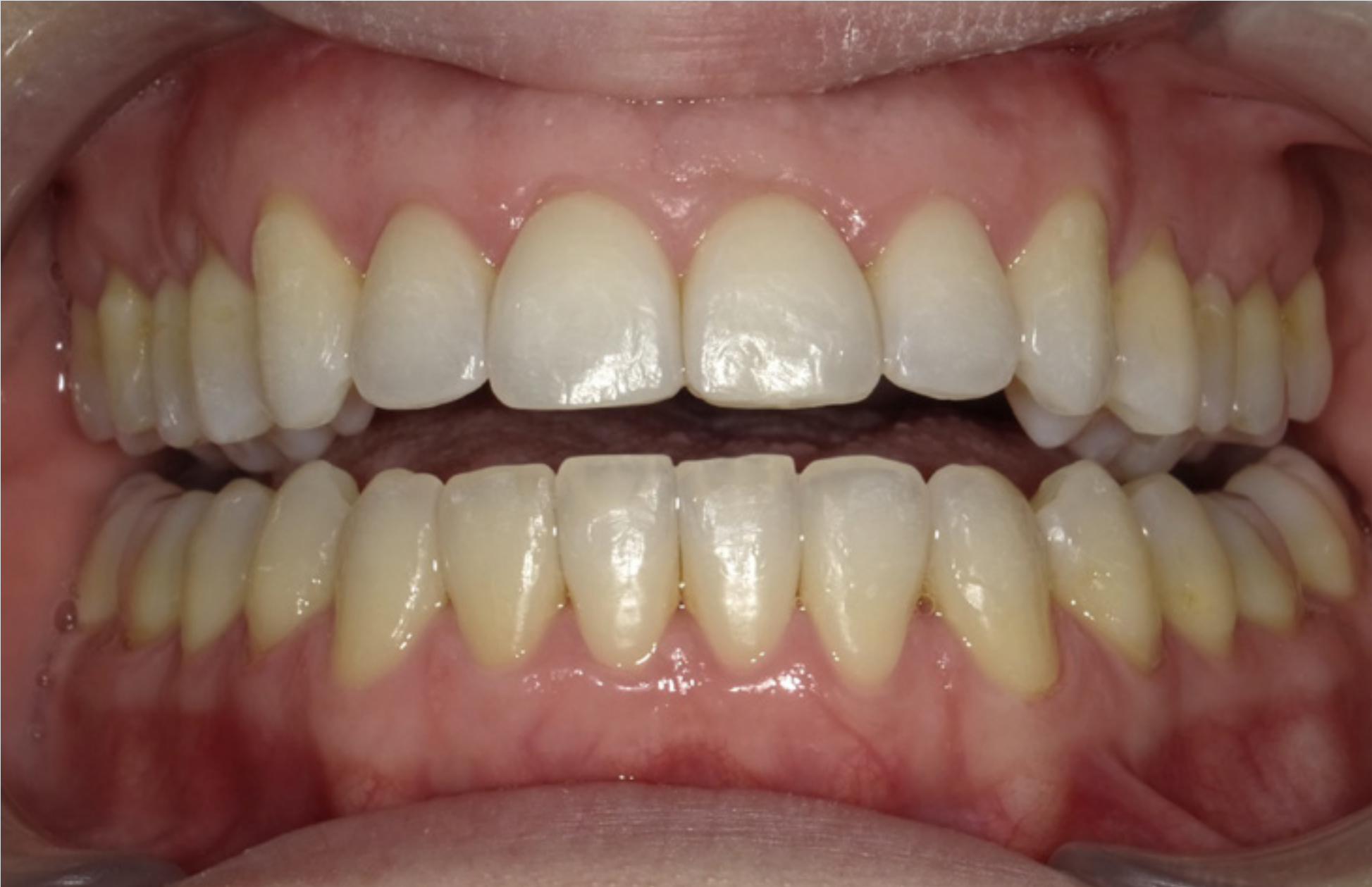

Learn more at **3M.com/ClarityCasesAU**
and **3M.com/ClarityCasesNZ**