

Case Study: 3M™ Clarity™ Aligners

Correction of anterior crossbite.

Age: 27

Original malocclusion: Class I molar relationship with right anterior crossbite

Total number of aligners: 34 (dual arch)

Wear interval: Weekly

Treatment time: 12 months

Case courtesy of:
Dr. Adam Schulhof
Oradell, NJ – USA

Initial

Final

Profile at rest



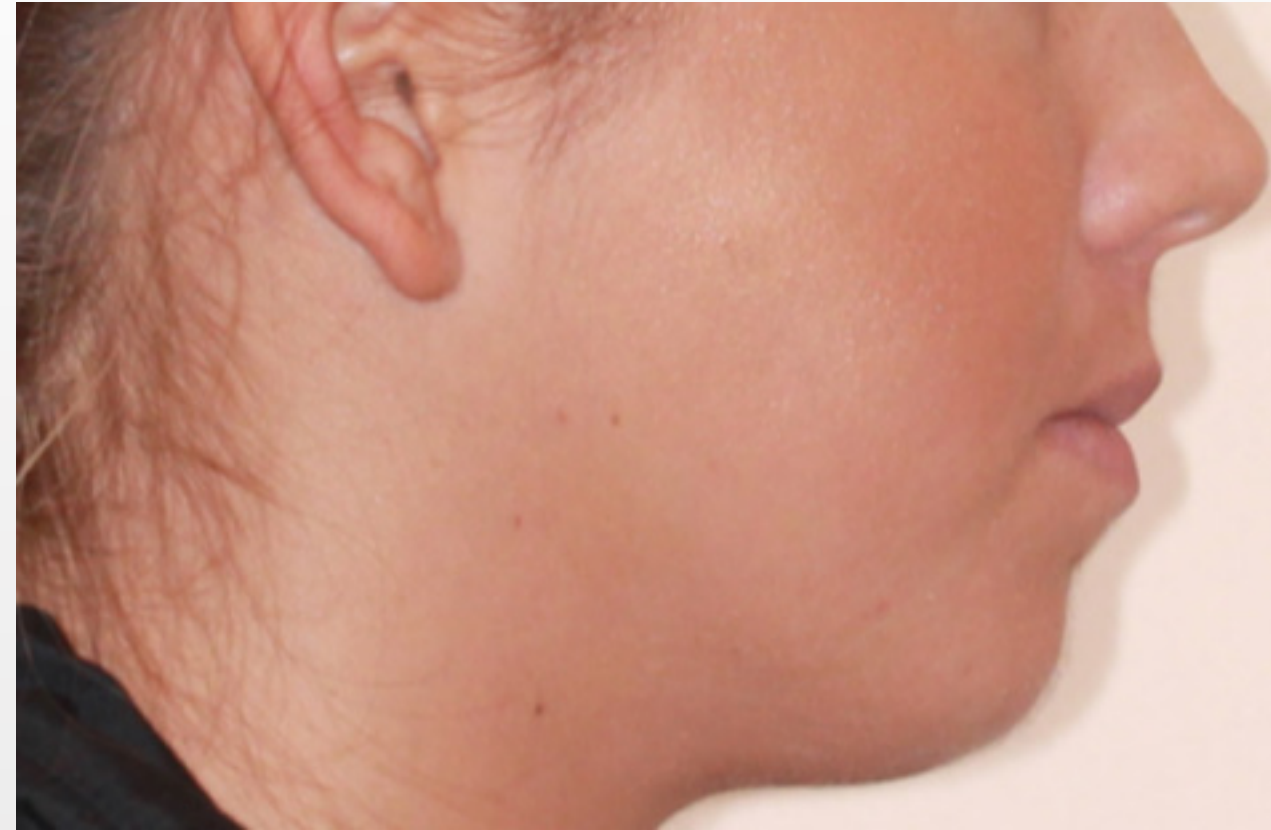

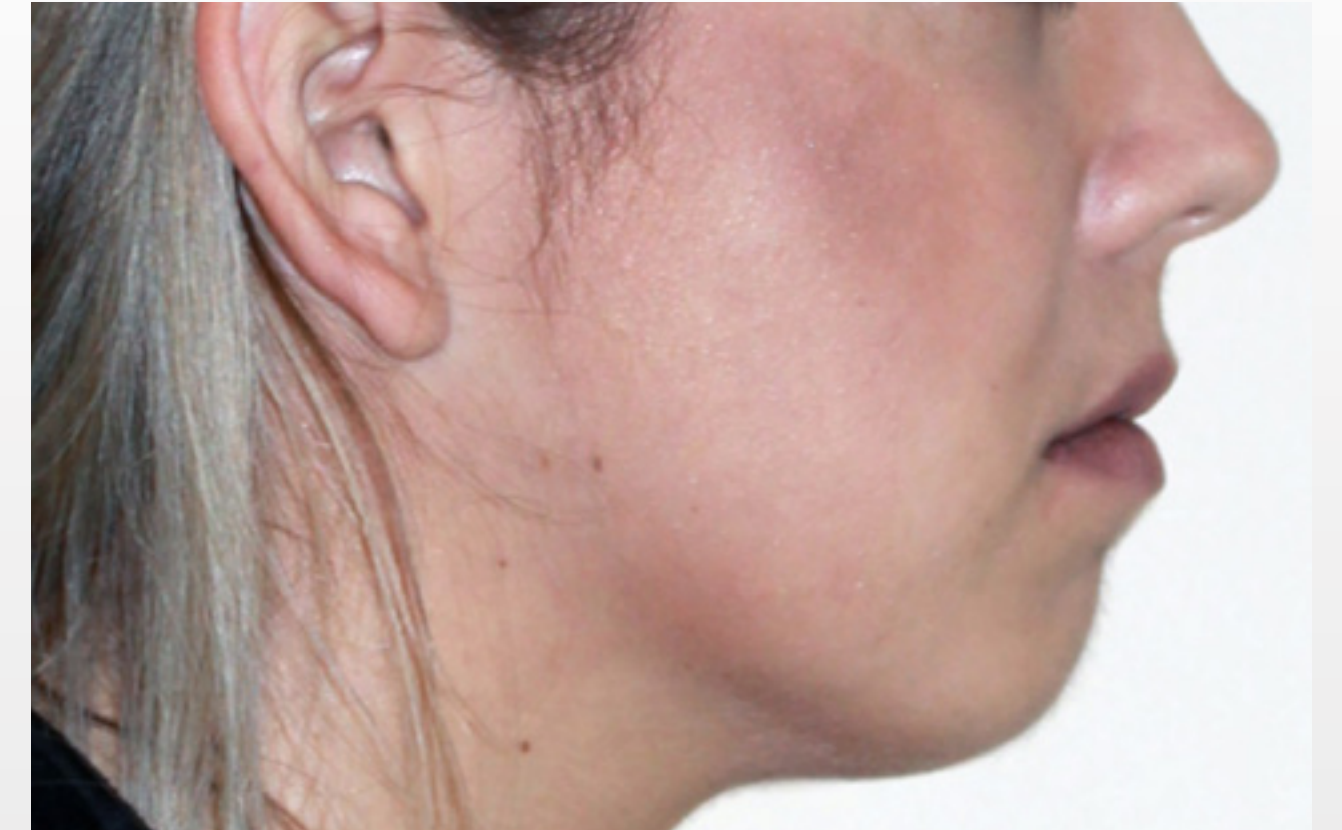

Face at rest



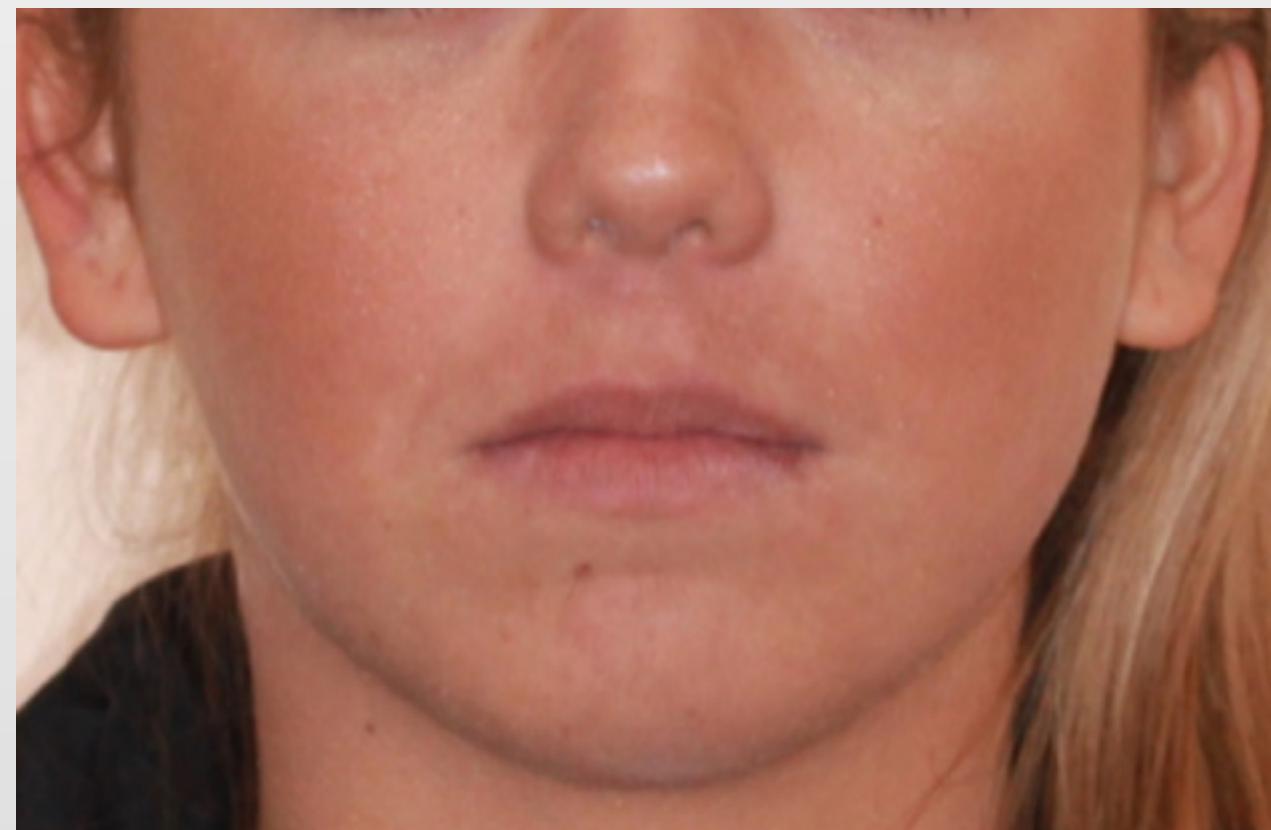

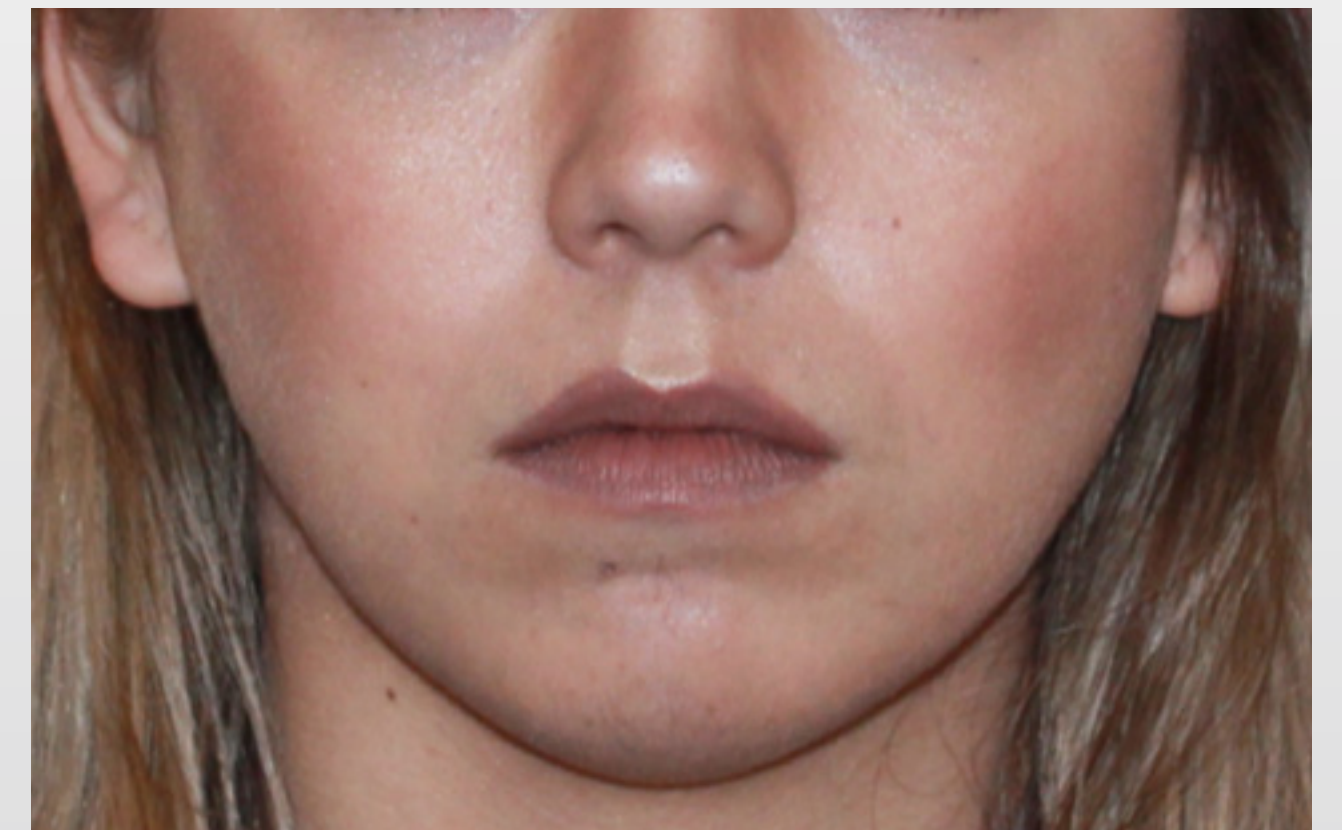

Face smiling



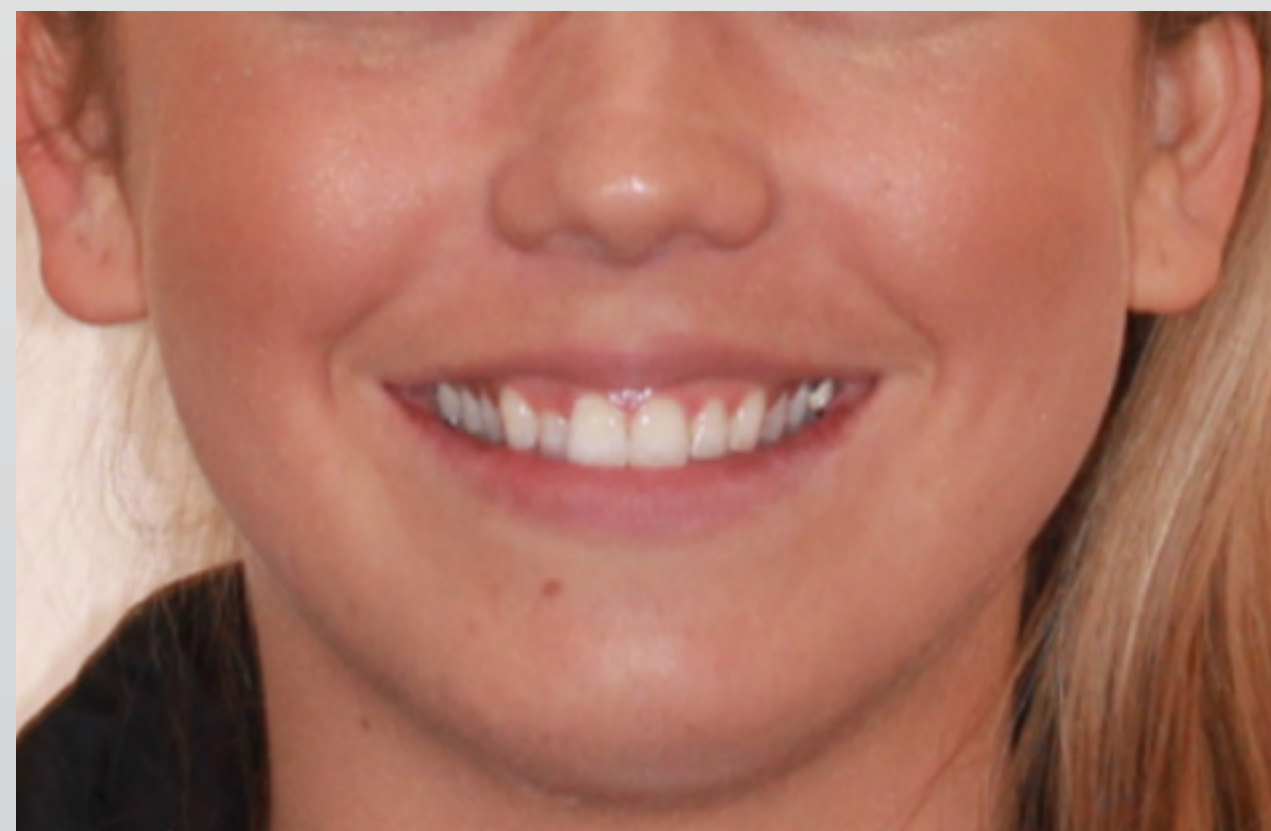

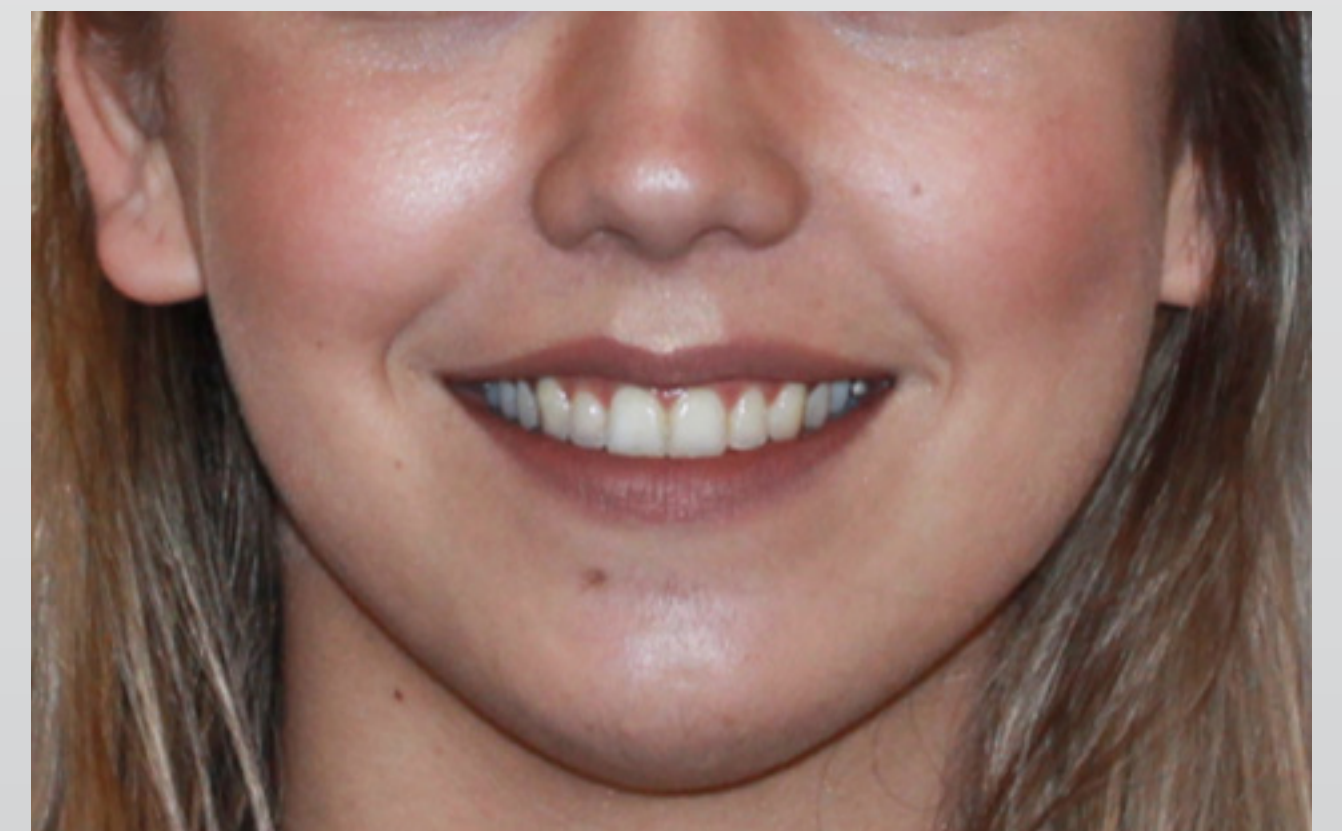

Initial

Final

**Occlusal –
maxillary**



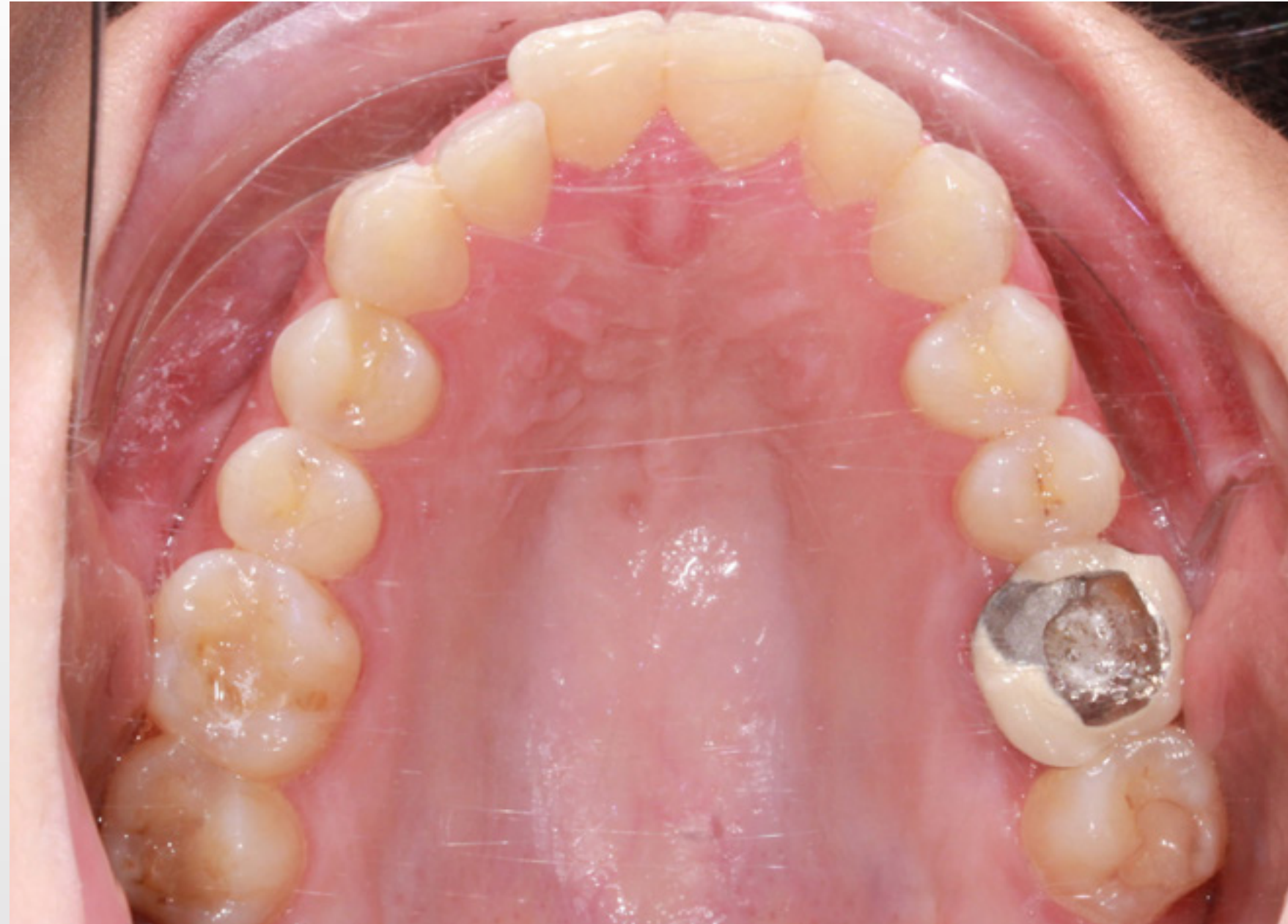

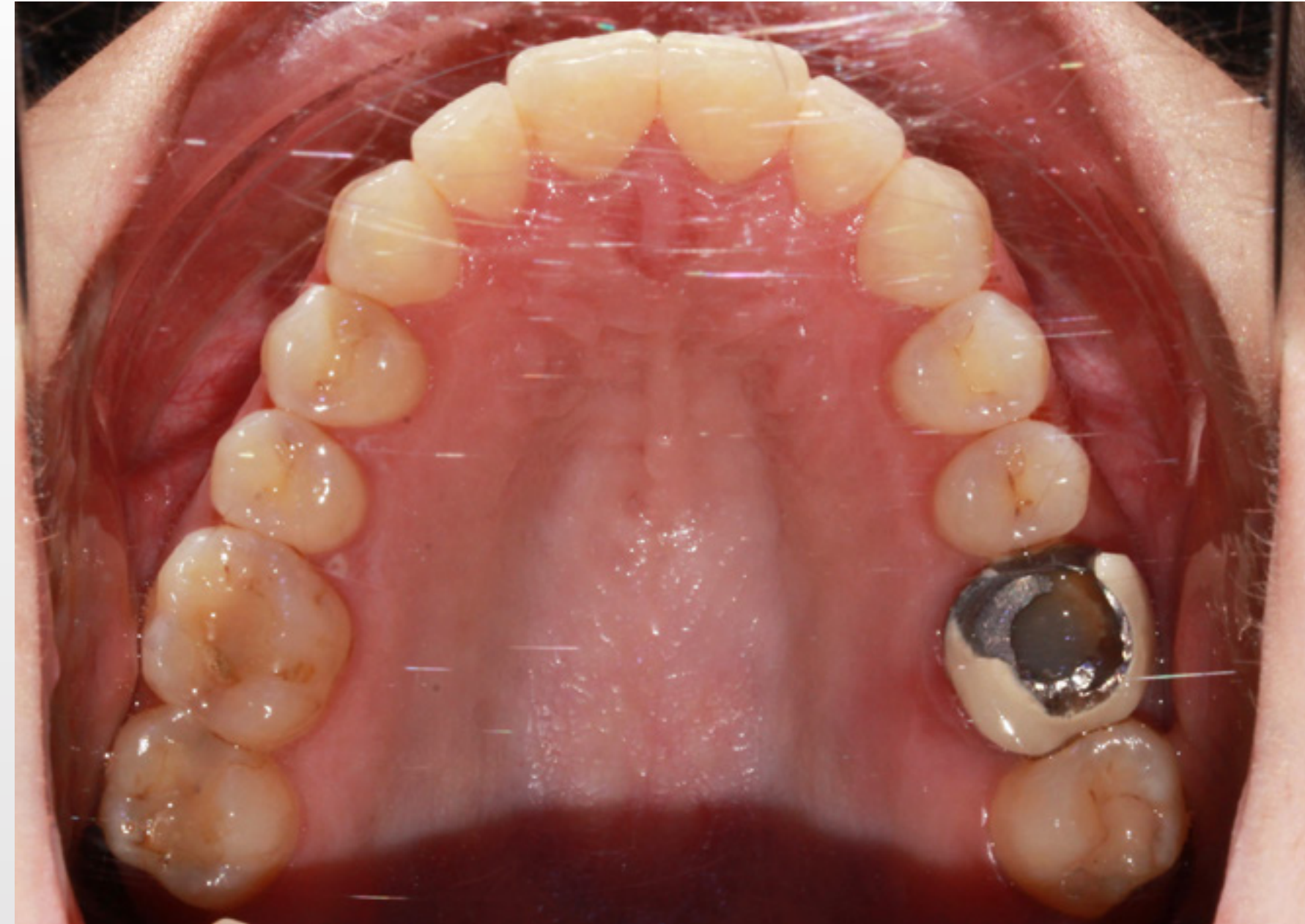

**Occlusal –
mandibular**



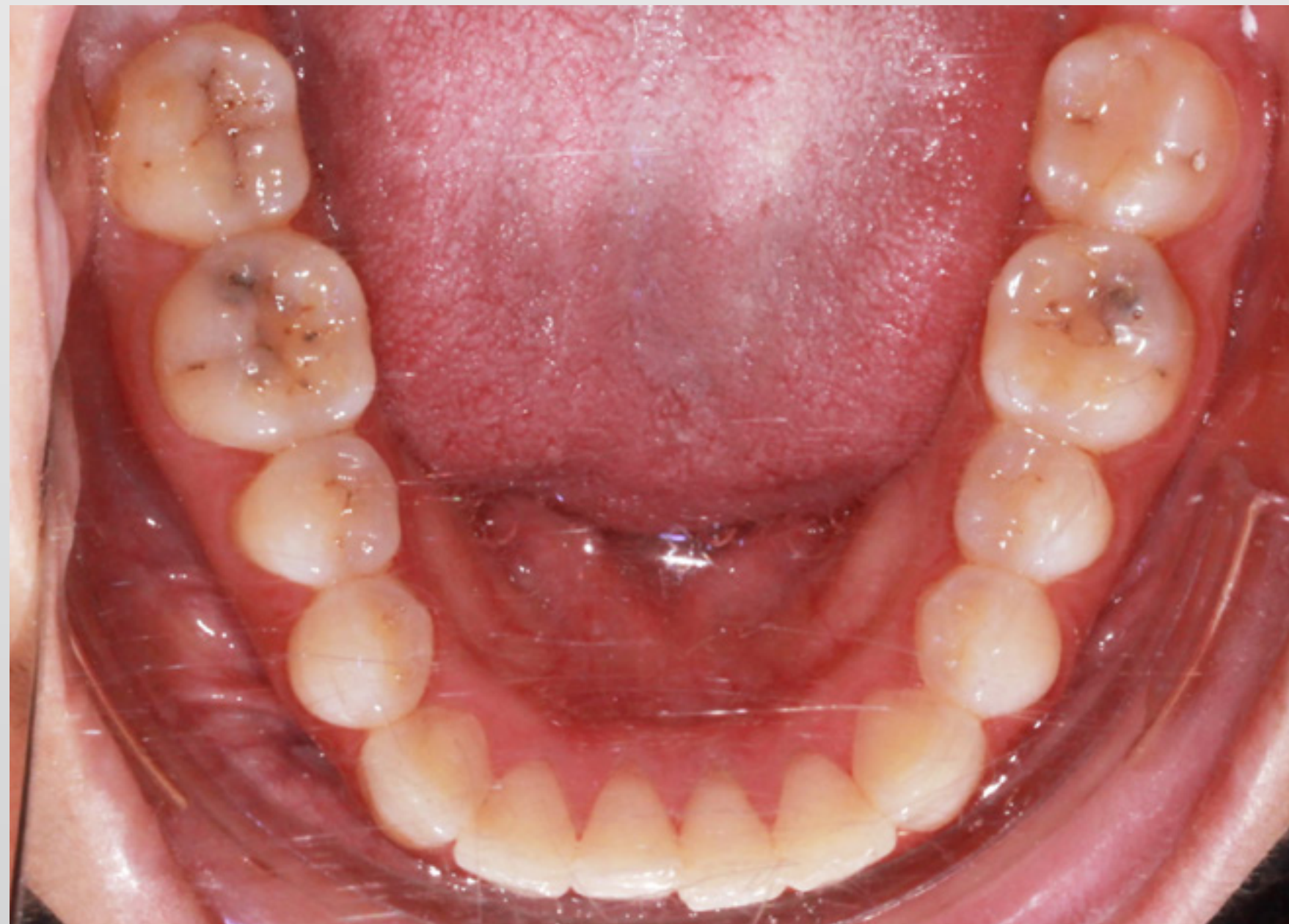

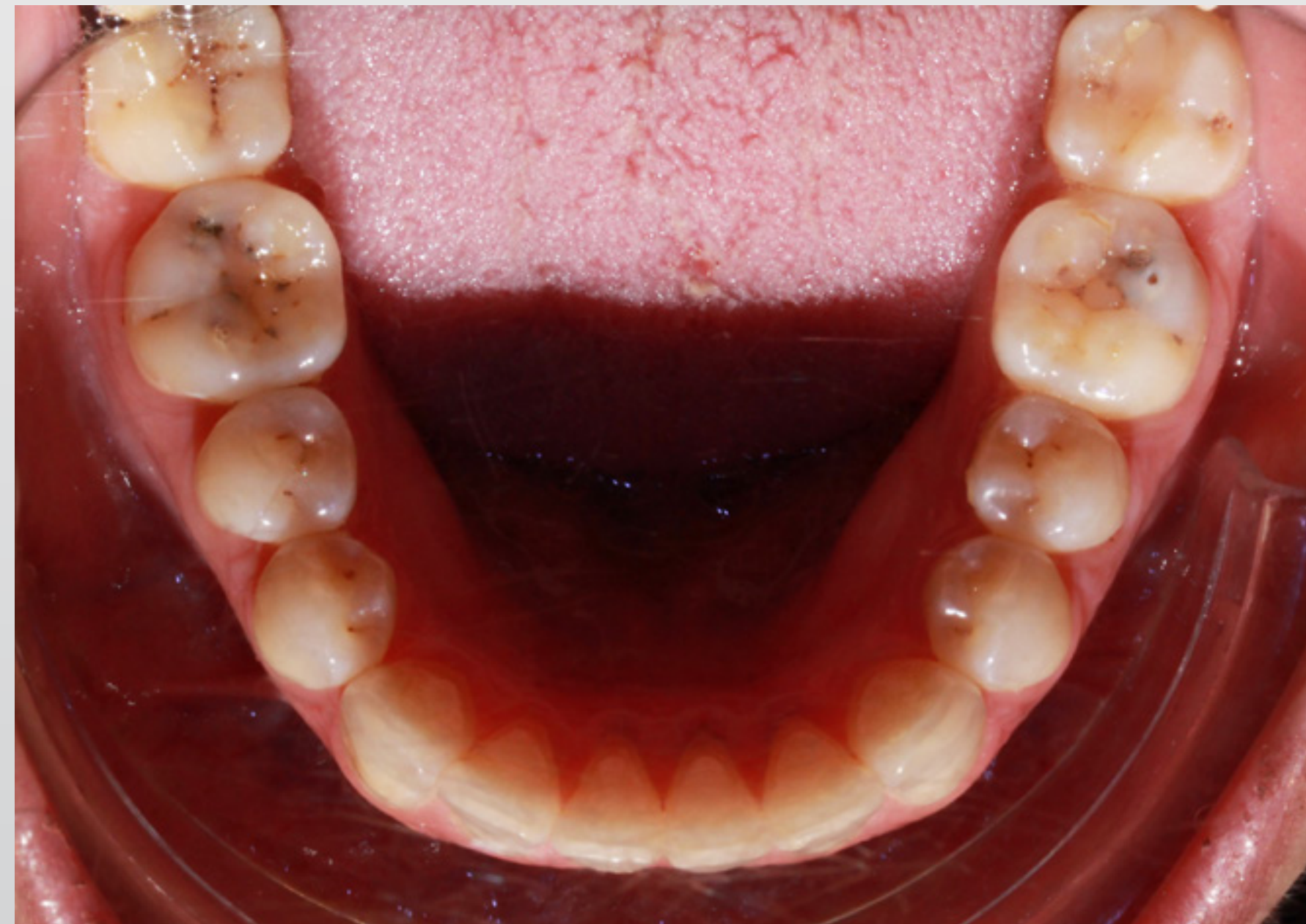

Initial

Final

**Retracted
buccal – right**



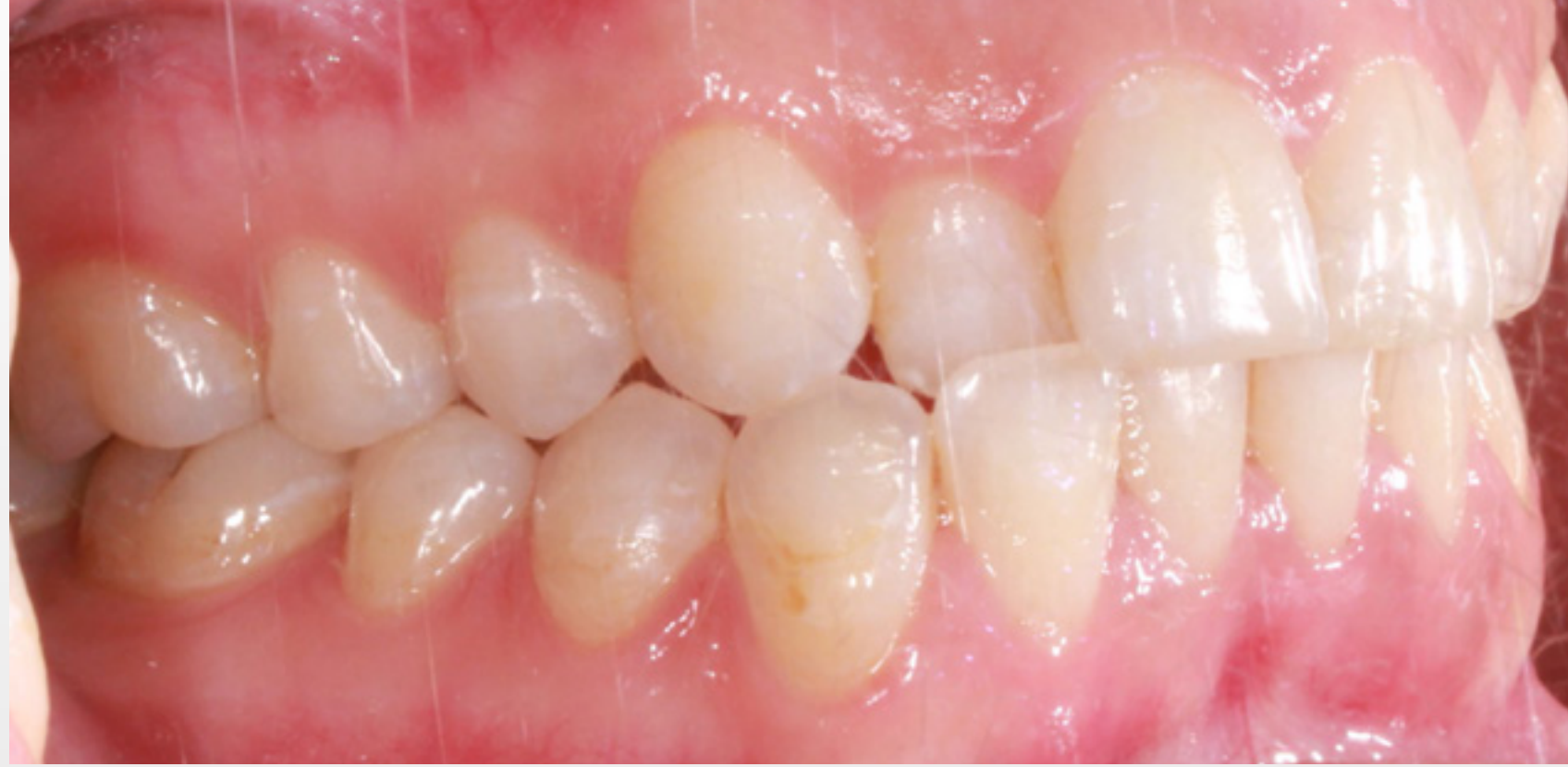

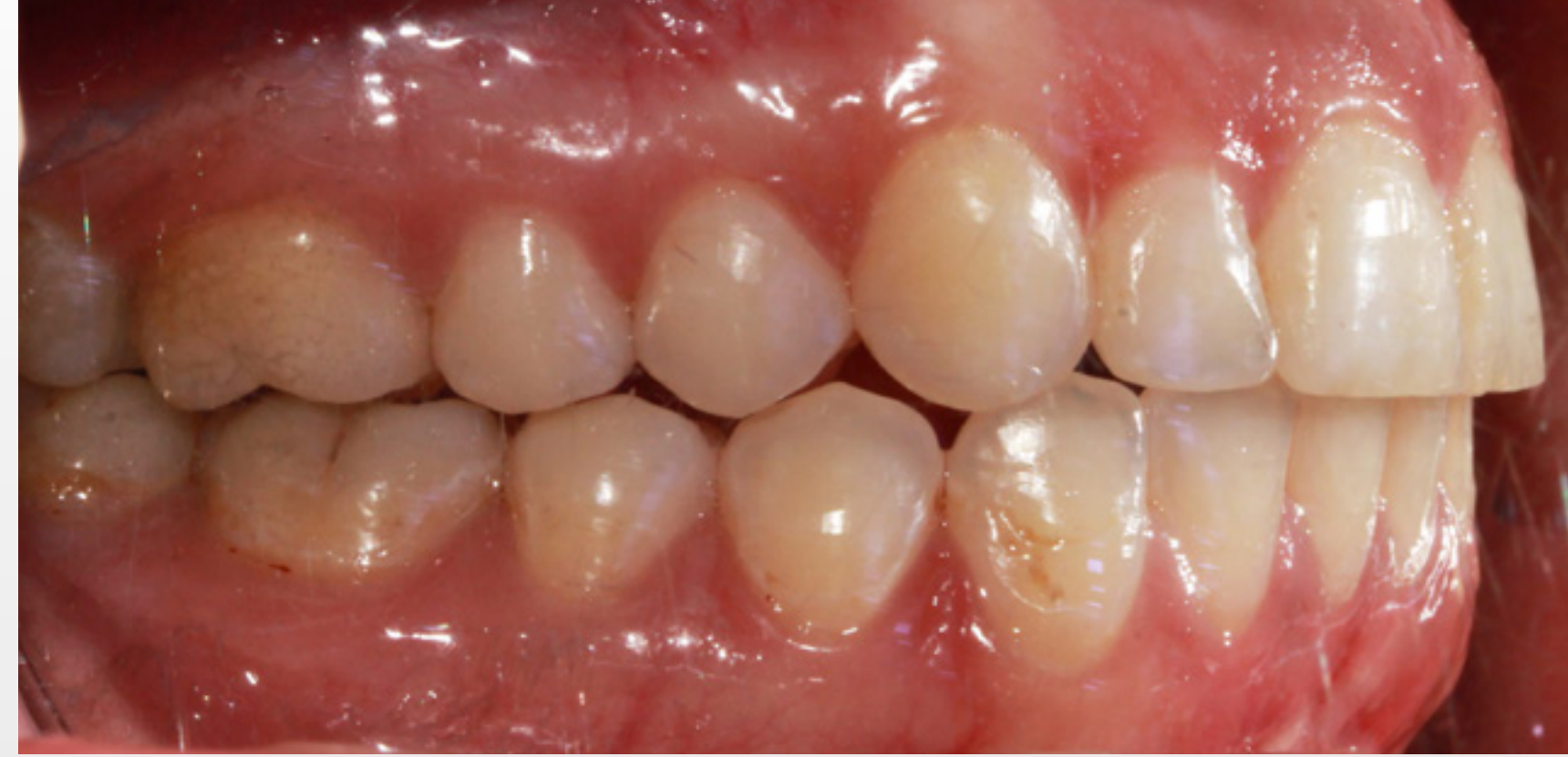

**Retracted
anterior biting**



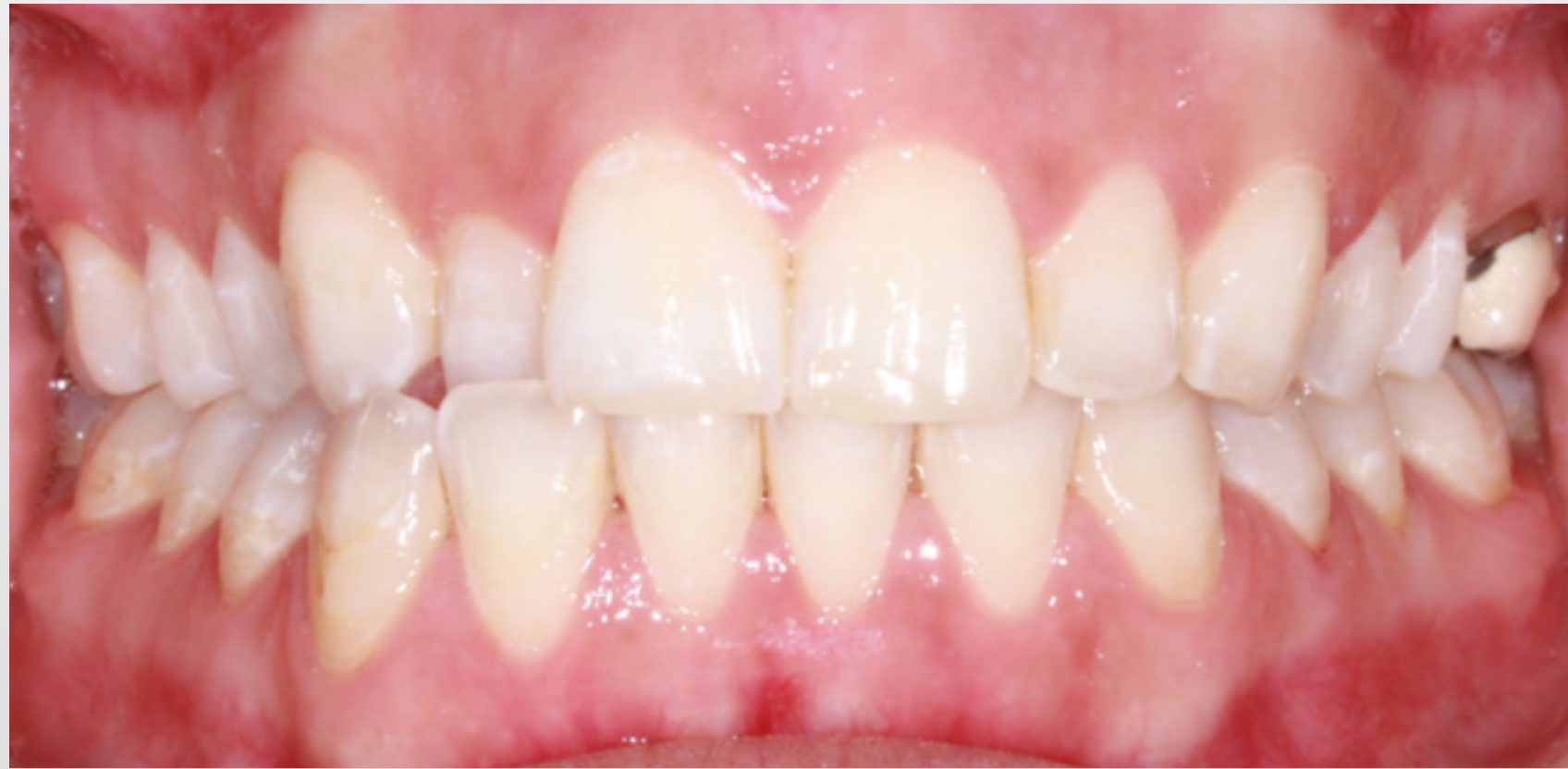

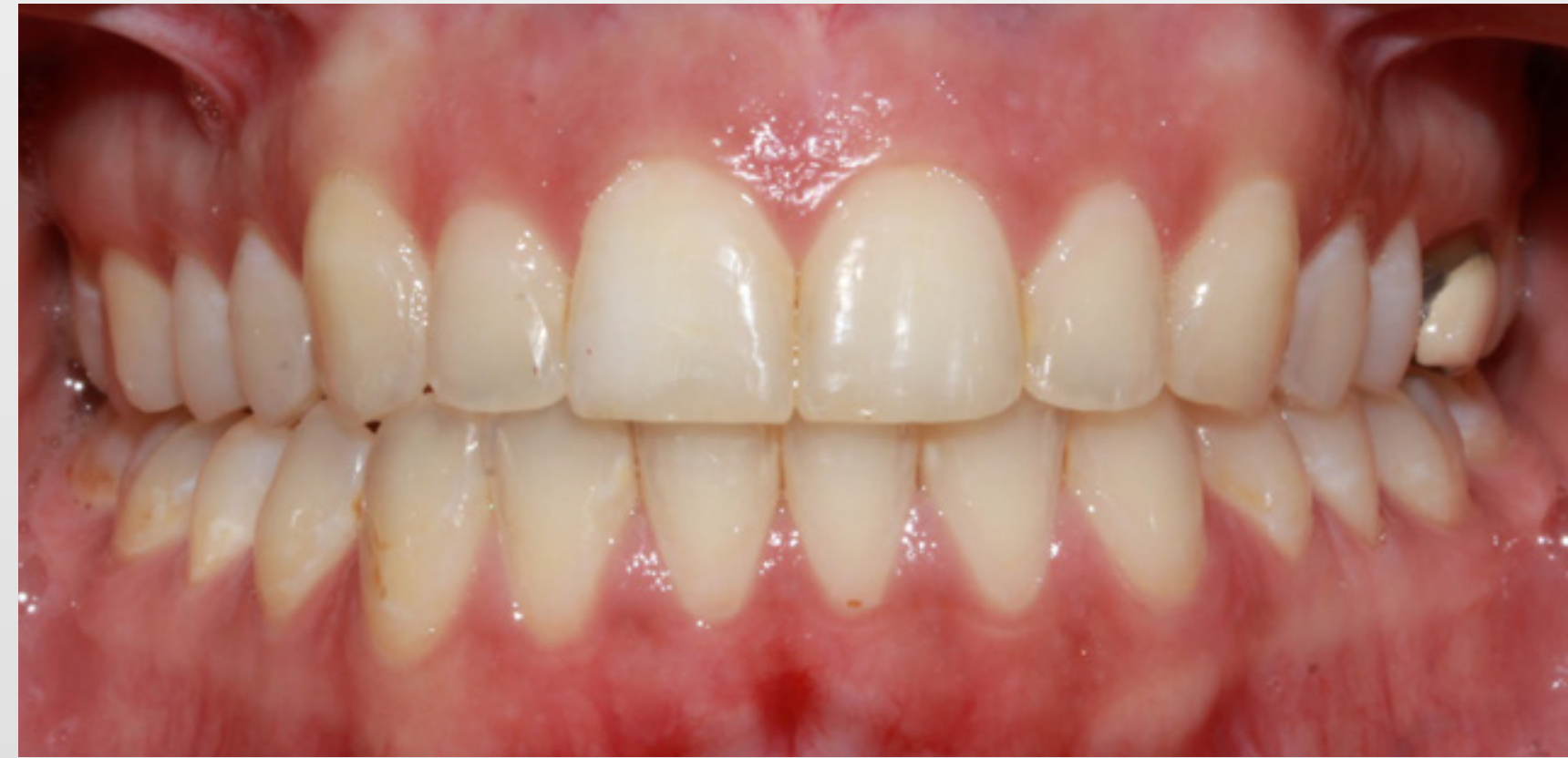

**Retracted
buccal – left**



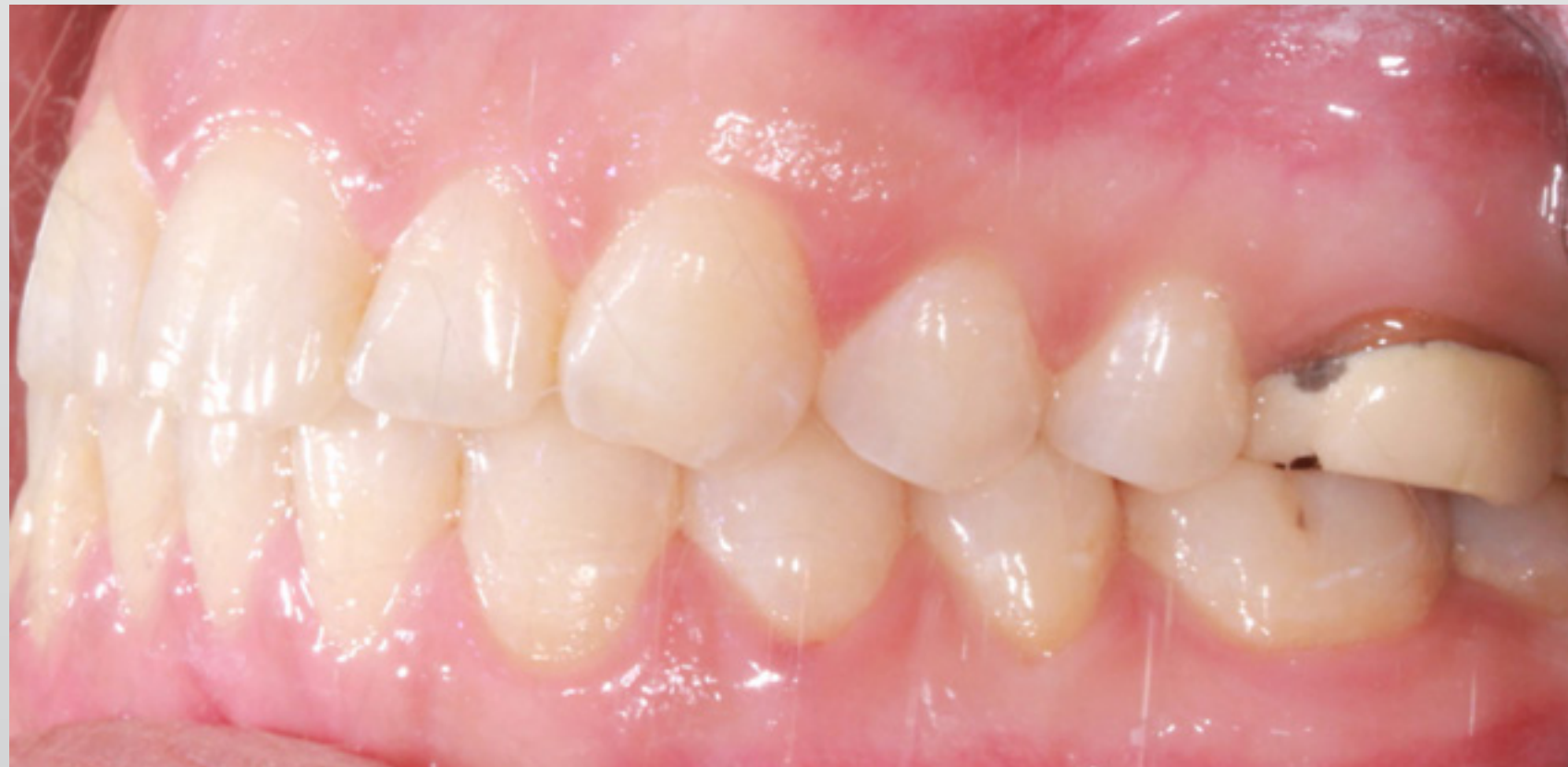

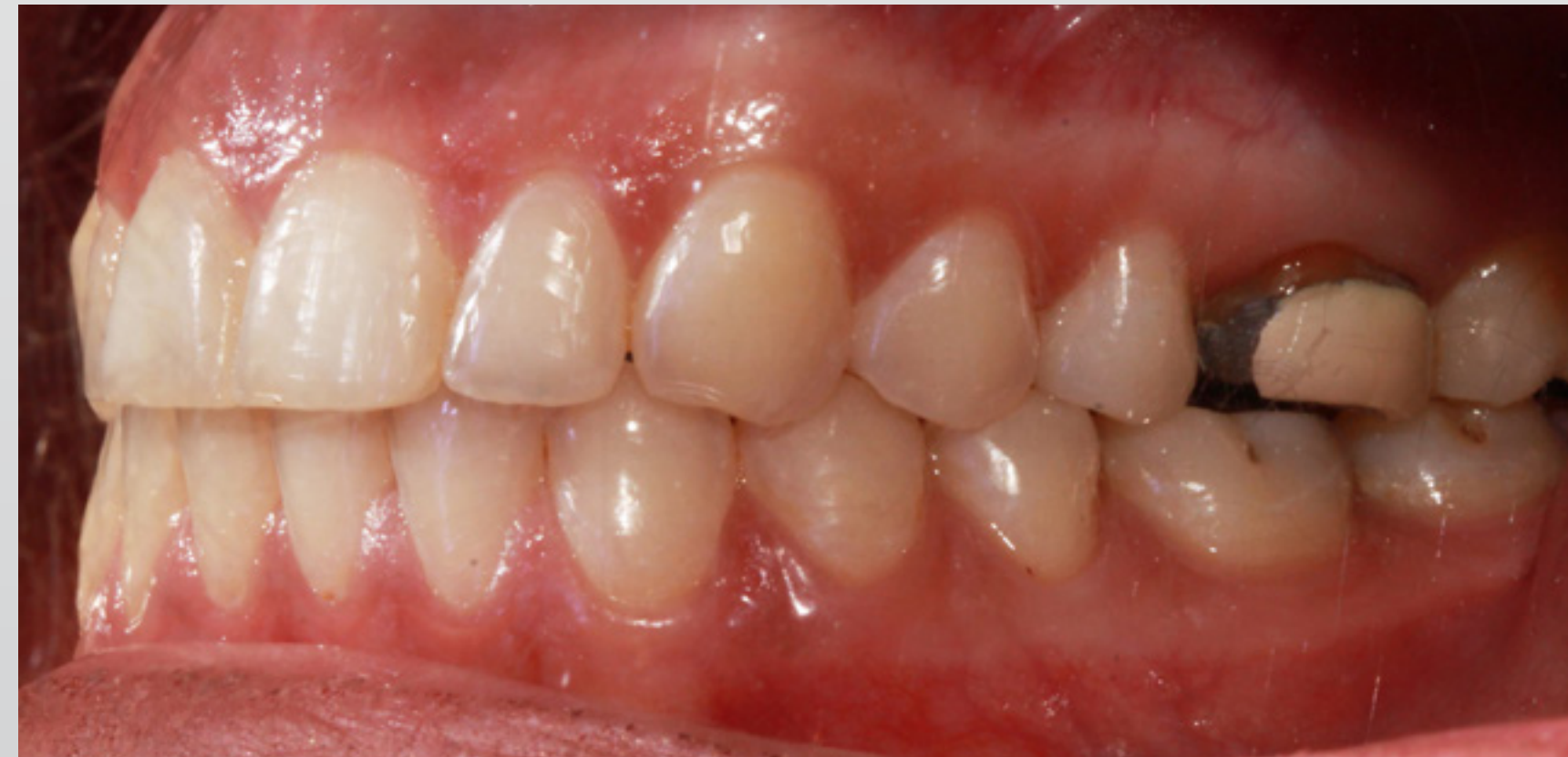

Initial



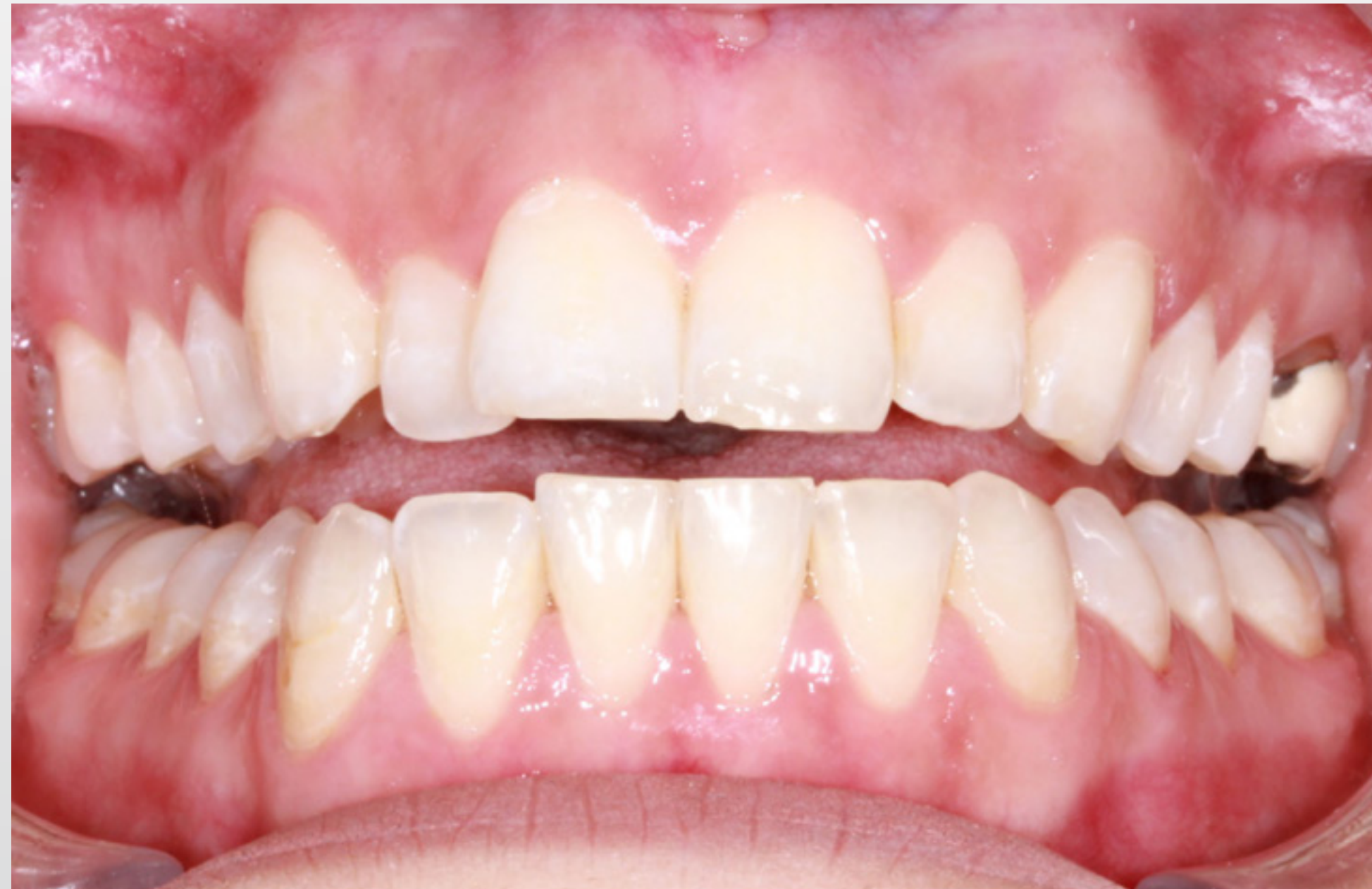

**Anterior
open**

Final



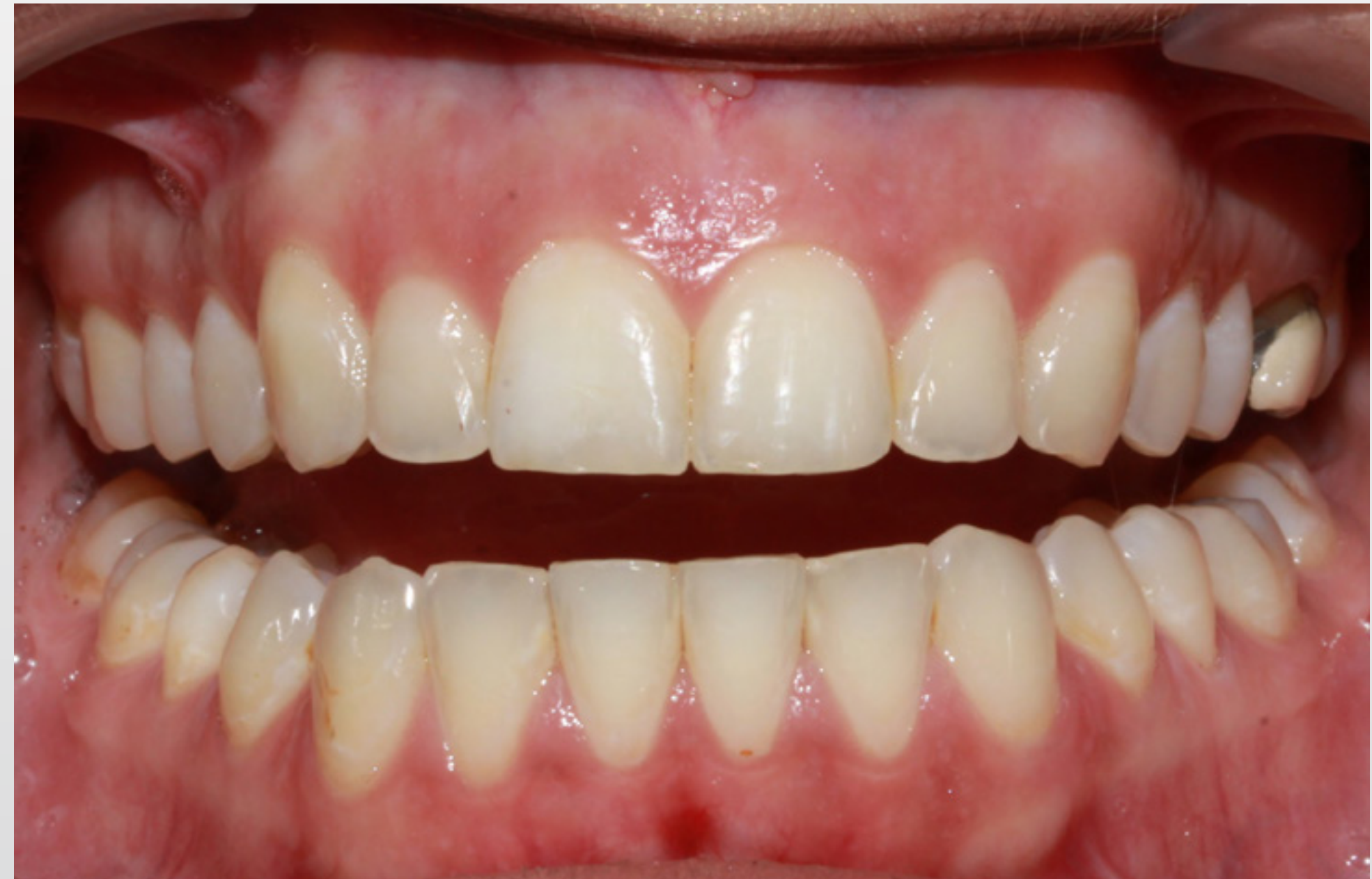

Learn more at **3M.com/ClarityCasesAU**
and **3M.com/ClarityCasesNZ**