



# Prevena Restor™

Postoperative Recovery

## Bilateral Primary Total Knee Arthroplasty

R. Michael Meneghini, MD; Orthopaedic Surgery, Indiana University Health Hip and Knee Center and Indiana University School of Medicine, Indianapolis, IN

### Patient

A 64-year-old male patient presented for a bilateral primary total knee arthroplasty. Patient comorbidities and risk factors included obesity, hypertension, hyperlipidemia, and gastroesophageal reflux disease.

### Diagnosis

The patient required a bilateral primary total knee arthroplasty due to debilitating pain and stiffness from end-stage osteoarthritis that was refractory to non-operative measures.

### Application

The patient received preoperative and postoperative prophylactic intravenous antibiotics for 24 hours. Immediately following surgery, the 3M™ Prevena Restor™ Arthro•Form™ Incision Management System was applied over the closed incisions with -125mmHg negative pressure. The goals of therapy were to manage the surgical incision and surrounding soft tissue, hold the edges of the closed incision together, reduce tensile forces across the incision, and help reduce edema.

### Discharge and Follow-up

The patient was discharged home with the 3M™ Prevena Restor™ Arthro•Form™ System Kit, and it was removed after 7 days during a follow-up visit. The arthroplasty incisions were healed without complication (Figure 1).



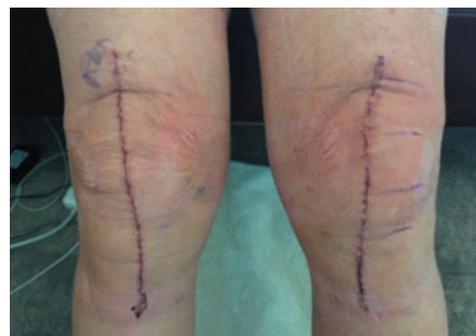

**Figure 1.** Bilateral total knee arthroplasty incisions after 7 days of 3M™ Prevena Restor™ Arthro•Form™ Incision Management System use.



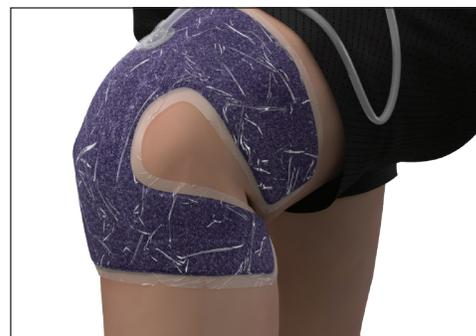

Artist rendering of 3M™ Prevena Restor™ Arthro•Form™ Incision Management System applied to a knee. For illustration purposes only.

Available in Canada from your authorized 3M-KCI distributors.  
KCI USA, Inc., a 3M Company  
KCI owned and operated by 3M Company

**KCI Medical Canada Inc.**  
75 Courtneypark Dr W, Unit 4  
Mississauga, ON  
L5W 0E3

**KCI USA, INC.**  
12930 IH 10 West  
San Antonio, TX  
78249

Patient data and photo courtesy of R. Michael Meneghini, MD, Orthopaedic Surgery, Indiana University Health Hip and Knee Center and Indiana University School of Medicine, Indianapolis, IN.

**Note:** As with any case study, the results and outcomes should not be interpreted as a guarantee or warranty of similar results. Individual results may vary depending on the patient's circumstances and condition.

**Note:** Specific indications, contraindications, warnings, precautions and safety information exist for these products and therapies. Please consult a clinician and product instructions for use prior to application. This material is intended for healthcare professionals.

© 2021, 3M. All rights reserved. 3M and the other marks shown are marks and/or registered marks. Unauthorized use prohibited. Used under license in Canada. PRA-PM-CA-00177 2105-20639 E