

Case Study: 3M[™] Clarity[™] Aligners

Correction of Moderate Crowding.

Age: 56

Chief concern: Anterior crowding on both arches

Case diagnostics: Class I, well-balanced facial profile, moderate crowding, normal overbite and overjet, thin periodontal biotype with mild recession on lower anteriors

Total number of aligners: 53 planned Clarity[™] Flex: Stages 1-24 Clarity[™] Force: Stages 43-53

Wear interval: 1 week

Treatment time: Treatment is estimated at 16 months and currently in month 7

Face at rest

Profile at rest

Face smiling

Case courtesy of: Dr. Christian Groth

Birmingham, MI – USA

Initial

Progress - 7 months

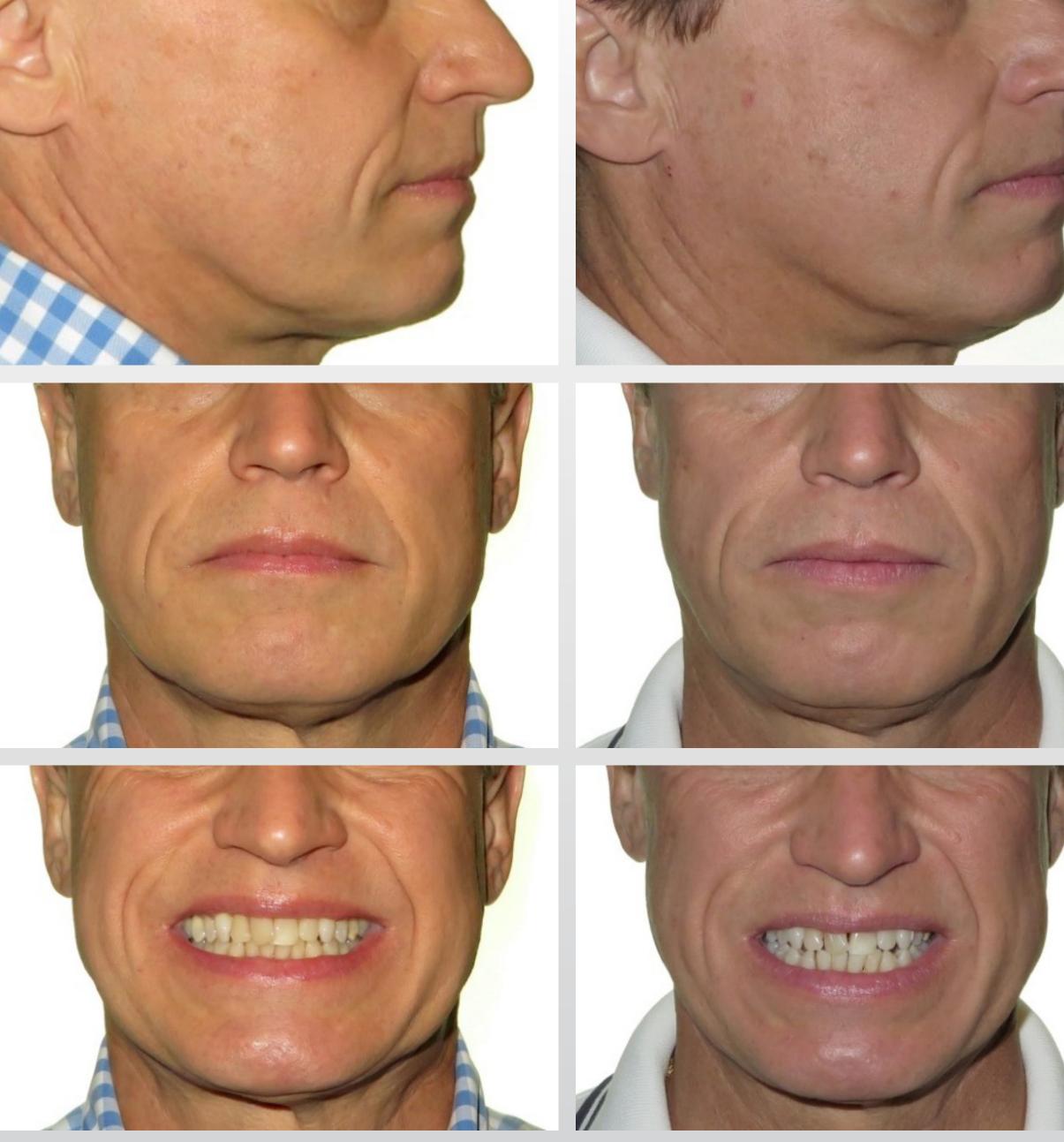



Initial

Progress - 7 months

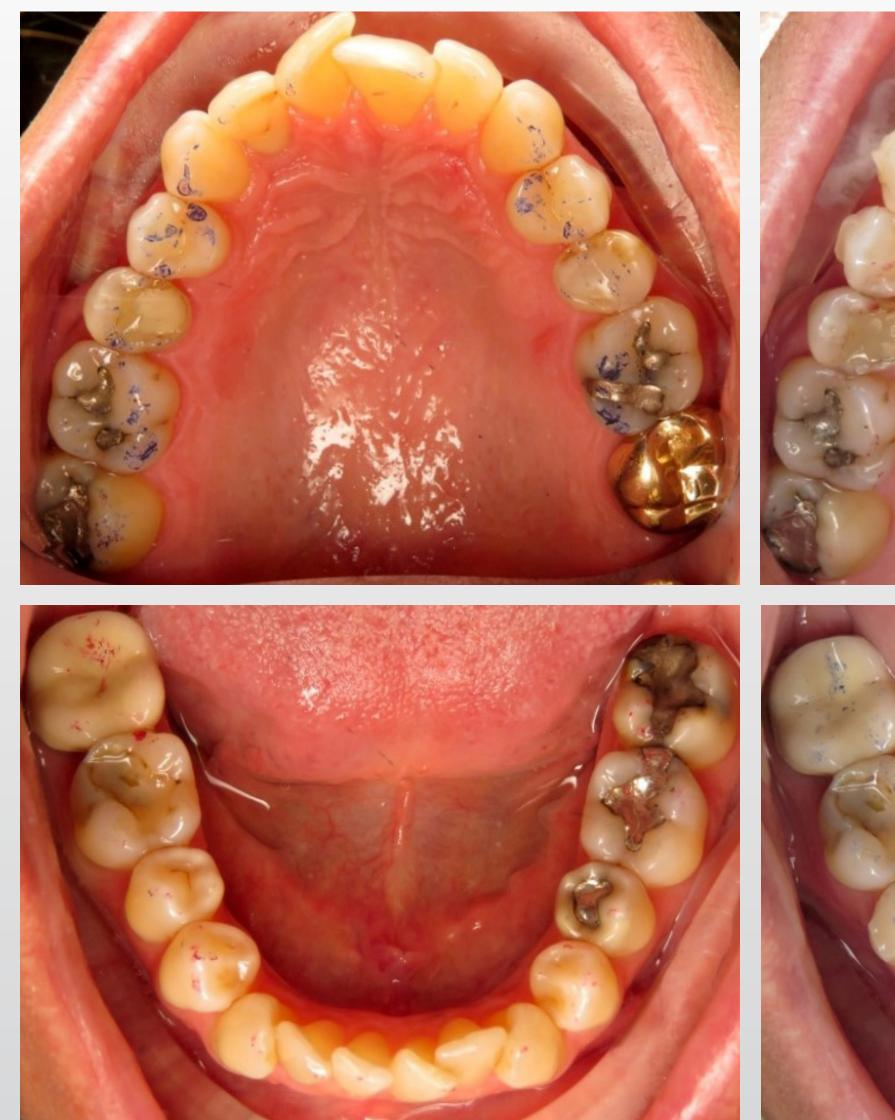

Occlusal – maxillary

Occlusal – mandibular

Progress w/Aligners - 7 months

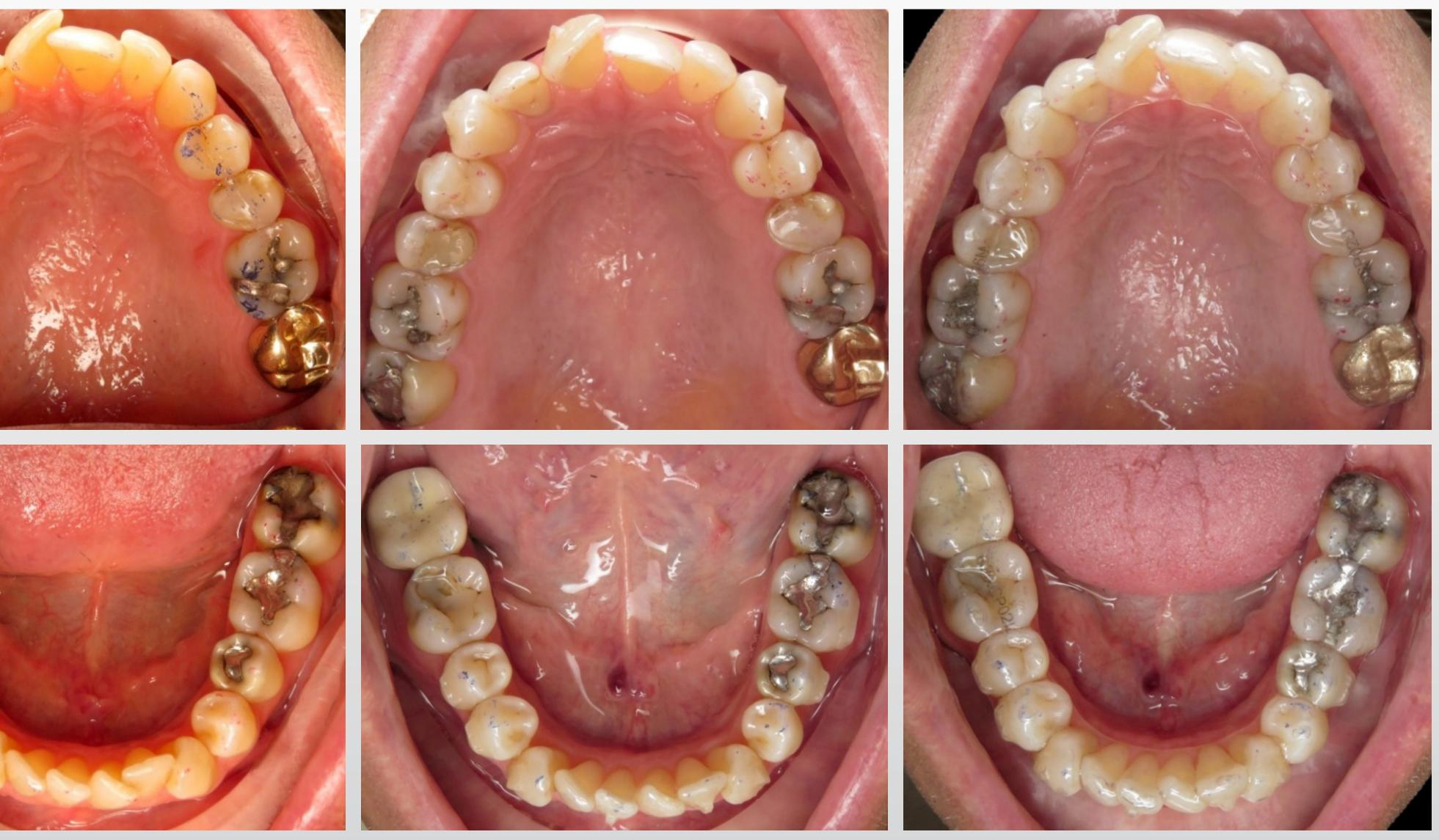



Initial

Progress - 7 months

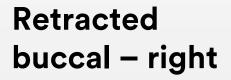

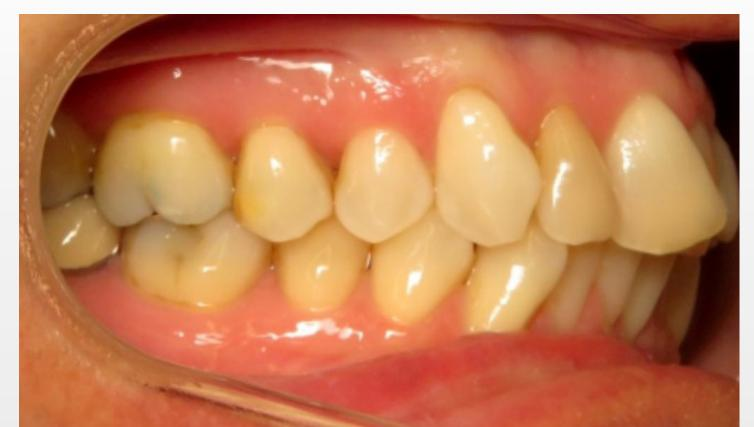

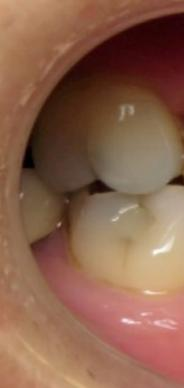

Retracted anterior biting

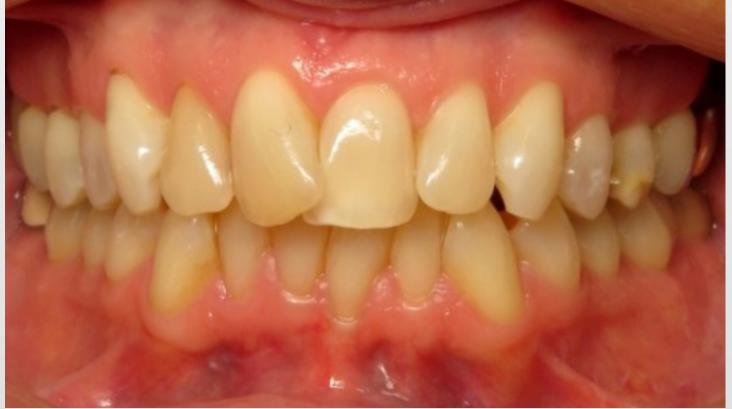

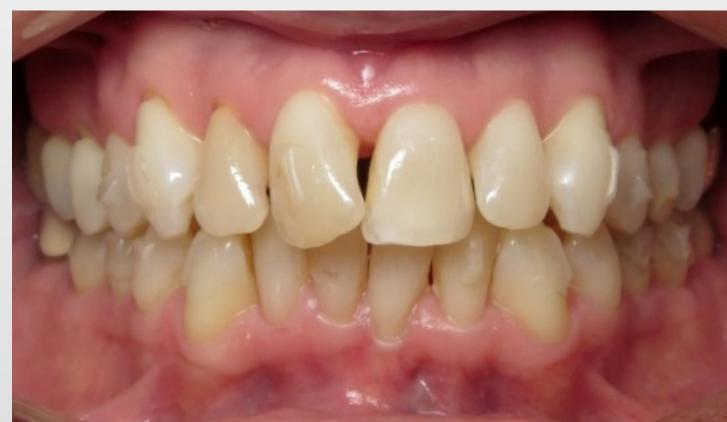

Retracted buccal – left

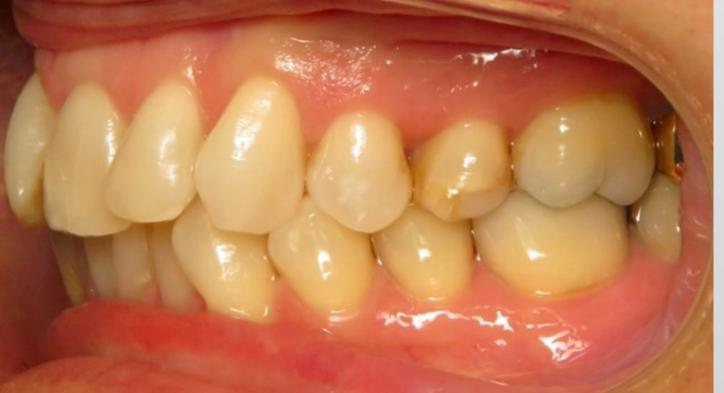

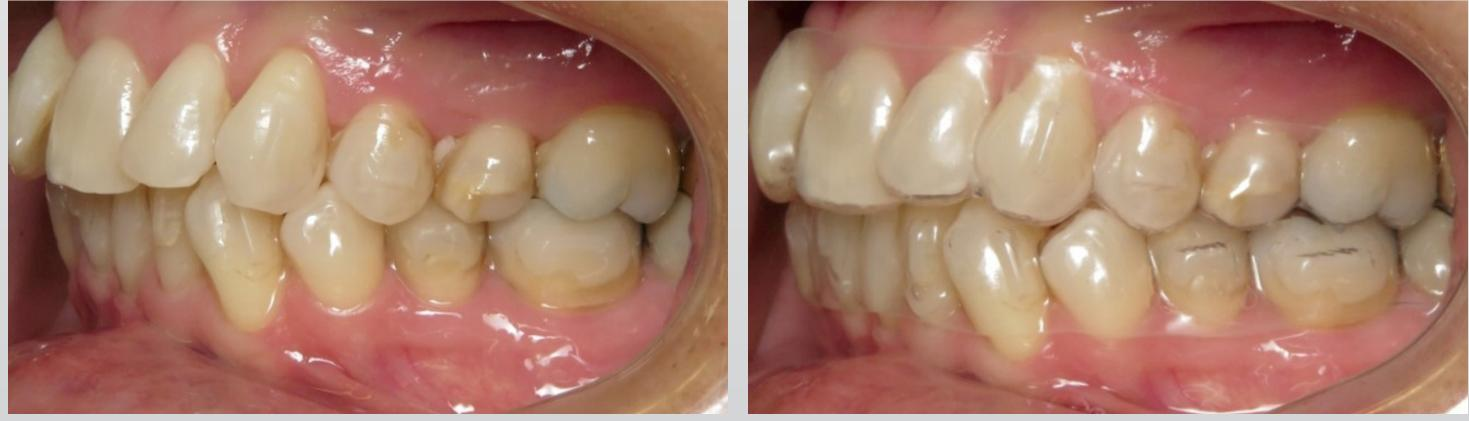

Progress w/Aligners - 7 months

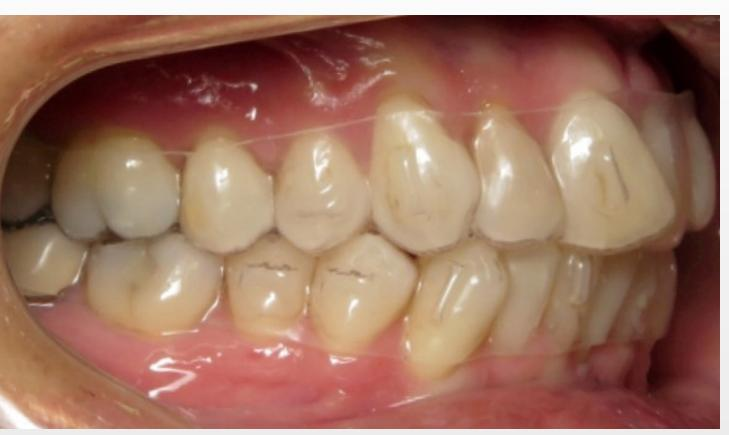

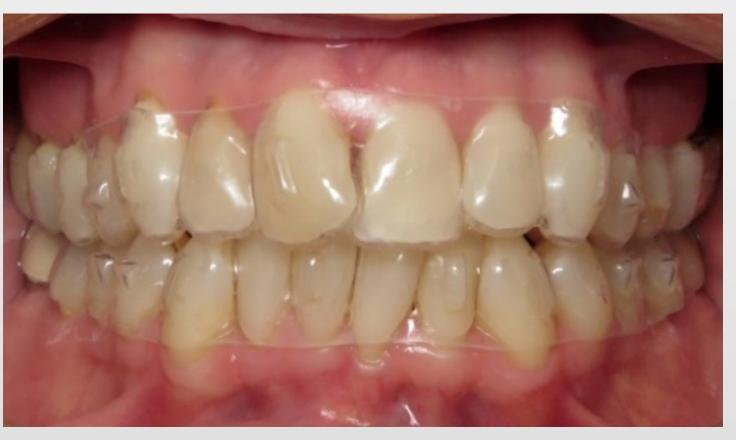

DCP23 p3

Initial

Progress - 7 months

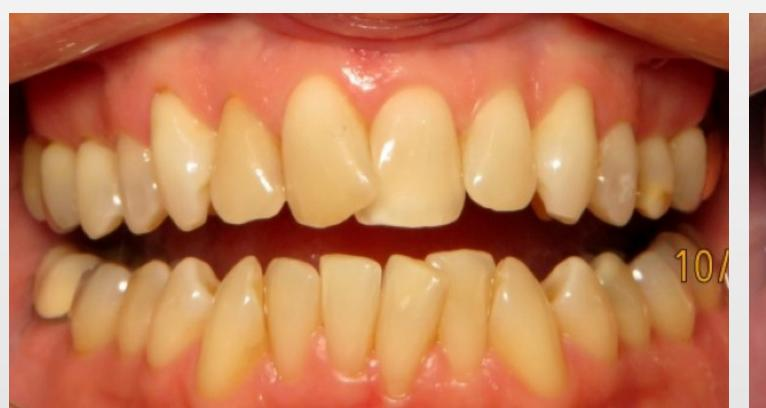

Anterior open

Retracted overjet

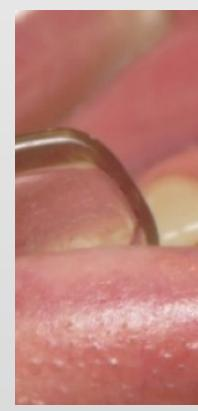

Progress w/Aligners - 7 months

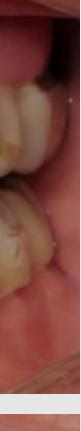

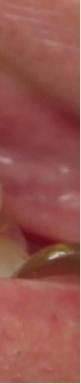



Panoramic radiograph

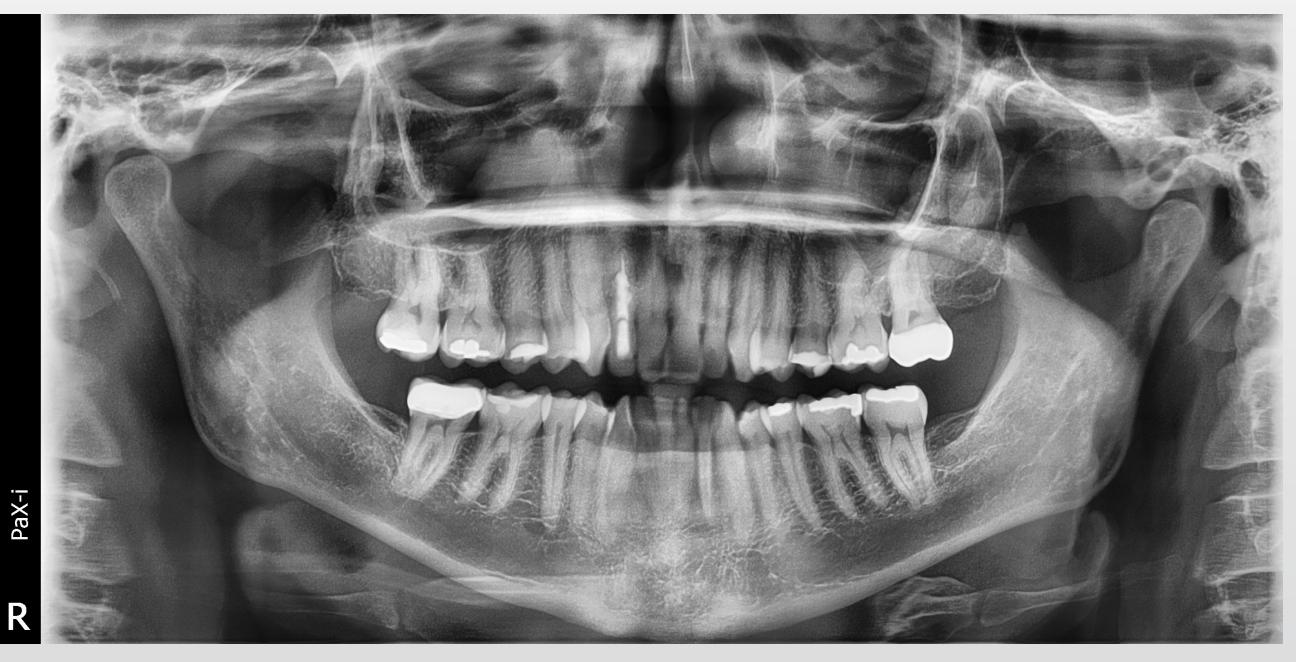

Initial

DCP23 p5

Tx Design Video

Treatment Plan Attachment Strategy Key Movements Summary of Final Results



Best Fit Overlay

DCP23 p7



