

Case Study: 3M™ Clarity™ Aligners

Interdisciplinary Treatment with Congenitally Missing Teeth

Age: 16

Chief concern: Missing teeth and small lateral incisor

Case diagnostics: Class III skeletal, Class I malocclusion with moderate maxillary spacing and moderate mandibular crowding

Total number of aligners: 80 aligners

Wear interval: Weekly

Treatment time: 22 months

Profile at rest Face at rest

Initial

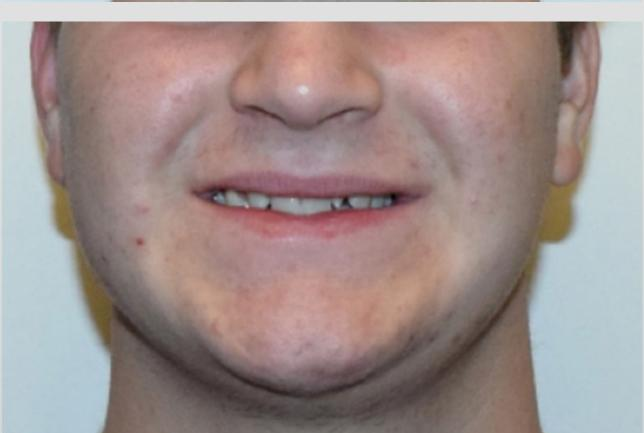

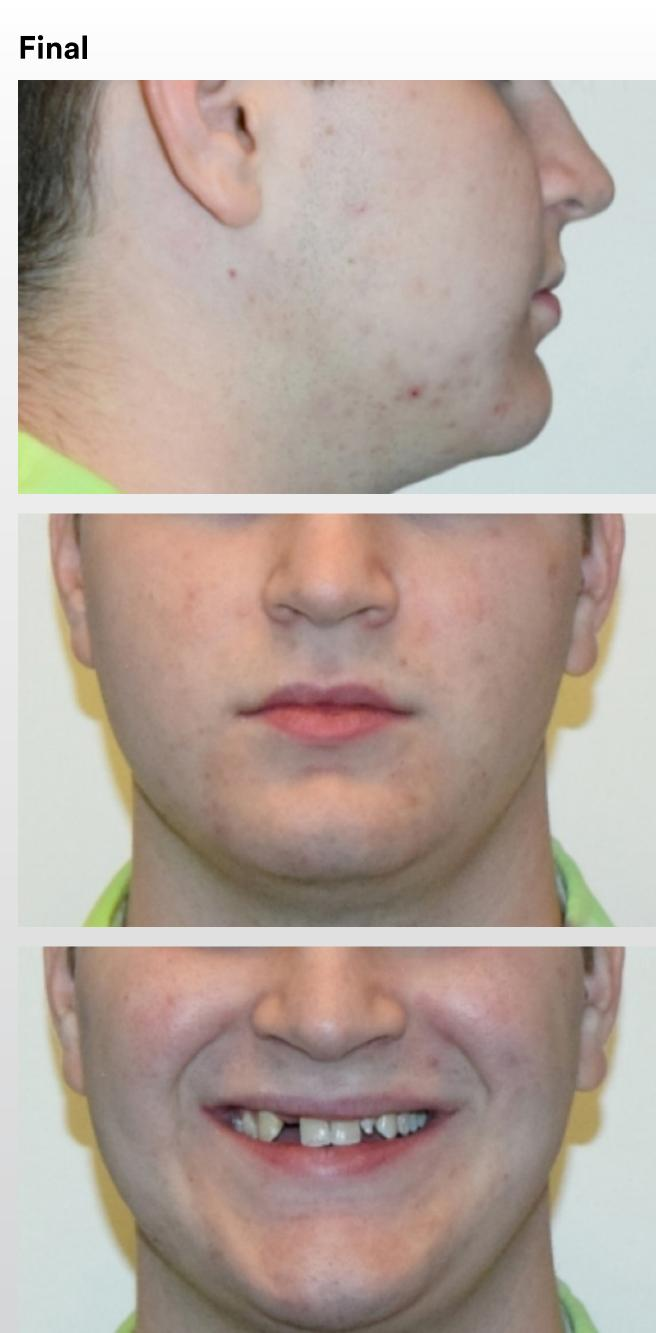

Face smiling

Final Initial

Occlusal – maxillary

Occlusal -

mandibular

Initial **Final** Retracted buccal - right Retracted anterior biting Retracted buccal - left

DCP15 p3

Panoramic radiograph

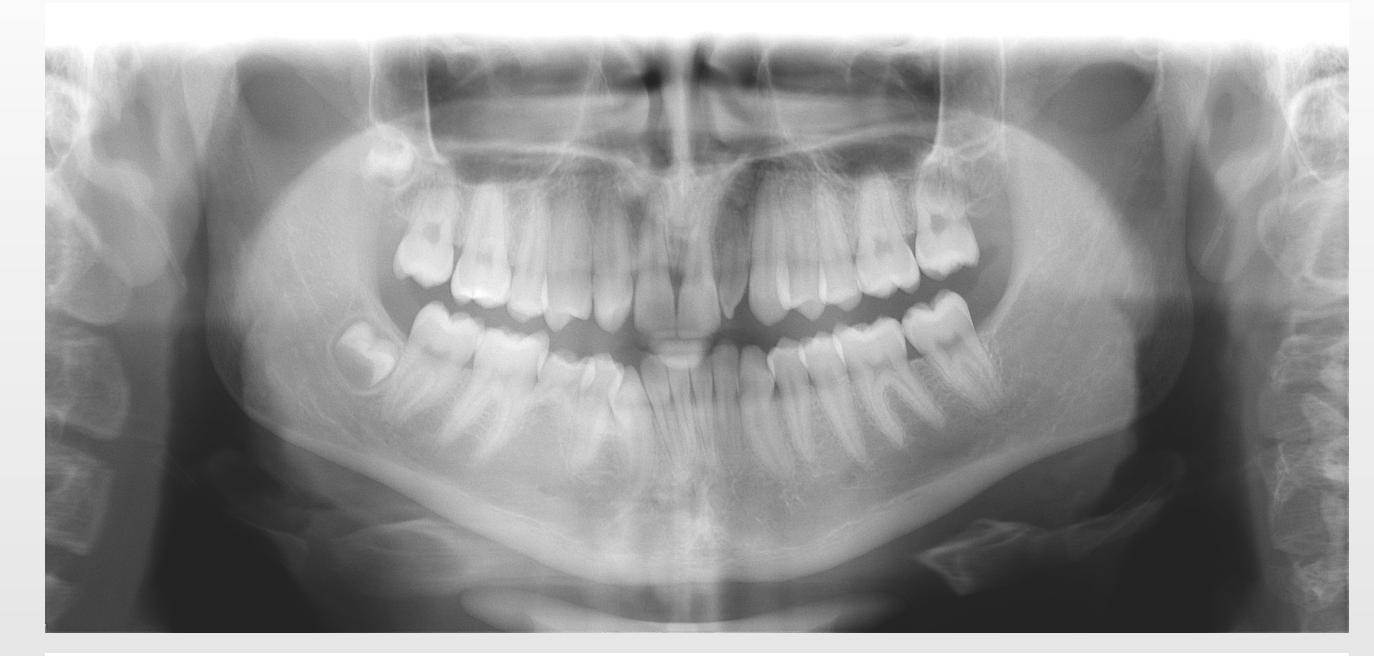

Initial

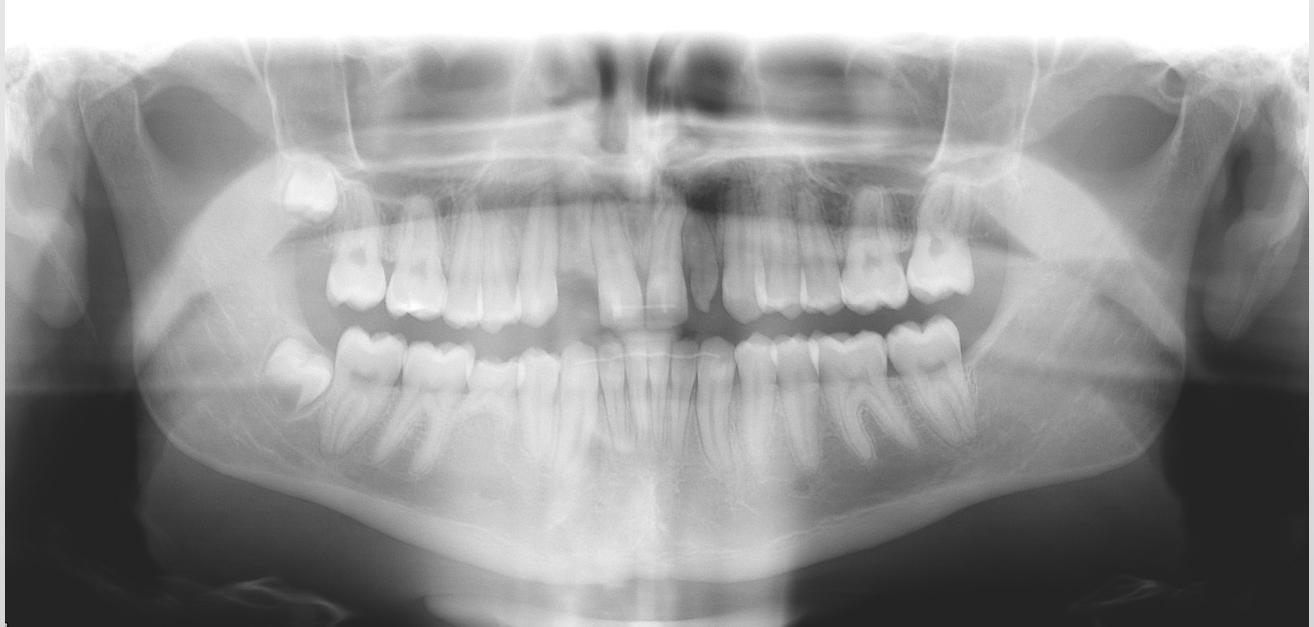

Final

Initial Tx Design

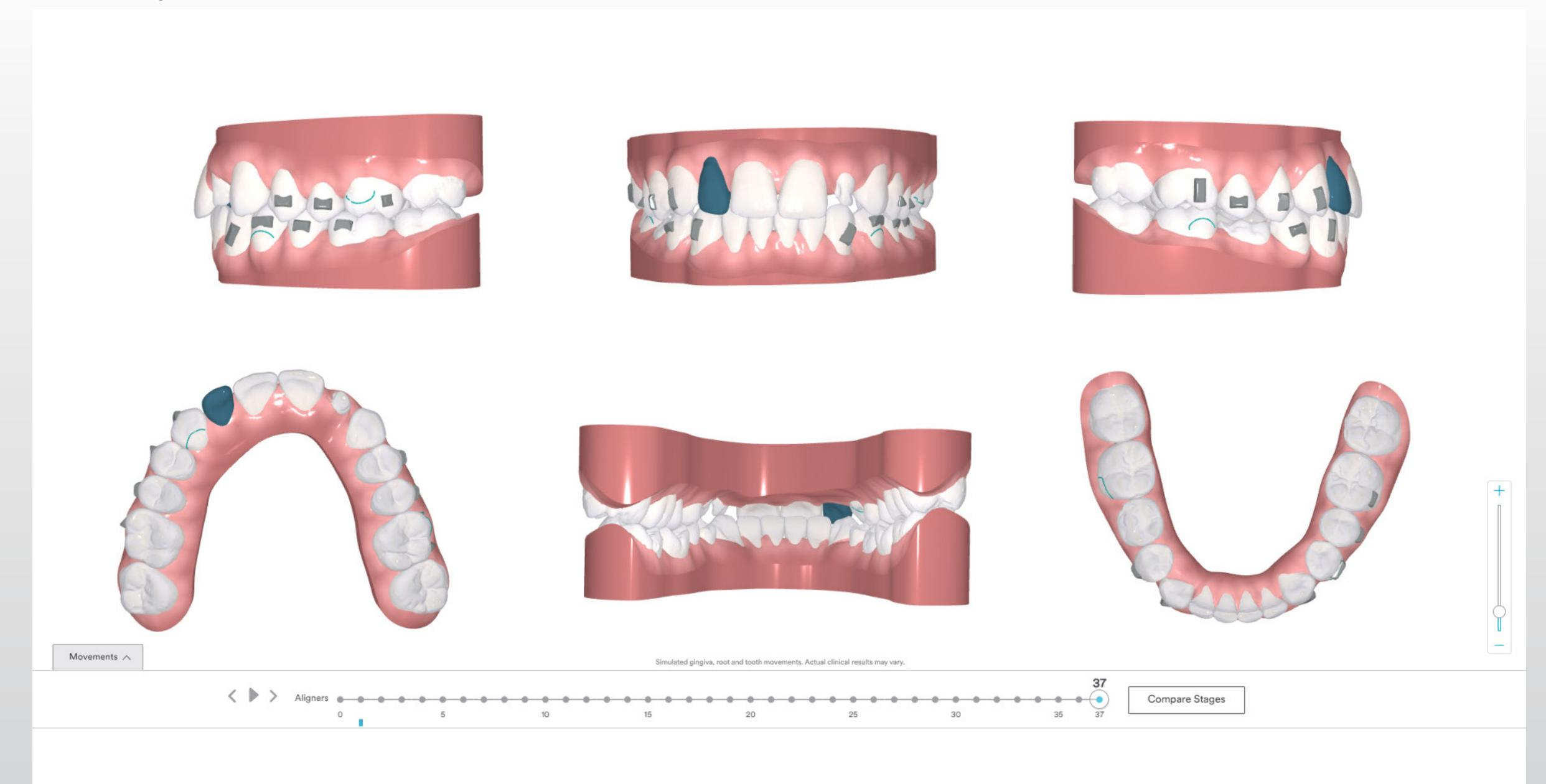

Final Tx Design



