

Case Study: 3M™ Clarity™ Aligners

Correction of class II occlusion on right side and deep overbite

Age: 14

Chief concern: Ready for Phase 2 of orthodontic treatment to correct bite

Case diagnostics: Class II occlusion on right side, severe overbite, and mild maxillary and mandibular spaces

Total number of aligners: 36 total
(29 in initial Tx Design and 7 in refinement)

Wear interval: Weekly

Treatment time: 14 months

Case courtesy of:
Dr. Lisa Davison
Powell, OH – USA

Initial

Final

Profile at rest



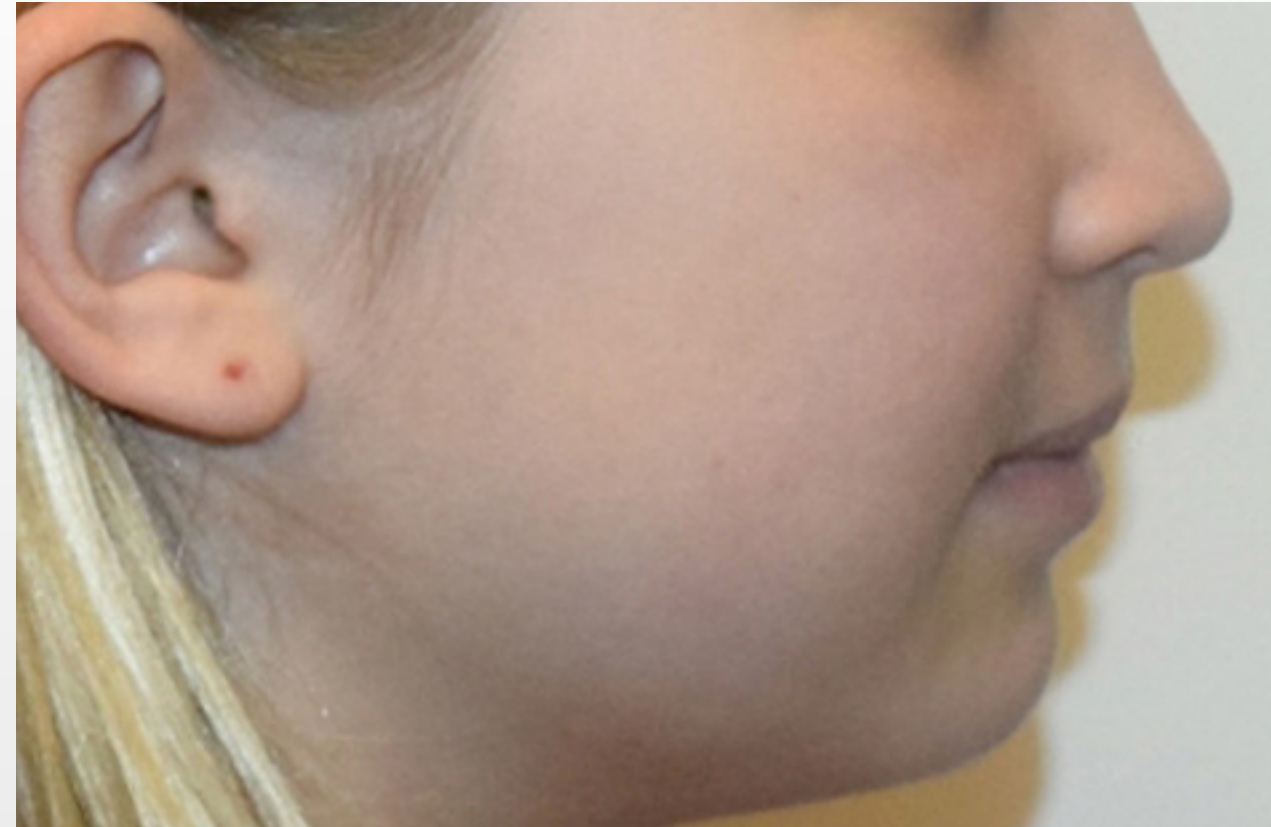

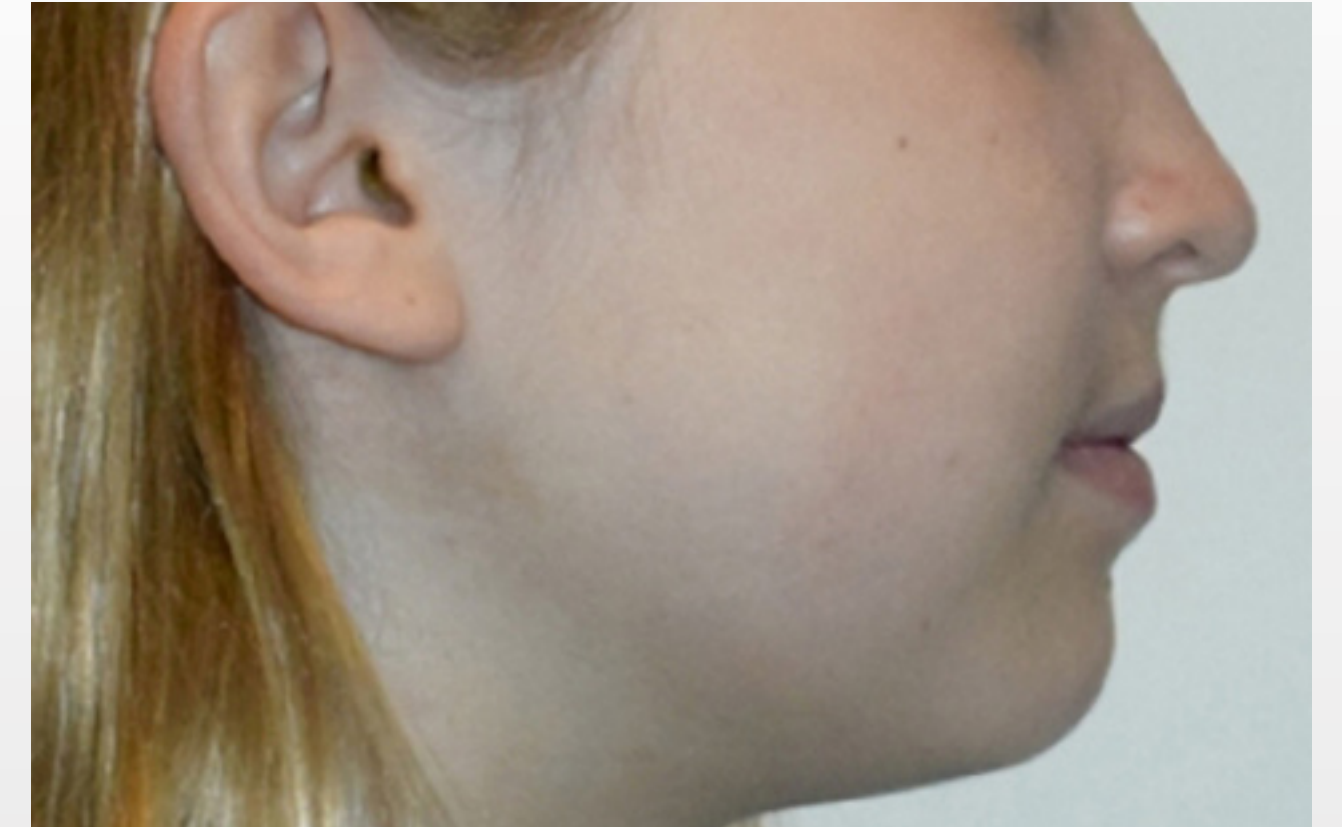

Face at rest



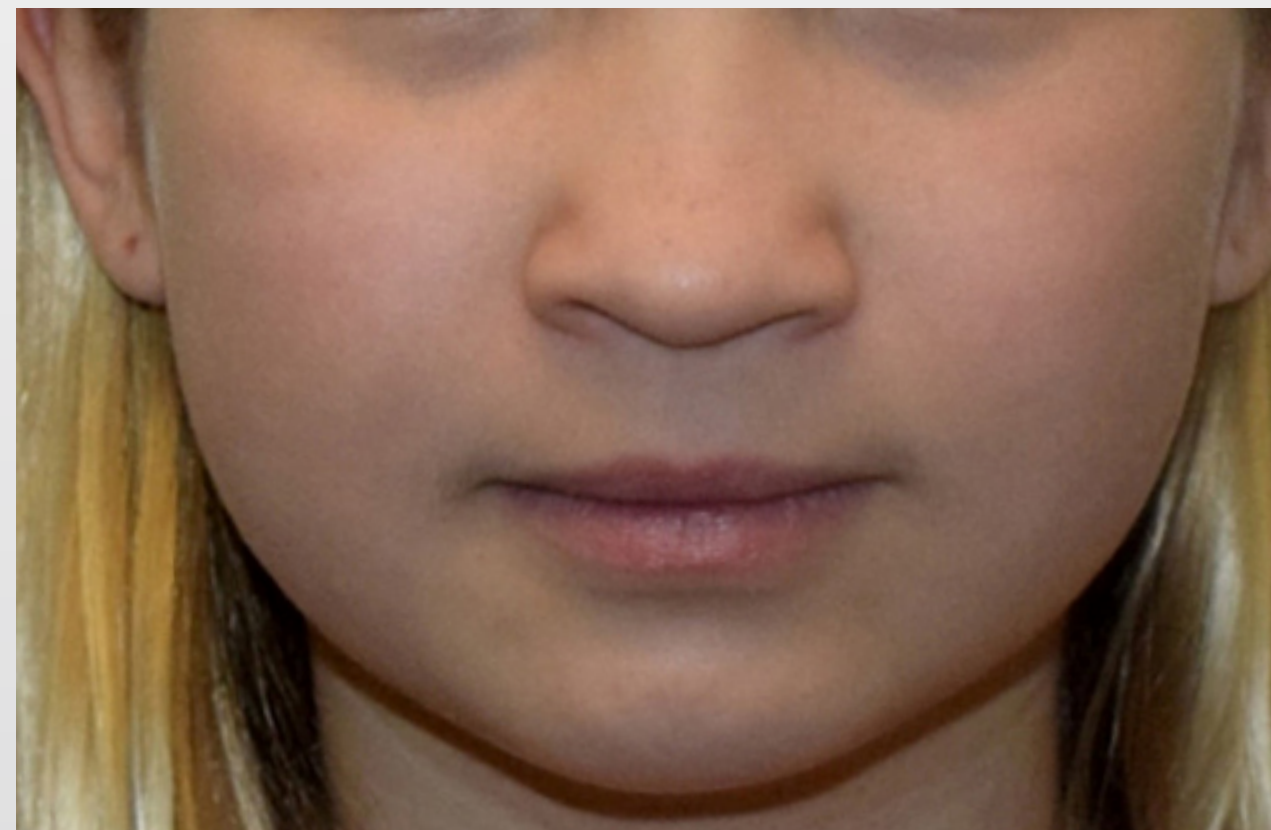

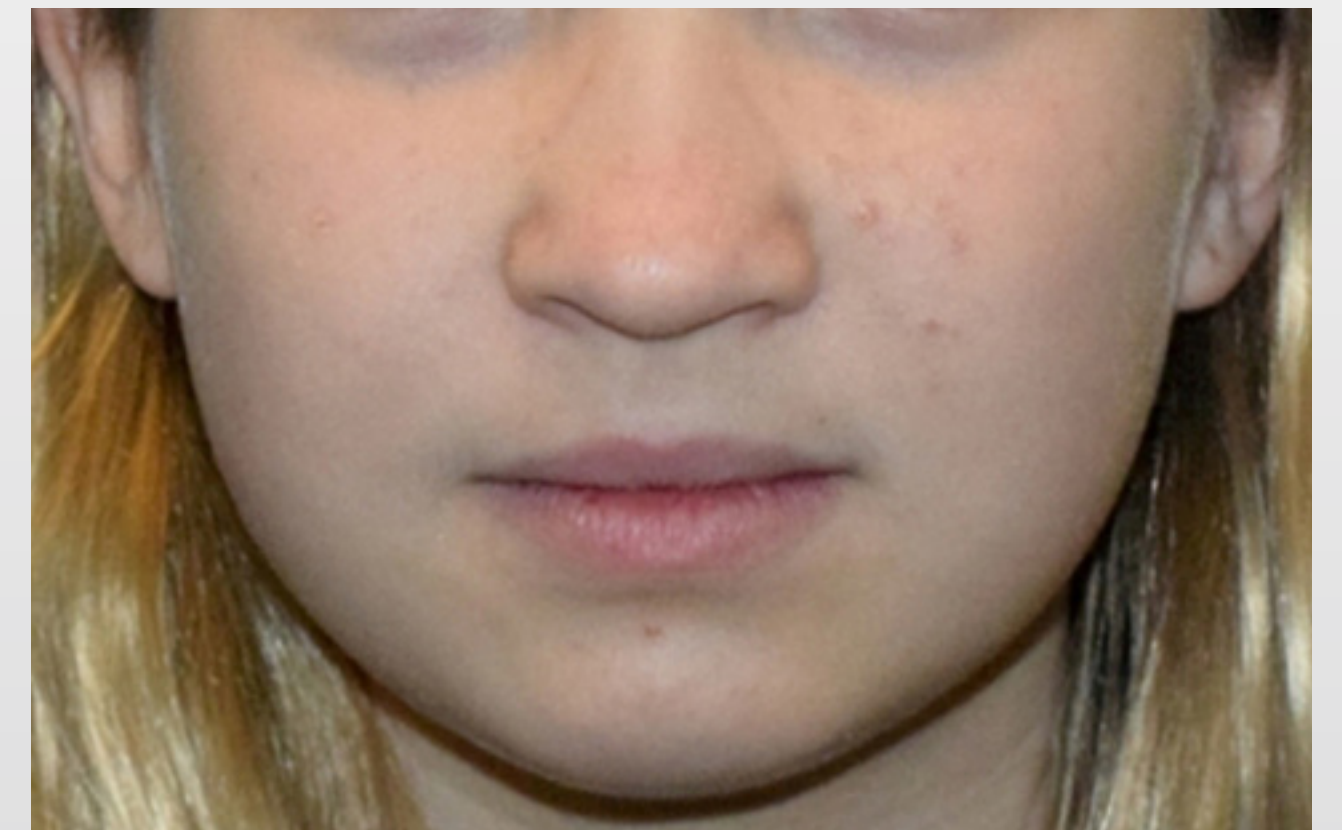

Face smiling



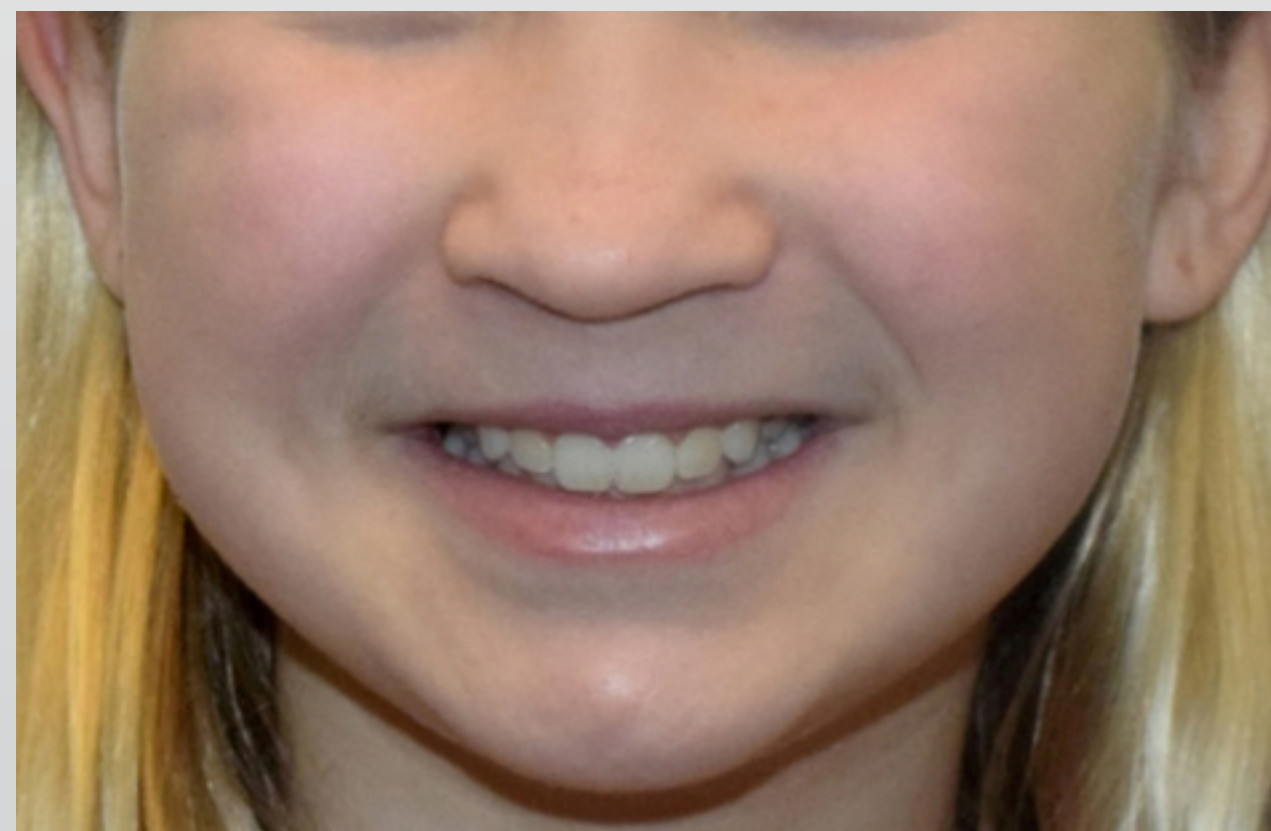

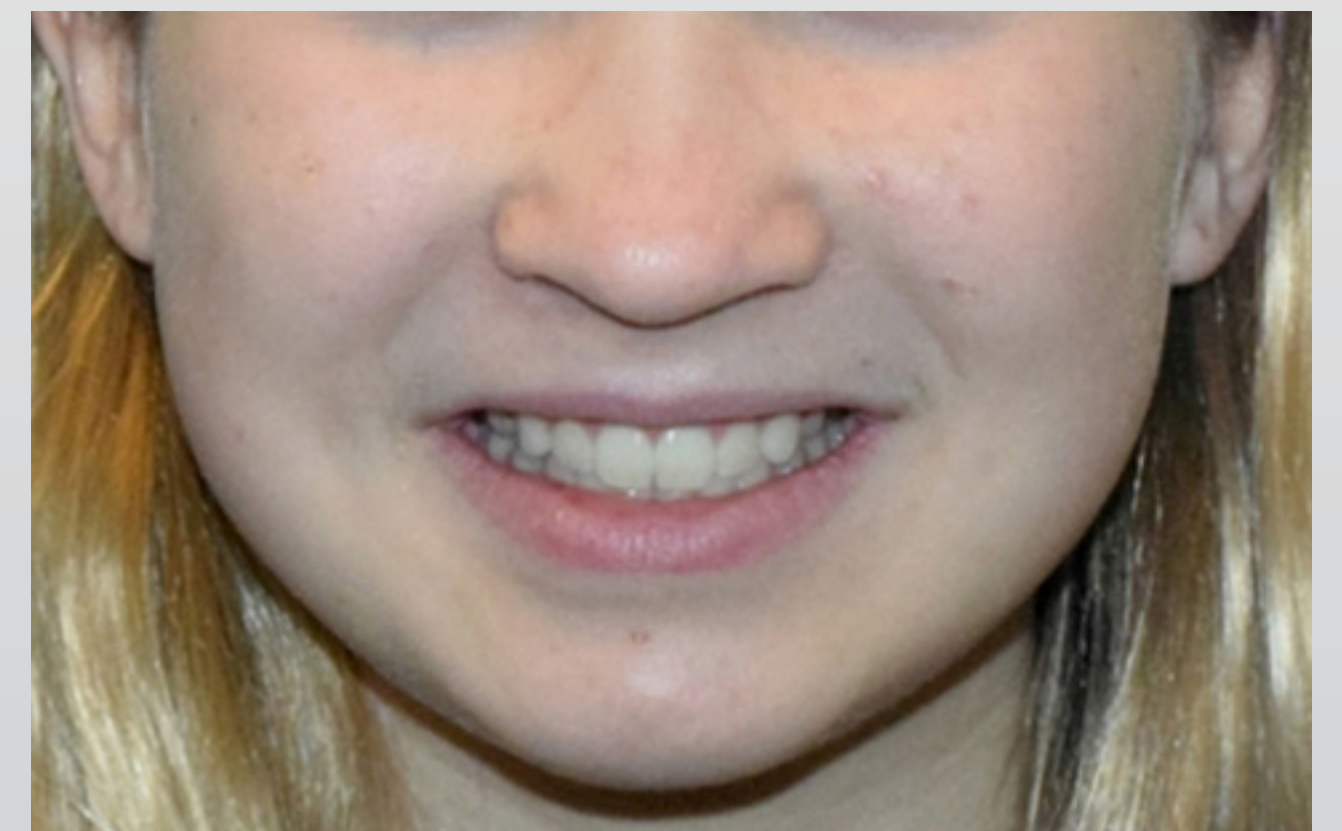

Initial

Final

**Occlusal –
maxillary**



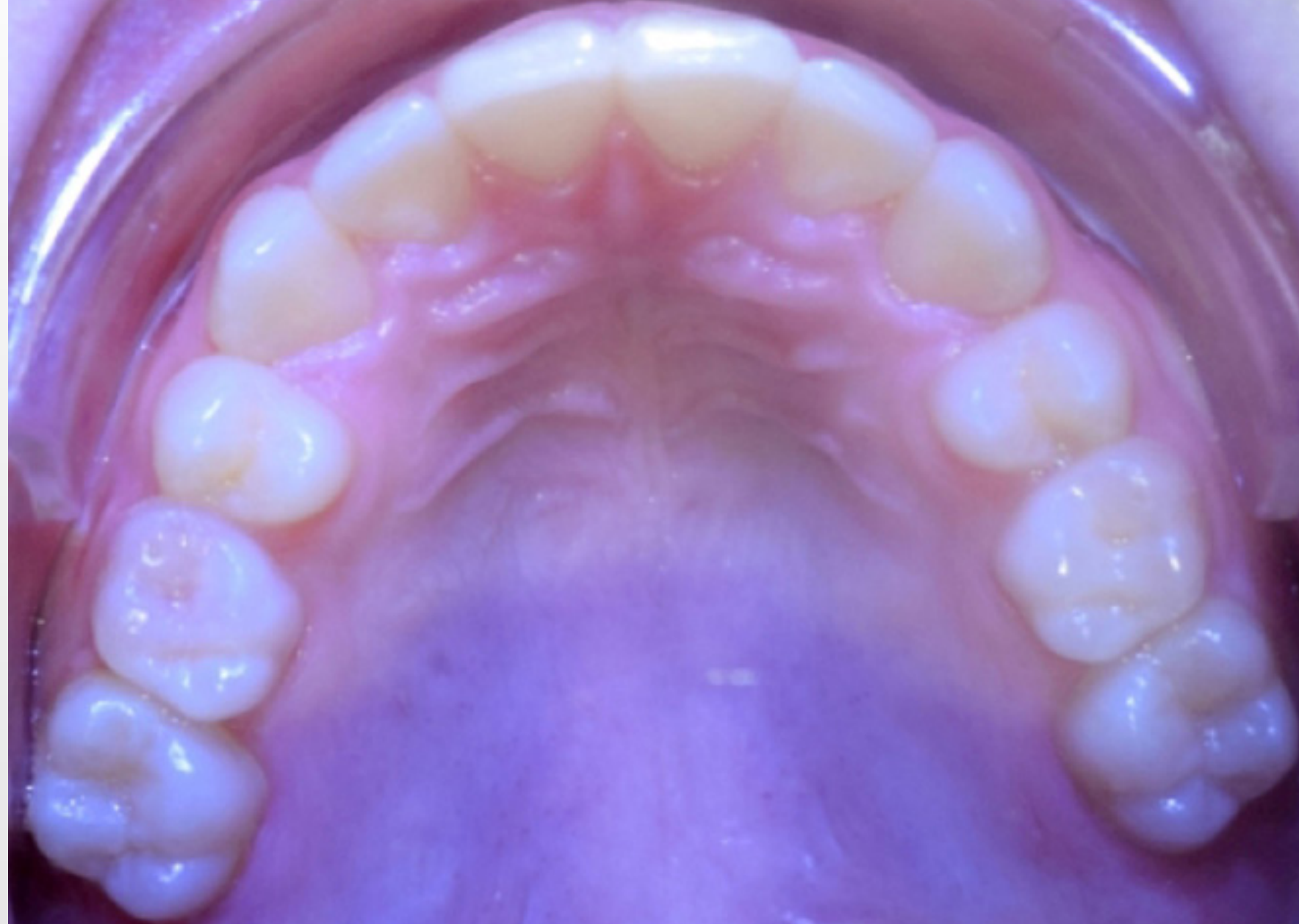

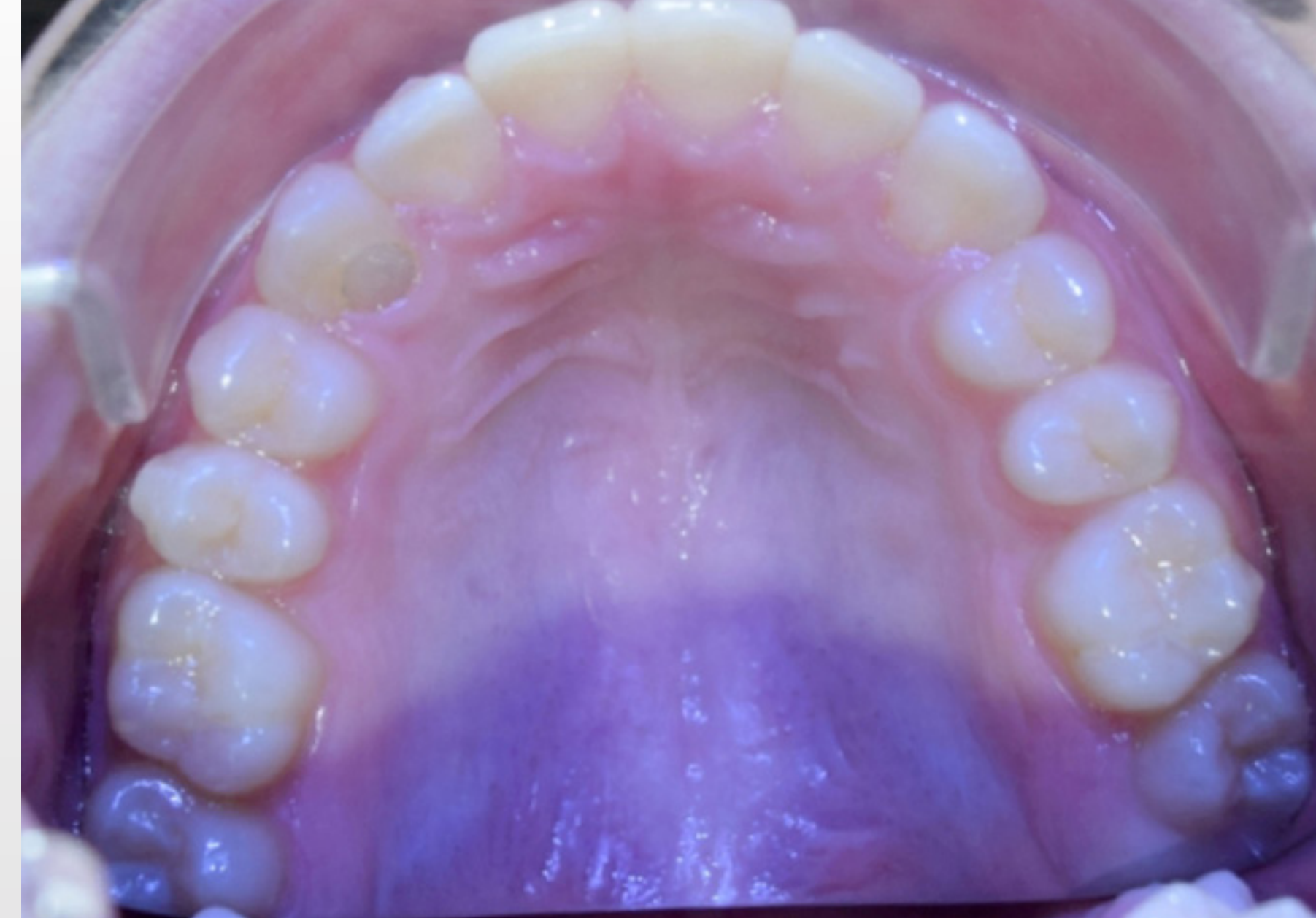

**Occlusal –
mandibular**



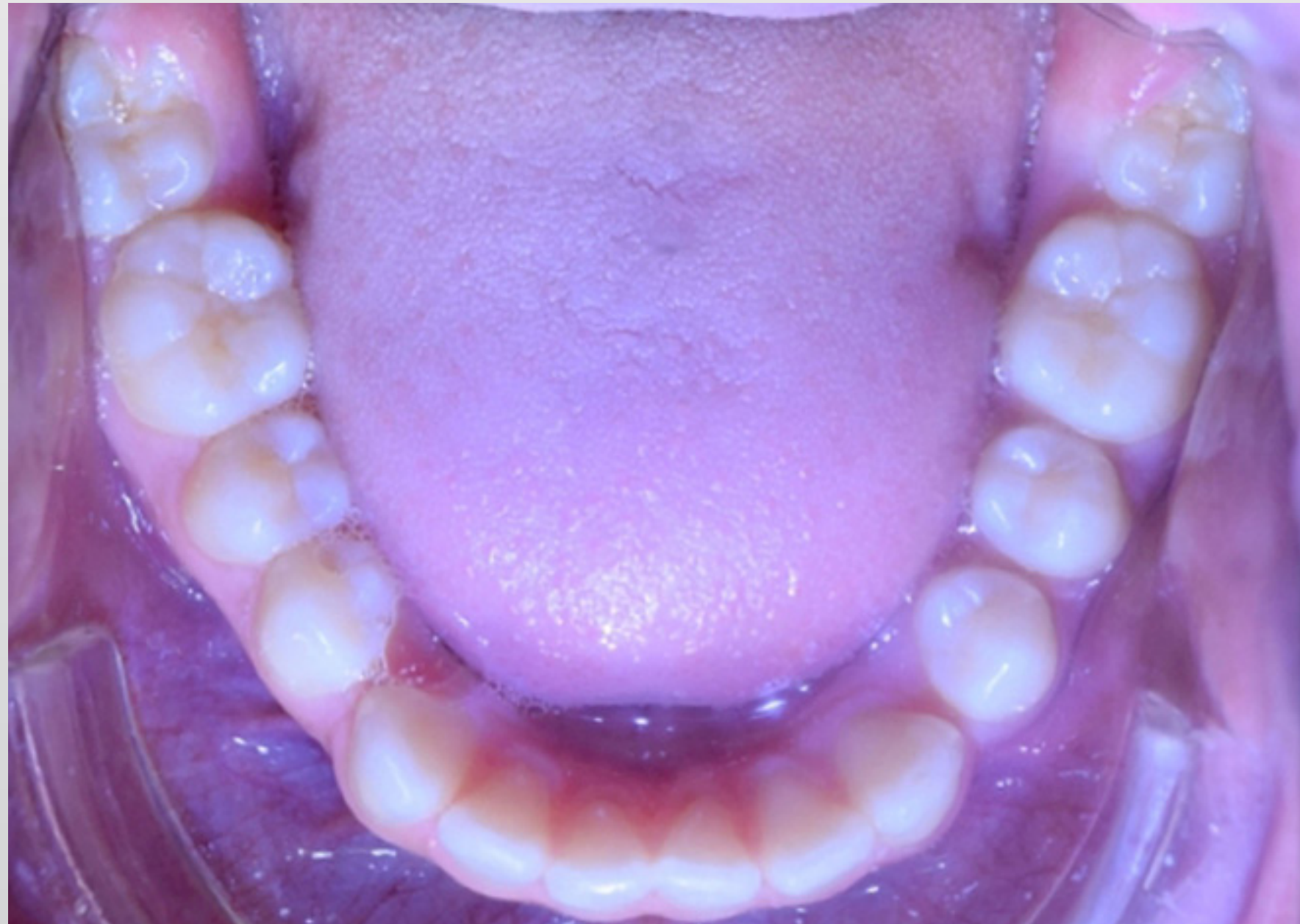

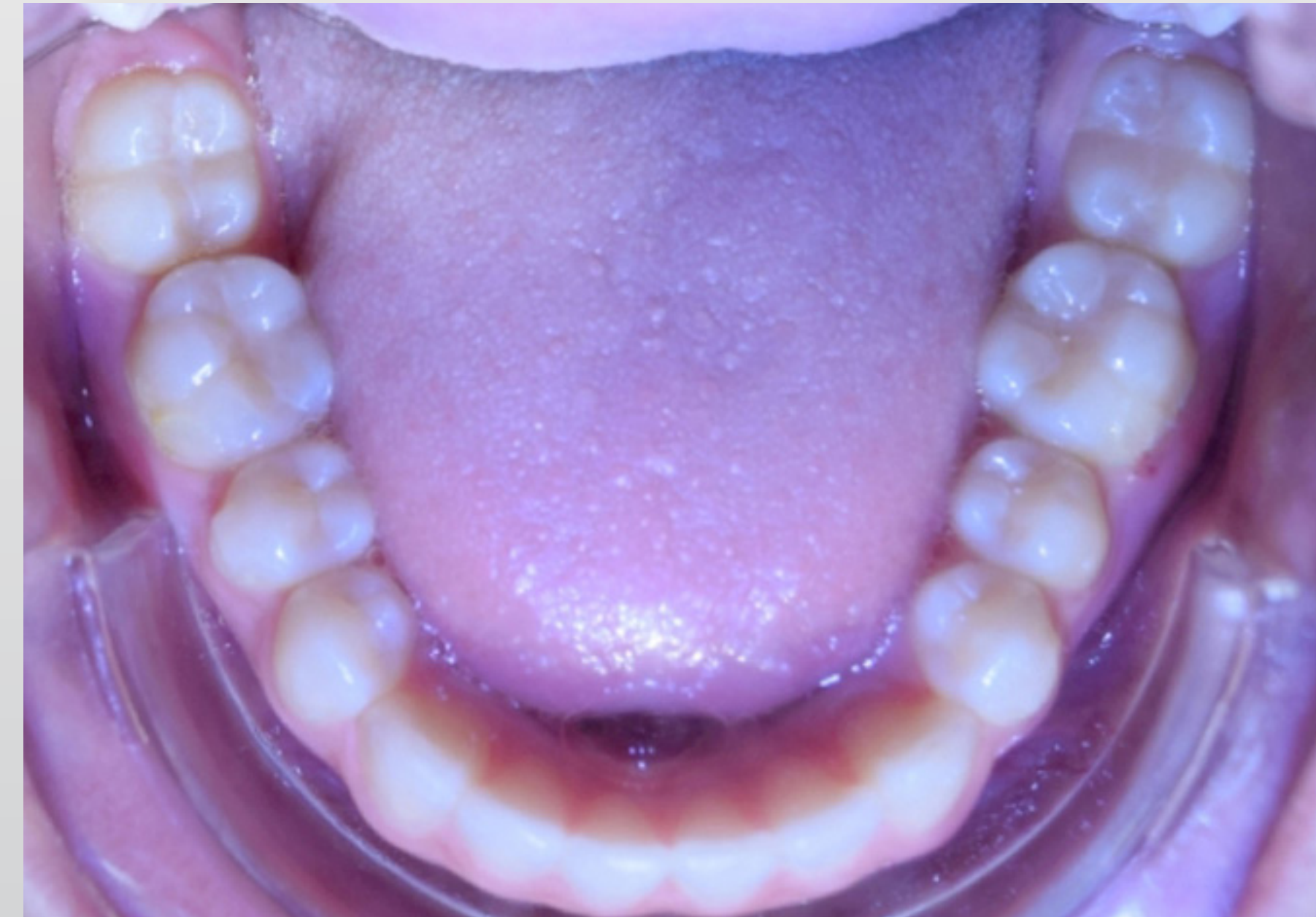

Initial

Final

**Retracted
buccal – right**



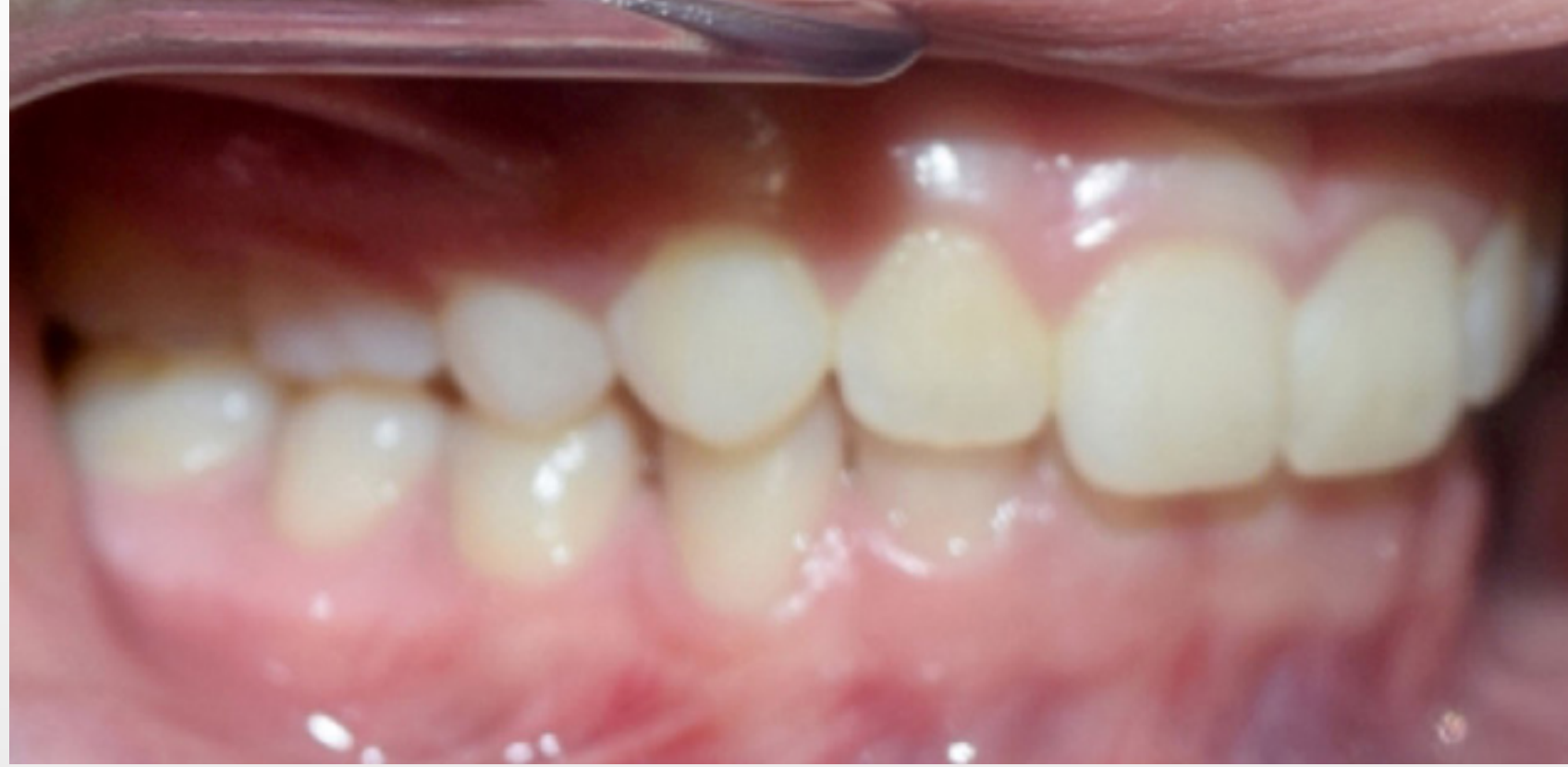

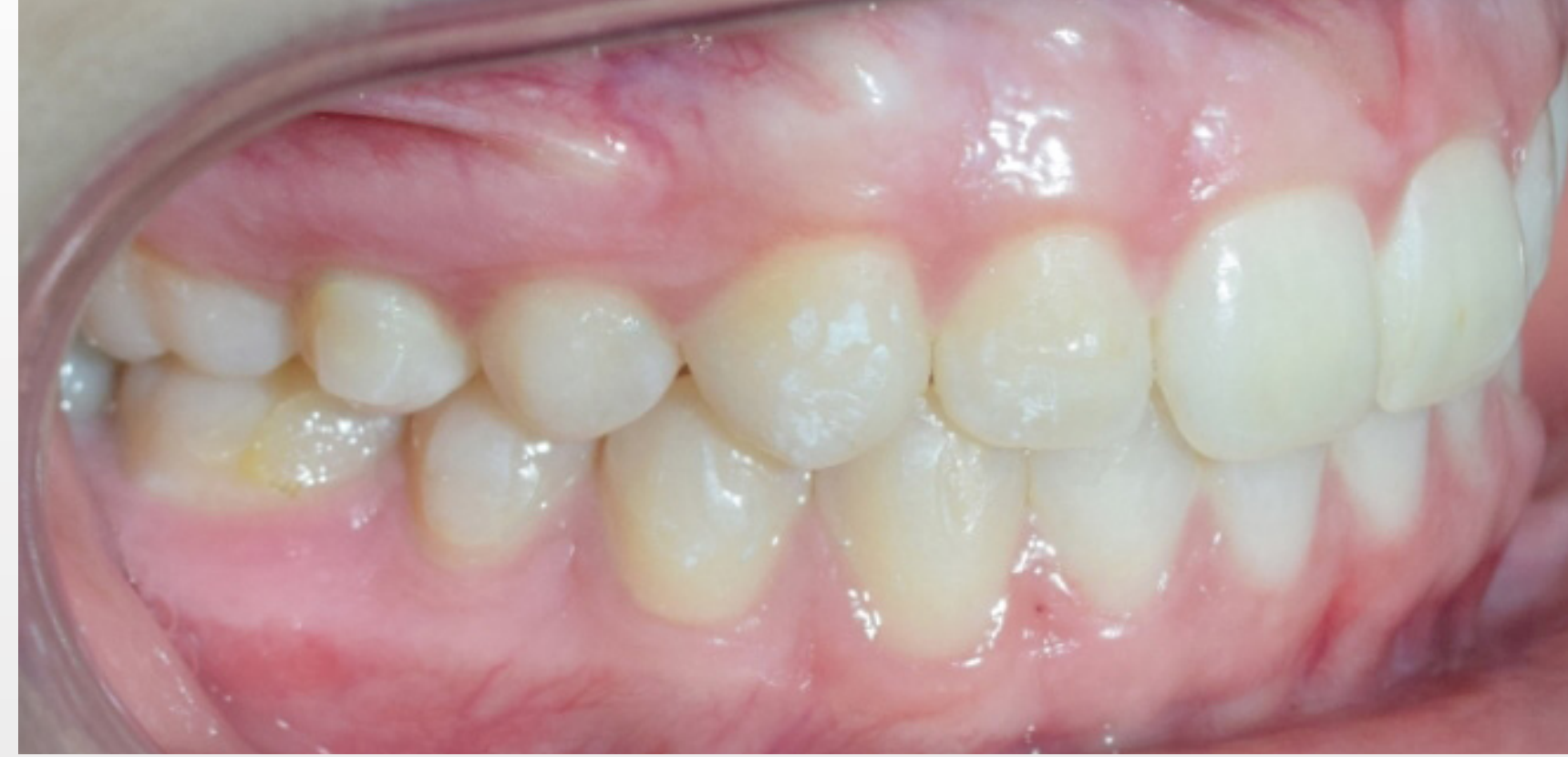

**Retracted
anterior biting**



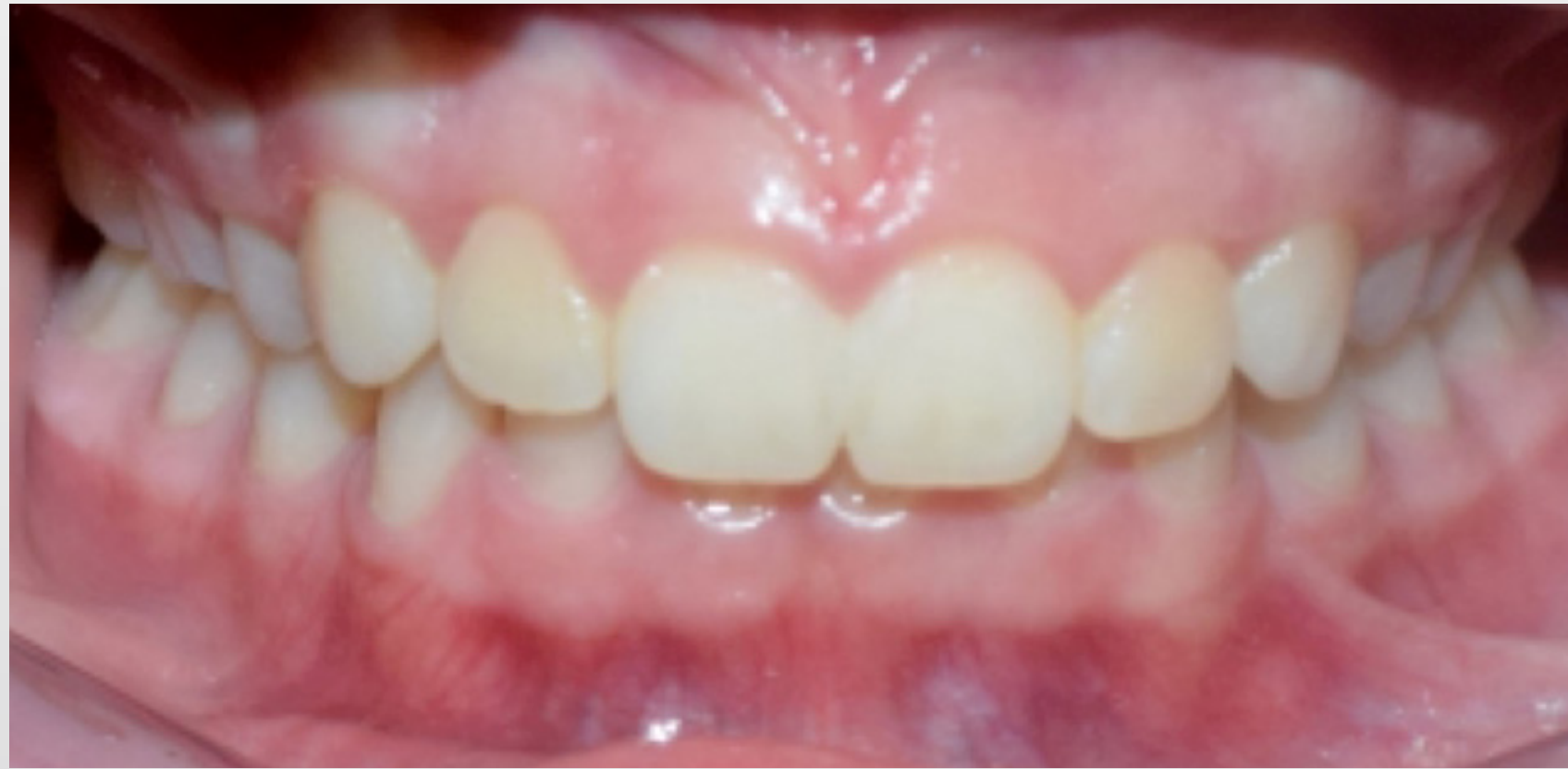

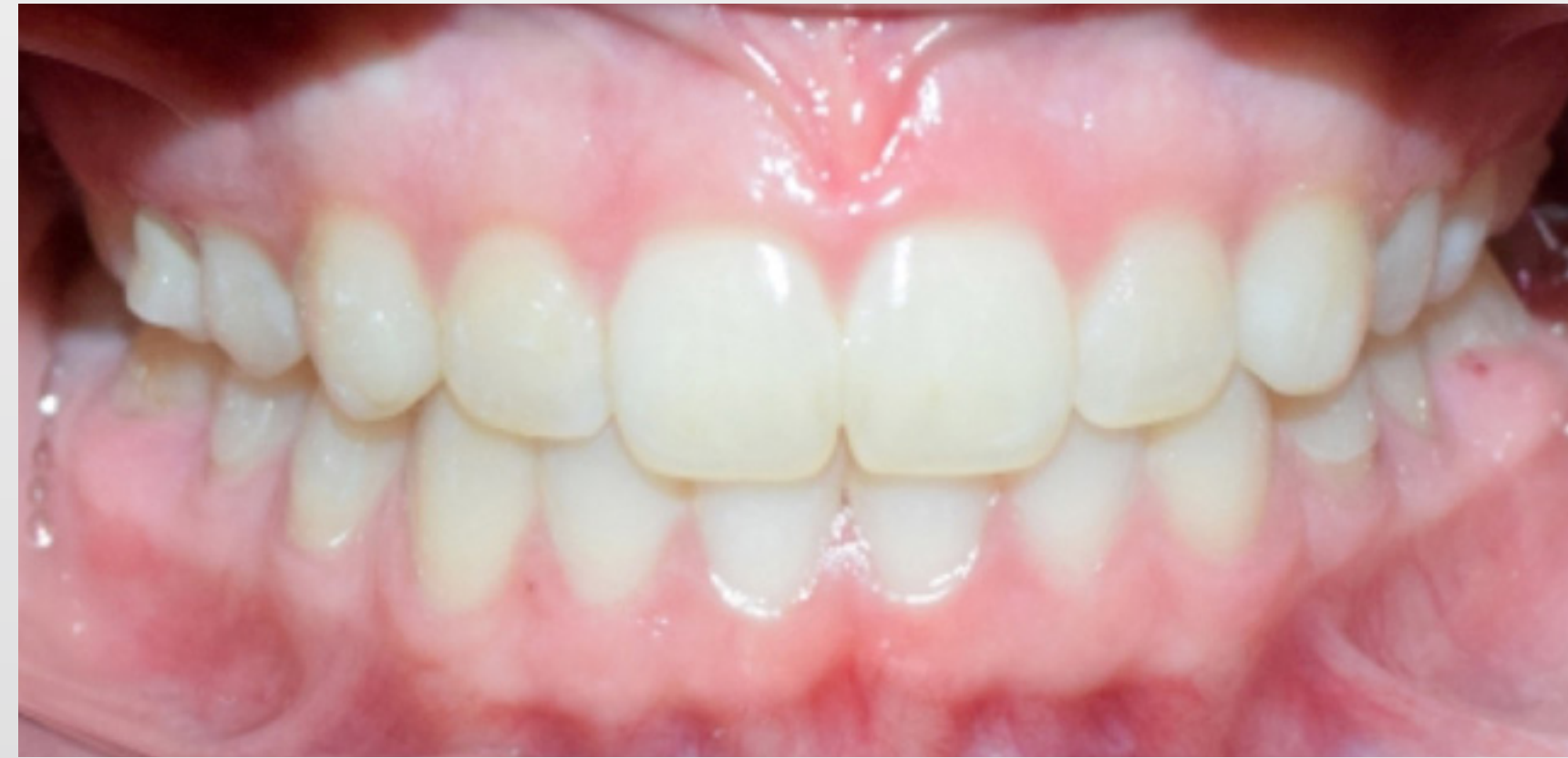

**Retracted
buccal – left**



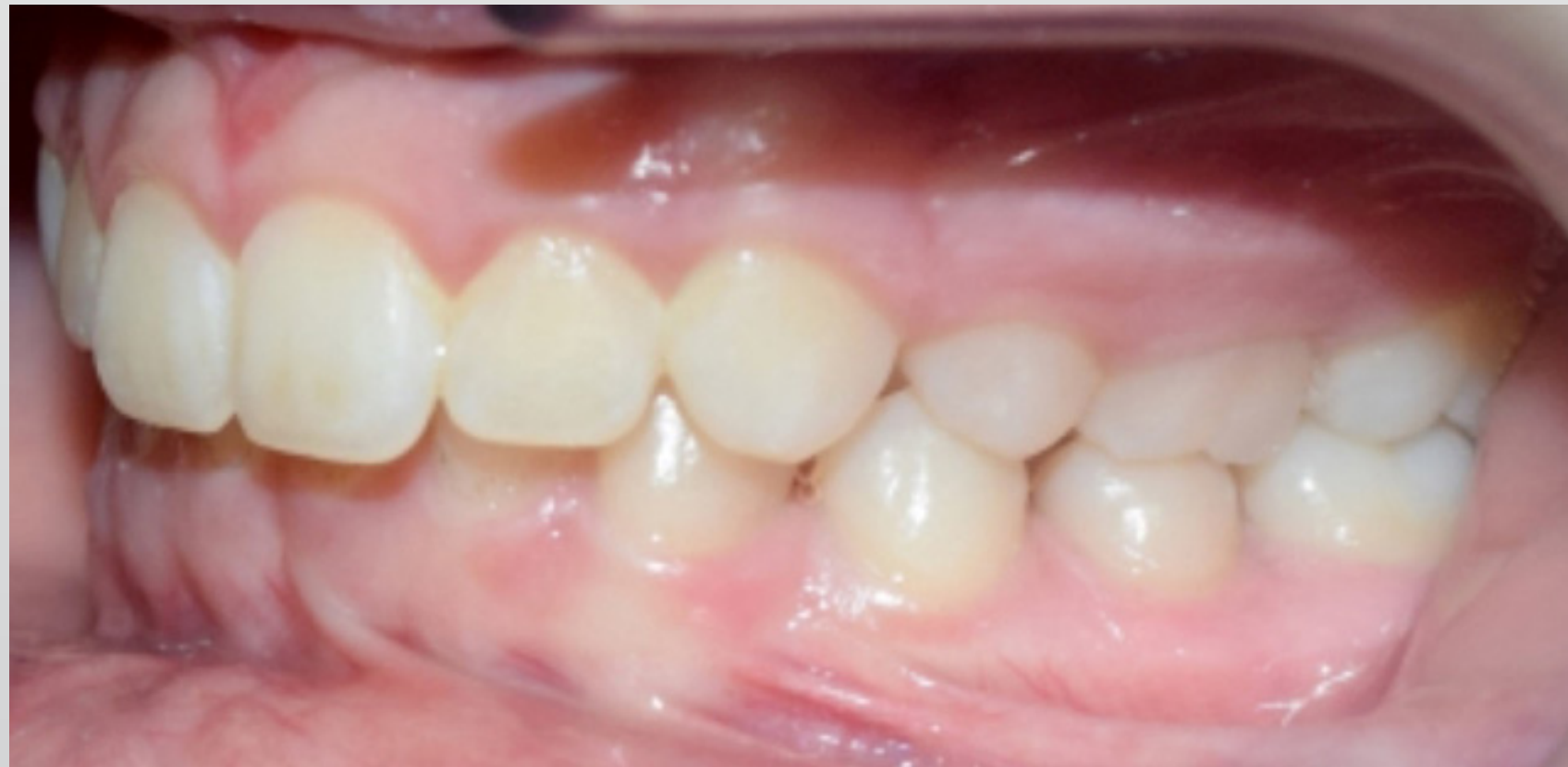

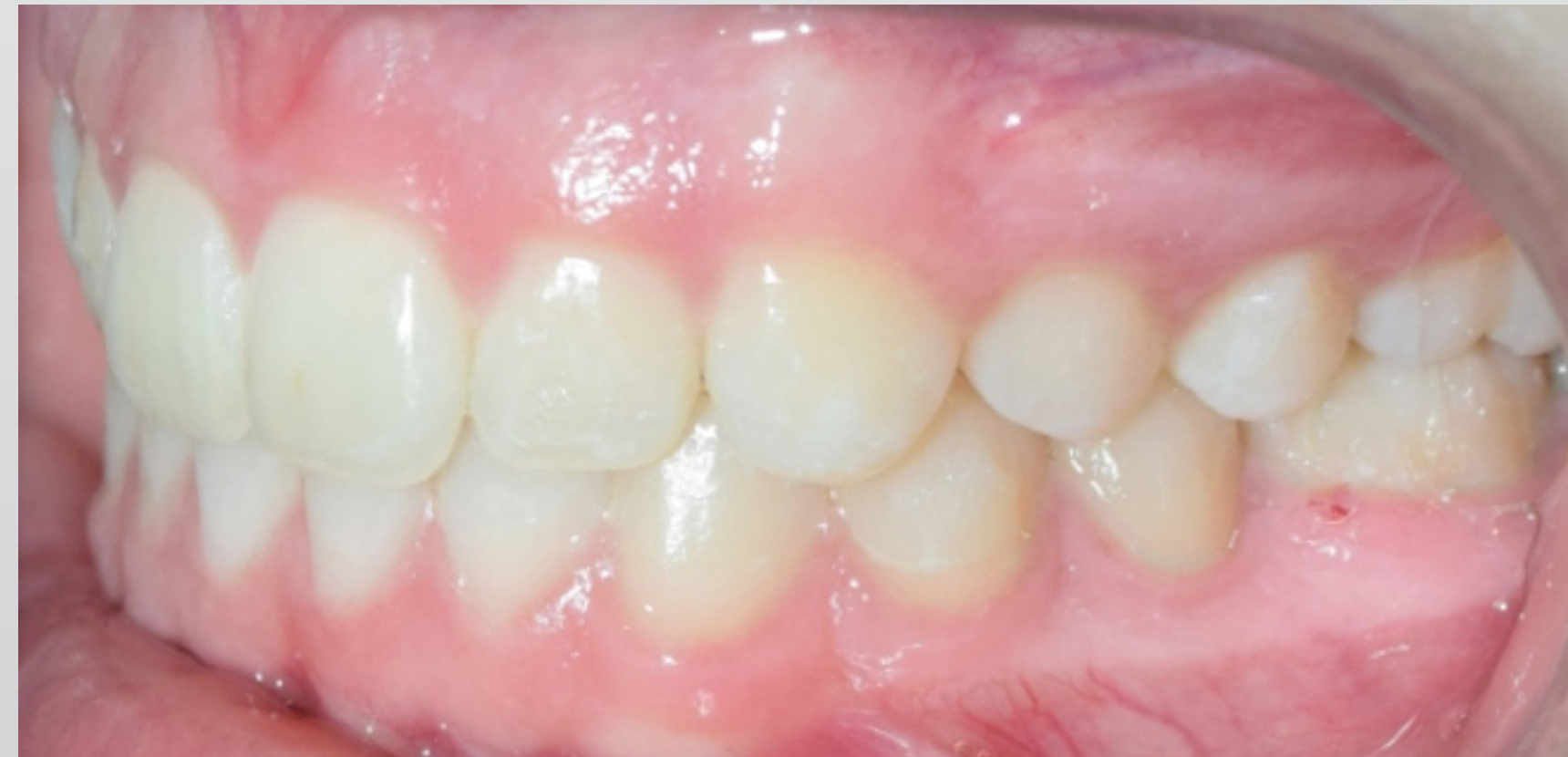

Panoramic radiograph

Initial



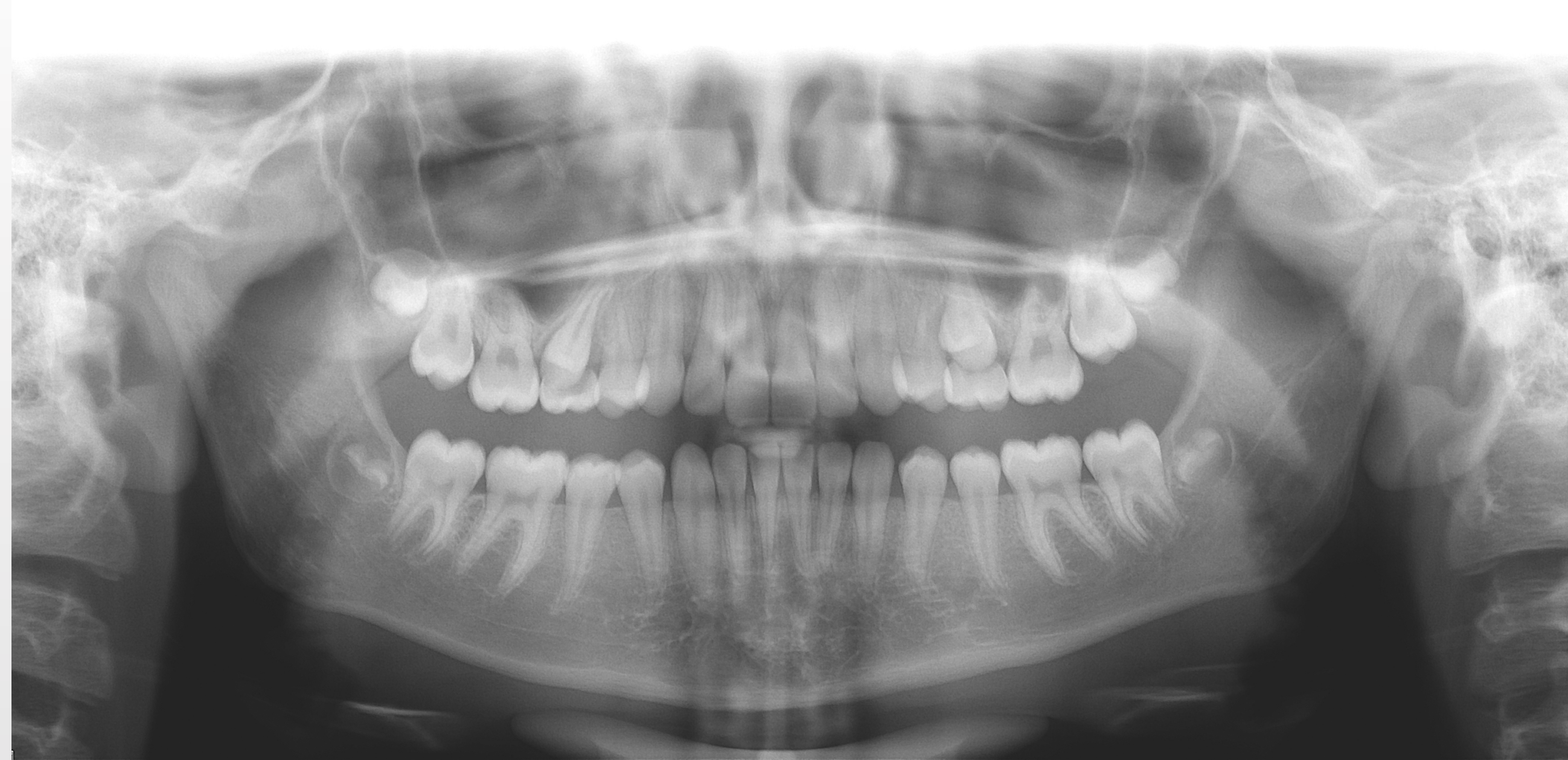

Final



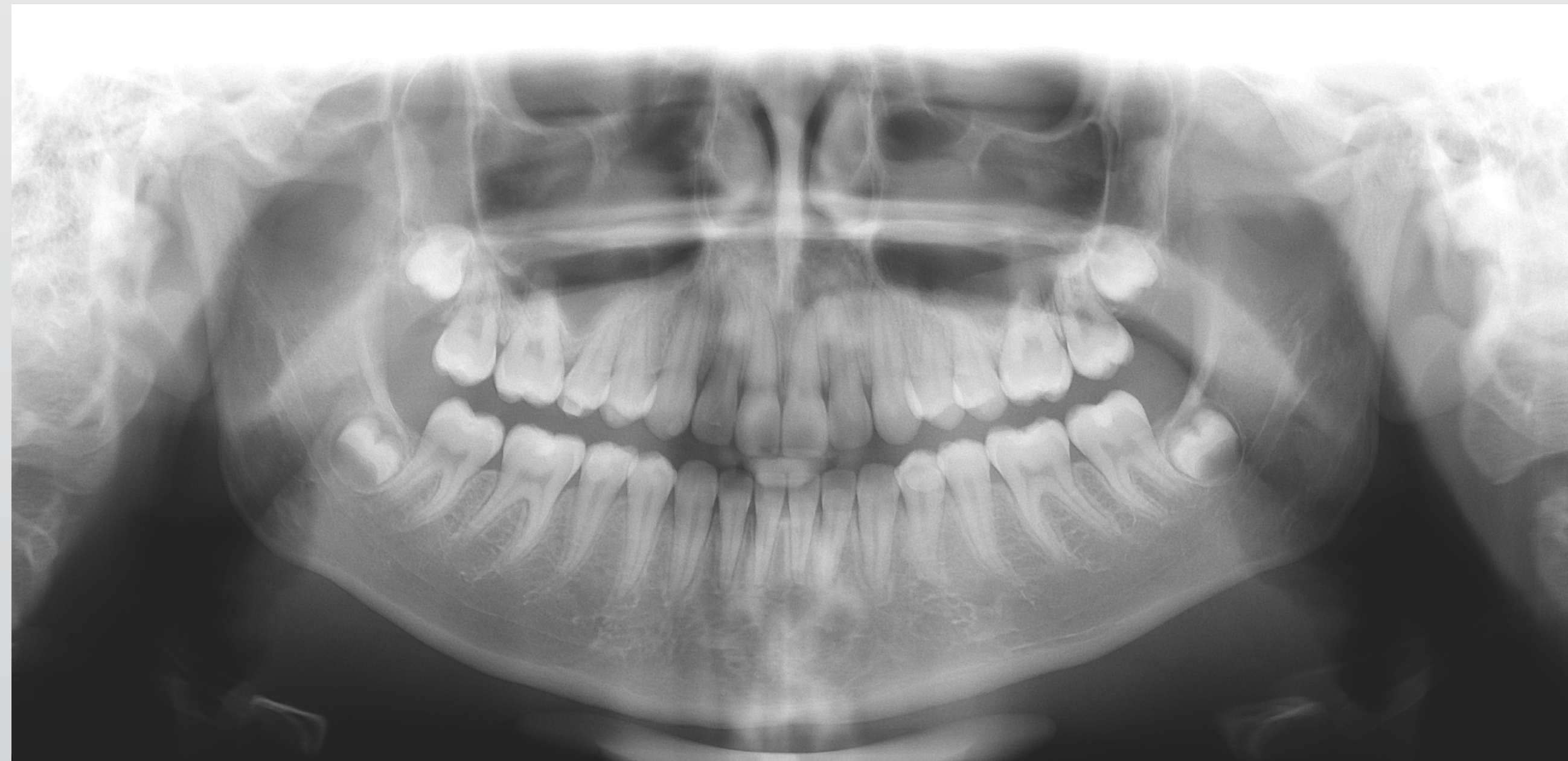

Tx Design Video

- Treatment Plan
- Attachment Strategy
- Key Movements
- Summary of Final Results

Best Fit Overlay

