

Case Study: 3M™ Clarity™ Aligners

Correction of an open bite.

Age: 38

Original malocclusion: Class I with a tendency of

Class III

Total number of aligners: 33 (dual arch)

Wear interval: Two weeks

Treatment time: 12 months

IPR: Total IPR Lower Arch = 1 mm

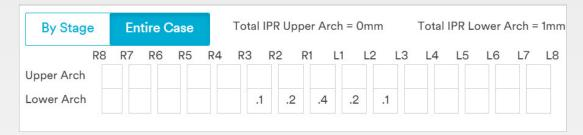

Case courtesy of: Dr. Adam Schulhof Oradell, NJ – USA

Initial

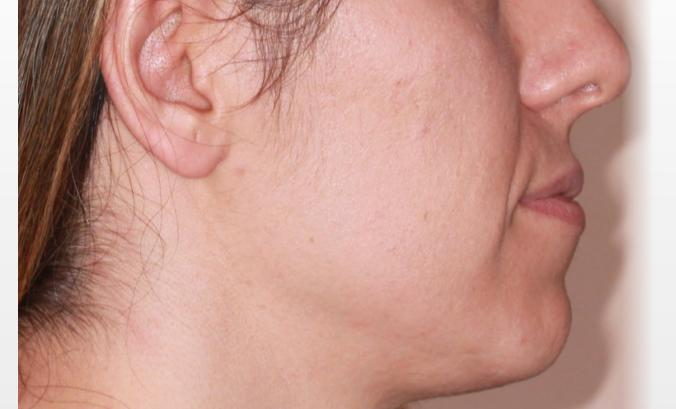

Final

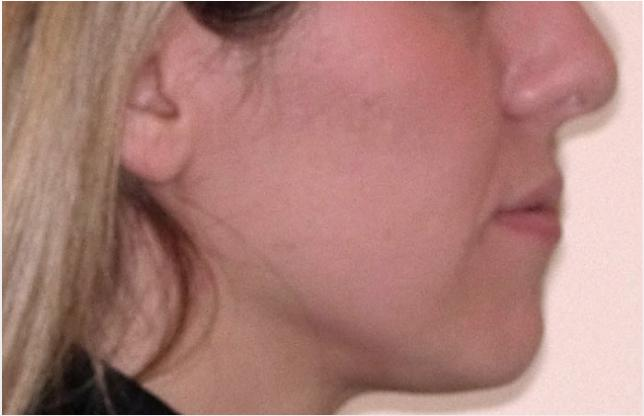

Face at rest

Profile at rest

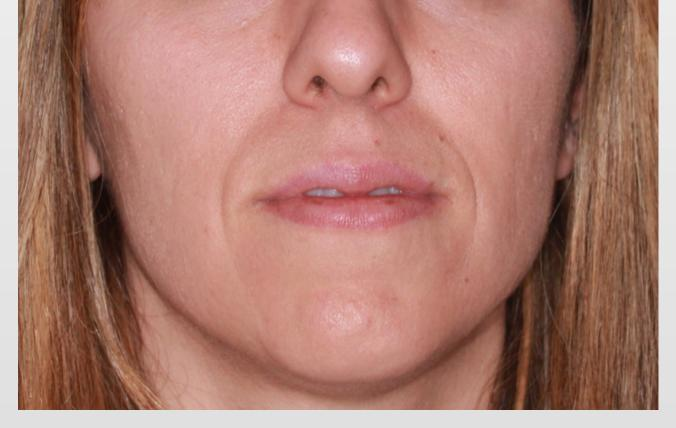

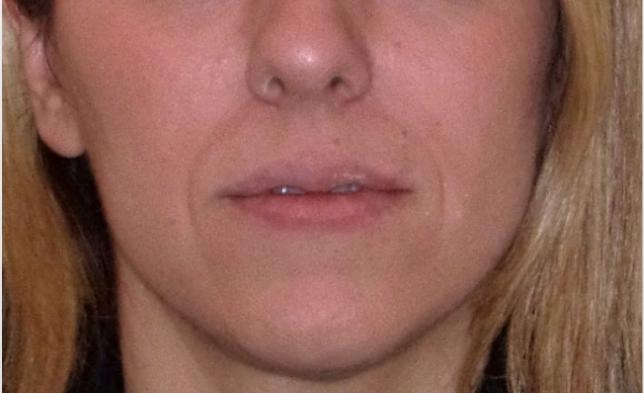

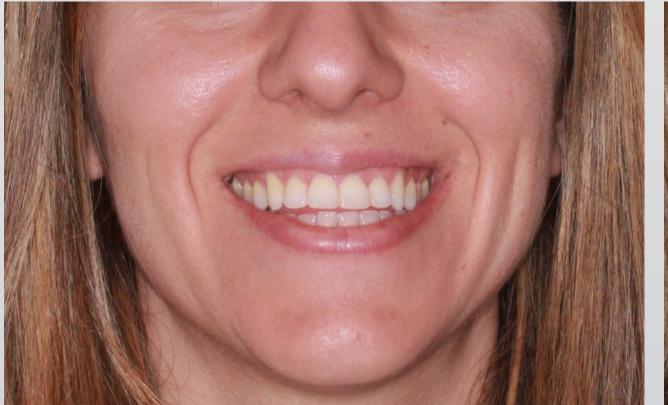

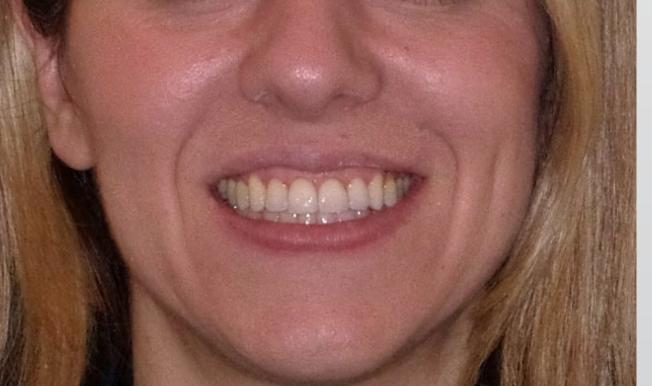

Face smiling

Initial Final

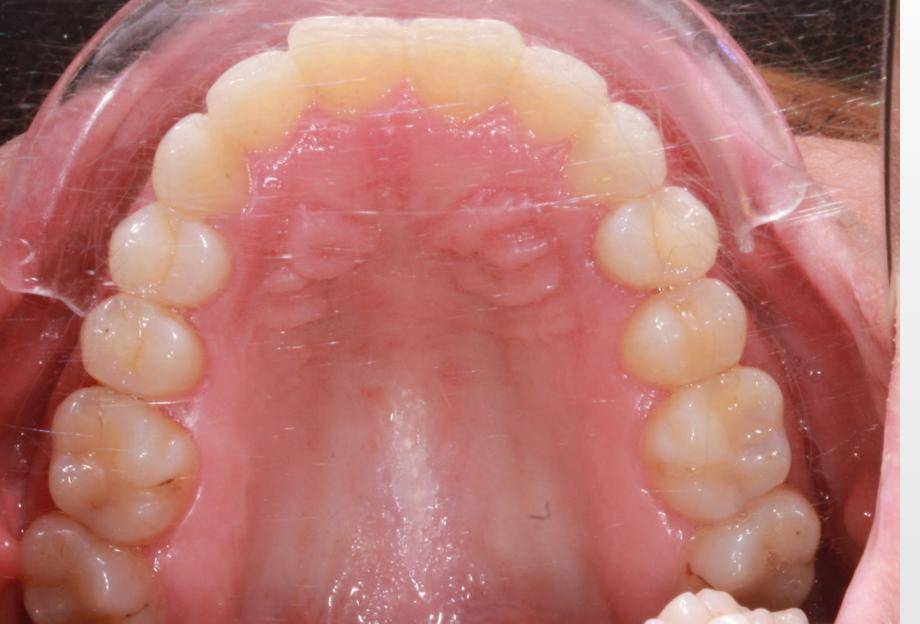

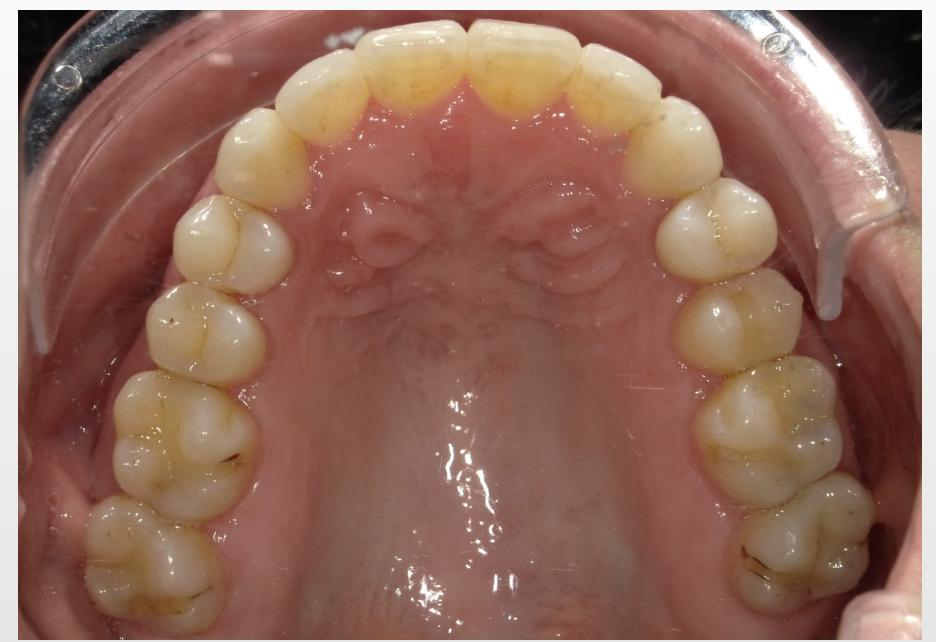

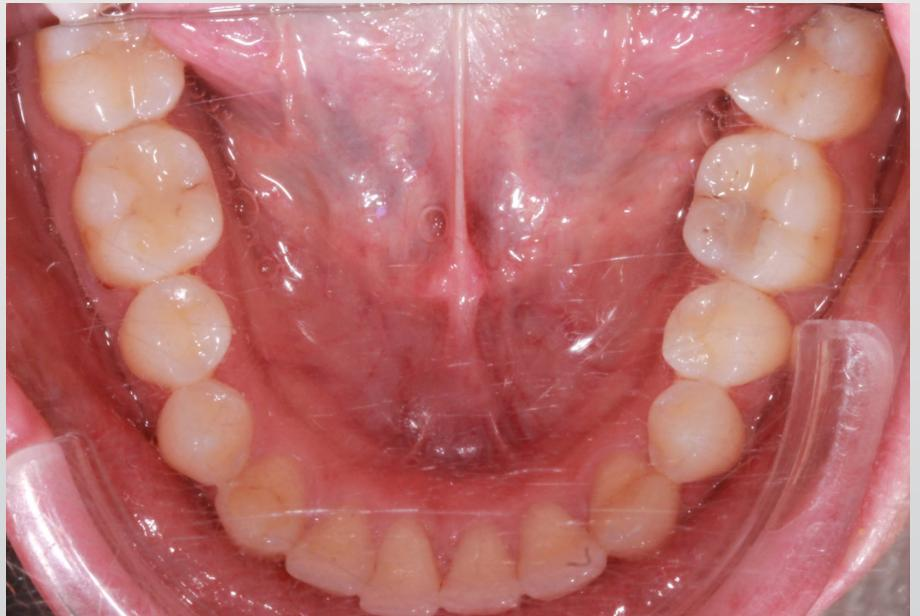

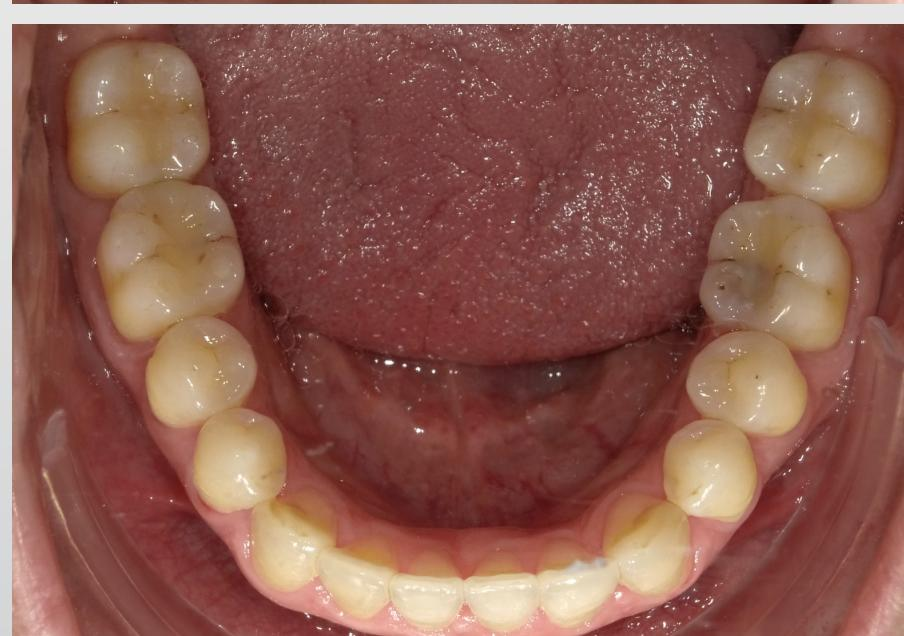

Occlusal – mandibular

Occlusal – maxillary

Initial Final Retracted buccal - right Retracted anterior biting Retracted buccal - left

Tx design Anterior open

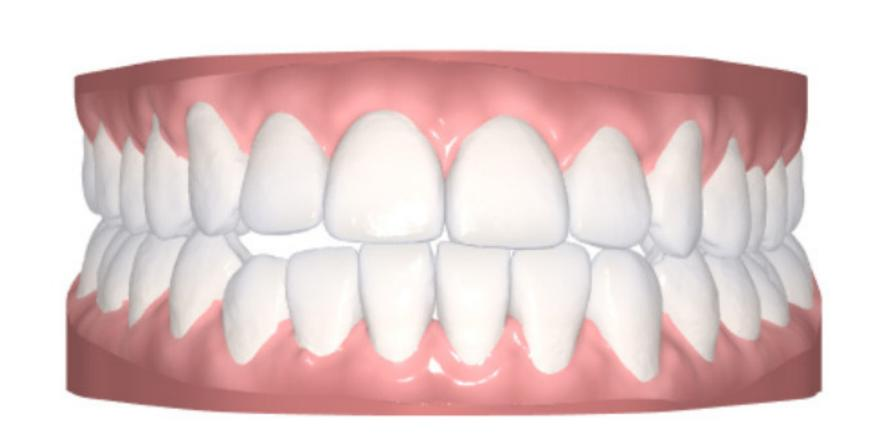

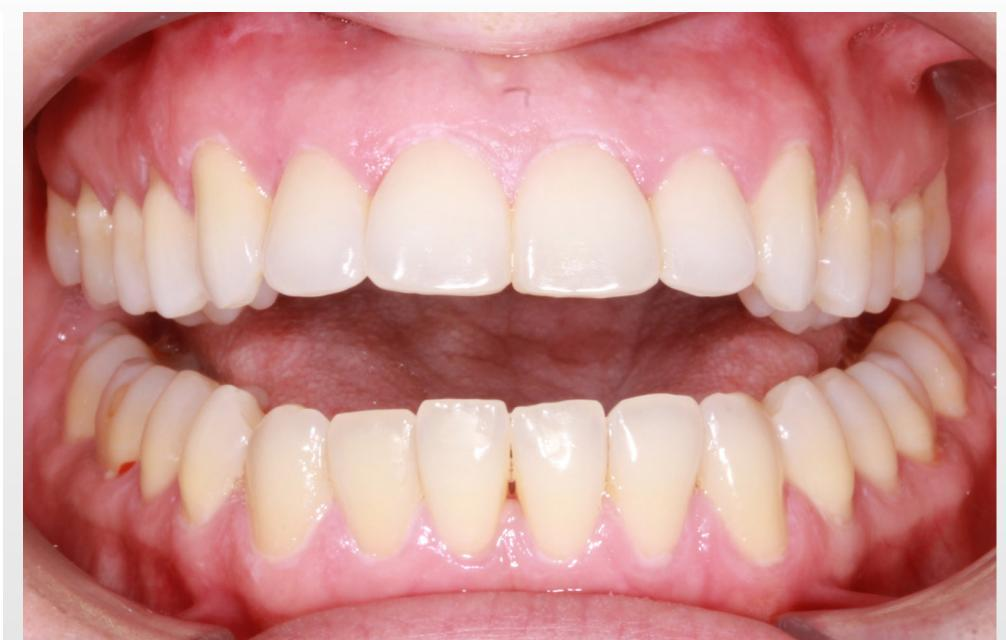

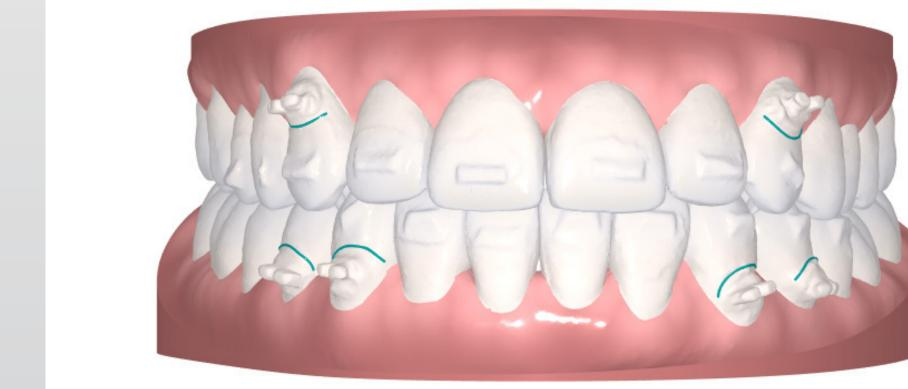

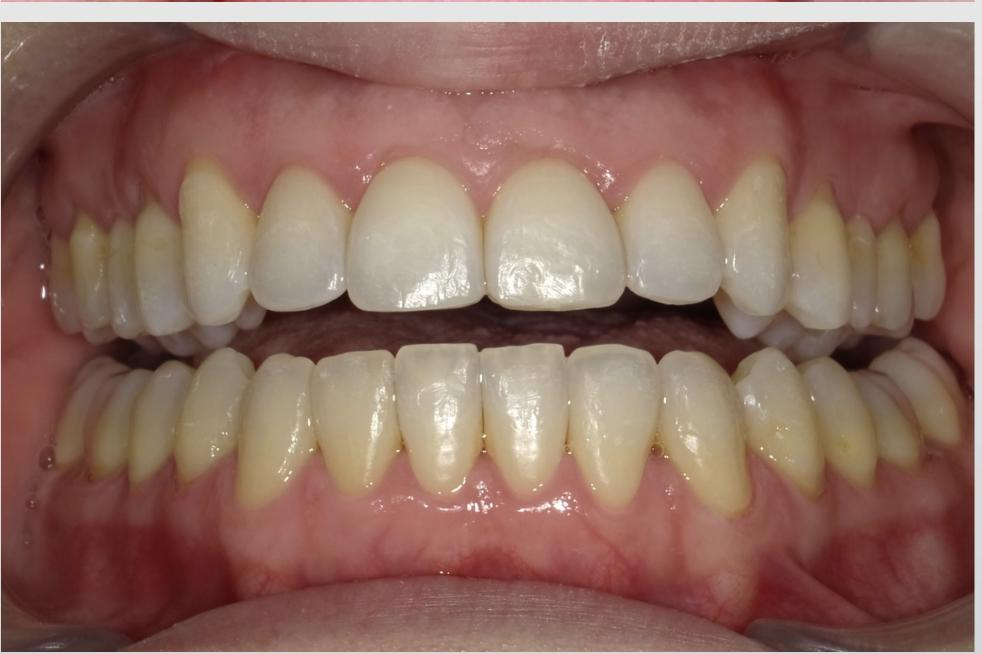

Final

Initial

