

Case Study: 3M[™] Clarity[™] Aligners

Correction of anterior crossbite.

Age: 27

Original malocclusion: Class I molar relationship with right anterior crossbite

Total number of aligners: 34 (dual arch)

Wear interval: Weekly

Treatment time: 12 months

Face at rest

Profile at rest

Face smiling

Case courtesy of:

Dr. Adam Schulhof Oradell, NJ – USA

Initial

Final

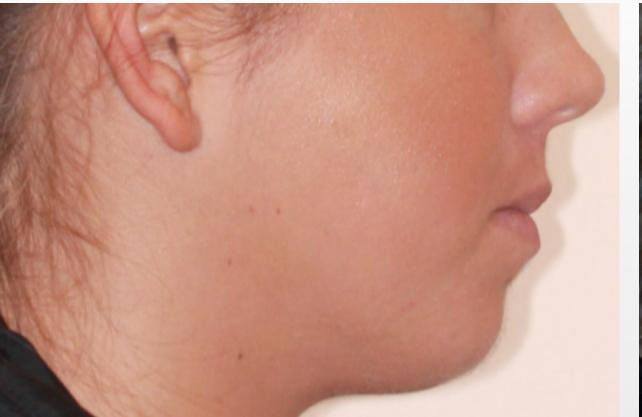

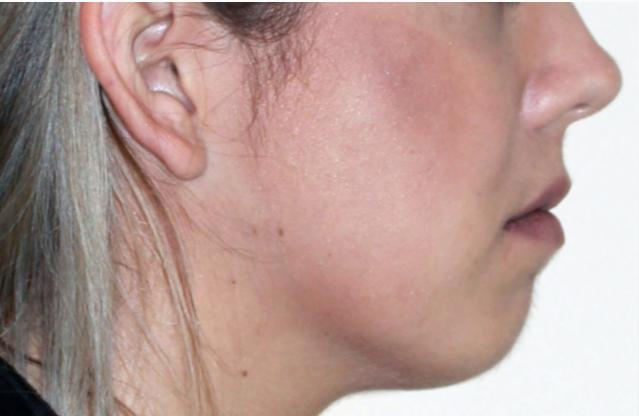

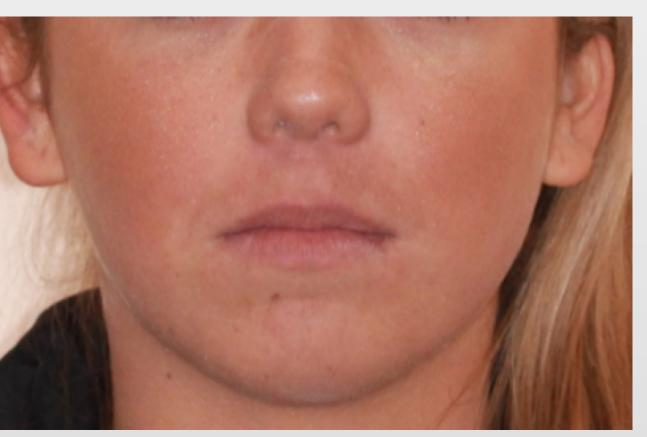



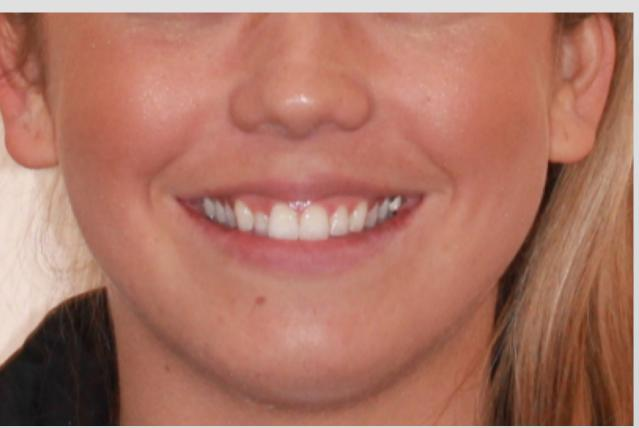

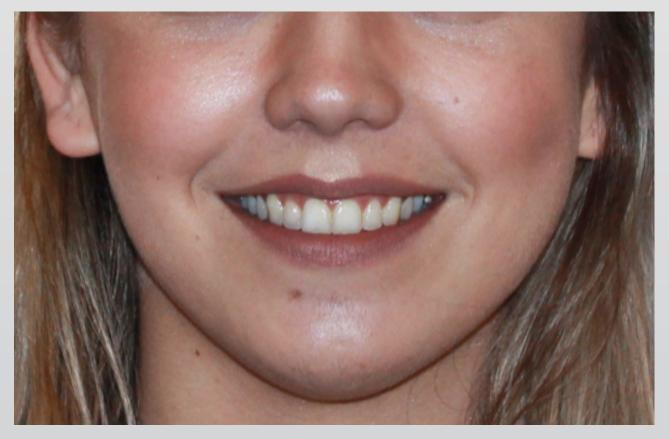

Initial

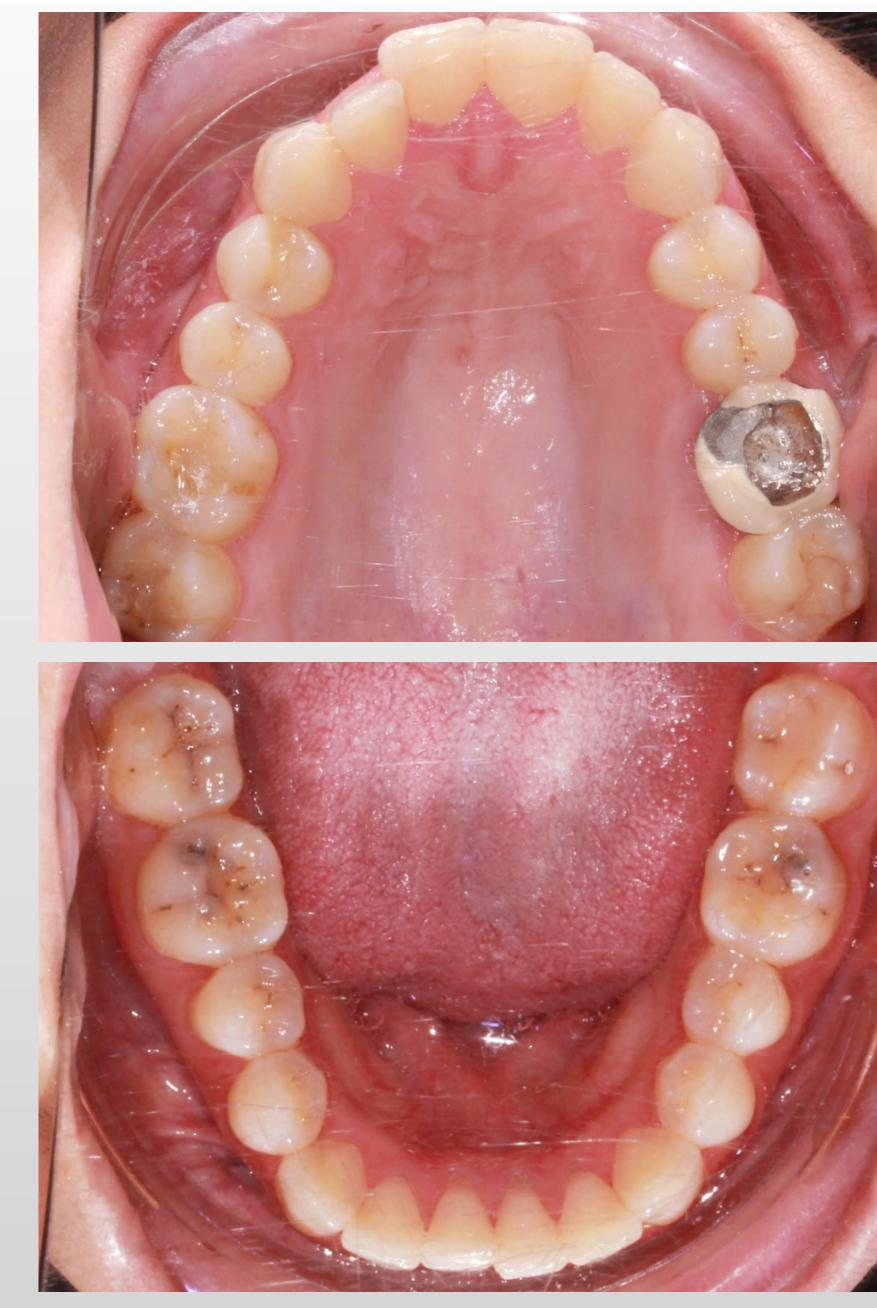

Occlusal – maxillary

Occlusal – mandibular

Final

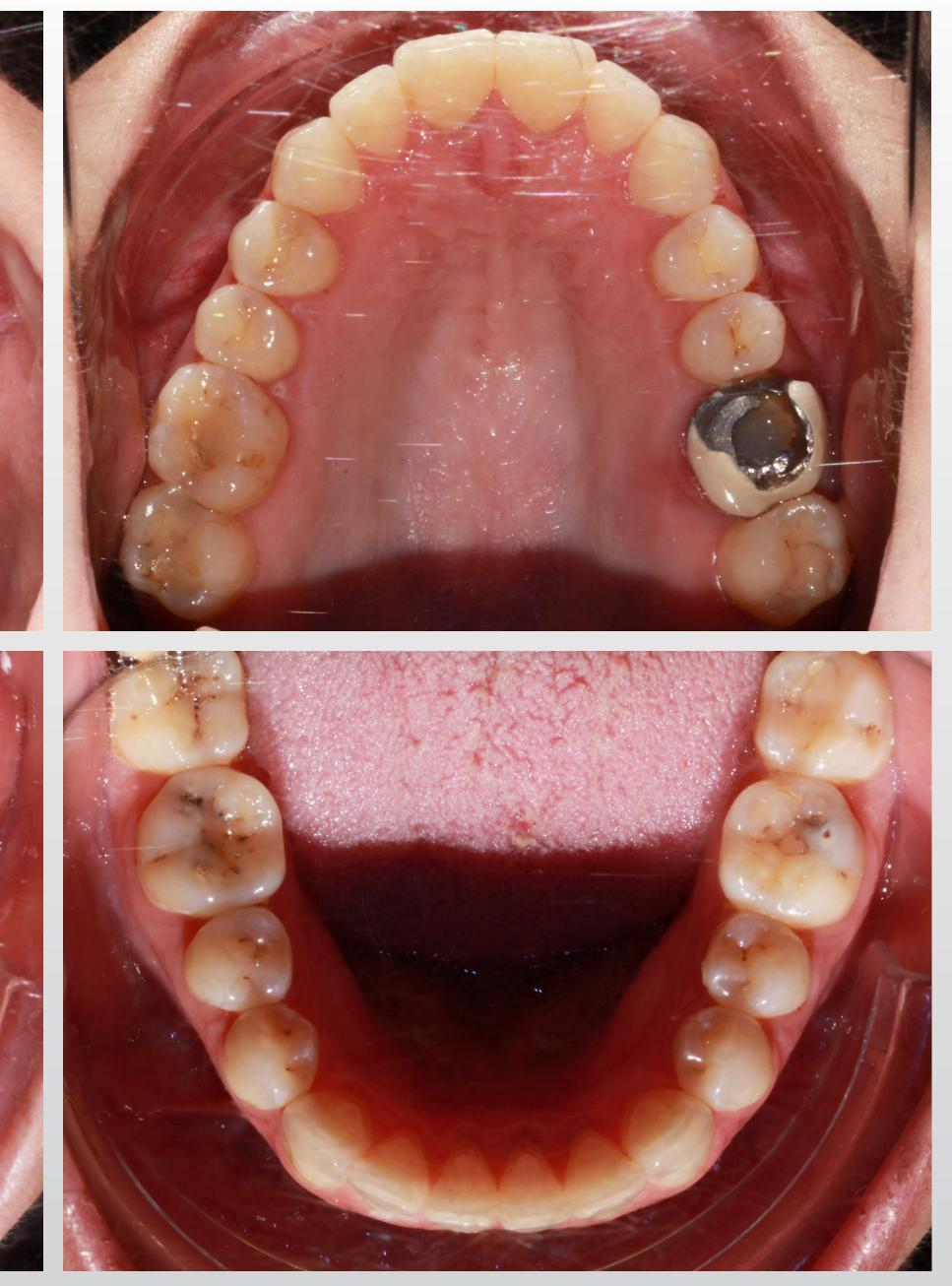

Initial

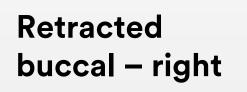

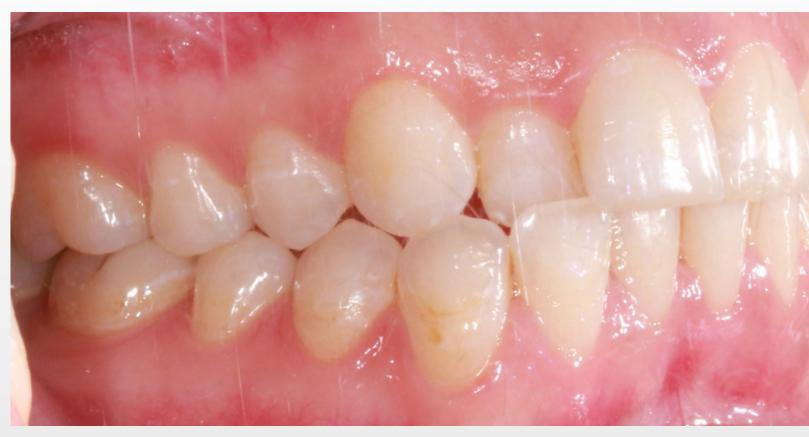

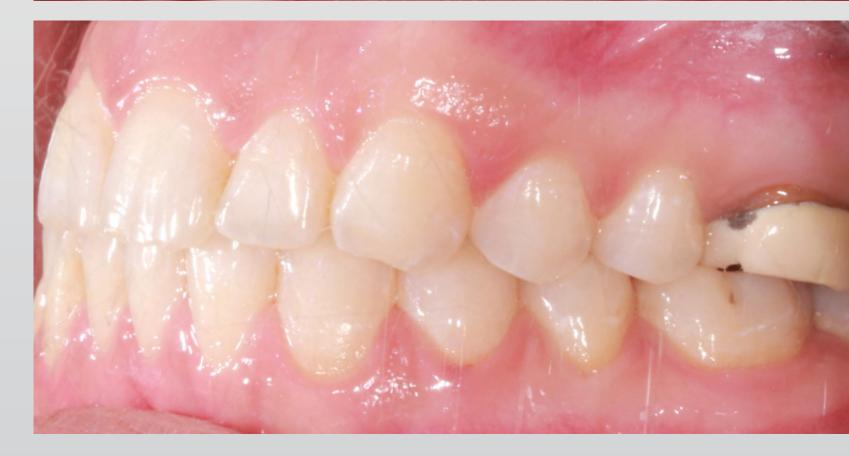

Retracted anterior biting

Retracted buccal – left

Final

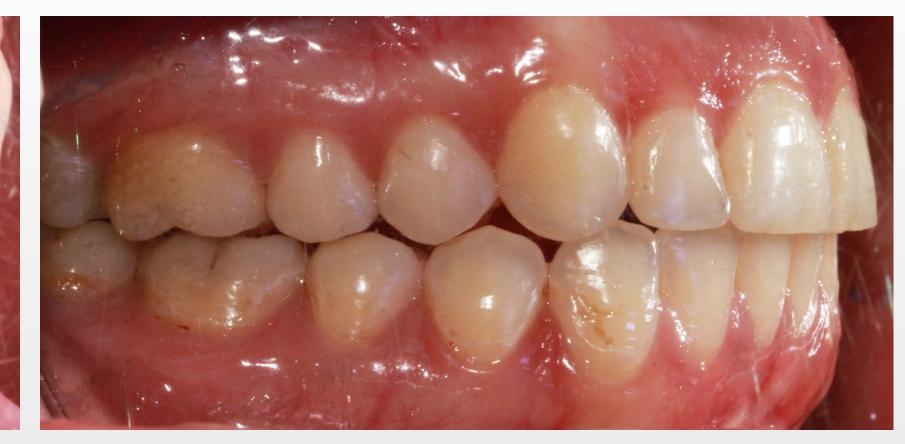

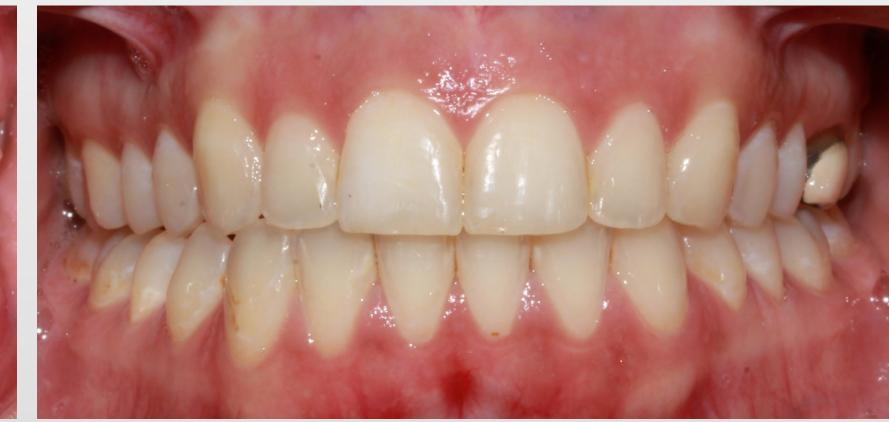

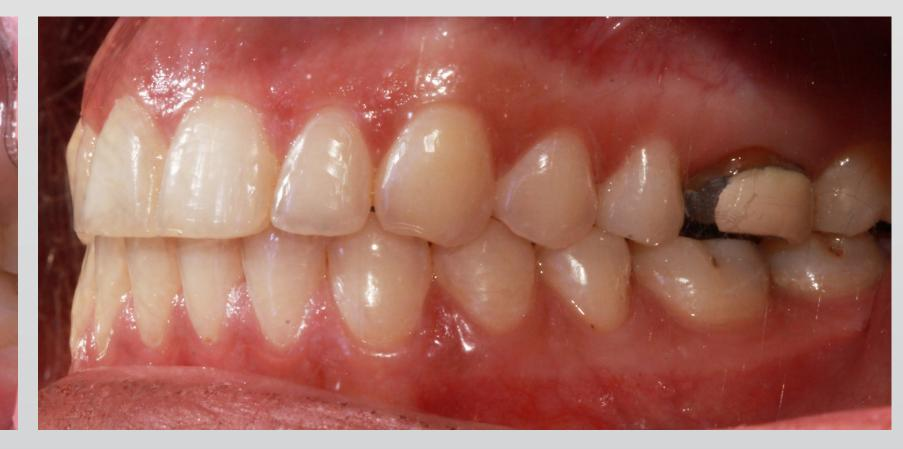

Initial

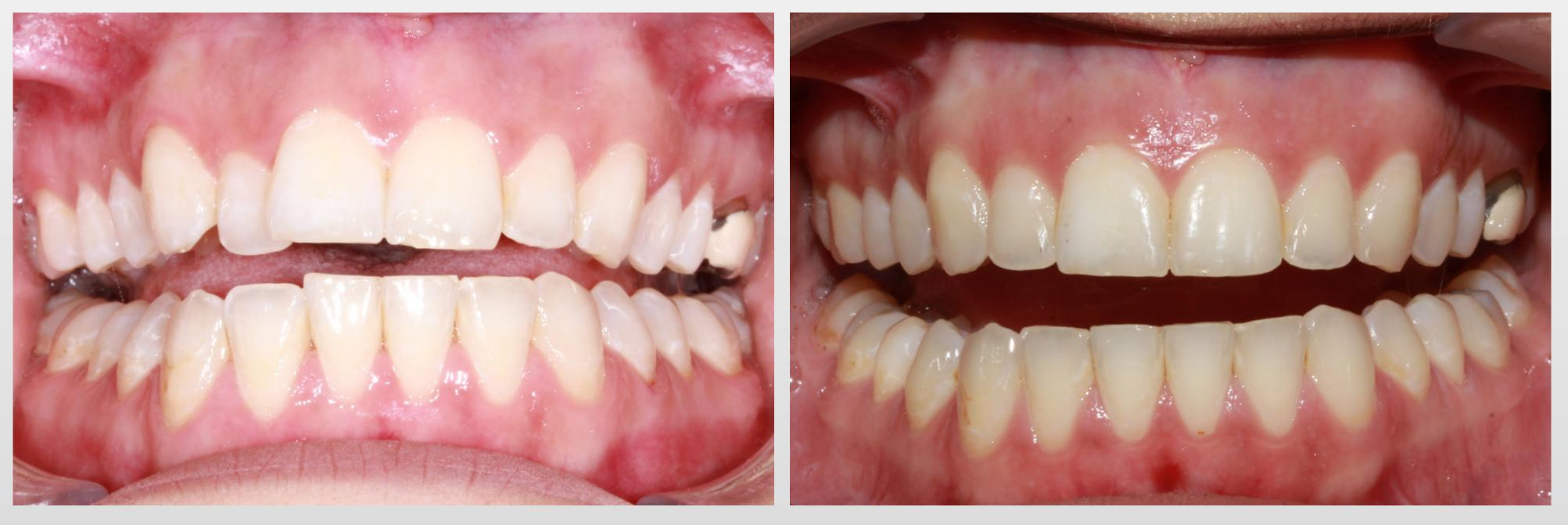

Anterior open

Final

