

Case Study: 3M™ Clarity™ Aligners

Adult aligner treatment of severe crowding.

Age: 61

Total number of aligners: 42 (dual arch)

Wear interval: Weekly

Treatment time: 14 months

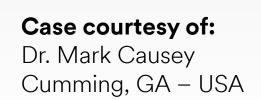

Initial Final

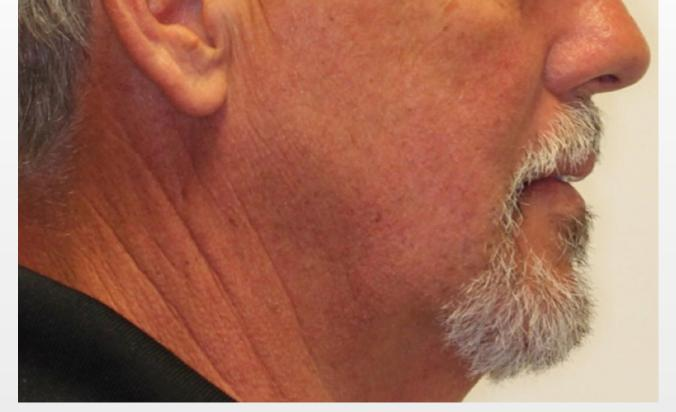

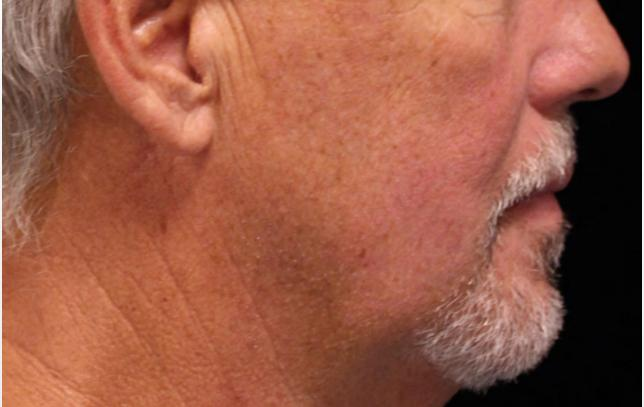

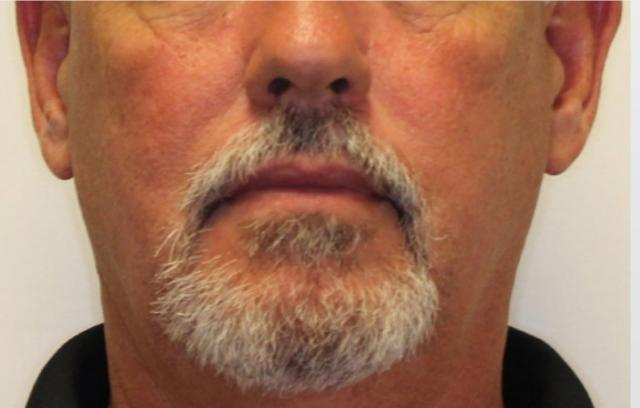

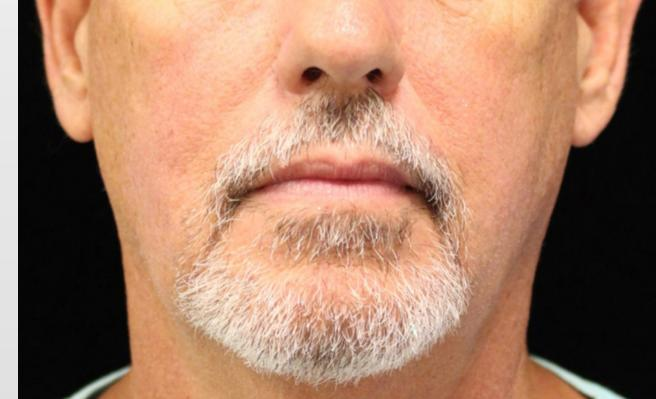

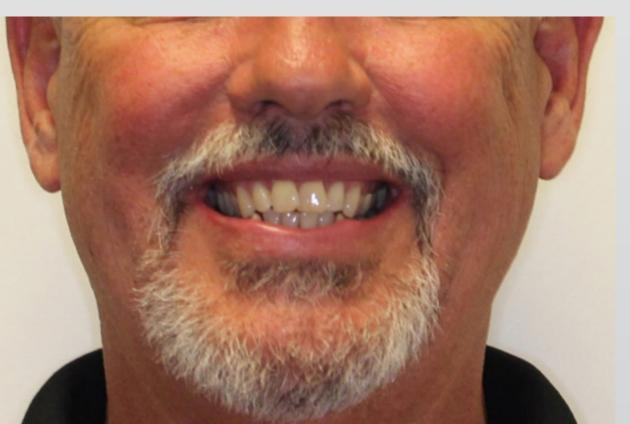

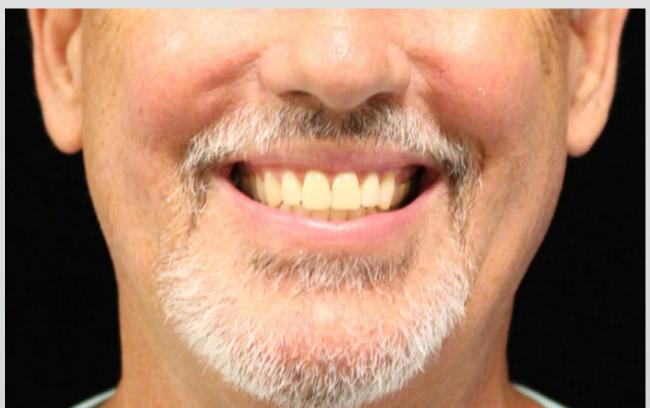

Face at rest

Profile at rest

Face smiling

Initial **Final**

Occlusal – mandibular

Occlusal – maxillary

Retracted buccal – right

Retracted anterior biting

Retracted buccal – left

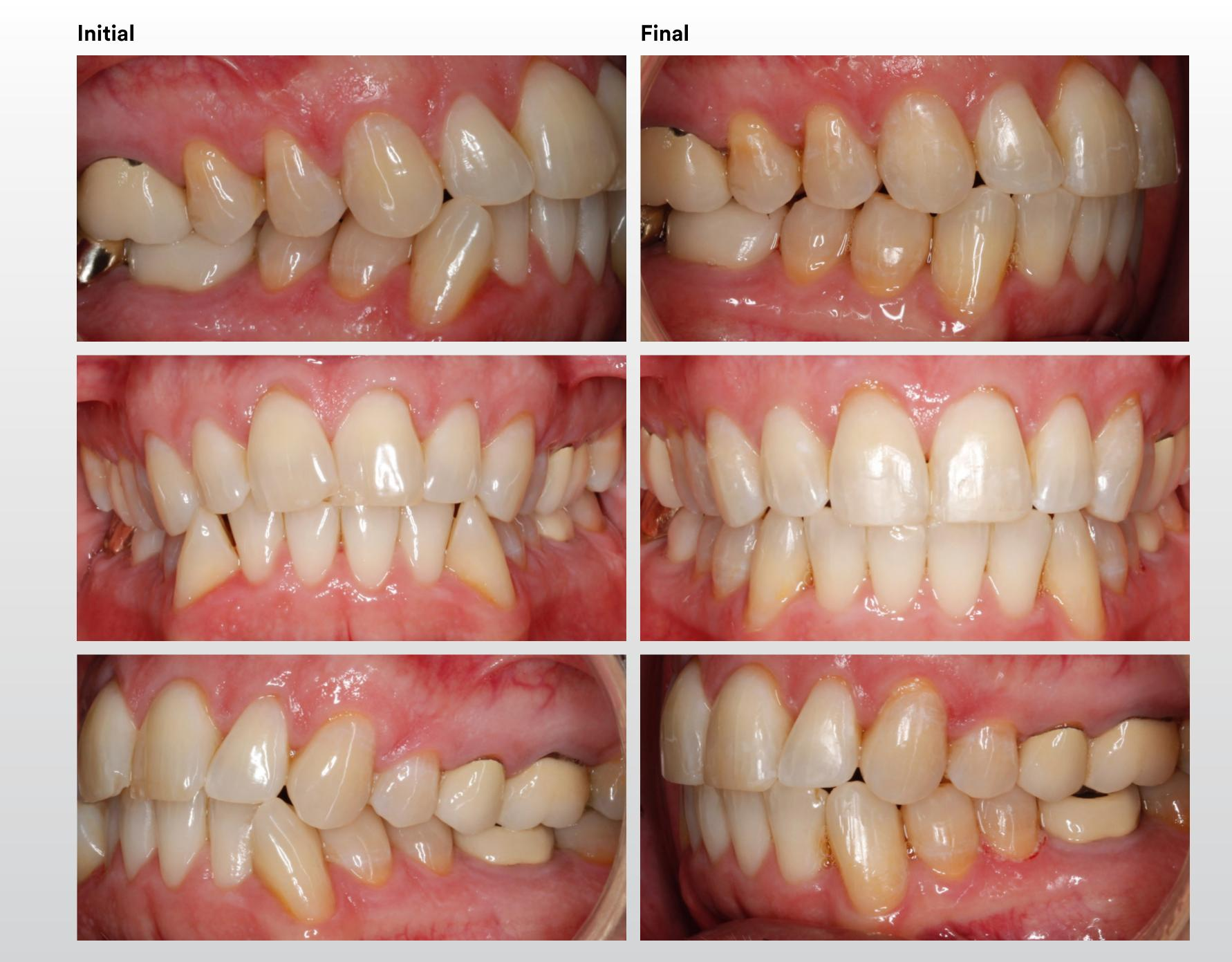

Panoramic radiograph

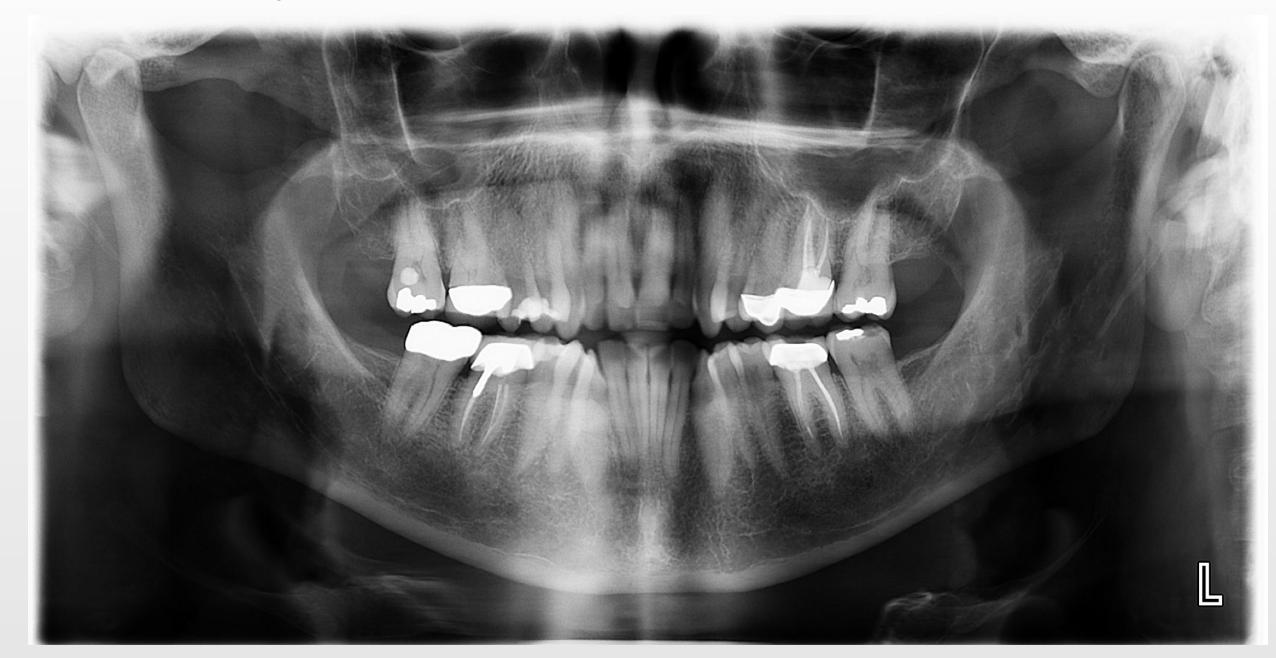

Initial

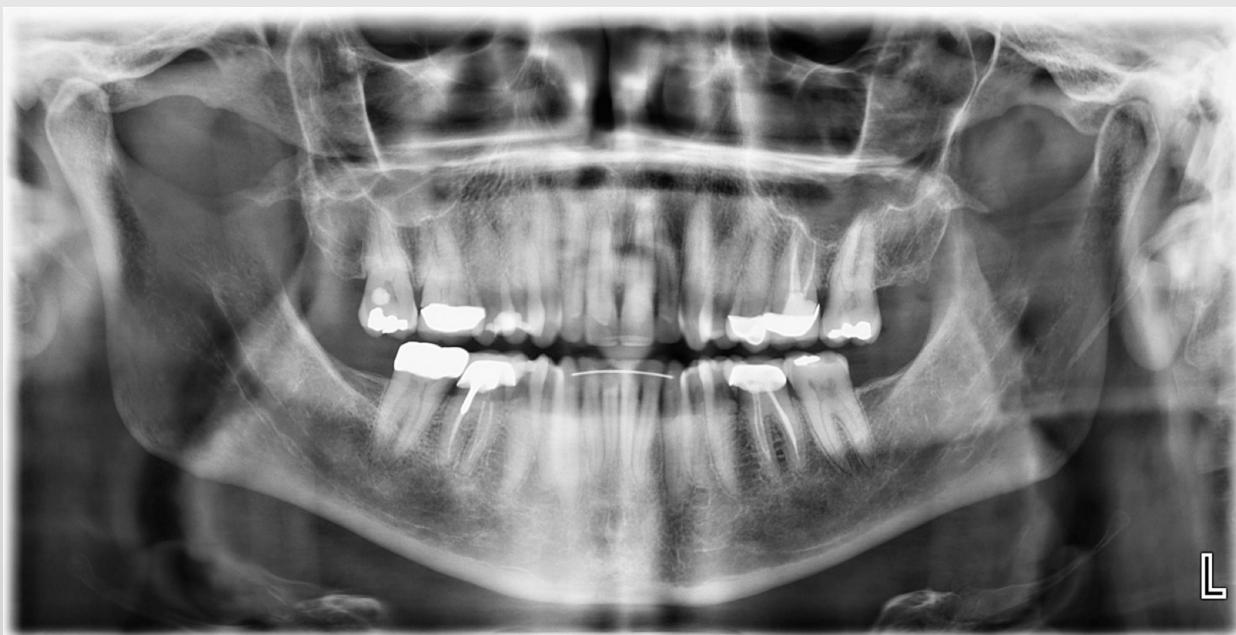

Final

