

**3M<sup>™</sup> Health Care Academy** 

## Replacement of amalgam filling with Filtek<sup>™</sup> Bulk Fill Posterior Restorative

Clinical photos courtesy of Stergios Zafiriadis, (D.Med.Dent) Switzerland

Replacement of amalgam filling with Filtek Bulk Fill Posterior Restorative.

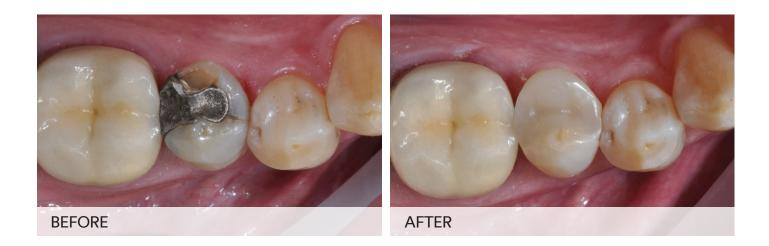

Patient: 64 year old male patient with good oral hygiene.

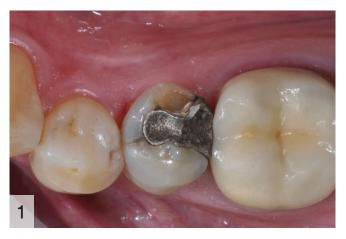

**Initial situation:** Cusp fracture at the lower second premolar caused by the amalgam filling and secondary decay.

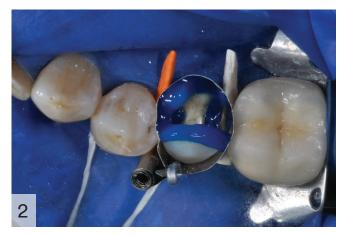

After removing the amalgam and decay and cleaning the cavity, Scotchbond<sup>™</sup> Etchant is applied on the enamel for selective etching.

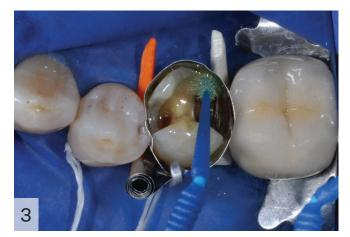

After having removed the etchant with the air/water spray, Scotchbond<sup>™</sup> Universal Adhesive is applied using a microbrush.

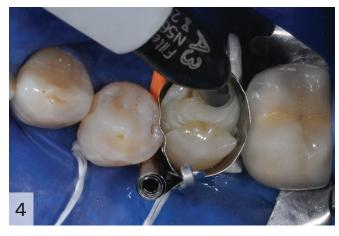

After light curing the adhesive the cavity is filled in one step with Filtek™ Bulk Fill Posterior Restorative (Shade A3).

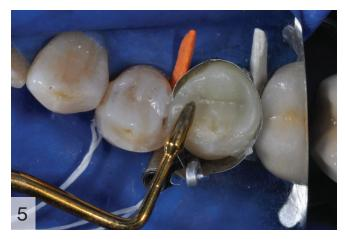

Shaping the applied Filtek<sup>™</sup> Bulk Fill Posterior Restorative with an instrument to the desired anatomic structure.

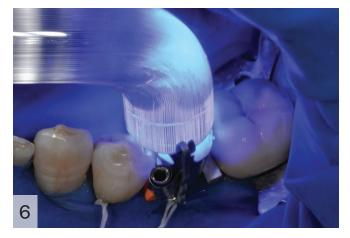

20 seconds light curing from the occlusal surface using an Elipar™ S10 Curing Light.

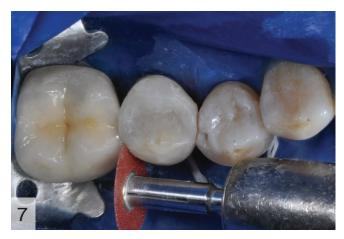

Shaping the proximal area using a Sof-Lex<sup>™</sup> Disc.

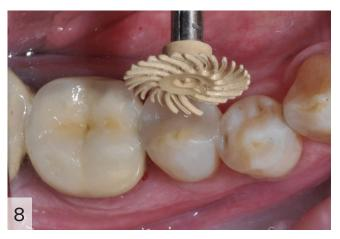

Finishing of the filling using the Sof-Lex<sup>™</sup> Spiral Wheels.

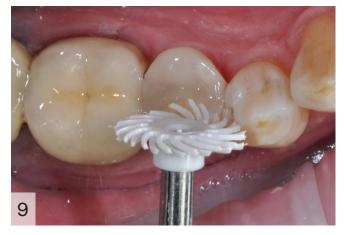

Polishing of the filling using the Sof-Lex<sup>™</sup> Spiral Wheels.

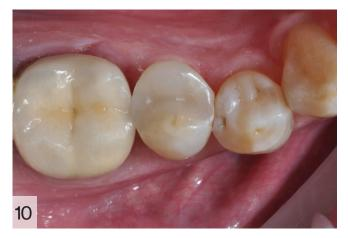

Final Situation: Aesthetically restored second premolar.

## **Register For Updates**

3M.com.au/OralCareJournal

3M Oral Care Online Journal



## **Scientific Affairs**

## Stephen Langdon Email: sdlangdon@3M.com



Janice Pitt Email: jpitt3@3M.com





**3M India Limited** Concorde Block, UB City 24, Vittal Mallya Road, Bangalore - 560001 Tel : +91-80-6659 5759 | Email - 3moralcare.in@mmm.com Website - www.3mindia.in/oralcare 3M, ESPE, Filtek, Elipar and Soflex are trademarks of 3M or 3M ESPE.

Published by 3M Oral Care © 2016, 3M. All Rights Reserved