

Production and placement of 3-unit posterior bridge and molar crown made of 3M™ Lava™ Esthetic Fluorescent Full-Contour Zirconia

Clinical dentistry and photography by: Dr. Gunnar Reich, Munich, Germany
Lab work by: MDT Nicole Freund, Tutzing, Germany

About the Case:

50-year old male patient with missing second premolar #25 and a chipped porcelain fused-to-zirconia crown on tooth #27.



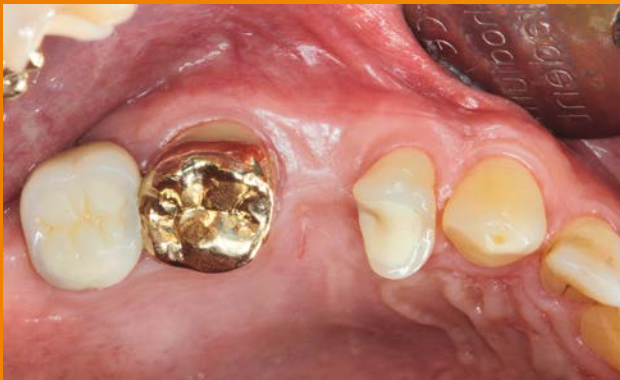

Initial situation: Missing second premolar #25 and chipped porcelain fused-to-zirconia crown on tooth #27.



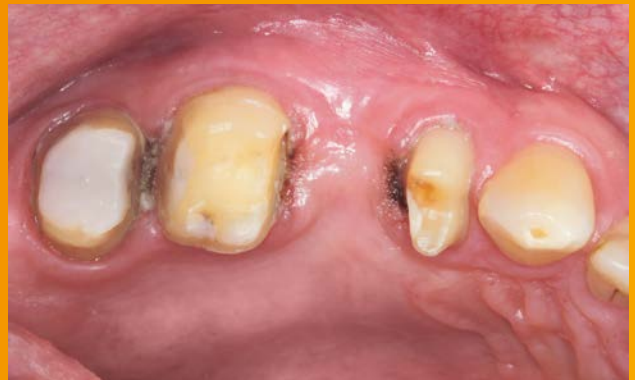

Preparations.



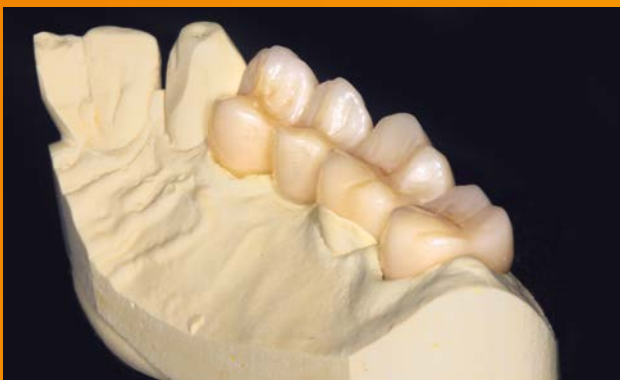

Glazed 3M™ Lava™ Esthetic Fluorescent Full-Contour Zirconia bridge and crown on model.



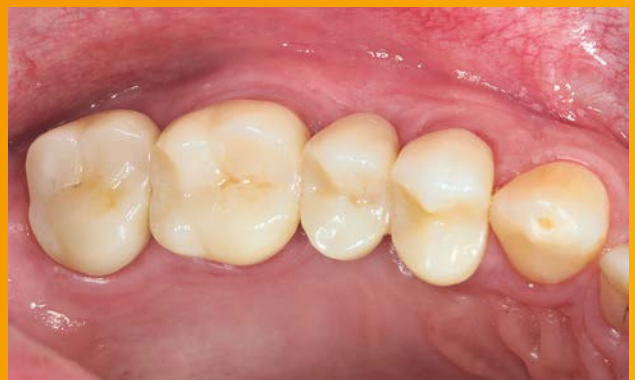

Final situation: 3M™ Lava™ Esthetic Fluorescent Full-Contour Zirconia bridge and crown, shade A3, both cemented with 3M™ RelyX™ Unicem 2 Automix Self-Adhesive Resin Cement.